

Contents lists available at [ScienceDirect](http://www.sciencedirect.com)

Asian Pacific Journal of Tropical Medicine

journal homepage: www.elsevier.com/locate/apjtm

Document heading doi:

Plasmodium vivax cerebral malaria complicated with venous sinus thrombosis in Colombia

Miguel A Pinzón^{1*}, Juan C Pineda², Fernando Rosso³, Masaru Shinchi⁴, Fabio Bonilla–Abadía⁵¹Department of Infectious Diseases, Hospital San Vicente de Paúl, Medellín, Colombia²Department of Internal Medicine, Fundación Clínica Valle del Lili, ICESI University, Cali, Colombia³Department of Infectious Diseases, Fundación Clínica Valle del Lili, Cali, Colombia⁴Department of Neurology, Fundación Clínica Valle del Lili, Cali, Colombia⁵Department of Rheumatology, Fundación Clínica Valle del Lili, ICESI University, Cali, Colombia

ARTICLE INFO

Article history:

Received 10 October 2012

Received in revised form 15 November 2012

Accepted 15 December 2012

Available online 20 April 2013

ABSTRACT

Complicated malaria is usually due to *Plasmodium falciparum*. Nevertheless, *Plasmodium vivax* is infrequently related with life-threatening complications. Few cases have been reported of severe *Plasmodium vivax* infection, and most of them from Southeast Asia and India. We report the first case of cerebral malaria due to *Plasmodium vivax* in Latin America, complicated with sagittal sinus thrombosis and confirmed by a molecular method.

Keywords:

Cerebral malaria

Vivax malaria

Plasmodium vivax

Intracranial sinus thrombosis

1. Introduction

Malaria is one of the most prevalent parasitic infections in the world^[1], with 225 million cases and 0.78 million deaths in 2009, mainly in Africa, Asia and South America. Four species of *Plasmodium* affect humans, but more recently *Plasmodium knowlesi* was described in Southeast Asia as a fifth species in primates that rarely affects men^[2]. However, the most important species that contribute to increased morbidity and mortality in humans are *Plasmodium falciparum* (*P. falciparum*) and *Plasmodium vivax* (*P. vivax*)^[1].

After *P. falciparum*, infection with *P. vivax* is the second most common cause of malaria in the world. It is difficult to treat *P. vivax* because of the hypnozoites and frequent

relapses after initial management^[1,3]. The previous old paradigm of *P. vivax* as “benign tertian malaria” has been challenged recently by reports of severe disease with complications such as acute respiratory distress syndrome, acute renal failure, severe thrombocytopenia, retinal hemorrhage, toxic shock, and cerebral malaria^[4–10]. The purpose of this report is to describe a case of cerebral malaria as a complication of *P. vivax* infection.

2. Case report

A 22 year old male professional soldier was referred from the South Pacific coast of Colombia to Hospital San Vicente de Paúl (Medellín, Colombia), a high complexity referral hospital, with 1 week of subjective fever, malaise and headache. At admission to the emergency room, he was stuporous and febrile without neck stiffness or focal motor signs. Later, he presented two generalized tonic–clonic seizures. With Glasgow Coma Scale of 7/15 in the postictal

*Corresponding author: Miguel A Pinzón, Hospital San Vicente de Paúl, 64th St 51 D 154, Medellín–Colombia, South America.

Tel: +5744441333

E-mail: alejandropinzon01@yahoo.es

state, he required mechanical ventilation support and was transferred to the intensive care unit.

Initial laboratories showed 55.300 platelets/mm³, creatinine 1.34 mg/dL, serum glucose 142 mg/dL, lactate 2.7 mmol/L, aspartate aminotransferase 98 U/L, alanine aminotransferase 81.9 U/L, total bilirubin 1.6 mg/dL, indirect bilirubin 1.2 mg/dL, activated partial–thromboplastin time 35.1 s (control of 26 s), and hemoparasite test reported 3.280 parasites/ μ L of *P. vivax*. Treatment was started with intravenous quinine plus clindamycin under suspicion of mixed infection with *P. falciparum*. The different tests ruled out metabolic disorders as a cause of seizures and blood cultures for bacteria were negative. No additional study was performed to rule out coagulopathy.

Cerebrospinal fluid analysis was normal. Brain computed tomography was normal but magnetic resonance imaging with gadolinium showed suggestive images of incipient meningeal inflammatory process and partial thrombosis in superior sagittal sinus (Figure 1). Seriated hemoparasite tests were performed and we only found *P. vivax* gametocytes. The polymerase chain reaction (PCR) for malaria ruled out mixed infection. The patient completely recovered and had negative thick for hemoparasites after treatment.



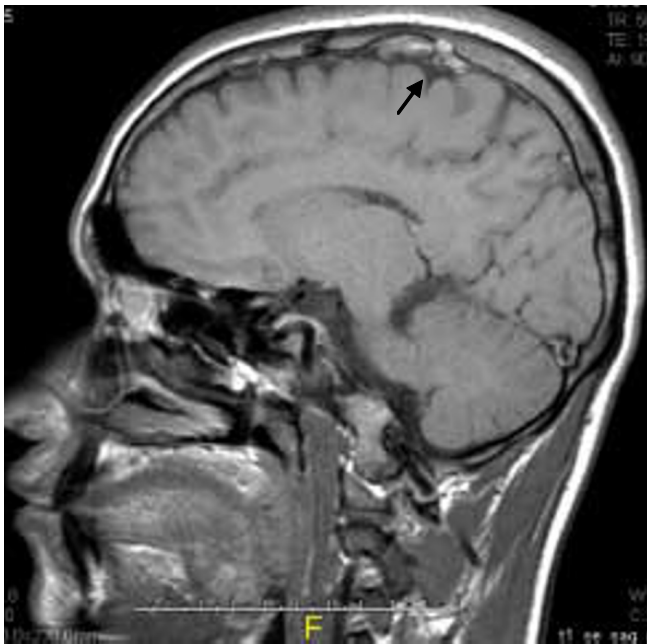

Figure 1. Saggital T1 slice.

Signal hyperintensity in superior sagittal sinus suggestive of venous sinus thrombosis (arrow). Evidence with the contrast of filling defect in the posterior portion of the sagittal sinus.

3. Discussion

Severe malaria is associated to *P. falciparum* and accounts for increased mortality worldwide[1]. *P. vivax* has been neglected in clinical studies of severe malaria and the

incidence and cause of complications are unknown[11]. Previous studies believed that *P. vivax* was unable to produce cytoadherence with microvascular sequestration, therefore, it was considered impossible to cause organ dysfunction like in *P. falciparum* malaria. Recently, sequestration of *P. vivax* in the pulmonary vasculature has been noted and it is believed that organic dysfunction can be generated by an inflammatory response amplified by the release of cytokines[12,13].

However, there is little known about this presentation with *P. vivax* and its relation with individual immune status. Cerebral complications have been described in 45 patients, the majority in children from India and Pakistan. In 1921, Rossle described a lethal hemorrhage in the cerebellum of a 21 year old patient during a course of tertian malaria[14]. In 1932, Bruetsch reported a 61 year old woman with fatal tertian malaria induced as treatment for syphilitic psychosis; at autopsy “numerous parasitized red blood cells and young plasmodia” were observed in brain tissue[15]. Other complications mentioned are mainly seizures, altered consciousness reaching even coma, acute inflammatory demyelinating polyneuropathy and facial paralysis. Only four of these cases were single infections of *P. vivax* documented by PCR[16,17].

Cerebral malaria manifested by isolated bilateral sixth cranial nerve palsy is rare in adults but more commonly described in children[18–23]. Vinod and Talari recently reported a 13 year old girl with intermittent fever for 20 d, repeated generalized tonic clonic seizures and unconsciousness for 1 d; her brain enhanced CT showed diffuse cerebral oedema; peripheral blood film did not show parasites, but quantitative buffy coat technique revealed *P. vivax*; and *Plasmodium* LDH immunochromatographic test was also positive for *P. vivax*[24,25]. Krishnan *et al.* described three adults with *P. falciparum* malaria with fever, altered consciousness and focal neurological deficits (one of whom also had seizures); brain CT scan showed haemorrhagic infarction of the cerebral cortex and subcortical white matter with surrounding oedema suggestive of venous infarction in all of them; the diagnosis of cerebral venous thrombosis was missed in the first case and was detected only at autopsy; in the other two patients, superior sagittal sinus thrombosis was confirmed angiographically, one patient survived and the other died due to increased intracranial pressure, two of them had *P. vivax* co–infection[26,27]. Another report by Sarkar and Bhattacharya shows three adult patients with *P. vivax* malaria complicated by seizures and symptoms of diffuse meningoencephalitis[10]. More recently, the same author presented the first case of *P. vivax* malaria with left thalamus haemorrhage which is an unusual site of bleeding even more in the absence of severe thrombocytopenia or

disseminated intravascular coagulation[28].

This clinical scenarios show how *P. vivax* infection could lead to involvements other than the commonly described ones with different outcomes and should call our attention in order to rule out this co-infection when severe malaria appeared even if routine test shows *P. falciparum*; besides, we must watch closely patients with neurological findings because they could have sinus thrombosis, like our case who is the first confirmed by PCR in Latin America. Although we do not clarify the cause of the superior sagittal sinus thrombosis in this patient and there were no clear consequences of this event, we believe that this information can be added to future studies to enable a better understanding of the disease.

Conflict of interest statement

The authors declare no conflict of interest.

References

- [1] Hay S, Guerra C, Tatem A, Noor A, Snow R. The global distribution and population at risk of malaria: past, present, and future. *Lancet Infect Dis* 2004; **4**(6): 327–336.
- [2] Kantele A, Jokiranta T. Review of cases with the emerging fifth human malaria parasite, *Plasmodium knowlesi*. *Clin Infect Dis* 2011; **52**(11): 1356–1362.
- [3] Hulden L. Activation of the hypnozoite: a part of *Plasmodium vivax* life cycle and survival. *Malar J* 2011; **10**: 90.
- [4] Gogia A, Kakar A, Byotra S. Is benign tertian malaria actually benign? *Trop Doct* 2012; **42**(2): 92–93.
- [5] Lomar A, Vidal J, Lomar F, Barbas C, De Matos G, Boulous M. Acute respiratory distress syndrome due to vivax malaria: case report and literature review. *Braz J Infect Dis* 2005; **9**(5): 425–430.
- [6] Kute V, Trivedi H, Vanikar A, Shah P, Gumber M, Patel H, et al. *Plasmodium vivax* malaria-associated acute kidney injury, India, 2010–2011. *Emerg Infect Dis* 2012; **18**(5): 842–845.
- [7] Makkar R, Mukhopadhyay S, Monga A, Gupta A. *Plasmodium vivax* malaria presenting with severe thrombocytopenia. *Braz J Infect Dis* 2002; **6**(5): 263–265.
- [8] Lee J, Chin H, Chung M, Moon Y. Retinal hemorrhage in *Plasmodium vivax* malaria. *Am J Trop Med Hyg* 2010; **82**(2): 219–222.
- [9] Song J, Park C, Jo Y, Kim J, Kim J, Yoon H, et al. Two cases of *Plasmodium vivax* malaria with the clinical picture resembling toxic shock. *Am J Trop Med Hyg* 2007; **77**(4): 609–611.
- [10] Sarkar S, Bhattacharya P. Cerebral malaria caused by *Plasmodium vivax* in adult subjects. *Indian J Crit Care Med* 2008; **12**(4): 204–205.
- [11] Mendis K, Sina B, Marchesini P, Carter R. The neglected burden of *Plasmodium vivax* malaria. *Am J Trop Med Hyg* 2001; **64**(Suppl 1–2): 97–106.
- [12] Thapa R, Patra V, Kundu R. *Plasmodium vivax* cerebral malaria. *Indian pediatr* 2007; **44**(6): 433–434.
- [13] Andrade B, Reis-Filho A, Souza-Neto S, Clarêncio J, Camargo L, Barral A, et al. Severe *Plasmodium vivax* malaria exhibits marked inflammatory imbalance. *Malar J* 2010; **9**: 13.
- [14] Vietze G. *Malaria and other protozoal disease*. In: Vinken P, Bruyn G, editors. *Handbook of Clinical Neurology*. Amsterdam: North-Holland Publishing Company; 1978, p. 143–160.
- [15] Bruetsch W. The histopathology of therapeutic (tertian) malaria. *Am J Psychiatry* 1932; **89**: 19–65.
- [16] Tan L, Yacoub S, Scott S, Bhagani S, Jacobs M. Acute lung injury and other serious complications of *Plasmodium vivax* malaria. *Lancet Infect Dis* 2008; **8**(7): 449–454.
- [17] Beg M, Khan R, Baig S, Gulzar Z, Hussain R, Smego R. Cerebral involvement in benign tertian malaria. *Am J Trop Med Hyg* 2002; **67**(3): 230–232.
- [18] Tanwar G, Khatri P, Sengar G, Kochar A, Kochar S, Middha S, et al. Clinical profiles of 13 children with *Plasmodium vivax* cerebral malaria. *Ann Trop Paediatr* 2011; **31**(4): 351–356.
- [19] Sharma R, Gohain S, Chandra J, Kumar V, Chopra A, Chatterjee S, et al. *Plasmodium vivax* malaria admissions and risk of mortality in a tertiary-care children's hospital in North India. *Paediatr Int Child Health* 2012; **32**(3): 152–157.
- [20] Manning L, Rosanas-Urgell A, Laman M, Edoni H, McLean C, Mueller I, et al. A histopathologic study of fatal paediatric cerebral malaria caused by mixed *Plasmodium falciparum/Plasmodium vivax* infections. *Malar J* 2012; **11**: 107.
- [21] Kumar S, Diwan SK, Mahajan SN, Bawankule S, Mahure C. Case report of *Plasmodium falciparum* malaria presenting as wide complex tachycardia. *Asian Pac J Trop Biomed* 2011; **1**(2): S305–S306.
- [22] Zerihun T, Degarege A, Erko B. Association of ABO blood group and *Plasmodium falciparum* malaria in Dore Bafeno Area, Southern Ethiopia. *Asian Pac J Trop Biomed* 2011; **1**(4): 289–294.
- [23] Peter G, Manuel AL, Shetty A. Study comparing the clinical profile of complicated cases of *Plasmodium falciparum* malaria among adults and children. *Asian Pac J Trop Dis* 2011; **1**(1): 35–37.
- [24] Vinod K, Talari K, Gopalakrishnan M, Nisar K, Dutta T. Unusual presentations of vivax malaria: a report of two cases. *J Vector Borne Dis* 2012; **49**(1): 49–51.
- [25] Muhamad P, Chacharoenkul W, Rungsihirunrat K, Ruengweerayut R, Na-Bangchang K. Assessment of *in vitro* sensitivity of *Plasmodium vivax* fresh isolates. *Asian Pac J Trop Biomed* 2011; **1**(1): 49–53.
- [26] Krishnan A, Karnad D, Limaye U, Siddharth W. Cerebral venous and dural sinus thrombosis in severe falciparum malaria. *J Infect* 2004; **48**(1): 86–90.
- [27] Osonuga OA, Osonuga AA, Osonuga IO, Osonuga A, Derkyi KL. Prevalence of hypoglycemia among severe malaria children in a rural African population. *Asian Pac J Trop Dis* 2011; **1**(3): 192–194.
- [28] Sarkar J, Naik B, Gawande A, Goel A. Vivax malaria: a rare cause of thalamic bleed. *Asian Pac J Trop Med* 2012; **5**(8): 665–666.