

Comparison of Easy and Difficult Embryo Transfer Outcomes in *In Vitro* Fertilization Cycles

Firouzeh Ghaffari, M.D.¹, Kiandokht Kiani, M.Sc.^{1*}, Akram Bahmanabadi, B.Sc.¹,
Mohammadreza Akhoond, Ph.D.^{2,3}

1. Department of Endocrinology and Female Infertility at Reproductive Biomedicine Research Center,
Royan Institute for Reproductive Biomedicine, ACECR, Tehran, Iran

2. Department of Statistics, Mathematical Science and Computer Faculty, Shahid Chamran University, Ahwaz, Iran

3. Department of Epidemiology and Reproductive Health at Reproductive Epidemiology Research Center, Royan
Institute for Reproductive Biomedicine, ACECR, Tehran, Iran

Abstract

Background: The aim of this study was to compare the effects of easy and difficult embryo transfers (ET) on implantation and pregnancy rates.

Materials and Methods: In this prospective study, we analyzed the results of 706 ET procedures over a 12-month period. An easy ET was defined as a transfer that occurred without the use of force or other instrumentation. A difficult ET was defined as the use of force for catheter placement, and/or the use of additional instruments, and/or manipulation. Pregnancy rate was compared between patients with easy or difficult ETs.

Results: There was a significantly higher implantation rate in the easy group (21.7%) compared to the difficult group (12.1%, $p < 0.05$). The easy group had a higher pregnancy rate (38.1%) compared to patients who had difficult ETs (21.4%; $p < 0.05$).

Conclusion: Any uterine manipulation during ET adversely affects *in vitro* fertilization (IVF). Precaution should be taken to identify possibly difficult ET cases in advance.

Keywords: Embryo Transfer, Pregnancy Outcomes, Implantation

Citation: Ghaffari F, Kiani K, Bahmanabadi A, Akhoond MR. Comparison of easy and difficult embryo transfer outcomes in *in vitro* fertilization cycles. *Int J Fertil Steril.* 2013; 6(4): 232-237.

Introduction

The success of *in vitro* fertilization (IVF) depends on numerous factors such as embryo quality, infertility cause, endometrial receptivity, and the embryo transfer (ET) technique. An ET is the final step in an IVF cycle which, despite its simplicity, can adversely impact the IVF result. Many investigators have suggested that a meticulous ET technique is essential to IVF success (1-4). Unfortunately the performance of an ET is not as simple as it appears; poor ET technique accounts for 30% of all IVF failures (5).

Most ET are easy and do not require the use of force or manipulation. Different attempts have

been suggested to prevent technically difficult ET, such as the performance of a dummy ET in order to ascertain the depth and direction of the uterus, (6,7) ultrasonography-guided ET for correct embryo placement; (8) and instructing the patient to have a full bladder for straightening the uterocervical angle (9). Despite these suggestions, there are a small group of patients for which ET is difficult and accomplished by the use of manipulation, which increases uterine contractions (10) and could affect embryo implantation (11).

Because a difficult ET has been shown to cause a significant reduction in pregnancy rate (12-14), therefore more attention should be focused on this simple, last step of the IVF cycle in order to im-

Received: 1 Mar 2012, Accepted: 2 Jul 2012

*Corresponding Address: P.O.Box: 16635-148, Department of Endocrinology and Female Infertility at Reproductive Biomedicine Research Center, Royan Institute for Reproductive Biomedicine, ACECR, Tehran, Iran

Email: kiani.kiandokht@gmail.com



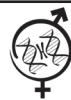

Royan Institute
International Journal of Fertility and Sterility
Vol 6, No 4, Jan-Mar 2013, Pages: 232-237

prove the IVF outcome. The aim of this study is to compare the effects of easy and difficult ET on implantation and pregnancy rates.

Materials and Methods

This prospective study was performed at Royan Institute for Reproductive Biomedicine over a 12-month period between May 2009 and May 2010. All eligible cases were included at study duration. We analyzed the results of 706 ET procedures. There were six specialists who performed all the ET procedures, each of them had more than four years of experience.

Inclusion criteria for participation in the study were: maternal age ≤ 41 years, early follicular phase (day 3) follicle stimulating hormone (FSH) ≤ 15 IU/L, and the presence of at least one grade A or B embryo on days 2-3 after oocyte retrieval.

Patients with a hydrosalpinx and abnormal uterine cavity, endometrial thickness < 7 mm at the time of hCG injection, or those who were candidates for blastocyst transfer, freeze-thaw embryo, oocyte donation, or surrogated cycles were excluded from this study.

This study was approved by the Ethics Committee of Royan Institute at the Reproductive Biomedicine Center. Written informed consent was obtained from all participants prior to study entry.

All patients received the standard long protocol as described elsewhere (15) and underwent ET 48-72 hours after oocyte retrieval. Embryo quality was assessed according to morphology, cleavage stage, and fragmentation rate (16). Progesterone supplementation (400 mg twice a day; Aburaihan Co., Tehran, Iran) began on the day of oocyte retrieval and continued until the day of the β -hCG assay. If the β -hCG result was positive, patients continued to receive progesterone until ten weeks of gestation.

All ET were performed using a soft ET catheter (Labotect GmbH, Göttingen, Germany) without ultrasound guidance. This catheter system has an outer sleeve and a soft open ended inner catheter. The patient was placed in the lithotomic position with an empty bladder according to our center's protocol). A sterile bivalve speculum was placed

in the vagina and the cervix exposed. Each ET was performed without anesthesia.

All patients underwent a mock ET or trial transfer performed 1-2 months before the IVF cycle with the intent to determine the uterine cavity depth and map the direction of the cervix and uterus.

After cleaning the cervix with a sterile swab soaked with saline followed by a dry swab, the outer sheet was passed gently through the external os until the tip passed the internal os. Then, an embryologist loaded the embryos into the transfer catheter after which they were deposited into the uterine cavity. The tip of the inner catheter was placed 6-6.5 cm from the external cervical os and embryos were placed 1-2 cm from the uterine fundus. After removal of the ET catheter, patients remained in the supine position for 20 minutes. We classified all ET procedures as easy or difficult. This study defined an easy ET procedure as a smooth procedure that occurred without the use of any force or other instrumentation, with no need to change the catheter. A difficult ET had at least one of the following problems: the placement of the outer sheet required force, use of a stylet, use of a tenaculum to grasp the cervix and/or manipulation with a hysteroscope.

The primary endpoint was clinical pregnancy. We measured serum β hCG levels 14 days after ET and defined clinical pregnancy as the presence of a gestational sac with fetal heart activity at seven weeks of gestation. Pregnancy rate was calculated by dividing the number of clinical pregnancies detected by the number of patients (clinical pregnancies/patient).

Statistical analysis

Statistical analysis was performed using the Statistical Packages for Social Sciences (version 13.0; SPSS Inc., Chicago, IL, USA). The normality in the distribution of continuous variables was assessed using the Kolmogorov-Smirnov test. Inter-group differences of normally distributed continuous variables were assessed by parametric statistics (student's t test), whereas non-parametric statistics (Mann-Whitney U test) were used if the data were not normally distributed. Significant differences were evaluated by the chi-square test to compare non-continuous variables. Data were ex-

pressed as mean \pm standard deviation (SD) unless otherwise specified. Statistical significance was set at $p < 0.05$.

Results

From May 2009 to May 2010, we included 706 patients in this study. Of these, there were 81.4% (575) easy ET and 18.6% (131) graded as difficult. There were no significant differences between the two groups as to the baseline or cycle characteristics (Table 1).

Table 2 shows the distribution of the ET classification. Difficult ET was divided as follows: ET necessitating the use of force; astyler was used, and ET that used a tenaculum, or the combination

of these methods.

Implantation was significantly higher in the easy group (21.7%) compared to the difficult group (12.1%; $p < 0.05$; OR=2.014; 95% CI:1.404-2.890).

Additionally, the easy group also had a higher pregnancy rate (38.1%) compared with patients who had difficult ET (21.4%; $p < 0.05$; OR= 2.263; 95% CI: 1.442-3.550).

In the easy ET group, 9(1.6%) out of 575 patients had early abortions, compared with one early abortion (0.8%) in the difficult ET group ($p > 0.05$). Four patients in the easy ET group had ectopic pregnancies, but there were no ectopic pregnancies in patients who underwent difficult ET (Table 3).

Table 1: Comparison of baseline demographic and clinical characteristics of the two study groups during ICSI/ET cycles

	Group A (easy ET) (n= 575)	Group B (difficult ET) (n= 131)	P value
Age (Y)	31.05 \pm 4.84	30.8 \pm 5.28	0.590
BMI (kg/m ²)	26.2 \pm 4.89	26.3 \pm 4.18	0.783
Duration of infertility (Y)	8.4 \pm 4.94	8.4 \pm 5.11	0.884
Cause of infertility			
Male factor	357 (62.1%)	82 (62.6%)	0.724
Female factor	99 (17.2%)	22 (16.8%)	
Mixed factors	84 (14.6%)	16 (12.2%)	
Unexplained	35 (6.1%)	11 (8.4%)	
Type of infertility			
Primary	547 (95.1%)	129 (98.5%)	0.087
Secondary	28 (4.9%)	2 (1.5%)	
Duration of stimulation (D)	10.2 \pm 1.86	10.4 \pm 2.27	0.224
Day- 3 FSH (IU/L)	6.6 \pm 3.19	6.7 \pm 3.26	0.860
Day- 3 LH (IU/L)	5.2 \pm 3.81	5.2 \pm 3.64	0.952
Total number of oocytes retrieved	10.1 \pm 4.70	9.4 \pm 4.45	0.131
Total number of embryos formed (2PN)	4.9 \pm 2.98	4.6 \pm 2.99	0.248
Total number of good quality of embryos transferred (grade A, or B)	2.12 \pm 2.05	1.8 \pm 2.03	0.103
Endometrial thickness (mm)	9.9 \pm 1.76	9.7 \pm 1.71	0.252

Values are as mean \pm SD.

Table 2: Distribution of ET types

Types of ET	Number	Percent
Easy	575	81.4
ET with force	21	3
ET with stylet	17	2.4
ET with tenaculum insertion	61	8.6
Combination of tenaculum and hystrometer	4	0.6
Combination of stylet, tenaculum, and hystrometer	11	1.6
Combination of stylet and tenaculum	17	2.4
Total	706	100

Table 3: Cycle outcomes of 706 patients following difficult or easy ET

	Easy ET (n= 575)	Difficult ET (n= 131)	P value	Odds ratio (95% CI)
Clinical pregnancy rate*	219 (38.1)	28 (21.4)	<0.001	2.263 (1.442-3.550)
Implantation rate*	320/1474 (21.7)	38/314 (12.1)	<0.001	2.014 (1.404-2.890)
Abortion rate	9 (1.6)	1 (0.8)	0.483	2.067 (0.260-16.460)
Ectopic pregnancy rate	4 (0.7)	0 (0)	0.338	1.229 (1.187-1.274)

*;Statistically significant .

Values in parentheses are percentages.

Discussion

In this study, those who experienced difficult ET showed lower implantation and pregnancy rates. The impact of a difficult ET on the success of IVF cycles has remained a subject of debate in studies. Some studies have shown a negative correlation between difficult ET and pregnancy rate (17, 18) whereas other studies did not find any adverse effect in terms of pregnancy in difficult ET cycles (19, 20). These conflicting results can be attributed to the small number of patients and lack of consistent criteria for ET grading. In addition the patient selection has not been uniform among different studies. However, the contamination of the ET catheter by blood or mucus is common after a difficult ET as a result of trauma to endocervical canal. Under these circumstances the embryo may come back into the catheter during ET or blood may be drawn into the endometrial cavity, compromising embryo implantation. These factors may negatively impact pregnancy rates (21-23).

In the current study all patients underwent a mock ET or trial transfer performed 1-2 months before the IVF cycle; at that time the uterine cavity depth and direction of the cervix and uterus were mapped. Different treatments such as cervical dilatation by a Hegar dilator, (24) laminaria,

(25) and hysteroscopic cervical canal shaving (26) have been proposed for improving cervical patency in patients with cervical stenosis (27). In this study after a difficult dummy transfer, if interring the dummy catheter was impossible (cervical stenosis), we performed cervical dilatation one month before stimulation. Despite the fact that performing mock ET before IVF cycles has been shown to improve pregnancy rates (7), some patients experienced a difficult ET with lower pregnancy rates. The mock ET could not completely improve their cervical stenosis or they experienced new cervical stenosis at the time of ET. In the present study, those patients who experienced difficult ET had a stylet placed inside the soft catheter. This technique converts a soft catheter into a stiff catheter. Several studies have investigated different kinds of catheters for ET and have demonstrated soft catheters to be superior in terms of pregnancy (3, 28, 29). The stiffer catheter may cause trauma and increase uterine contractions (30), however other studies have observed no difference (31). In women which acute cervico-uterine angulations that made ET difficult, the cervix was held by a tenaculum to introduce the catheter. Lesny et al. (10) have reported that tenaculum application to the cervix increases uterine contractions, which affect embryo implantation (11). In a small number of patients with cervical

stenosis, cervical dilatation is the logical decision for overcoming this problem. In our center, we use a hysterometer for such cases. Visser et al. have reported no pregnancies in patients who had cervical dilatation performed two days before ET (14). In another study cervical dilatation on the oocyte retrieval day resulted in low numbers of pregnancies (32). However Tur-Kaspa et al. have reported that cervical dilatation during a difficult ET did not have any adverse effect regarding pregnancy rate (20). Possible endometrial trauma and uterine contraction may impair the implantation process. According to the lower pregnancy rate in the above procedures used for overcoming a difficult ET, other alternative methods such as trans-myometrial ET or cancelling the ET procedure may be considered. By obtaining patient agreement, embryos could be frozen and transferred in a subsequent cycle. Use of the versa point to refashion the cervical canal has been reported in a recent study. The authors believe this procedure is a useful technique to overcome unusually difficult ET (33). However, more trials with sufficient sample sizes are needed to confirm this result.

Conclusion

ET should be smooth with easy passage of the transfer catheter. Since any uterine manipulation during ET adversely affects IVF results, therefore precaution should be taken to identify possibly difficult ET cases in advance. Additional studies regarding the numerous details of the ET technique appear to be essential.

Acknowledgements

This work was financially supported by Royan Institute. The researchers gratefully thank all the couples who participated in the study and the co-workers of the Royan Institute for Reproductive Biomedicine (Tehran, Iran). There is no conflict of interests in this manuscript.

References

1. Lesny P, Killick SR, Tetlow RL, Robinson J, Maguiness SD. Embryo transfer --can we learn anything new from the observation of junctional zone contractions? *Hum Reprod.* 1998; 13(6): 1540-1546.
2. Mansour RT, Aboulghar MA. Optimizing the embryo transfer technique. *Hum Reprod.* 2002; 17(5): 1149-1153.
3. Mansour RT, Aboulghar MA, Serour GI, Amin YM. Dummy embryo transfer using methylene blue dye. *Hum Reprod.* 1994; 9(7): 1257-1259.
4. Meldrum DR, Chetkowski R, Steingold KA, de Ziegler D, Cedars MI, Hamilton M. Evolution of a highly successful in vitro fertilization-embryo transfer program. *Fertil Steril.* 1987; 48(1): 86-93.
5. Cohen J. Embryo replacement technology. San Francisco 31 Annual post graduate course. 1998; ASRM.
6. Knutzen V, Stratton CJ, Sher G, McNamee PI, Huang TT, Soto-Albors C. Mock embryo transfer in early luteal phase, the cycle before in vitro fertilization and embryo transfer: a descriptive study. *Fertil Steril.* 1992; 57(1):156-162.
7. Mansour R, Aboulghar M, Serour G. Dummy embryo transfer: a technique that minimizes the problems of embryo transfer and improves the pregnancy rate in human in vitro fertilization. *Fertil Steril.* 1990; 54(4): 678-681.
8. Prapas Y, Prapas N, Hatziparasidou A, Prapa S, Nijs M, Vanderzwalmen P, et al. The echo guide embryo transfer maximizes the IVF results. *Acta Eur Fertil.* 1995; 26(3): 113-115.
9. Sundström P, Wramsby H, Persson PH, Liedholm P. Filled bladder simplifies human embryo transfer. *Br J Obstet Gynaecol.* 1984; 91(5): 506-507.
10. Lesny P, Killick SR, Robinson J, Raven G, Maguiness SD. Junctional zone contractions and embryo transfer: is it safe to use a tenaculum? *Hum Reprod.* 1999; 14(9): 2367-2370.
11. Fanchin R, Righini C, Olivennes F, Taylor S, de Ziegler D, Frydman R. Uterine contractions at the time of embryo transfer alters pregnancy rates after in-vitro fertilization. *Hum Reprod.* 1998; 13(7): 1968-1974.
12. Lesny P, Killick SR, Tetlow RL, Robinson J, Maguiness SD. Embryo transfer and uterine junctional zone contractions. *Hum Reprod Update.* 1999; 5(1): 87-88.
13. Sharif K, Afnan M, Lenton W. Mock embryo transfer with a full bladder immediately before the real transfer for in-vitro fertilization treatment: the Birmingham experience of 113 cases. *Hum Reprod.* 1995; 10(7): 1715-1718.
14. Visser DS, Fourie FL, Kruger HF. Multiple attempts at embryo transfer: effect on pregnancy outcome in an in vitro fertilization and embryo transfer program. *J Assist Reprod Genet.* 1993; 10(1):37-43.
15. Madani T, Ghaffari F, Kiani K, Hosseini F. Hysteroscopic polypectomy without cycle cancellation in IVF cycles. *Reprod Biomed Online.* 2009; 18(3): 412-415.
16. Baczkowski T, Kurzawa R, Głabowski W. Methods of embryo scoring in in vitro fertilization. *Reprod Biol.* 2004; 4(1): 5-22.
17. Marcus SF, Brinsden PR, Macnamee M, Rainsbury PA, Elder KT, Edwards RG. Comparative trial between an ultra-short and long protocol of luteinizing hormone-releasing hormone agonist for ovar-

- ian stimulation in in-vitro fertilization. *Hum Reprod.* 1993; 8(2): 238-243.
18. Spandorfer SD, Goldstein J, Navarro J, Veeck L, Davis OK, Rosenwaks Z. Difficult embryo transfer has a negative impact on the outcome of in vitro fertilization. *Fertil Steril.* 2003; 79(3): 654-655.
 19. Broussin B, Jayot S, Subtil D, Parneix I, Audebert A, Dubecq F, et al. Difficult embryo transfers: contribution of echography. *Contracept Fertil Sex.* 1998; 26(7-8): 492-497.
 20. Tur-Kaspa I, Yuval Y, Bider D, Levron J, Shulman A, Dor J. Difficult or repeated sequential embryo transfers do not adversely affect in-vitro fertilization pregnancy rates or outcome. *Hum Reprod.* 1998; 13(9): 2452-2455.
 21. Alvero R, Hearn-Stokes RM, Catherino WH, Leonidires MP, Segars JH. The presence of blood in the transfer catheter negatively influences outcome at embryo transfer. *Hum Reprod.* 2003; 18(9): 1848-1852.
 22. Marikinti K, Brinsden PR. The presence of blood in the transfer catheter negatively influences outcome at embryo transfer. *Hum Reprod.* 2005; 20(7): 2030-2031.
 23. Munoz M, Meseguer M, Lizan C, Ayllón Y, Pérez-Cano I, Garrido N. Bleeding during transfer is the only parameter of patient anatomy and embryo quality that affects reproductive outcome: a prospective study. *Fertil Steril.* 2009; 92(3): 953-955
 24. Prapas N, Prapas Y, Panagiotidis Y, Prapa S, Vanderzwalmen P, Makedos G. Cervical dilatation has a positive impact on the outcome of IVF in randomly assigned cases having two previous difficult embryo transfers. *Hum Reprod.* 2004; 19(8): 1791-1795.
 25. Glatstein IZ, Pang SC, McShane PM. Successful pregnancies with the use of laminaria tents before embryo transfer for refractory cervical stenosis. *Fertil Steril.* 1997; 67(6): 1172-1174.
 26. Noyes N. Hysteroscopic cervical canal shaving: a new therapy for cervical stenosis before embryo transfer in patients undergoing in vitro fertilization. *Fertil Steril.* 1999; 71(5): 965-966.
 27. Ohl J. Embryo transfer in case of stenosed and/or forbidding cervix. *Gynecol Obstet Fertil.* 2009; 37(11-12): 890-894.
 28. Wisanto A, Janssens R, Deschacht J, Camus M, Devroey P, Van Steirteghem AC. Performance of different embryo transfer catheters in a human in vitro fertilization program. *Fertil Steril.* 1989; 52(1): 79-84.
 29. Wood EG, Batzer FR, Go KJ, Gutmann JN, Corson SL. Ultrasound-guided soft catheter embryo transfers will improve pregnancy rates in in-vitro fertilization. *Hum Reprod.* 2000; 15(1): 107-112.
 30. Schoolcraft WB, Surrey ES, Gardner DK. Embryo transfer: techniques and variables affecting success. *Fertil Steril.* 2001; 76(5): 863-870.
 31. Diedrich K, van der Ven H, al-Hasani S, Krebs D. Establishment of pregnancy related to embryo transfer techniques after in-vitro fertilization. *Hum Reprod.* 1989; 4 Suppl 8: 111-114.
 32. Groutz A, Lessing JB, Wolf Y, Yovel I, Azem F, Amit A. Cervical dilatation during ovum pick-up in patients with cervical stenosis: effect on pregnancy outcome in an in vitro fertilization-embryo transfer program. *Fertil Steril.* 1997; 67(5): 909-911.
 33. Mahajan N, Gupta I. Use of Versapoint to refashion the cervical canal to overcome unusually difficult embryo transfers and improve in-vitro fertilization-embryo transfer outcome: A case series. *J Hum Reprod Sci.* 2011; 4(1): 12-16.
-