

## **Journal of Acute Disease**

Meta-analysis



doi: 10.4103/2221-6189.388031

Impact Factor® 0.5

# Efficacy of Willis covered stent of intracranial pseudoaneurysms in the internal carotid artery: A systematic review and meta-analysis

Li Lin<sup>1Δ</sup>, Shao–Wei Xiang<sup>2Δ</sup>, Yan–Ling Sun<sup>3Δ</sup>, Yuan Chen<sup>4Δ</sup>, Zhe Wu<sup>3</sup>, Zhi–Feng Ning<sup>5</sup>, Ding– Wen Shen<sup>6</sup>, Xue–Qin Sima<sup>3⊠</sup>, Qi–Qiang Wen<sup>2⊠</sup>, Gui–Lai Wei<sup>7⊠</sup>, Qing–Yong He<sup>8⊠</sup>

<sup>1</sup>Department of Biochemistry, Basic School School, Hubei University of Science and Technology, Xianning City, Hubei Province 437100, China

<sup>2</sup>The Third Surgery Department, Enshi State Central Hospital, Enshi State, Hubei Province 445000, China

<sup>3</sup>Department of Histology and Embryology, Basic School School, Hubei University of Science and Technology, Xianning City, Hubei Province 437100, China

<sup>4</sup>Department of Cardiothoracic Surgery, Xianning Central Hospital, Hubei University of Science and Technology, Xianning City, Hubei provinceProvince 437100, China

<sup>5</sup>Department of Human Anatomy, Basic School, School, Hubei University of Science and Technology, Xianning City, Hubei Province 437100, China

<sup>6</sup>Department of Parasite, Basic School School, Hubei University of Science and Technology, Xianning City, Hubei Province 437100, China

<sup>7</sup>Hubei University of Science and Technology, Xianning City, Hubei Province 437100, China

<sup>8</sup>School of Physical Education, Hubei University of Science and Technology, Xianning City, Hubei Province 437100, China

## ABSTRACT

**Objective:** To evaluate the efficacy of a novel coated stent in the treatment of intracranial pseudoaneurysm.

**Methods:** MEDLINE, EMBASE, and PubMed databases were searched for literature published between 1990 and April 2022 according to PRISMA guidelines. All studies with  $\geq$ 10 patients reporting successful implantation of Willis covered stent, therapeutic effect, complications, and postoperative follow-up were included. The combined incidence and corresponding 95% confidence intervals were assessed using a generalized linear mixed method and random effects model.

**Results:** Five studies (116 patients with pseudoaneurysms) were included. The experimental groups in the selected studies showed a combined technical success rate of 81.03% (OR=18.31, 95% CI=9.39-35.69,  $I^2$ =79%, P<0.001). Clinical follow-up showed that the complete cure rate was as high as 94.4% after the follow-up (OR=106.81, 95% CI=39.08-291.88,  $I^2$ =0%, P=0.71).

**Conclusions:** Willis covered stent is feasible, safe, and effective in the treatment of intracranial pseudoaneurysm.

**KEYWORDS:** Intracranial pseudoaneurysms; Willis covered stent; Systematic review; Meta-analysis; Internal carotid artery; Endoleak; Neurosurgery

#### Significance

We used meta-analysis to explore the best method for the treatment of intracranial pseudoaneurysms, and found that Willis covered stent is a safe and effective method for the treatment of intracranial pseudoaneurysms.

How to cite this article: Lin L, Xiang SW, Sun YL, Chen Y, Wu Z, Ning ZF, et al. Efficacy of Willis covered stent of intracranial pseudoaneurysms in the internal carotid artery: A systematic review and meta-analysis. J Acute Dis 2023; 12(5): 173-178.

Article history: Received 16 May 2023; Revision 17 June 2023; Accepted 12 October 2023; Available online 26 October 2023

<sup>&</sup>lt;sup>EC</sup>To whom correspondence may be addressed. E-mail: 302651784@qq.com (SXQ); 76067886@qq.com (WQQ); 359995801@qq.com (WGL); 595772922@qq.com (HQY)

<sup>&</sup>lt;sup>Δ</sup>These authors contributed equally.

This is an open access journal, and articles are distributed under the terms of the Creative Commons Attribution-NonCommercial-ShareAlike 4.0 License, which allows others to remix, tweak, and build upon the work non-commercially, as long as appropriate credit is given and the new creations are licensed under the identical terms. **For reprints contact:** reprints@medknow.com

<sup>©2023</sup> Journal of Acute Disease Produced by Wolters Kluwer-Medknow.

## **1. Introduction**

Intracranial pseudoaneurysms (PSAs) of the internal carotid artery are a rare disease in neurosurgery<sup>[1]</sup>. Pseudoaneurysm of the carotid artery refers to the formation of hematoma caused by artery wall damage and blood extravasation due to various reasons. The hematoma disappeared over time. Under the impact of the continuous pulsating pressure of the artery, the hematoma communicates with the arterial cavity through the artery tear and forms a pseudoaneurysm. Traumatic PSAs in the intracranial segment of the internal carotid artery are the most common type, with an incidence of about 1% of intracranial aneurysms. At present, several factors can cause PSAs, such as trauma, infection, iatrogenic cause, or malignancy, but at present, blunt trauma and severe trauma are the most common factors causing PSA<sup>[1]</sup>.

PSAs are characterized by the presence of organized hematoma and fibrosis outside the true lumen, rather than the normal vascular component, and are prone to rupture and bleeding, and other serious complications<sup>[2]</sup>. PSA is formed when the artery wall completely ruptures, resulting in an extravascular hematoma connected to the ruptured artery. Thus, PSA is difficult to manage surgically due to its fragility, fusiform shape, and lack of a true neck. PSAs usually occur near pseudocysts. Pseudocysts can be transformed into PSAs by direct mass action on peripheral blood vessels. With photolytic enzymes, a pseudoaneurysm eats away at and connects to a blood vessel, forming a large pseudoaneurysm.

In recent years, microsurgical treatment has been transformed into endovascular treatment, which can effectively protect the parent artery and reduce morbidity and mortality[3]. Microsurgical techniques have recently been shown to have advantages over traditional surgical procedures. Coil embolization or bare stenting or double bare stenting with or without coil embolization demonstrated immediate and short-term success in the treatment of internal carotid artery (ICA)-preserved traumatic PSAs. The use of 4-6 coils and bare stents does not always rule out pseudo malformations in the lumen of the mother vessel. It is less invasive, and its advantages are especially evident when surgery is contraindicated for various reasons. However, vascular surgery has a higher risk of intraoperative fatal bleeding and/or large vessel occlusion[4]. Willis covered stent (WCS) is a balloon dilating stent specially made for intracranial vessels[5], which can prevent blood from flowing into the aneurysm cavity and retain the parent artery, thus restoring the normal vascular morphology, and is a promising device for intracranial aneurysm treatment. When real-time angiography detected residual internal leakage, balloon reflation was performed proximal and distal to the stent at 8 atmospheric pressure to ensure maximum stent expansion, thereby improving stent stability and preventing internal leakage.

For a long time, WCS has been reported as an effective method for the treatment of internal carotid aneurysms, with good safety and short-term efficacy, but its application in PSAs has only been discovered in recent years. Therefore, we performed a meta-analysis to evaluate the application effect of WCSs in PSAs.

## 2. Subjective and methods

## 2.1. Search strategy

A comprehensive search was conducted using MEDLINE, PubMed, and EMBASE for research published in the period from 1990 to 2022. We used key search terms to generate search expressions, {["aneurysm, false" (MeSH Terms) OR ["aneurysm" (All Fields) AND "false" (All Fields)] OR "false aneurysm" (All Fields) OR ["false" (All Fields) AND "aneurysms" (All Fields)] OR "false aneurysms" (All Fields) OR ["aneurysm, false" (MeSH Terms)] OR ["aneurysm" (All Fields) OR ["aneurysm, false" (MeSH Terms)] OR ["aneurysm" (All Fields) OR "false" (All Fields)] OR "false aneurysm" (All Fields) OR "pseudoaneurysm" (All Fields)]} AND [willis (All Fields) AND covered (All Fields) AND ["stents" (MeSH Terms) OR "stents" (All Fields) OR "stent" (All Fields)], which helped us to screen out 202 articles in total. All literature retrieved had no language limitation. This meta-analysis was based on the PRISMA statements.

## 2.2. Inclusion and exclusion criteria

Inclusion criteria were as follows: 1) study sample >10 patients, 2) all patients were treated with WCSs only, and 3) PSAs formation was confirmed. The exclusions were as follows based on the results of angiography: 1) complete exclusion, no residual cavity, and no internal fistula; 2) incomplete exclusion, residual aneurysm cavity, and internal fistula.

#### 2.3. Data extraction

Two radiologists independently reviewed and extracted complete data from all studies, including demographic details, whether WCSs were used, the size of PSAs, technical and clinical success rates, the incidence of postoperative internal leakage, rebreeding rates, complications, and mortality. If there is any inconsistency, it should be agreed upon after discussion with a third reviewer.

## 2.4. Quality assessment

The quality assessment tool of the NIH case series was used to assess the quality of the selected studies[6]. Two radiologists independently reviewed the studies using the NIH Research Evaluation Tool.

## 2.5. Outcomes

The main outcome was complete cure rate.

#### 2.6. Statistical analysis

RevMan5.2 software was used. We pooled data using a randomeffects meta-analysis of weighted average differences and a P=0.05as a significance setting. Dichotomous variables were represented by odds ratio, representing 95% confidence intervals (*CI*).  $I^2$  statistics were used to evaluate the heterogeneity of individual study results. The random effect model was used when  $I^2>50\%$ , while the fixed effect model was used when  $I^2<50\%$ . Funnel plots are used to screen for potential publication bias.

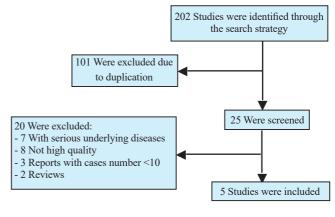

Figure 1. The study flowchart.

## **3. Results**

#### 3.1. Cumulative study data

A total of 202 studies were identified through the search strategy. After qualifying screening, 5 studies met the final analysis of inclusion criteria<sup>[5, 7-10]</sup> (Figure 1). These 5 studies had 116 patients. All included studies were case-control study design (Table 1).

## 3.2. Combined technical success rate of WCSs in PSAs

The experimental groups in the selected studies showed a combined technical success rate of 81.03% (95% *CI*=9.39-35.69,  $I^2$ =79%, *P*<0.001) (Figure 2). The random effect model was used as  $I^2$ >50%.

## 3.3. Follow-up of patients with PASs after using WCSs

Although the majority of patients did not recover after the first operation, the majority of patients recovered spontaneously in the follow-up, with few bleeding and other complications. The data showed that the complete cure rate was significantly increased after using WCSs with the follow-up ( $I^2$ =0%, P=0.71, OR=106.81, P<0.001) (Figure 3). This indicates that the implantation of WCSs in the treatment of pseudoaneurysms has a significant effect.

## 3.4. Publication bias

In addition, we also use a funnel plot to evaluate publication bias, which showed that publication bias existed (Figure 4).

Table 1. Descriptive summary of the studies included in the meta-analysis for the association between the WCSs and PASs.

Author (Year)	Ref	Country	Study design	Treatment	Sample	Duration	Outcomes
				method	size		
Li et al. (2007)	[5]	China	Case-control study	WCSs	8	3 to 12 months after placement of the stent	Complete healing: 6 cases (75.0%); residual endoleak: 2 cases (25.0%)
Zhao <i>et al.</i> (2021)	[7]	China	Case-control study	WCSs	15	2013 to 2019	Complete healing: 13 cases (86.7%); Intraoperative thrombosis: 2 case (13.3%)
Wang et al. (2011)	[8]	China	Case-control study	WCSs	14	3 to 12 months after placement of the stent	Complete healing: 10 cases (71.4%); residual endoleak: 4 cases (28.6%)
Lu <i>et al.</i> (2022)	[9]	China	Case-control study	WCSs	59	June 2018 to July 2021	Complete healing: 53 cases (94.6%); residual endoleak: 3 cases (5.4%); Intraoperative thrombosis: 1 case (1.8%)
Wang et al. (2020)	[10]	China	Case-control study	WCSs	20	January 2017 to December 2019	Complete healing: 18 cases (94.7%); Intraoperative thrombosis: 1 case (5.3%)

WCSs: Willis covered stents; PAS: pseudoaneurysms.

	Experi	mental	Co	Control		Odd ratio	Odd ratio
Study or subgroup	Events	Total	Event	s Tota	al Weight	M-H, Fixed, 95%CI	M-H, Fixed, 95% <i>CI</i>
Lu D 2022	53	59	3	59	6.8%	164.89 (39.23, 693.10)	
Li MH 2007	6	8	2	8	11.1%	9.00 (0.94, 86.52)	
Wei Wang 2020	13	20	7	20	54.4%	3.45 (0.94, 12.65)	
Wu Wang 2009	10	14	4	14	25.4%	6.25 (1.21, 32.21)	
Zhao YY 2021	12	15	0	15	2.4%	110.71 (5.21, 2350.49)	→
Total (95% <i>CI</i> )		116		116	100.0%	18.31 (9.39, 35.69)	•
Total event	94		16				
Heterogeneity: Chi <sup>2</sup>							
Test for overall effe	ct. 7=8 5	3(P < 0)	001)	0.001 0.1 1 10 100			
	0.5	5 (1 <0.	001)				Favours (failure) Favours (success)

Figure 2. Forest plot of surgical success rate after Willis covered stent implantation for pseudoaneurysms treatment.

	Experi	mental	l Control		Odd ratio			Odd ratio		
Study or subgroup	Events	Total	Events	Total	Weight	M-H, Fixed, 95%CI		M–H, Fi	xed, 95%CI	
Lu D 2022	50	53	10	53	68.1%	71.67 (18.52, 277.30)				
Li MH 2007	7	8	1	8	15.0%	49.00 (2.53, 948.62)				
Wei Wang 2020	19	20	1	20	6.0%	361.00 (21.01, 6206.41)				<b>→</b>
Wu Wang 2009	13	14	1	14	8.6%	169.00 (9.52, 2999.92)				→
Zhao YY 2021	12	15	0	15	2.3%	625.00 (11.48, 34040.61)				+
Total (95%CI)		107		107	100.0%	106.81 (39.08, 291.88)				•
Total event	101		13							
Heterogeneity: $Chi^2=2.15$ , $df=4$ (P=0.71); $l^2=0\%$								0.1 1	10	1 000
Test for overall effect: $Z=9.11$ ( $P<0.001$ )								Favours (unhealed)	Favours	

Figure 3. Forest plot of cure rate after Willis covered stent implantation for pseudoaneurysms treatment.

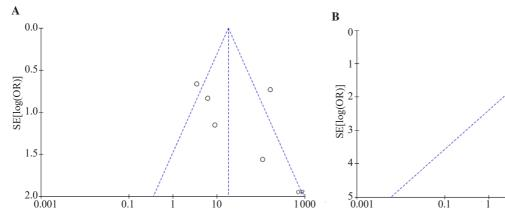

Figure 4. Funnel plot, A: surgical success rate; B: cure rate.

#### 4. Discussion

PSAs are called PSAs because they don't have trivertebra walls, media, and intima, instead, they have fibrin walls, which ultimately explains why they have coil squeezing[11]. The development and diagnosis of PASs lesions are often delayed[12-14].

Due to the lack of a normal artery wall, traditional interventional therapy is not effective in repairing the rupture, even at the expense of blocking the parent artery, and is not the best treatment. WCS is an ideal treatment with the advantages of immediate reconstruction of the normal vascular wall, retention of patency of the parent artery, and restoration of normal blood perfusion. WCS was designed by Li *et al.*[15], based on their rich experience in the treatment of cerebral aneurysms in China. WCS is the only stent system designed specifically for intracranial vessels. It is designed to seal PSAs, keep ICA open, and eliminate pathological vascular damage. To date, it has been used for the treatment of a large variety of ICA diseases<sup>[16]</sup>, including traumatic pseudoaneurysm, carotid cavernous sinus fistula after balloon treatment, coiled recurrent aneurysm, and large intracranial aneurysm<sup>[17]</sup>. With the increasing popularity of special intracranial stents, reconstruction methods are becoming more and more important in the treatment of PSAs<sup>[18]</sup>. In this meta-analysis, we searched literature on the treatment of intracranial pseudoaneurysm with WCSs, and 116 patients with intracranial

0

10

0 0 0

0

OR

1 0 0 0

pseudoaneurysm were included. Our results indicate that the device is safe and effective in the treatment of intracranial PSAs.

However, aneurysmal leakage remains a significant problem after WCS placement because of continuous blood flow in the aneurysmal sac. The aneurysm sac is filled with coils, balloons, or fluid to keep the parent artery open, but due to the lack of a true blood vessel wall, pseudoaneurysm rupture is prone to occur during surgery<sup>[19,20]</sup>. Persistent internal leakage is the main factor leading to continuous expansion or rupture of aneurysms, especially in the case of acute aneurysm rupture. The mismatch between the stent and lesion is the main cause of intraluminal leakage. Due to stent size mismatch with the mother vessel, sectional shape mismatch, possible PTFE film rupture, potential stent shortening, an uneven lumen of lesion vessels, incomplete cervical coverage of aneurysm, transient vasospasm, stent displacement, and stent rupture, WCS deployment may lead to internal leakage.

In the case of persistent internal leakage after 2-3 attempts to reinflate the balloon, the following method is used. If there was internal leakage at the distal end of the stent, the operation was stopped and angiographic follow-up was performed at least 3 months later. In the case of internal leakage at the proximal end of the stent, consider using a second covering stent. The two cover brackets must overlap by at least 3 mm, and the second bracket must be at least 0.5 mm larger than the first bracket. The patient's signs and symptoms were monitored postoperatively until discharge. In general, proximal and distal balloon reflation of the stent inhibits most direct internal leakage events. But the incidence of internal leakage is not low. Previous reports showed that the incidence of immediate internal leakage ranged from 16% to 32%[19]. A study reported that 16 cases (16/56, 28.6%) had internal leakage after initial balloon expansion[20].

WCS system has been improved on the existing stent model in terms of the stent structure, membrane thickness, stent delivery system, and stent diameter or length. This has resulted in significant improvements in stent flexibility, tractability, and radiographic opacity, and remote navigation is now possible. Despite many significant improvements, there are still some side effects. Post-stent stenosis, cerebral vasospasm caused by balloon stent expansion, and collateral closure of stent-covered artery segments are common side effects. Blood bypass stents cannot immediately remove the aneurysm from circulation, and complete occlusion could occur for weeks[21]. In addition, patients had a higher risk of rebreeding after subsequent antiplatelet therapy. Antiplatelet therapy is an important therapeutic strategy for the application of stents. Aspirin combined with clopidogrel dual antiplatelet therapy could achieve a satisfactory long-term patency effect. However, antiplatelet therapy presents a challenge when stent overlays are placed for PSAs, as the treatment may increase the risk of bleeding. Furthermore, both the stent and the parent artery can be damaged as the stent struggles through the twisting vessels<sup>[22]</sup>. Therefore, WCS navigation still requires further attention, especially in the deep curve of the intracranial vessels<sup>[23,24]</sup>. Long-term follow-ups are also needed.

Our study has several limitations. All the patients were from the same center, and there could be potential regional and ethnic selection bias. Few studies reported follow-up results. Many studies lacked important data, including arterial rebreeding (embolization *vs.* new occurrence), and complications were not graded according to standard guidelines. For future studies, larger samples and longer follow-up studies are needed.

## Conflict of interest statement

The authors report no conflict of interest.

## Funding

This work was supported by China Natural Science Funding (No. 81902937) and Hubei University of Science and Technology ENT special project (No. 2020WG06), Hubei University of Science and Technology ENT special project (No. 2) and Hubei province Key R&D plan (2022BCE011) and (No. 2020XZ30) for SDW, Hubei University of Science and Technology the Second Affiliated Hospital Scientific project (No. 2020LCZ001) and ENT special project (No. 2021WG10).

#### Data availability statement

The data supporting the findings of this study are available from the corresponding authors upon request.

## Authors' contributions

LL, XSW and CY wrote and prepared the manuscript. WZ, NZF, SDW, and WGL performed the statistical analysis. HQY, WQQ, SXQ, and SYL revised the manuscript.

#### References

- Zheng YT, Lu Z, Shen JG. Intracranial pseudoaneurysms: Evaluation and management. *Front Neurol* 2020; 11: 582.
- [2] Yi HJ, Kim KM, Ko Y, Kim YS, Oh SJ, Oh SH. Giant pseudoaneurysm in adolescent. *Childs Nerv Syst* 2006; 22(1): 8-12.
- [3] Wang W, Liang X, Chen G, Peng Y, Jialiang Z, Haocheng L, et al.

Treatment of intracranial pseudoaneurysms with a novel covered stent: A series of 19 patients with midterm follow-up. *Front Neurol* 2020; **11**: 580877.

- [4] Gupta V, Niranjan K, Rawat L, Gupta AK. Stent-graft repair of a large cervical internal carotid artery pseudoaneurysm causing dysphagia. *Cardiovasc Intervent Radiol* 2009; **32**(3): 558-562.
- [5] Li MH, Gao BL, Li YD, Fang C, Luo QY, Cheng YS, et al. A new covered stent designed for intracranial vasculature: Application in the management of pseudoaneurysms of the cranial internal carotid artery. *Am J Neuroradiol* 2007; 28(8): 1579-1585.
- [6] National Heart, Lung, and Blood Institute website. Study quality assessment. [Online] Available from: www.nhlbi.nih.gov/health-topics/ study-quality-assessment-tools [Accessed on April 4, 2022].
- [7] Zhao YY, Liu ZW, Sun RH, Pan L, Yang M, Song J, et al. The clinical efficacy analysis of treatment with a Willis covered stent in traumatic pseudoaneurysm of the internal carotid artery. *Front Neurol* 2021; 12: 739222.
- [8] Wang W, Li YD, Li MH, Gu BX, Wang J, Zhang PL. Treatment of traumatic internal carotid artery pseudoaneurysms with the Willis covered stent: A prospective study. *J Trauma* 2011; **70**(4): 816-822.
- [9] Lu D, Ma T, Zhu GM, Zhang T, Wang NB, Lei H, et al. Willis covered stent for treating intracranial pseudoaneurysms of the internal carotid artery: A multi-institutional study. *Neuropsychiatr Dis Treat* 2022; 18: 125-135.
- [10]Wang W, Liang XH, Chen GL. Treatment of intracranial pseudoaneurysms with a novel covered stent: A series of 19 patients with midterm follow-up. *Front Neurol* 2020; 11: 580877.
- [11]Haley M, Kumaria A, Lenthall R, McConachie N, Smith S, Dow G. Coughing on the coil: A case report and literature review of eight cases of endovascularly treated ICA pseudoaneurysms with coil migration into the oropharynx. *Br J Neurosurg* 2020; **29**: 1-3.
- [12]Larson JJ, Tew JM Jr, Tomsick TA, van Loveren HR. Treatment of aneurysms of the internal carotid artery by intravascular balloon occlusion: Long-term follow-up of 58 patients. *Neurosurgery* 1995; 36: 26-30.
- [13]Klein GE, Szolar DH, Raith J, Frühwirth H, Pascher O, Hausegger KA. Posttraumatic extracranial aneurysm of the internal carotid artery: Combined endovascular treatment with coils and stents. Am J Neuroradiol 1997; 18: 1261-1264.
- [14]Akiyama Y, Nakahara I, Tanaka M, Iwamuro Y, Hayashi J, Harada K, et al. Urgent endovascular stent graft placement for a ruptured traumatic pseudoaneurysm of the extracranial carotid artery. J Trauma 2005; 58:

624-627.

- [15]Li MH, Gao BL, Fang C, Gu BX, Wang W, Scotti G, et al. Angiographic follow-up of cerebral aneurysms treated with Guglielmi detachable coils: An analysis of 162 cases with 173 aneurysms. *Am J Neuroradiol* 2006; 27: 1107-1112.
- [16]Li YD, Li MH, Gao BL. Endovascular treatment of recurrent intracranial aneurysms with re-coiling or covered stents. J Neurol Neurosurg Psychiatry 2010; 81: 74-79.
- [17]Li MH, Li YD, Tan HQ, Luo QY, Cheng YS. Treatment of distal internal carotid artery aneurysm with the Willis covered stent: A prospective pilot study. *Radiology* 2009; 253: 470-477.
- [18]Ogilvy CS, Tawk RG, Mokin M, Yang X, Levy EI, Hopkins LN, et al. Stent-assisted coiling treatment of pediatric traumatic pseudoaneurysm resulting from tumor surgery. *Pediatr Neurosurg* 2011; 47(6): 442-448.
- [19]Fiorella D, Albuquerque FC, Deshmukh VR, Woo HH, Rasmussen PA, Masaryk TJ, et al. Endovascular reconstruction with the Neuroform stent as monotherapy for the treatment of uncoilable intradural pseudoaneurysms. *Neurosurgery* 2006; **59**(2): 291-300.
- [20]Bush RL, Lin PH, Dodson TF, Dion JE, Lumsden AB. Endoluminal stent placement and coil embolization for the management of carotid artery pseudoaneurysms. *J Endovasc Ther* 2001; 8(1): 53-61.
- [21]McAuliffe W, Wenderoth JD. Immediate and midterm results following treatment of recently ruptured intracranial aneurysms with the Pipeline embolization device. *Am J Neuroradiol* 2012; **33**(3): 487-493.
- [22]Lee BH, Kim BM, Park MS, Park SII, Chung EC, Suh SH, et al. Reconstructive endovascular treatment of ruptured blood blister-like aneurysms of the internal carotid artery. J Neurosurg 2009; 110(3): 431-436.
- [23]Ma L, Xu JC, Yan S, Feng H, Han HJ, Tan HQ, et al. A single-center experience in the endovascular treatment of carotid siphon aneurysms using the Willis covered stent: A retrospective analysis. *J Neurointerv Surg* 2018; **10**(12): 1197-1202.
- [24]Liu Y, Yang HF, Xiong ZY, Zheng J. Efficacy and safety of Willis covered stent for treatment of complex vascular diseases of the internal carotid artery. *Ann Vasc Surg* 2019; **61**: 203-211.

## **Publisher's note**

The Publisher of the Journal remains neutral with regard to jurisdictional claims in published maps and institutional affiliations.