



REVIEW ARTICLE

Retroaortic Left Renal Vein- A Cadaveric Study

Author: Arundhati S Walwadkar¹

Co Authors: Krishnamurthy N²

^{1,2}PG studies in Department of Shareera Rachana, SDM college of Ayurveda and Hospital, Udupi, KA, India

ABSTRACT

Left renal vein is about 7.5cm long. It passes across the posterior abdominal wall posterior to the body of pancreas and splenic vein and near its end, lies in front of the aorta to open in inferior vena cava just below the superior mesenteric artery origin. It is located at the left renal artery level i.e., in between first lumbar and second lumbar vertebrae. In this case, the left renal vein united with the inferior vena cava at a lower level-third lumbar vertebra by crossing behind the abdominal aorta. Retroaortic left renal vein passes posterior to the abdominal aorta and is an uncommon condition. Retroaortic left renal vein compression between the aorta and the vertebrae is known to cause urological complications such as varicocele, hematuria and ureteropelvic junction obstruction. It is of great surgical importance for a left renal surgery.

Key Words Third lumbar vertebra; Abdominal aorta; Hematuria; Varicocele

Received 18thApril 22 Accepted 24thMay 22 Published 10th July 2022

INTRODUCTION

Renal veins are two in number Right and Left; they are large in size and are present anterior to renal arteries, and open into the inferior vena cava, nearly at right angles. They are located at the renal arteries level, i.e., amidst L1 and L2 vertebrae. The left renal vein (7.5 cm) is three times the length of the right (2.5 cm); it passes posterior to the body of pancreas and the splenic vein and near its end across the posterior abdominal wall, is anterior to the aorta, just below the superior mesenteric artery origin. The left testicular or ovarian vein enters the renal vein from below and the suprarenal vein enters it from above but nearer the midline, receiving one of the left inferior phrenic veins. The left renal vein

joins the inferior vena cava slightly superior to the right renal vein, which is located behind the descending duodenum.¹

A Retroaortic left renal vein passes behind the abdominal aorta, and its variance is a rather rare condition.²

Renal vein formation is important to understand the formation of anomaly. Early development stages, a pair of precardinal veins drain the body wall which is rostral to the developing heart, while the paired postcardinal veins drain the caudal part of body wall. The pre and postcardinal veins on each side are drained into a common cardinal vein, and ultimately into the sinus venosus of the heart tube. As the embryo grows, a range of bilateral longitudinal channels





REVIEW ARTICLE

supplements the the postcardinal veins, that anastomose with the posterior cardinal system and with each other. These channels are the subcardinal, supracardinal, azygos line. subcentral and precostal veins. The subcardinal veins undertake the drainage of the mesonephros, intercommunicate and by pre-aortic a anastomotic plexus, which later constitutes the part of the left renal vein that passes anterior to the abdominal aorta. The supracardinal veins join with each other through the medium of the azygos veins and the subcentral veins. The most rostral of the connections, along with the supracardinal-subcardinal and the intersubcardinal anastomoses, complete a venous ring, called the 'renal collar' (Figure 1), around the aorta below the superior mesenteric artery origin.³ Right renal vein is derived from the mesonephric vein which originally drains into the right subcardinal vein which joins with the inferior vena cava. Left renal vein originates from the mesonephric vein, which primarily empties into the left subcardinal vein, a small part of the left subcardinal vein and inter subcardinal anastomoses. The left renal vein has a similar

relationship as these anastomoses are positioned opposite the aorta. (Figure 1).⁴ Retroaortic left renal veins are formed when, instead of the anterior part of the renal collar, the dorsal portion persists.⁵

MATERIALS & METHODS

During routine dissection for Post Graduate scholars at Sri Dharmasthala Manjunatheshwara

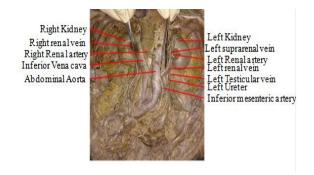

Figure 1

College of Ayurveda, Udupi, in a male cadaver variation was observed in the path of the left renal vein. Left renal vein drained in inferior vena cava by crossing posterior to the abdominal aorta. (Figure 2) It was larger in calibre and received the suprarenal vein above and testicular vein below. It joined the inferior vena cava at a lower level i.e., L3 vertebra, 3-4cm above the

RENAL COLLAR

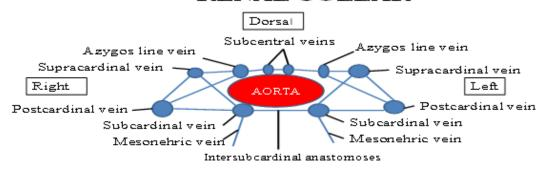

Ventral



www.ijapc.com



REVIEW ARTICLE

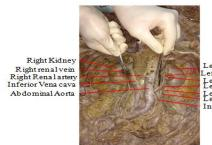

Left Kidney Left Renal a tery Left Renal a tery Left renal vem Left Testicular vein Left Ureter Inferior mesenteric a rter

Figure 2 Cadaver Findings

division of aorta where the origin of inferior mesenteric artery was seen. (Figure 2) Right renal vein had a normal course. Renal arteries were normal.

OBSERVATION AND RESULTS

A Retro aortic left renal vein was observed passing at a lower level, L3 vertebra, opening into inferior vena cava by passing behind the abdominal aorta.

DISCUSSION

Retro Aortic Left Renal Vein incidence has been stated to be nearly 0.5% to 3.7% amongst healthy population, with incidence rates of 1.7% in men and 1.6% in women respectively.⁶

Renal vein anomalies diagnosis has its importance in retroperitoneal surgery. Lack of knowledge of this situation during the retroperitoneal surgery can result in, nephrectomy, bleeding and even death. The left renal vein is lengthier and hence is the preferred vein in renal transplantation. Therefore, the path and course of the left renal vein is important to know.7

The posterior "nutcracker phenomenon" occurs when the retro aortic left renal vein is compressed between the aorta and the vertebra due to lack of space. It is stated that elevated pressure in the left renal vein is caused due to strain of the left renal vein which results in hematuria, leading to obstruction in the left kidney and venous communications. 8,9,10,11 It is well recognised that, in renal vein obstruction cases, the gonadal, ascending lumbar, adrenal, ureteral, and capsular veins are the potential collateral venous pathways. These anomalous communications between channels responsible for hematuria. In addition, increased drainage pressure can result in dilatation of the afferent venous system. In such cases, men may present with left-sided varicocele and women with pelvic congestion syndrome 12,13,14

CONCLUSION

Retroaortic left renal vein is a variation of left renal vein where it joins the inferior vena cava by crossing posterior to the abdominal aorta. Retroaortic left renal veins are formed when instead of the anterior portion of the renal collar, the dorsal portion persists. Diagnosis of the renal vein variations are necessary in retroperitoneal surgery.

Retroaortic left renal vein causes nutcracker phenomenon which leads to hematuria, left sided varicocele in men and pelvic congestion syndrome in females therefore it is clinically important.







REVIEW ARTICLE

REFERENCES

- 1. Gray, H. (1980). Gray's anatomy (36th ed.).
- P. L. Williams & R. Warwick (Eds.). Churchill Livingstone, p.762-763.
- 2. Royal, S. A., & Callen, P. W. (1979). CT evaluation of anomalies of the inferior vena cava and left renal vein. *AJR. American journal of roentgenology*, 132(5), 759–763.
- 3. Gray, H. (1980). Gray's anatomy (36th ed.). P. L. Williams & R. Warwick (Eds.). Churchill Livingstone,p.193-194

https://doi.org/10.2214/ajr.132.5.759

4. Singh, I. (2018). Human embryology (11th ed.). V. Subhadra Devi (Ed.). Jaypee brothers medical publishers (P) Ltd, p.257 5. Fluckiger, T. A., Eapen, A. S., Bhattal, G. K., & Joy, A. R. (2016). Retroaortic left renal vein – developmental and clinical implications. International Journal of Anatomical Variations, 9(1), 13-17.

https://www.pulsus.com/scholarlyarticles/retroaortic-left-renal-vein-developmental-and-clinical-implications.pdf

6. Fluckiger, T. A., Eapen, A. S., Bhattal, G. K., & Joy, A. R. (2016). Retroaortic left renal vein – developmental and clinical implications. International Journal of Anatomical Variations, 9(1), 13-17.

https://www.pulsus.com/scholarlyarticles/retroaortic-left-renal-vein-developmental-and-clinical-implications.pdf

7. Karkos, C. D., Bruce, I. A., Thomson, G. J., & Lambert, M. E. (2001). Retroaortic left renal vein

- and its implications in abdominal aortic surgery. *Annals of vascular surgery*, *15*(6), 703–708. https://doi.org/10.1007/s10016-001-0022-y
- 8. Lee, S. E., Park, D. S., Chung, S. Y., & Lee, Y. T. (2002). Retroaortic renal vein. Korean journal of urology, 43(1), 84-86.
- 9. Gibo, M., & Onitsuka, H. (1998). Retroaortic left renal vein with renal vein hypertension causing hematuria. *Clinical imaging*, 22(6), 422–424. https://doi.org/10.1016/s0899-7071(98)00067-9
- 10. Hohenfellner, M., Steinbach, F., Schultz-Lampel, D., Schantzen, W., Walter, K., Cramer, B. M., Thüroff, J. W., & Hohenfellner, R. (1991). The nutcracker syndrome: new aspects of pathophysiology, diagnosis and treatment. *The Journal of urology*, *146*(3), 685–688. https://doi.org/10.1016/s0022-5347(17)37893-x
- 11. Rudloff, U., Holmes, R. J., Prem, J. T., Faust, G. R., Moldwin, R., & Siegel, D. (2006). Mesoaortic compression of the left renal vein (nutcracker syndrome): case reports and review of the literature. *Annals of vascular surgery*, 20(1), 120–129.

https://doi.org/10.1007/s10016-005-5016-8

12. Graif, M., Hauser, R., Hirshebein, A., Botchan, A., Kessler, A., & Yabetz, H. (2000). Varicocele and the testicular-renal venous route: hemodynamic Doppler sonographic investigation. *Journal of ultrasound in medicine : official journal of the American Institute of Ultrasound in Medicine*, 19(9), 627–631. https://doi.org/10.7863/jum.2000.19.9.627



www.ijapc.com



REVIEW ARTICLE

13. Takahashi, Y., Ohta, S., Sano, A., Kuroda, Y., Kaji, Y., Matsuki, M., & Matsuo, M. (2000). Does severe nutcracker phenomenon cause pediatric chronic fatigue?. *Clinical nephrology*, *53*(3), 174–181.

14. Scultetus, A. H., Villavicencio, J. L., & Gillespie, D. L. (2001). The nutcracker syndrome: its role in the pelvic venous disorders. *Journal of vascular surgery*, *34*(5), 812–819.

https://doi.org/10.1067/mva.2001.118802