Rehabilitation of Completely Edentulous Xerostomic Patient with Functional Salivary Reservoir

Dr Manisha Khanna¹, Dr Shefali Singla², Dr Jyoti Yadav³, Dr. Neha Gaur⁴

DOI: https://doi.org/10.5281/zenodo.8362105

Dr Harvansh Singh Judge Institute of Dental Sciences and Hospital, Panjab University, Chandigarh

A

60 year old female patient reported to the department with loose denture and dry mouth. Patient had undergone radiotherapy for SCC of floor of the mouth 1 year back.

Treatment Plan: Complete denture fabrication with functional salivary reservoir in maxillary denture

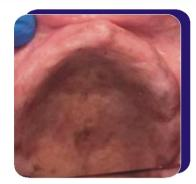

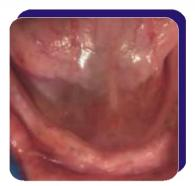

Intra-oral photograph of shiny and dry completely edentulous maxillary and mandibular arch

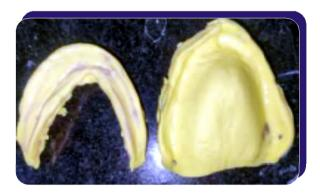

Primary impression made using algniate

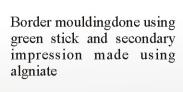

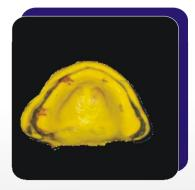



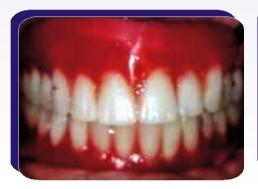

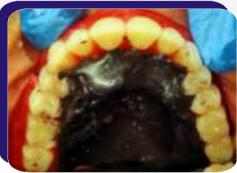

Try-in done and palatogram obtained

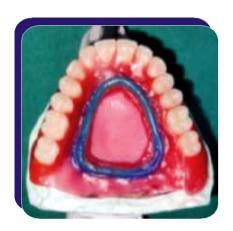

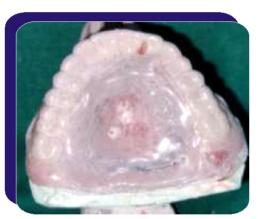

Reservoir boundary made using sprue wax and index made using bioplast sheet

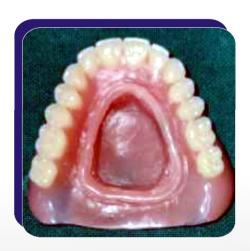

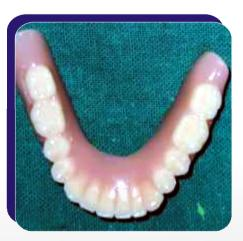

Cured complete dentures

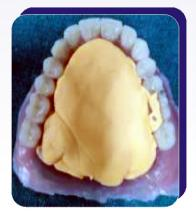



Reservoir index made and reservoir lid made using soft bioplast sheet

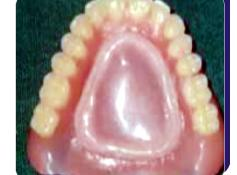

Reservoir lid adapted over cured denture

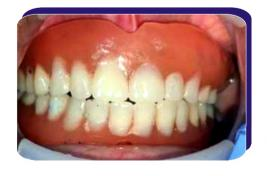

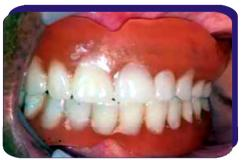

Insertion of denture

Main advantage of using this technique of functional reservoir is slow and sustained release of saliva during functional movements like tongue movement, sucking and swallowing along with easy cleaning of the reservoir. The reservoir space was assessed using palatogram which ensured speech clarity.