J Acute Dis 2022; 11(5): 199–201



.Iournal of Acute Disease

Case Report



doi: 10.4103/2221-6189.357459 jadweb.org

COVID-19 presentation as acute pancreatitis: A case report

Abhyuday Kumar^{1™}, A. Valiyaparambath¹, Neeraj Kumar², Amarjeet Kumar², Ajeet Kumar¹

¹Department of Anaesthesiology, AIIMS Patna, Bihar, India, 801505

ABSTRACT

Rationale: The gastrointestinal manifestations of COVID-19 include anorexia, nausea, vomiting, abdominal pain, and diarrhea. However, pancreatitis as the presentation of COVID-19 is rarely reported.

Patient's Concern: A 63-year-old COVID-19 patient presented with complaints of abdominal pain and difficulty breathing for 5 d.

Diagnosis: Contrast-enhanced computed tomography of the abdomen suggested acute interstitial pancreatitis without any biliary tract obstruction.

Interventions: The patient was resuscitated with intravenous fluids based on dynamic parameters of fluid responsiveness. The patient was started on enteral feeding, analgesics, antibiotics, dexamethasone, low molecular weight heparin, and supportive therapy.

Outcomes: The patient developed severe acute respiratory distress syndrome and died 6 days after admission.

Lessons: Management of COVID-19 in the presence of pancreatitis is challenging. Adequate early fluid resuscitation is an important aspect of medical management for COVID-19 patients with pancreatitis and restrictive strategies must be followed. Increased liver enzymes and renal dysfunction in acute pancreatitis can also limit the use of specific therapies like remdesivir. Dexamethasone, even though it has shown a beneficial effect in treating COVID-19, can have an additive effect in causing hyperglycemia in these cases. Clinicians should be aware of this atypical presentation of COVID-19 with pancreatitis and adjust their management strategies, keeping in mind the considerations for both diseases.

KEYWORDS: Pancreatitis; COVID-19; APACHE II; Remdesivir; Fluid

1. Introduction

COVID-19 commonly manifests as respiratory symptoms but may present with gastrointestinal symptoms. The gastrointestinal manifestations of COVID-19 include anorexia, nausea, vomiting, abdominal pain, and diarrhea. However, pancreatitis as the presentation of COVID-19 is rarely reported. Here we report a case of COVID-19 presenting as acute pancreatitis.

2. Case report

Informed written consent was obtained from the patient's relative. The relative of the patient has given his consent for images and other clinical information to be reported.

A 63-year-old man, whose RT-PCR test was positive for SARS-CoV-2 virus and without any comorbidities, complained of abdominal pain and difficulty breathing for 5 d when visiting the emergency room. The pain was epigastric and was associated with nausea and vomiting.

The patient did not have any history of alcohol consumption,

This is an open access journal, and articles are distributed under the terms of the Creative Commons Attribution-NonCommercial-ShareAlike 4.0 License, which allows others to remix, tweak, and build upon the work non-commercially, as long as appropriate credit is given and the new creations are licensed under the identical terms. For reprints contact: reprints@medknow.com

©2022 Journal of Acute Disease Produced by Wolters Kluwer- Medknow.

How to cite this article: Kumar A, Valiyaparambath A, Kumar N, Kumar A, Kumar A. COVID-19 presentation as acute pancreatitis: A case report. J Acute Dis 2022; 11(5): 199-201.

Article history: Received 9 August 2022; Revision 7 September 2022; Accepted 28 September 2022; Available online 14 October 2022

²Departments of Trauma & Emergency, AIIMS Patna, Bihar, India, 801505

[©]To whom correspondence may be addressed. E-mail: drabhyudaykumar@aiimspatna.org, drabhyu@gmail.com

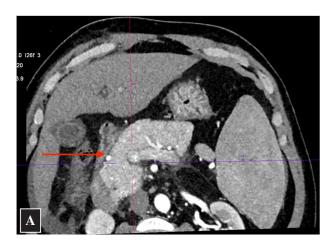

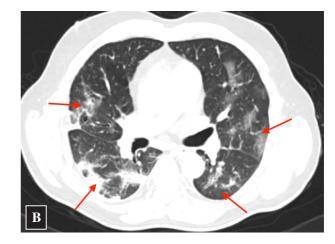

Figure 1. The CT images of a 63-year-old COVID-19 patient with pancreatitis. (A) Mild diffusely enlarged pancreas with peripancreatic fat stranding (red arrow), suggestive of acute interstitial pancreatitis. (B) Multifocal patches of discrete and confluent ground glass opacities and consolidation within apicobasal and anteroposterior gradient in bilateral lung parenchyma (red arrows).

hypertriglyceridemia, hypercalcemia, smoking, gallstone, or abdominal surgeries. The patient's vitals and blood pressure were low with a respiratory rate of 30/min (normal: 10-20/min). Oxygen saturation was maintained through anasal cannula. The abdomen was non-distended but tender.

Bilirubin, liver enzymes, serum amylase, serum lipase, and inflammatory markers of the patient were elevated (Table 1). The ultrasound of the abdomen showed mild ascites with abulky pancreas. The contrast-enhanced computed tomography (CT) of the abdomen was suggestive of acute interstitial pancreatitis without any biliary tract obstruction (Figure 1A). Bilateral ground-glass opacity and consolidation were seen in lung parenchyma with a CT severity score of 12 (Figure 1B). APACHE II score at admission was 10.

The patient was resuscitated with intravenous fluids based on dynamic parameters of fluid responsiveness, and was started on enteral feeding, analgesics, antibiotics, dexamethasone, low weight

Table 1. Blood parameters of the patient with pancreatitis.

Parameters	Normal references	Patient's values
Hemoglobin, g/dL	12.0-15.0	9.4
Total leukocyte count, $\times 10^3/\mu L$	4.0-10.0	13.4
Platelet, $\times 10^3/\mu L$	150-450	73
Total bilirubin, mg/dL	0.3-1.2	2.0
Alanine transferase, U/L	10-28	324
Aspartate transferase, U/L	<31	389
Alkaline phosphatase, U/L	30.0-90.0	315.8
Serum urea, mg/dL	13.0-43.0	32.2
Serum creatinine, mg/dL	0.70-1.30	1.03
Serum Ca, mg/dL	8.60-10.00	7.84
Serum Na, meq/L	135-145	128
Serum K, meq/L	3.5-5.0	4.6
Serum amylase, U/L	23.00-85.00	250.25
Serum lipase, U/L	0.00-160.00	365.73
Serum ferritin, ng/mL	12-285	850
Interleukin-6, pg/mL	<6.4	60
Procalcitonin, ng/mL	< 0.5	1.8
d-Dimer, μg/mL	< 0.2	7.2
Lactate cehydrogenase, U/L	230-460	1250
C-reactive protein, mg/L	0-5	160

heparin, and supportive therapy. However, the patient's oxygen requirement increased in due course, and he was put on invasive mechanical ventilation on the 3rd day. He developed severe acute respiratory distress syndrome and died on the 6th day of admission.

3. Discussion

Biliary stones and alcohol overuse are the most common causes of acute pancreatitis comprising 70%-80% of cases[1]. Other causes include trauma, surgical manipulations, and metabolic derangements. Acute inflammation of the pancreas has been reported in infections caused by human immunodeficiency virus, mumps, cytomegalovirus, coxsackievirus B, and influenza A (H1N1) Epstein-Barr virus[2]. In SARS-CoV infection (2003), the virus was detected in the lungs, liver, kidneys, intestine, and pancreas, indicating that the pancreas is a potential coronaviral target[3]. The pathogenesis of COVID-19 is mediated by angiotensin-converting enzyme-2 (ACE-2) receptors on cells. As ACE-2 receptors are highly expressed in pancreatic islets, this may be the reason for acute pancreatitis in our case[4]. A case series of 52 COVID-19 patients reported that pancreatic injury was present in 17% of patients[5]. However, the pancreatic injury was induced by modestly elevated pancreatic enzyme levels and acute pancreatitis was not present in these cases. Increased C-reactive protein level of >150 mg/dL and APACHE score ≥8 is suggestive of severe disease. Associated acute pancreatitis along with COVID-19 may be the reason for the rapid deterioration of our patient. Management of COVID-19 in the presence of pancreatitis is challenging. Adequate early fluid resuscitation is an important aspect of medical management, reducing organ failure, and in-hospital mortality in acute pancreatitis. Increased liver enzymes and renal dysfunction in acute pancreatitis can also limit the use of specific therapies like remdesivir. Hyperglycaemia is a common finding in pancreatitis mainly in severe diseases. Dexamethasone, even though

COVID-19 and pancreatitis 201

it has shown a beneficial effect in treating COVID-19, can have an additive effect in causing hyperglycemia in these cases. Clinicians should be aware of this atypical presentation of COVID-19 with pancreatitis and adjust their management strategies, keeping in mind the considerations for both diseases..

Conflict of interest statement

The authors report no conflict of interest.

Funding

This study received no extramural funding.

Authors' contributions

A.K., A.V.P., N.K., A.K., and A.K. all contributed to the concept and design of the study, clinical studies, preparation, editing and review of the manuscript. In addition, A.K. and A.V.P. defined the intellectual content, performed literature search, and acquired data.

References

- [1] Greenberg JA, Hsu J, Bawazeer M, Marshall J, Friedrich JO, Nathens A, et al. Clinical practice guideline: Management of acute pancreatitis. *Can J Surg* 2016; 59(2): 128-140.
- [2] Lankisch PG, Apte M, Banks PA. Acute pancreatitis. *Lancet* 2015; **386**(9988): 85-96.
- [3] Ding Y, He L, Zhang Q, Huang Z, Che X, Hou J, et al. Organ distribution of severe acute respiratory syndrome (SARS) associated coronavirus (SARS-CoV) in SARS patients:Implications for pathogenesis and virus transmission pathways. J Pathol 2004; 203(2): 622-630.
- [4] Ni W, Yang X, Yang D, Bao J, Li R, Xiao Y, et al. Role of angiotensin-converting enzyme 2 (ACE2) in COVID-19. *Crit Care* 2020; **24**(1): 422.
- [5] Xiao F, Tang M, Zheng X, Liu Y, Li X, Shan H. Evidence for gastrointestinal infection of SARS-CoV-2. *Gastroenterology* 2020; **158**(6): 1831-1833.

Publisher's note

The Publisher of the *Journal* remains neutral with regard to jurisdictional claims in published maps and institutional affiliations.