

Case Report Asian Pacific Journal of Tropical Medicine

doi: 10.4103/1995-7645.315892



Impact Factor: 1.94

Extensively drug-resistant Salmonella typhi causing rib osteomyelitis: A case report

Sara Iqbal¹, Humza Thobani^{2 \square}, Saulat Fatimi¹

¹Section of Cardiothoracic Surgery, Department of Surgery, Aga Khan University Hospital, Pakistan ²Medical College, Aga Khan University, Pakistan

ABSTRACT

Rationale: Salmonella (S.) typhi is a rare cause of osteomyelitis in immunocompetent adults. Extensive drug resistance (XDR) may lead to more complicated cases of *S. typhi* osteomyelitis.

Patient concern: A 55-year-old female presented with a persistent low-grade fever and a swelling on her lower left chest with a sinus discharging purulent fluid for the past 8 months. Her symptoms had been unresponsive to previous anti-microbial therapy.

Diagnosis: Rib osteomyelitis caused by XDR S. typhi.

Interventions: Surgical wound debridement, left 7th-9th rib resection and intravenous IV meropenem were done.

Outcome: Fever resolved and left-sided swelling resected without recurrence.

Lessons: The prevalence of XDR *S. typhi* is growing in South Asia and should be considered as the differential diagnosis of chronic osteomyelitis.

KEYWORDS: *Salmonella typhi*; Extensive drug resistance; Rib; Osteomyelitis; Immunocompetence

1. Introduction

Salmonella (S.) enterica serotype typhi is a pathogen endemic to South and South East Asia as well as parts of Africa. The microbe causes what is often known as enteric or typhoid fever and is a common communicable disease in these regions. It may spread hematogenously to cause osteomyelitis and is a frequent etiology of osteomyelitis in immunocompromised children, such as those with sickle cell anemia. Strains of *S. typhi* which are resistant to ciprofloxacin and ceftriaxone-the current first-line choice of antibiotics-are increasingly being reported[1]. These extensively drug resistant (XDR) strains of *S. typhi* are cause for concern due to the difficulty associated with treating them, their propensity to progress to complicated infections and the widespread prevalence of typhoid fever in endemic areas[2].

This case report is exempt from requiring ethical approval as per the regulations of the Aga Khan University Ethical Review Committee. The subject of this case report has consented to this report being openly published. To the best of our knowledge, this is one of the first reported cases of osteomyelitis of the ribs in an immunocompetent adult caused by XDR *S. typhi* resistant to ciprofloxacin and ceftriaxone.

2. Case report

This case followed a 55-year-old female with complaints of a low-grade fever and dry, non-productive cough for the past 8 months along-with a swelling on the lower left side of her chest. She had no other pre-existing ailments or comorbidities. The patient, who lived in a rural area in Quetta, Pakistan, had sought treatment from local physicians. She reported having received several courses of antibiotics however she was unable to recall their names. None of the antibiotics succeeded in alleviating her symptoms. She also had a previous blood culture, which revealed no growth of any blood-borne microorganisms. She then presented to our hospital for further management.

For reprints contact: reprints@medknow.com

terms

Article history: Received 4 January 2021 Revision 4 February 2021 Accepted 21 April 2021 Available online 25 May 2021

^{ED}To whom correspondence may be addressed. E-mail: humza.thobani@scholar.aku.edu This is an open access journal, and articles are distributed under the terms of the Creative Commons Attribution-Non Commercial-ShareAlike 4.0 License, which allows others to remix, tweak, and build upon the work non-commercially, as long as appropriate credit is given and the new creations are licensed under the identical

^{©2021} Asian Pacific Journal of Tropical Medicine Produced by Wolters Kluwer-Medknow. All rights reserved.

How to cite this article: Iqbal S, Thobani H, Fatimi S. Extensively drug-resistant *Salmonella typhi* causing rib osteomyelitis: A case report. Asian Pac J Trop Med 2021; 14(5): 231-233.

On local examination, the patient had a non-mobile, 3 cm × 3 cm, soft tissue swelling with an overlying sinus discharging purulent fluid on the anterolateral portion of her lower left chest, extending from the 7th to the 9th rib. Systemic exam was unremarkable. Bacterial culture of the purulent discharge from the mass revealed *S. typhi*. Antimicrobial sensitivity analysis showed resistance to ceftriaxone, ciprofloxacin, ampicillin, trimethoprim-sulfamethoxazole and chloramphenicol while it was sensitive to carbapenems and azithromycin. A computed tomography scan (CT scan) of chest showed marked erosion on the anterolateral portion of the 8th rib, with surrounding soft tissue thickening and inflammatory changes (Figure 1). Given these findings, a provisional diagnosis of rib osteomyelitis due to XDR *S. typhi* was made. The patient was electively admitted to the hospital for surgical debridement and resection of the lesion.

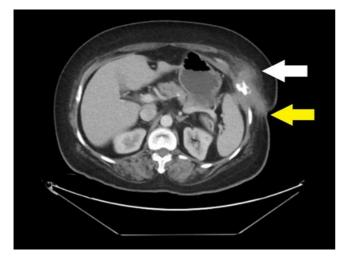

Figure 1. A CT scan axial view of the chest of a 55-year-old female who had a non-mobile, $3 \text{ cm} \times 3 \text{ cm}$, soft tissue swelling with an overlying sinus discharging purulent fluid on the anterolateral portion of her lower left chest, extending from the 7th to the 9th rib. Note the soft tissue mass on the antero-lateral portion of the left chest wall (white arrow) with a discharging sinus reaching the skin (yellow arrow).

After appropriate pre-operative preparation and optimization, the patient underwent resection of the inflamed rib-based mass under general anesthesia. Intraoperatively, an elliptical incision was made around the discharging sinus and the subcutaneous tissue around the swelling was excised. A thick, inflamed mass involving the anterolateral segments of the left 7th-9th ribs was identified and excised along with the diaphragmatic segment adherent to the internal surface of 8th rib and the overlying serratus anterior and intercostal musculature. The diaphragm was repaired, and the chest wall defect closed by suturing the surrounding myocutaneous flaps of the pectoralis major, serratus anterior and external oblique muscles. The resected samples were sent for histopathology and culture. Postoperatively, the patient was managed on 1 000 mg WMeropenem every 8 hours and 1 000 mg oral azithromycin once a day after consultation with our hospital's infectious disease service. The culture confirmed XDR *S. typhi* as the cause of the osteomyelitis while acid fast bacilli cultures showed no growth.

The patient was discharged after an uneventful 4-day hospital stay, with instructions to continue the oral azithromycin for 2 days and IV meropenem for 4 days. She made a full recovery with no significant complaints and no recurrence of her initial mass on 3-month follow-up.

3. Discussion

Osteomyelitis of the ribs is an extremely rare complication of *S. typhi*. Such infections predominate in immunocompromised children and usually occur in the metaphysis of long bones[3], with very few reported cases in the ribs of an immune-competent adult[4,5]. What makes this case particularly interesting is that the osteomyelitis was caused by a strain of XDR *S. typhi*-a worrying new pathogen first reported in the city of Hyderabad in Pakistan in 2016[6]. Due to the ineffectiveness of first line antibiotics (ciprofloxacin and 3rd generation cephalosporins) in treating XDR *S. typhi*, it has been clinically associated with a higher patient morbidity and more severe complications[7]. This is similar to our own case, wherein the patient's infection had persisted and eventually metastasized to the rib in spite of her receiving prior treatment.

The challenge of treating XDR *S. typhi* is particularly evident in lower-middle income countries such as Pakistan where healthcare is largely delivered in small rural centers with limited diagnostic capabilities. Our tertiary care institution had the capability to process the blood cultures, antimicrobial sensitivity analyses and other various diagnostic tests required to treat patients. However, such resources are often not available throughout the country, leading to mismanaged cases of XDR *S. typhi*, prolonged infections and further proliferation and spreading of the disease, as seen with our patient. To make matters worse, strains with decreased susceptibility to azithromycin have been reported recently-indicating that more resistant strains of *S. typhi* will likely arise in the near future[8].

We demonstrated that aggressive surgical debridement combined with carefully targeted antimicrobial therapy can successfully treat XDR *S. typhi* osteomyelitis of the ribs and prevent recurrence of the infection. Furthermore, the early identification and appropriate treatment of XDR strains is crucial, especially given the high reported prevalence of XDR *S. typhi*[9], in order to avoid complications such as the one we reported. In addition, while treatment for *S. typhi* is likely to become increasingly difficult, significant steps have been made towards its prevention with the development of typhoid conjugate vaccines. These have been found to be immunogenic in children and provide a long-term immune response without the need for frequent revaccinations^[8]. As XDR *S. typhi* spreads through densely populated urban areas in Pakistan and India, the case for widespread vaccination only grows stronger. However, as infections and their associated resistances continue to proliferate, physicians across the country are set to face an increasingly difficult task fighting off what was once an easily manageable illness.

Conflict of interest statement

The authors declare that there is no conflict of interest.

Authors' contributions

SI conceptualized this case report and provided all relevant case details. SI and HT participated in writing the manuscript and collecting patient data. SF provided mentorship and oversight, expert professional feedback and reviewed/edited the final manuscript.

References

 Akram J, Khan AS, Khan HA, Gilani SA, Akram SJ, Ahmad FJ, et al. Extensively drug-resistant (XDR) typhoid: Evolution, prevention, and its management. *Biomed Res Int* 2020; **2020**: 6432580. doi: 10.1155/2020/6432580.

- [2] Qamar FN, Yousafzai MT, Dehraj IF, Shakoor S, Irfan S, Hotwani A, et al. Antimicrobial resistance in typhoidal *Salmonella*: Surveillance for enteric fever in Asia project, 2016-2019. *Clin Infect Dis* 2020; **71**(Suppl 3): S276-S284. doi: 10.1093/cid/ciaa1323.
- [3] Mathuram A, Rijn RV, Varghese GM. Salmonella typhi rib osteomyelitis with abscess mimicking a 'cold abscess'. J Glob Infect Dis 2013; 5(2): 80-81. doi: 10.4103/0974-777X.112271.
- [4] Khan I, Mufti AJ, Khan MM, Khan A, Afridi H, Jan H. Salmonella osteomyelitis of ribs. J Ayub Med Coll Abbottabad 2018; 30(4): 605-607.
- [5] Wilson G, Prabhu N, Easow JM, Mukhopadhyay C. Ciprofloxacinresistant *Salmonella enterica* serotype typhi in a patient with osteomyelitis of the rib. *Med J Malaysia* 2005; **60**(5): 667-669.
- [6] Saeed N, Usman M, Khan EA. An overview of extensively drugresistant *Salmonella typhi* from a tertiary care hospital in Pakistan. *Cureus* 2019; **11**(9): e5663. doi: 10.7759/cureus.5663.
- [7] Chatham-Stephens K, Medalla F, Hughes M, Appiah GD, Aubert RD, Caidi H, et al. Emergence of extensively drug-resistant *Salmonella typhi* infections among travelers to or from Pakistan-United States, 2016-2018. *MMWR Morb Mortal Wkly Rep* 2019; **68**(1): 11-13. doi: 10.15585/ mmwr.mm6801a3.
- [8] Andrews JR, Qamar FN, Charles RC, Ryan ET. Extensively drugresistant typhoid-Are conjugate vaccines arriving just in time? *N Engl J Med* 2018; 379(16): 1493-1495. doi: 10.1056/NEJMp1803926.
- [9] Yousafzai MT, Qamar FN, Shakoor S, Saleem K, Lohana H, Karim S, et al. Ceftriaxone-resistant *Salmonella typhi* outbreak in Hyderabad City of Sindh, Pakistan: High time for the introduction of typhoid conjugate vaccine. *Clin Infect Dis* 2019; **68**(Suppl 1): S16-S21. doi: 10.1093/cid/ ciy877.