Impact Factor:	ISRA (India) ISI (Dubai, UA GIF (Australia JIF	· · · · · · · · · · · · · · · · · · ·	SIS (USA) РИНЦ (Russ ESJI (KZ) SJIF (Moroco	= 8.716	ICV (Poland) PIF (India) IBI (India) OAJI (USA)	$= 6.630 \\= 1.940 \\= 4.260 \\= 0.350$
		50.52 /TLA G		QR – Issue	QI	R – Article
International S Theoretical &		urnal	回 <i>从</i> 梁朝 漢朝			
<ul><li><b>p-ISSN:</b> 2308-4944 (print)</li><li><b>Year:</b> 2019 Issue: 12</li></ul>	<b>Volume:</b> 80				ő.ű	ę,
<b>Published:</b> 29.12.2019	http://T-Science	e.org				

## Khasan Khalikovich Khushnazarov

Tashkent Institute of Advanced Medical Senior lecturer of department "Oncology with a course in ultrasound" Tashkent, Uzbekistan

Yashnar Mamasalievna Mamadalieva Tashkent Institute of Advanced Medical MD, Professor of department "Oncology with a course in ultrasound" Tashkent, Uzbekistan

# MODERN COMPLEX OF ECHOGRAPHIC DIAGNOSIS OF FOCAL THYROID FORMATIONS

**Abstract**: The article presents the results of a study of 146 patients with focal thyroid formations. Based on the modern complex ultrasound examination of patients, the main specific diagnostic criteria were determined, the use of which allows the detection of echographic signs of thyroid cancer in the early stages. It found that a comprehensive ultrasound study, including B-mode, EDC, CDK, spectral Doppler and elastography, improves the quality of the study and the early detection of thyroid cancer.

*Key words:* focal formations, thyroid gland, comprehensive ultrasound examination. *Language:* English

*Citation*: Khushnazarov, K. K., & Mamadalieva, Y. M. (2019). Modern complex of echographic diagnosis of focal thyroid formations. *ISJ Theoretical & Applied Science*, *12* (80), 124-129.

Soi: <u>http://s-o-i.org/1.1/TAS-12-80-24</u> Doi: crossed <u>https://dx.doi.org/10.15863/TAS.2019.12.80.24</u> Scopus ASCC: 2730.

## Introduction

In endocrine pathology, thyroid diseases take the second place in their prevalence. Focal formations found in 30-50% of people in the population, most of these formations represented by nodular proliferating colloid goiter. Up to 5-10% of focal formations represented by various types of carcinomas, 90% of which are highly differentiated follicular cancer [2, 9, 14]. In this regard, today the issues of early and differential diagnosis of nodular formations of the thyroid gland are relevant. A special place at the present stage held by the high information content of ultrasound imaging, which allows the use of ultrasound imaging to diagnose diseases in the early and even preclinical stages of the disease. [1,11,14,22,24]. Leading specialists endocrinologists noted the versatility and high information content of ultrasound at all stages of diagnosis and treatment, as well as after surgery or during follow-up [3,14,22,23].

Increases in risk factors, a high probability of malignant changes in benign formations, a tendency

to the occurrence of latent forms of cancer, and the peculiarity in the mild severity and no specificity of the clinical symptoms of the tumor attach particular importance to the problem. Unfortunately, even when using the latest ultrasound technologies in attempts to classify echographic semiotics and systematize the data when differentiating ultrasound signs of thyroid cancer and morphological forms of cancer, the question is still considered open, and the problem is relevant [1,9,14,22]. The introduction of innovative technologies opens up new prospects in the refinement diagnostics of nodular formations [2,3,5,24]. A new direction in ultrasound diagnostics is elastography - a non-invasive method of ultrasound diagnostics, with which it is possible to study such physical properties of tissue as rigidity. Modern elastography represented by two main techniques: compression and shear wave elastography. However, the role and place of highsonography not well understood tech is [1,11,22,23,24].

	ISRA (India)	= <b>4.971</b>	<b>SIS</b> (USA) $= 0$	0.912	ICV (Poland)	= 6.630
Impost Fostor	ISI (Dubai, UAI	E) = <b>0.829</b>	<b>РИНЦ</b> (Russia) =	0.126	<b>PIF</b> (India)	= 1.940
<b>Impact Factor:</b>	<b>GIF</b> (Australia)	= 0.564	<b>ESJI</b> (KZ) $=$	8.716	IBI (India)	= 4.260
	JIF	= 1.500	<b>SJIF</b> (Morocco) =	5.667	OAJI (USA)	= 0.350

**Aim of research**. Improving the differential and clarifying diagnostics of focal thyroid formations with multipara metric ultrasound.

## Methods of research

Under the supervision were 146 patients referred for ultrasound to clarify the nature of nodular formations in the thyroid gland. The age of patients ranged from 18 to 72 years. Among the examined patients, men and women were 55 (38%) and 91 (62%), respectively.

Ultrasound was performed on modern ultrasound machines HI VISION Preirus (Hitachi Medical Corporation, Japan), Samsung-Medison WS 80 AC ELITE (South Korea), Logiq S8 XD clear GE Healthcare (USA), MINDRAY DS-8 (China) and " MINDRAY DS-70 "(China) with a frequency range of the linear sensor 5-13 MHz, providing real-time visualization of the gray scale, obtaining the characteristics of Doppler studies, elastography. Ultrasound examination was performed according to the standard method with seroscale examination, Doppler ultrasound (CDC, EDC, spectral Doppler), as well as the elastography mode (compression and shear wave elastography), with which the stiffness of focal thyroid gland formations was assessed.

Patients were divided into 4 groups:

Group 1 (n = 38) included patients whose examination revealed a lesion with a diameter of up to 10 mm. Patients in this group were under follow-up for 5 to 10 months.

Group 2 (n = 38) consisted of patients whose examination revealed nodes with a diameter of more than 10 mm, and morphologically the analysis did not indicate a malignant tumor.

Group 3 (n = 35) underwent surgical intervention of nodular formations, and the results of a morphological study gave a dubious result.

The 4th group (n = 35) consisted of patients who were operated on with subsequent verification of the malignancy of the process in the thyroid gland.

At the same time, papillary cancer was detected in 28 (19.1%), follicular cancer - in 4 (3.2%), medullary cancer in 2 (1.6%) and the primary lesion with lesions of regional lymph nodes in 1 (0.1%) of the patient.

## Results.

Research results and discussion. In 76 (52%) examined individuals, single thyroid nodules were detected, in 70 (48%), multiple nodular formations were revealed.

The defeat of the thyroid gland mainly observed in 67 (55%) women of reproductive age. The largest group, of the surveyed (n = 54) 45%, were various variants of diffuse-nodular goiter.

Of the 146 patients, 101 (69.2%) had a change in size, toward an enlarged gland, uneven contours were observed in 54 (36.8%) patients, uneven echogenicity in 77 (52.5%), and the "halo" rim 101 (69.5%), an increase in thyroid gland in 112 (77.3%), calcifications in 48 (33.1%), hypervascularization in 127 (87%) patients. Thyroid tissue of elasticity indices were above 163 kPa (normal 6.7-19.8 kPa.) In 104 (86.6%) patients from groups 3 and 4. When conducting shear wave elastography, the Ewing modulus in malignant tumors was 125.9-158.78 kPa. According to compression elastography, they characterized by blue staining with insignificant green areas (4 types of color maps) and a high stiffness coefficient.

The characteristic ultrasonic signs of the most common papillary cancer (n = 28) of the thyroid gland were: irregular shape, uneven borders, fuzzy contours, decreased echogenicity, heterogeneity of the echostructure of formation; preservation of the thyroid capsule; node hypervascularity, asymmetry, randomness, disorganization of the vascular pattern in its structure, pathological transformation of blood vessels. (Fig.1)



Impact Factor:	ISRA (India)	= <b>4.971</b>	SIS (USA) = 0.912	ICV (Poland)	= 6.630
	ISI (Dubai, UAE	() = <b>0.829</b>	РИНЦ (Russia) = 0.126	PIF (India)	= 1.940
	GIF (Australia)	= <b>0.564</b>	ESJI (KZ) = 8.716	IBI (India)	= 4.260
	JIF	= <b>1.500</b>	SJIF (Morocco) = 5.667	OAJI (USA)	= 0.350
	(H)				- 0

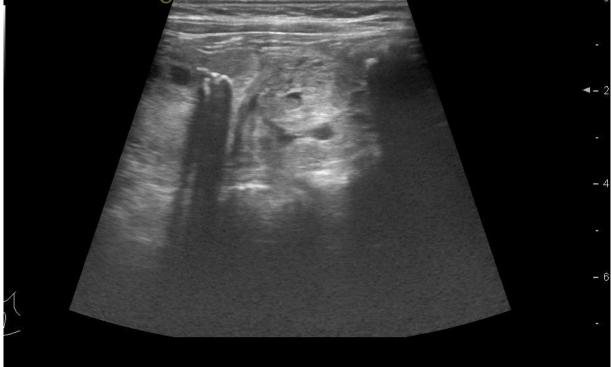

Fig. 1. Thyroid cancer. Fuzzy contours of education.Two-dimensional study in seroscale mode

Follicular cancer (n = 4) of the thyroid gland more often than other forms was characterized by hyperechoic and medium echogenicity nodes, the structure of which was also more often heterogeneous; less often than with other forms, calcifications occurred, more often - the rim of delimitation (Fig.2). Avascular and hypovascular forms were also more common.

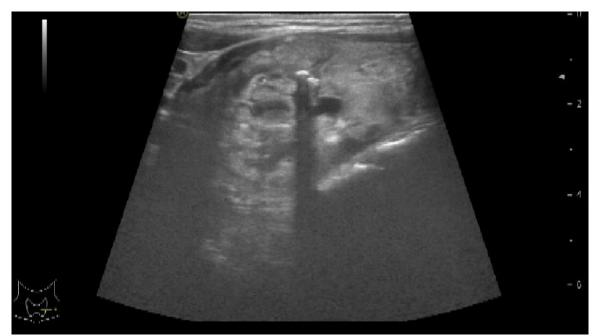

Fig. 2. Thyroid cancer. Irregular shape, uneven knot borders, small calcifications. Two-dimensional study in seroscale mode

Medullary cancer (n = 2) of the thyroid gland, in contrast to other forms, was often defined as an ovalshaped hypoechoic mass; more often, in comparison with other forms, the echostructure of the nodes was heterogeneous. Vascularization has always been high (Figure 3).



Impost Fostory	<b>ISRA</b> (India) <b>ISI</b> (Dubai, UAE)		SIS (USA) = РИНЦ (Russia) =		ICV (Poland) PIF (India)	= 6.630 = 1.940
Impact Factor:	GIF (Australia) JIF		ESJI (KZ) = SJIF (Morocco) =		<b>IBI</b> (India) <b>OAJI</b> (USA)	= 4.260 = 0.350
	UII	- 11000		0.007		- 0.000

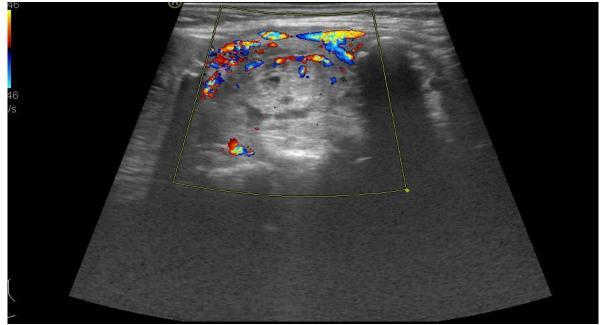

Fig. 3. Thyroid cancer. Hypervascularization of the node.In color Doppler mapping mode

When conducting elastography, the normative range was  $18.4 \pm 7.8$  kPa. In benign formations, the arithmetic mean stiffness was  $47.5 \pm 10$  kPa, which was significantly higher than the norm: (p <0.05).

Hypoechoic focal lesions during elastography, 6-15 mm in size, characterized by uniform staining in blue (Figure 4).

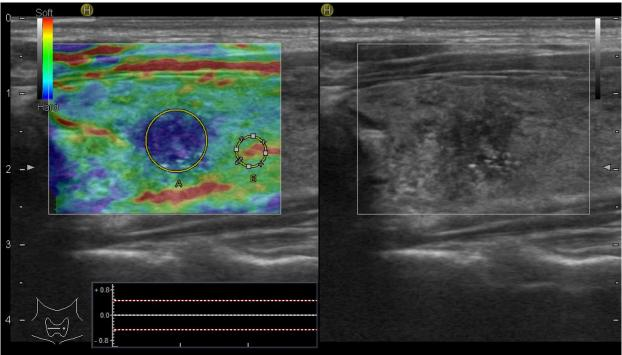

Fig. 4. Thyroid cancer. With compression elastography

When focal formations of mixed echogenicity with sizes exceeding 10 mm detected, as well as isoechoic formations with a hypoechoic rim around the periphery, the cytological and histological findings were follicular adenomas without proliferation. The formations had a mosaic staining structure with a predominance of areas of blue and several more rigid areas of green. In the 3rd group, a mixed type of mapping was revealed on the elastograms, with the predominance of hard sections stained in blue on the elastograms. The stiffness was  $169.2 \pm 24.3$  kPa, which was significantly higher than



Impost Fostory	<b>ISRA</b> (India) = <b>4.971</b> <b>ISI</b> (Dubai, UAE) = <b>0.829</b>		ICV (Poland) PIF (India)	= 6.630 = 1.940
Impact Factor:	GIF (Australia) = 0.564 JIF = 1.500	ESJI (KZ) = 8.716 SJIF (Morocco) = 5.667		= 4.260 = 0.350

normal, and significantly higher stiffness indicators than in the 2nd group (p < 0.01).

## Conclusion

Consequently, modern integrated ultrasound diagnostics of focal thyroid formations using elastography significantly increases the possibilities of early and accurate diagnosis of focal thyroid formations. In a modern ultrasound study of focal thyroid diseases, the most informative ultrasound criterion was the unevenness of the contours, an increase in volume, the presence of calcifications, hyperactive vascularization and a decrease in the elasticity of the affected tissue, and an increase in the stiffness index. Elastography is a key step in modern integrated ultrasound examination of focal thyroid lesions and contributes to a more rational definition of zones for TAPB. Only modern integrated ultrasound examination, including B-mode, EDC, CDK, spectral Doppler and elastography, taking into account the information significance of the parameters, helps to improve the quality of the study, early detection of thyroid cancer and allows you to optimize the tactics of managing these patients.

#### **References:**

- 1. Ostrovsky, K.A., et al. (2018). Adenoma a nodal form of thyroid disease. *Trends in the development of science and education*, *V. 37, No. 5*, pp. 39-44.
- Amirova, T.E., & Bobylev, D.A. (2014). Possibilities of ultrasound and scintigraphy in the diagnosis of focal thyroid lesions. *Bulletin of medical Internet conferences, Vol. 4, No. 11*, p.1223.
- Guminsky, A.M., Demidchik, Yu.E., & Kushnerov, A.I. (2011). Differential ultrasound diagnosis of tumor diseases of the thyroid gland. *Medical and biological problems of life, No 1 (5)*, pp.75-80.
- Fedotov, Yu.N., et al. (2017). Diagnosis of malignant tumors of the thyroid gland. *Fomina N.Yu, St. Petersburg University. Series 11.-Medicine.-Issue. 3.*, pp.211-215.
- Red, O.V., et al. (2008). Diseases of the thyroid gland. Ultrasound and morphological diagnostics. under the general. ed. G. A. Melnichenko (Eds.). M-in health and social development of the Russian Federation, FGU Endocrinological scientific center. Moscow.
- 6. Khitaryan, A.G., et al. (2016). *Diseases and treatment of the thyroid gland*. Rostov-on-Don.
- 7. Glushakov, R.I., et al. (2017). Thyroid diseases and the risk of non-thyroid pathology. *Kazan Medical Journal, V. 98, No. 1*, pp.77-84.
- 8. Ionova, E.A., & Abalmasov, V.G. (2008). Arterial blood supply to the thyroid gland with single nodular formations. *Ultrasound and functional diagnostics, No.* 2, pp. 37-45.
- 9. Kotlyarov, P.M., et al. (2009). Ultrasound diagnosis of thyroid disease. (p.239). Moscow: VIDAR.

- Kotova, E.V., & Shitukhina, E.V. (2018). The possibilities of ultrasound in the differential diagnosis of focal formations of the thyroid gland. *Bulletin of medical Internet conferences, V. 8, No. 3*, p.113.
- Kosyanchuk, N.M., Chernykh, A.V., & Guseva, T.V. (2015). The value of retro thyroid processes in the diagnosis and surgery of the thyroid gland. *Questions of reconstructive and plastic surgery*, *Vol. 18, No. 3 (54)*, pp. 48-52.
- 12. Mitkov, V.V., & Mitkova, M.D. (2015). Ultrasonic shear wave elastography. *Ultrasonic and functional diagnostics*, *No.* 2, pp.94-108.
- 13. Kuznetsova, E.S. (2009). Evaluation of the diagnostic accuracy of the identified ultrasound models with indicators of cytological examination. *Postgraduate doctor, V. 30, No. 3*, pp.252-258.
- 14. Mamadalieva, Y.M., & Khushnazarov, Kh.Kh. (2019). Diagnosis of focal formations of the thyroid gland using a complex of echography methods. *Journal of Blueten Association of Physicians of Uzbekistan, No. 3*, pp. 70-74.
- Markova, E.N., Bashilov, V.P., & Zubarev, A.V. (2010). 3D ultrasound as the basis of virtual surgery for thyroid nodules. *Medical journal* "SonoAce-Ultrasound", No. 20, pp.89-92.
- Maslikhina, G.A., Tyulganova, V.N., & Emelyanova, N.B. (2011). Morphological verification of thyroid diseases. *Bulletin of the Chelyabinsk Regional Clinical Hospital, No 2* (13), pp.54-55.
- Matveev, G.A., & Kopina, M.N. (2015). Ultrasound examination of the thyroid gland as a screening method for diagnosing its changes. *Scientific notes of Novgorod State University, No.* 2 (2), p.16.



Impost Fostor	<b>ISRA</b> (India) = <b>4.971</b> <b>ISI</b> (Dubai, UAE) = <b>0.829</b>		ICV (Poland) = 6.63 PIF (India) = 1.94
Impact Factor:	GIF (Australia) = 0.564 JIF = 1.500	<b>ESJI</b> (KZ) = <b>8.716</b> <b>SJIF</b> (Morocco) = <b>5.667</b>	

- 18. Muravyova, A.P., Nesterenko, Z.A., & Mosolova, M.Yu. (2018). *The use of ultrasound elastography in the diagnosis of thyroid diseases*. In the collection: Actual issues and achievements of science and education in the XXI century (natural and technical sciences) Materials of the international scientific-practical conference SIC "Volga Scientific Corporation". pp.126-131.
- 19. Odintsov, V.A. (2014). Ultrasound telemonitoring of patients with thyroid diseases. *Radiation diagnosis and therapy, No. 3*, pp. 79-82.
- 20. Soloviev, N.A., et al. (2011). Optimization of the diagnosis of thyroid cancer at an early stage in the preoperative period. *Surgeon, No* 5, pp.24-31.
- 21. Pikin, I.N., et al. (2017). Features of treatment and diagnostic tactics for compression syndrome in patients with gland benign thyroid diseases. *Taurida medical and biological messenger, V. 20, No. 3-2*, pp.221-226.
- Pulatova, I.Z., Mamadalieva, Y.M., & Khushnazarov, Kh.Kh. (2019). Elastography in the system of complex ultrasound examination of focal thyroid gland formations. *Blueten Magazine Association of Doctors of Uzbekistan, No. 3*, pp.80-85.

- 23. Khushnazarov, Kh.Kh. (2019). Modern ultrasound technology in the diagnosis of thyroid cancer. *Journal of Blueten Association of Doctors of Uzbekistan, No. 3*, pp.74-80.
- 24. Khushnazarov, Kh.Kh. (2019). The role and significance of multiparameter ultrasound in the refinement of thyroid cancer. *Blueten Journal of the Association of Doctors of Uzbekistan, No. 1*, pp.131-136.
- 25. Ito, Y., et al. (2011). A solid thyroid benign nodule that showed a significant decrease in size and ultrasonographic findings mimicking papillary carcinoma during 16-year follow-up *Endocr J., Vol. 58 (1)*, pp.7-12.
- 26. Atiq100. M.T., et al. (2011). Analysis of postoperative complications following total thyroidectomy. *Mymensingh Med. J., Vol. 20 (2)*, pp.238-244.
- 27. Paschke, R., et al. (2010). Epidemiology, pathophysiology, guideline-adjusted diagnostics, and treatment of thyroid nodules. *Med. Klin.* (*Munich*), *Vol. 105 (2)*, pp.80-87.
- 28. Pezzolla, A., et al. (2010). Incidental carcinoma in thyroid pathology: our experience and review of the literature. *Ann. Ital. Chir., Vol. 81 (3)*, pp.165-169.