

**Original article** 

**Asian Pacific Journal of Tropical Medicine** 



journal homepage: www.apjtm.org

doi:10.4103/1995-7645.254936

Impact factor: 1.634

# Antihydatic and immunomodulatory effects of Algerian propolis ethanolic extract: In vitro and in vivo study Nahla Deghbar<sup>1</sup>, Dalila Mezioug<sup>112</sup>, Touri Kahina<sup>1</sup>, Yacine-Miloud Medjdoub<sup>2</sup>, Chafia Touil– Boukoffa<sup>1</sup>

<sup>1</sup>Cytokines and NO Synthases–Immunity and Pathogeny team, Laboratory of Cellular and Molecular Biology, Faculty of Biological Sciences, University of Sciences and Technology Houari Boumediene, Algiers, Algeria

<sup>2</sup>Department of Thoracic Surgery, Mustapha Pacha Hospital, Algiers, Algeria

ARTICLE INFO	ABSTRACT	
ARTICLE INFO Article history: Received 13 October 2018 Received in revised form 12 March 2019 Accepted 20 March 2019 Available online 27 March 2019 Keywords: Cystic echinococcosis Algerian propolis Antihydatic effect Immunomodulatory effect	<b>Objective:</b> To evaluate the <i>in vitro</i> and <i>in vivo</i> effect of the Algerian propolis ethanolic extract (EEP) against <i>Echinococcus granulosus</i> ( <i>E. granulosus</i> ) infection. <b>Methods:</b> <i>In vitro</i> scolicidal activity of EEP was investigated on the protoscolices of hydatic cyst. This <i>in vitro</i> study was conducted by using an <i>in vivo</i> assay. BALB/c mice were inoculated with <i>E. granulosus</i> and treated with propolis for three months. Hydatid cysts development was assessed. Nitric oxide (NO), tumor necrosis factor alpha (TNF- <i>α</i> ) production and inducible NO synthase, NF-κB, and TNF- <i>α</i> spleen expression were estimated by Griess method and immunofluorescence respectively. <b>Results:</b> Our study revealed that EEP has a high scolicidal activity against <i>E. granulosus</i> . Ora administration of EEP decreased TNF- <i>α</i> , NF-κB and inducible NO synthase expression in the spleen tissues in the CE+EEP group, in comparison with the CE group. Concomitantly, EEI treatment caused an important systemic decrease in NO and TNF- <i>α</i> levels. These findings are associated with the reduction of CE development. <b>Conclusions:</b> This is the first report demonstrating with interest the antihydatic and immunomodulatory effects of the Algerian EEP, suggesting its therapeutic potential for the hydatid disease treatment.	

# 1. Introduction

Cystic echinococcosis (CE) is a major zoonotic infection that affects humans and domestic animals. It is caused by Echinococcus

granulosus (E. granulosus) which is a metacestode belonging to the family of Taeniidae[1,2]. Cystic echinococcosis is still endemic and considered as a severe public health concern in many regions of the world, as is the case in Algeria[3].

First author: Nahla Deghbar, Cytokines and NO Synthases-Immunity and Pathogeny team Laboratory of Cellular and Molecular Biology, Faculty of Biological Sciences, University of Sciences and Technology Houari Boumediene, Algiers, Algeria. E-mail: noha-wiwi@hotmail.fr

Corresponding author: Dalila Mezioug, Laboratory of Cellular and Molecular Biology, Faculty of Biological Sciences, University of Sciences and Technology Houari Boumedia

PB 32, El-Alia, 16111, Algiers, Algeria. Tel: +213 559731626

E-mail: mezioug\_dalila@yahoo.fr

Foundation project: This study was financially supported by Research Agency in Health Sciences ATRSS (N ° 59/DFPR/ATRSS).

This is an open access journal, and articles are distributed under the terms of the Creative Commons Attribution-NonCommercial-ShareAlike 4.0 License, which allows others to remix, tweak, and build upon the work non-commercially, as long as appropriate credit is given and the new creations are licensed under the identical terms.

For reprints contact: reprints@medknow.com

<sup>©2019</sup> Asian Pacific Journal of Tropical Medicine Produced by Wolters Kluwer- Medknow. All rights reserved.

How to cite this article: Deghbar N, Mezioug D, Kahina T, Medjdoub YM, Touil- Boukoffa C. Antihydatic and immunomodulatory effects of Algerian propolis ethanolic extract: In vitro and in vivo study. Asian Pac J Trop Med 2019; 12(3):106-116.

This parasitic disease manifests frequently as unilocular hydatid cyst(s) which can develop in many organs including liver, lung, and occasionally, kidney, spleen, bone, heart and brain[4]. The clinical evolution of these cysts is slow and in some cases asymptomatic[1].

Duration and intensity of infection as well as the variety of immunological responses to parasitic epitopes are the major factors that influence the severity and variability of the clinical expression of CE[5-7].

Because of its high efficiency, surgery is still the preferred CE treatment method. However, in many cases, it is dangerous or sometimes impossible. It also increases the risk of scolices dissemination during the surgical operation which contributes to recurrence<sup>[1,8]</sup>. Chemotherapy using benzimidazole compounds such as albendazole and mebendazole indicated in inoperable cysts and complementarily with cyst puncture, aspiration, injection of chemicals as well as respiration, and surgery treatment were subsequently introduced<sup>[2]</sup>. However, due to their different side effects, the application of these drugs has become controversial and limited<sup>[9,10]</sup>. Therefore, enormous efforts and investments have been spent attempting to discover, especially from natural resources, alternative treatment strategies and new anti-hydatid compounds which have low or no adverse effects and high potency for hydatid cyst surgery<sup>[11-13]</sup>.

In this context, we are interested in propolis which is a resinous hive product, composed of exudates of trees mixed by honey bees with enzymes, beeswax and pollen[14]. This substance is used by bees to fill gaps, cover hive walls and mummify the carcasses of external invader insects[15]. Its composition may vary qualitatively and quantitatively according to its harvest[16], the different plant sources and the collection season[17,18]. Basically, resins and balsams are the major constituents of crude propolis (50%). Other substances such as wax (30%), aromatic oils (10%), pollen (5%) and mineral and organic matter (5%) are found[19]. Till date, more than 300 chemical compounds have been identified in propolis, guaranteeing its curative effects. Among them are phenolic and flavonoic compounds[20]. Apart from its antibacterial[21], anti-inflammatory[22], antioxidant[23], hepatoprotective[24], anti-proliferative and antifungal[25,26] activities, propolis has also antiparasitic effects[27-30].

In the present work, we investigated the antihydatic and immunomodulatory effects of Algerian propolis ethanolic extract (EEP) in an experimental cystic echinococcosis. In this sense, the *in vitro* effects of EEP on the protoscoleces of *E. granulosus* (PSCs) viability and the hydatid cysts development in BALB/c mice were evaluated. In addition, TNF- $\alpha$ , NF- $\kappa$ B and iNOS expression in the spleen was analyzed and NO and TNF- $\alpha$  levels were determined.

#### 2. Materials and methods

#### 2.1. Preparation of ethanolic propolis extract

Propolis sample was harvested in May in El Bayadh (North-West of Algeria) by scraping it off from the frames of Apis mellifera hives. Propolis was extracted following the protocol described by Baltas with some modifications<sup>[31]</sup>. Propolis sample was frozen overnight at -20 °C and then crushed rapidly to obtain a homogeneous powder. Ethanol at 70% was used for the extraction. A quantity of 20 g of propolis was added to the solvent (1 v: 5 v). Kept in the dark, the solutions were stirred for 12 d at room temperature under agitation. The supernatant was filtered (filter, 2  $\mu$ m) in order to remove any residual sediment or contaminants and dried at 40 °C. Freshly isolated propolis was then dissolved in ethanol (70%) and stock solutions with a final concentration of 170 mg/mL have been obtained.

#### 2.2. Phenolic and flavonoid total contents

The phenolic total content in our propolis sample was determined based on the Folin-Ciocalteu assay as previously described by Zongo with slight changes[<sup>32</sup>]. Briefly, 0.1 mL of EEP (0.1 mg/mL) was added to 0.5 mL of Folin-Ciocalteu's reagent. 5 min later, the resulting solution was mixed with 0.4 mL of sodium carbonate (Na<sub>2</sub>CO<sub>3</sub>) solution (7.5%) and homogenized immediately. The tubes were kept for 30 min at 30 °C and the optical density was measured at 735 nm. The total content of flavonoid was determined by AlCl<sub>3</sub> colorimetric method[<sup>33</sup>]. Briefly, 1 mL of ethanolic solution of the diluted extract (0.1 mg/mL) was added to 1 mL of aluminum chloride (AlCl<sub>3</sub>) at 1%. After 10 min of incubation in the dark, the mixture absorbance was read at 435 nm.

Phenolic and flavonoic compounds concentrations were calculated using the equation obtained from the standard gallic acid [0-400 µg/mL, y=0.010 8x+0.047 6 ( $R^2$ =0.997 9)] and quercetin [0-100 µg/mL, y=0.055 1x+0.015 4 ( $R^2$ =0.999 4)] graph respectively.

#### 2.3. Evaluation of antioxidant capacity of EEP

The antioxidant capacity of our extract was evaluated using the 2,2diphenyl-1-picrylhydrazyl (DPPH) free radical method, as previously described by Wang, with slight modifications<sup>[34]</sup>. The ethanolic propolis extract was prepared at several concentrations ( $0.6 \mu g/mL$  to 500.0  $\mu g/mL$ ) in the methanol and mixed with the DPPH methanol solution (0.2 mM). The reaction mixture was gently homogenized with a vortex and incubated in the dark for 15 min. Using methanol as a blank, the optical density was measured at 517 nm. Quercetin and vitamin C were used as standards.

The scavenging rate was calculated according to the following equation:

Scavenging rate= $[(A_0 - A_1)/A_0] \times 100\%$ 

A<sub>0</sub>=the DPPH absorbance (without the EEP sample).

A<sub>1</sub>=the DPPH absorbance when the EEP sample is present.

Results were expressed as  $IC_{50}$  value that was calculated using the relationship curve between the scavenging activities (%) and the respective sample concentrations.

#### 2.4. Protoscolex collection

The PSCs were obtained, under sterile conditions, from fertile lung hydatid cysts (with no calcification and infection) of patients, after their ponction (Mustapha Pacha Hospital, Department of Surgery, Algiers, Algeria). After the elimination of the supernatant, the solution of sterile PBS (phosphate buffered saline), pH 7.5, was used to wash the PSCs and their viability was examined under a light microscope using eosin solution (0.1%). The viability of the samples was >95% at the time of experiment.

#### 2.5. In vitro scolicidal activity of EEP

In our study, three concentrations of the EEP (5, 10 and 25 mg/mL) were tested for durations of 10, 20, 30 and 60 min. These concentrations were obtained by diluting the EEP solution in a test tube containing PBS (total volume=0.5 mL). Protoscoleces were then added to the tube and kept at room temperature. At each incubation's end, the supernatant was discarded and 50 µL of eosin solution was mixed with the sediment and incubated for 5 min. The protoscoleces viability was then examined microscopically and the death rate was calculated by counting at least 300 protoscoleces. PBS, ethanol at

10% and 20% hypertonic saline have been used as negative, solvent and positive control groups respectively and the experiments were repeated 3 times.

#### 2.6. Animals

Thirty healthy BALB/c female mice (18-20 g) were purchased from Pasteur Institute (Algiers, Algeria). They were intraperitoneally infected by inoculation of 2 000 protoscoleces suspended in sterile PBS[35]. All the animals were fed ad libitum and kept under normal conditions with a dark/light cycle (12 h/12 h). Our study was approved by the Committee on the Ethics of Animal Experiments of the Thematic Research Agency in Health Sciences ATRSS (ex ANDRS), which supported our project (Code: N 43-ANDRS-2011).

#### 2.7. Acute toxicity study

Fifty healthy BALB/c female mice were split randomly into 5 groups (10 mice per group). All mice were given access to water while food was withheld for overnight prior to the treatment. They were given the ethanolic propolis extract at 1 000, 2 000, 3 000 and 4 000 mg/kg body weight concentrations while normal control group received hydroalcoholic solution at 20% used as gavage vehicle. The survival of mice as well as side effects were observed for 14 d.

### 2.8. Therapeutic trials

To estimate the Algerian EEP therapeutic effects during experimental echinococcosis, the animals were assigned randomly into 3 groups (10 mice per group): Group 1 (Ctrl) served as normal control and received tap water for three months and an intraperitoneal injection with PBS at the time point of infection. Group 2 (CE) served as hydatidosis control and received intraperitoneal injection of 2 000 viable hydatid protoscoleces suspended in 200  $\mu$ L of sterile phosphate buffered saline solution. Group 3 (CE+EEP) was treated by daily intragastric administration of 100 mg/kg of EEP (from the 10th day after protoscoleces inoculation till the 3rd month's end). During this time period, food and water intakes were daily recorded. A vehicle control (Ethanol at 2%) was confirmed to be not toxic.

# 2.9. Assessment of cyst development

At the treatment period's end, the weight of cysts taken from the

peritoneal cavity was measured. The following formula was used to determine the inhibition rate and the larval growth:

[(average cysts weight of CE group-average cysts weight of CE+EEP group)/average cysts weight of CE group] $\times$  100.

#### 2.10. Serum collection and nitrite measurement

After 3 months of infection, all the mice were anesthetized. The blood samples collected *via* cardiac puncture and put in tubes without anticoagulant were centrifuged to obtain serum, which was used for measurement of nitrite.

Nitric oxide production in serum was evaluated *via* the measurement of nitrites using Griess reaction. In brief, a volume of 50  $\mu$ L of serum was added to 50  $\mu$ L of Griess reagent (5% sulfanilamide and 0.5% napthylethylenediamine dihydrochloride dissolved in 20% HCl) and incubated for 20 min in obscurity. After incubation, the optical density was read at 543 nm and nitrite concentration was calculated using a standard curve performed with sodium nitrite [NaNO<sub>2</sub>; (0-200) µmoL/mL].

#### 2.11. Systemic cytokine levels measurement

The TNF- $\alpha$  levels in serum of mice were analyzed by using enzyme-linked immunosorbent assay (ELISA) kit (Sigma-Aldrich) according to the manufacturer's specifications.

#### 2.12. Immunohistofluorescence

At 3 months post-infection, 2 µm thick sections of spleen tissue of paraffin-embedded samples were dewaxed with xylene, and rehydrated in graded alcohols. They were then saturated by incubation (2 h) in PBS containing 5% skim milk and permeabilised with 0.1% Triton X-100 for 30 min. For the immunohistofluorescence study, the sections were labeled at 4 °C overnight with the appropriate primary: anti TNF- $\alpha$  antibody (diluted 1:100), anti-iNOS antibody (Santa Cruz Biotechnology, diluted 1:100) and anti NF- $\kappa$ B/p50 antibody (Thermo Fisher SCIENTIFIC, diluted 1:100). Finally, the anti IgG-FITC (Life Technologies, diluted 1:500) was applied to tissue sections for 2 h and then rinsed three times with PBS. 90% glycerol-PBS solution was used to cover slides which were examined under fluorescent microscope (Olympus) connected to a digital camera to take photos (×30 magnification).

#### 2.13. Statistical analysis

To express the difference among the groups, our results were analyzed by one-way analysis of variance (ANOVA) or *t*-test. GraphPad Prism 6.01 (GraphPad Inc.) and ImageJ softwares were used to perform statistical analyses and quantitative analyses of the immunofluorescence staining, respectively. Data are presented as means $\pm$ SD and *P* values of less than 0.05 were accepted as statistically significant.

### 3. Results

#### 3.1. Amount of total phenolic and flavonoid contents

In order to determine the amount of total phenolic and flavonoid contents,  $AlCl_3$  and Folin-Ciocalteu's reagents were used respectively. Results showed that EEP contains high polyphenol amount with (210.50±22.45) mg of GAE/g and flavonoid content with (16.4±3.4) mg QE/g.

#### 3.2. DPPH scavenging activity measurement

Phenolic compounds such as flavonoid and phenolic acids, because of their hydroxyl groups, are known for their antioxidant activity<sup>[36]</sup>. Thus, the extracts activity was evaluated using the DPPH free radical scavenging test. Our propolis sample gave an IC<sub>50</sub> value of (74.65±9.79) µg/mL. This value was close to the standards used in this study (10.35 µg/mL quercetin and 10.27 µg/mL vitamin C). This result indicated a notable antioxidant activity of our natural extract.

#### 3.3. In vitro scolicidal activity of EEP

Propolis has shown significant scolicidal activity against *E. granulosus.* Indeed, at all tested concentrations, its ethanolic extract has demonstrated a great effectiveness against protoscoleces. The results of the mortality rate of PSCs after incubation with different concentrations of EEP are summarized in Table 1.

From this table we noticed that the concentration of EEP that has given 100% of mortality rate in shorter time (10 min) was 25 mg/mL. Similarly, the same rate of mortality has been observed after 60 and 30 min of exposure to 5 and 10 mg/mL of propolis concentrations, respectively (Table 1). These results demonstrated that EEP at lower concentrations induced a delayed scolicidal effect.

 Table 1. Scolicidal effect of EEP at the concentrations of 5, 10, 25 mg/mL

after 10, 20, 30 and 60 min of incubation with E. granulosus.

Concentration (mg/mL)	Exposure time (min)	Mean of mortality rate (%)
25*	10	100.000±00.000
	20	100.000±00.000
	30	100.000±00.000
	60	100.000±00.000
10*	10	74.410±9.820
	20	97.390±2.670
	30	100.000±00.000
	60	100.000±00.000
5*	10	26.050±3.860
	20	57.600±1.000
	30	80.100±10.580
	60	100.000±00.000
Ethanol at 10%*	10	3.910±1.680
	20	4.520±0.014
	30	5.030±0.290
	60	5.420±0.930
PBS	10	2.250±0.410
	20	3.680±0.200
	30	5.120±1.160
	60	5.740±0.010
20% Hypertonic saline*	10	100.000±00.000
	20	100.000±00.000
	30	100.000±00.000
	60	100.000±00.000

\**P*<0.05 compared to negative control. Values are expressed as the mean±SD (*n*=3).

The scolicidal effects of EEP were statistically significant (P<0.05) for the 3 concentrations used in this study, compared to the control group (PBS). In addition, the *in–vitro* vitality/viability evaluation of protoscoleces after treatment with EEP extract indicated a significant loss in the viability and morphological tegumental destruction leading to protoscoleces disintegration (Figure 1).

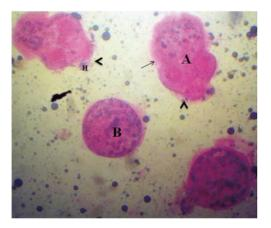

**Figure 1.** Dead protoscoleces exposed to EEP and 0.1% eosin solutions ( $\times$ 40 magnification).

A: Evaginated PSC; B: Invaginated PSC; H: Hooks; Arrow: Altered tegument; Arrowhead: Loss of hooks.

Control protoscoleces placed in PBS and ethanol at 10% remained viable after 60 min of incubation. Their structure was not affected during the experimental period. They had rapid movements and most of them appeared invaginated and turgid (Figure 2).

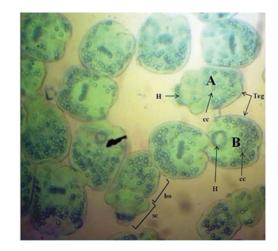

**Figure 2.** Live protoscoleces after exposure to 0.1% eosin solution (×40 magnification).

A: Evaginated PSC; B: Invaginated PSC; bo: Body; sc: Scolex; cc: Calcareous corpuscles; H: Hooks; Teg: Tegument.

#### 3.4. E. granulosus infection model

Three months after the intraperitoneal injection of protoscoleces, hydatid cysts were developed in all the mice with an average of 2.7 (1-7) cysts per mouse. These cysts were macroscopically visible and only located in the peritoneal cavity, primarily observed in the pancreas, liver or free in the peritonea. In our study, the used procedure permitted the infection of 100% of the mice, and a reliable and reproducible mouse infection model was therefore established.

#### 3.5. Acute toxicity study

After 14 d of the study, the mice of both the normal control (vehicle) and the treated groups did not show any signs of toxicity and no death cases were observed. Indeed, the mice's appearance and behavior remained normal throughout the experiment duration. These results indicated that our propolis extract is relatively harmless and its toxic dose could be more than 4 000 mg/kg body weight.

# 3.6. Effect of EPP on clinical parameters of secondary experimental echinococcosis

The weight of developed cysts was measured to assess the effect of

propolis treatment at a dose of 100 mg/mL. Our data revealed that EEP intragastric administration to BALB/c mice for three months has a negative effect on the hydatid cysts development. Indeed, the cysts weight decreased significantly in the propolis treated group in comparison with the untreated control group (P=0.000 2). Propolis treatment inhibited cyst growth by 73.75% in the CE+EEP group; weight (g) of cysts in untreated control water (CE) group and CE+EEP group were (11.280±6.008) g and (2.960±1.814) g respectively (Figure 3).

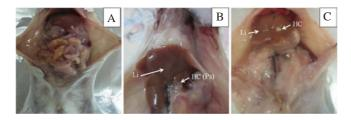

**Figure 3.** Inhibition effect of EPP on clinical parameters of secondary experimental echinococcosis.

A: Mice of the control group; B: Mice of the CE group infected with hydatid cyst (polycyst) in the liver; C: Mice of the CE+EEP group infected with hydatid cyst in the liver; HC: Hydatid cyst; Li: Liver; Pc: Polycyst.

# 3.7. Effect of EPP on systemic NO levels

We investigated the effect of propolis on NO production in secondary echinococcosis. Serum NO levels increased significantly in mice inoculated with *E. granulosus* (CE group) in comparison with its levels in non-infected mice (Ctrl group) [( $5.083\pm0.607$ )  $\mu$ M *vs.* (2.610 $\pm$ 1.003)  $\mu$ M (*P*=0.004)] (Figure 4). However, compared to the untreated-CE group, systemic NO levels have significantly decreased in CE group after oral administration of EEP [( $2.838\pm0.289$ )  $\mu$ M *vs.* ( $5.083\pm0.607$ )  $\mu$ M (*P*=0.004)] (Figure 4).

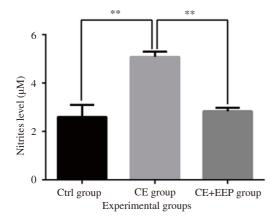

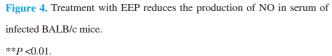

#### 3.8. Effect of EEP on in vivo cytokine production

To investigate the effect of the EEP on proinflammatory cytokine production *in vivo* during CE, systemic TNF- $\alpha$  concentrations were determined in the serum of mice (Figure 5). Our results showed that TNF- $\alpha$  levels were increased in CE group compared with the control group[(46.0±13.73) pg/mL *vs.* (29.50±17.86) pg/mL]. Interestingly, oral administration of EEP to CE group significantly decreased the levels of this inflammatory marker which was close to the Ctrl group [(18.0±13.16)pg/mL *vs.* (46.0±13.73)pg/mL (*P*=0.047)] (Figure 5). In addition, no significant difference in TNF- $\alpha$  concentrations between the Ctrl and CE+EEP groups was seen [(29.50±17.86) pg/mL *vs.* (18.0±13.16)pg/mL].

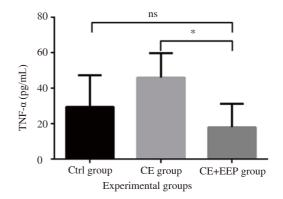

Figure 5. Treatment with EEP reduces the systemic levels of TNF- $\alpha$  in serum of infected BALB/c mice. \*P<0.05, ns: not significant.

# 3.9. Effect of propolis on the expression of iNOS, $TNF\alpha$ and $NF-\kappa B$ in spleen tissue

The effect of propolis on the expression of spleen iNOS, TNF- $\alpha$ and NF- $\kappa$ B/p50, which is evaluated by immunofluerecscence, was shown in Figure 6 and Table 2. A significantly increased iNOS, TNF- $\alpha$  and NF- $\kappa$ B/p50 immunoreactivity was observed in the CE group (in comparison with the control water group), particularly in the white pulp (*P*<0.01 for TNF- $\alpha$  staining, *P*<0.001 for iNOS and NF- $\kappa$ B/p50 staining). This immunoreactivity decreased significantly in the spleen of treated mice (Figure 6C, 6F and 6I) compared to the untreated ones (*P*<0.01 for NF- $\kappa$ B/p50 and TNF- $\alpha$  staining, *P*<0.001 for iNOS staining). None or a low iNOS, TNF- $\alpha$  and NF- $\kappa$ B/p50 expression was detected in the control group (Figure 6A, 6D and 6G; Table 2).

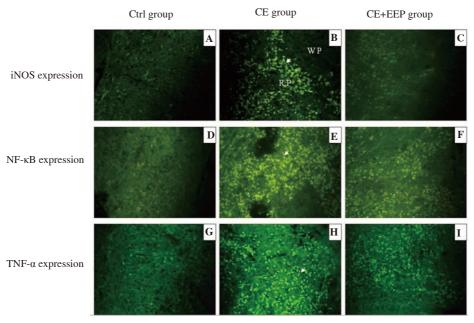

Figure 6. Representative pictures of immunofluorescence essay results.

Mice spleen tissues were stained with anti-iNOS (A-C), anti p50 NF- $\kappa$ B (D-F) subunit and TNF- $\alpha$  (G-I). (A, D, G) PBS group, (B, E, H) CE group, (C, F, I) EEP group. WP: White pulp; RP: Red pulp. The arrows indicated a high staining of iNOS, NF- $\kappa$ B/p50 and TNF- $\alpha$  in CE group; ( $\times$ 30 magnification).

**Table 2.** Percentages of iNOS, NF- $\kappa$ B and TNF- $\alpha$  expression in the sections of the spleen of the Ctrl group, CE group and CE+EEP group (%).

Antibody expression	Ctrl group	CE group	CE+EEP group
iNOS expression	0.165±0.135	7.977±2.366****	2.650±1.640 <sup>†††</sup>
NF-κB expression	0.692±0.625	12.880±2.791****	$3.271 \pm 1.458^{\dagger\dagger}$
TNF-α expression	0.294±0.048	6.785±1.826**	$1.751 \pm 1.247^{\dagger\dagger}$

Values are represented by mean±SD. <sup>\*\*\*</sup>P<0.001, <sup>\*\*</sup>P<0.01 for difference between Ctrl and CE groups. <sup>†††</sup>P<0.001, <sup>††</sup>P<0.01 for difference between CE and CE+EEP groups.

# 4. Discussion

There is a growing interest to find new agents such as medicinal plant extracts and natural products as alternative options to medicate CE, due to being easily available, inexpensive and safe (low side effects and toxicity)[37]. In this study, we focused on the antihydatic and immunomodulatory effect of EEP during cystic echinococcosis. Our data demonstrated, for the first time, that administration of propolis at 100 mg/kg for 3 months induced a high inhibitory effect on the development of hydatid cyst. Indeed, the results showed a decrease in hydatid cyst weight in CE+EEP group. In addition, lethal effects were not observed after the administration of EEP during 3 months of treatment.

Several studies have reported the propolis anti-parasitic activity against numerous parasitic species both *in vitro* and *in vivo*. In their study, Pontin *et al* have shown that Brazilian green propolis had an *in*  *vitro* and *in vivo* anti-leishmanial activity<sup>[38]</sup>. In addition, Omar *et al* have reported that Nigerian propolis was active against *Trypanosoma brucei*<sup>[39]</sup>. Our findings are also in agreement with a previous study conducted by Mahmoud reporting that propolis exhibited anti-schistosomal activity in mice<sup>[40]</sup>. More recently, Afrouzan and Algabbani demonstrated the anti-plasmodial activity of Iranian and Saudi propolis extracts *in vitro* and *in vivo* respectively<sup>[13,41]</sup>.

We suggest that the antihydatic effect observed after treatment with Algerian propolis ethanolic extract can be due to its biologically active ingredients such as phenolic compounds. It has been demonstrated that flavonoids and phenolic acid derivatives have antibacterial, antinoceceptive, antifungal, antiseptic and antiparasitic properties<sup>[42]</sup>. The analysis of our EEP showed high levels of flavonoid and polyphenol. In addition, Soltani *et al* reported that the major compounds present in Algerian propolis are phenolic compounds, flavonoids, alkaloids, saturated and unsaturated fatty acids<sup>[43]</sup>. Moreover, Moazeni *et al* suggested that caffeic acid, quercetin, gallic acid and catechin may be responsible for the anti-hydatid effect of *Zataria multiflora*<sup>[12]</sup>.

The advantages of propolis versus other herbal scolicidal agents are its antioxidant, immunostimulatory and hepatoprotective properties<sup>[44,45]</sup>. Additionally, there is little concern regarding the toxic or intensive adverse effects of propolis. Our study of acute toxicity showed that the ethanolic propolis extract had an  $LD_{50}$ higher than 4 000 mg/kg of mice. Indeed, all the animals had a similar behavior and appearance, and they didn't show any adverse

113

changes throughout the acute toxicity test duration. These results indicated that EEP's safety margin was high as the mice EEP tolerance exceeded 4 000 mg/kg of extract given orally. Arvouet-Grand *et al* have shown in their study that propolis has a low toxicity in mice with an  $LD_{50}$  ranging from 2 000 to 7 300 mg/kg[46]. In addition, Mohammadzadeh *et al* also reported that the use of 20 000 mg/kg dose of propolis extract did not cause any death or toxicity in Wistar rats[47].

In our present work, we also focused on the anti-inflammatory effect of EEP treatment during experimental hydatidosis. We reported for the first time that CE increases, in spleen tissue, TNF- $\alpha$ , NF- $\kappa$ B and iNOS expression during *E. granulosus* infection. This expression was associated with high NO levels. Similar observations found in the liver have previously been reported by Labsi *et al.* Indeed, TNF- $\alpha$ , NF- $\kappa$ B and iNOS expression increased in Kupffer and hepatocytes cells of hepatic hydatid cysts of mice[48]. In addition, the involvement of iNOS pathway was reported in hydatidosis and several protozoan and helminthic diseases[49-52].

Remarkably, oral administration of EEP decreased the immunoreactivity of TNF- $\alpha$ , NF- $\kappa$ B and iNOS in the spleen tissues of treated mice in comparison with untreated ones. Concomitantly, EEP treatment caused an important systemic decrease in NO and TNF- $\alpha$  levels. These results are associated with the reduction of CE development. It is possible that, after treatment, the inhibition of hydatid cysts growth induced the attenuation of immune cells response.

To our knowledge, this work is the first to show that administration of Algerian propolis attenuated inflammation during experimental hydatidosis. The anti-inflammatory effect of propolis in CE appears to be tightly related to the inhibition of the NF- $\kappa$ B pathway. It is well known that iNOS expression and NO production are mostly induced in macrophage *via* NF- $\kappa$ B by LPS, TNF- $\alpha$  and IL-1 $\beta$ [53,54].

The anti-inflammatory effects of propolis have been investigated in many *in vivo* and *in vitro* studies. Ertürküner SP *et al* showed that propolis treatment caused a significant reduction of ciliary body NF- $\kappa$ B/p65 expression and TNF- $\alpha$  level in LPS-induced uveitis<sup>[55]</sup>. Wang *et al* have demonstrated that propolis collected from China reduced the LPS-induced NF- $\kappa$ B expression by the inhibition of IkB phosphorylation which led to the TNF- $\alpha$  level decrease<sup>[56]</sup>. It has been also reported by Al Ghamdi *et al* that the oral administration of propolis to diabetic mice significantly decreased the plasma TNF- $\alpha$ level<sup>[57]</sup>.

It has been shown that propolis has known antioxidant properties and the extracts obtained from this natural product are able to scavenge RL and ROS like hydroxyl radicals and superoxide anions[58]. In addition, the literature reports that the antioxidant effect of propolis could be related to its flavonoids and phenolic content[59]. Our data showed that polyphenolics and flavonoids concentration was high in EPP of Algeria. It also showed a high DPPH free radical scavenging activity with an IC<sub>50</sub> value of 74.29  $\mu$ g/mL. Several teams have reported a correlation between EEP radical scavenging activity and the concentration of polyphenolic compounds[60,61]. Our results indicated that the propolis obtained from El Bayadh region has higher total polyphenolic content (210.50 mg/g) compared with other propolis extracts from the Algerian north-western regions[62]. In fact, Benhanifia et al have found that total polyphenol contents of EEP collected from 5 regions of north-western Algeria varied between 9.99 mg/g and 46.63 mg/g. These differences may be attributed to the botanical origin, the harvest year and environmental hives[63]. In addition, our results corroborate previous findings that reported the polyphenol concentrations in propolis obtained from various countries; Brazil: 232 mg/g[64], China: 43-302 mg/g[65], India: 159-269 mg/g and Iran: 31-187 mg/g[66,67].

Moreover, we explored the effect of ethanolic propolis extract on the hydatid cyst protoscoleces in various concentrations and over different time periods. Our study's results showed that the highest scolicidal activity was observed at the concentration of 25 mg/mL because 100% of mortality has been obtained in less time (10 min). In addition, all the protoscoleces were killed after 60 and 30 min of exposure to EPP at the concentrations of 5 mg/mL and 10 mg/mL, respectively. Therefore, we notice that the increase in EEP concentrations induced higher protoscolicidal activity.

The protoscolicidal effect of many plants has been reported in several studies. Indeed, Moazeni *et al* demonstrated that 100% of mortality was obtained when protoscoleces were exposed to 25 mg/mL of garlic methanolic extract for 60 min[68]. Moreover, Sambucus ebulus extract with a concentration of 100 mg/mL killed 98.6% of the protoscolices after 60 min of application[69]. However, in our study, 100% of mortality was observed after only 10 min of EEP application at the concentration of 25 mg/mL. These results suggest that EEP can constitute a source of new compounds that could be used as an effective scolicidal agent. Thus, we can conclude that EEP could be considered as a safe and potent scolicidal agent used in hydatid cyst surgery.

Collectively, our study is the first report demonstrating with interest the antihydatic and immunomodulatory effects of the Algerian EEP, suggesting its possible therapeutic role in hydatid disease treatment. Additional research is needed to fully clarify the exact mechanism by which Algerian propolis exerts its antihydatic and immunomodulatory effects.

#### **Conflict of interest statement**

The authors declare that they have no conflict of interest.

#### Acknowledgement

The authors wish to thank the surgical and technical staff of the Mustapha Pacha Hospital, Department of Thoracic Surgery of Algiers for providing cyst samples. We are grateful to the Thematic Research Agency in Health Sciences ATRSS (ex ANDRS), which supported our project (project manager: Dr. Mezioug Dalila; contract No: N° 59/DFPR/ATRSS).

#### References

- World Health Organization (WHO) informal working group on Echinococcosis. Bull WHO 1996; 74: 231-242.
- [2] Eckert J, Deplazes P. Biological, epidemiological, and clinical aspects of Echinococcosis, a zoonosis of increasing concern. *Clin Microbiol Rev* 2004; **17**(1): 107-135.
- [3] Dinkel A, Njoroge EM, Zimmermann A, Wälz M, Zeyhle E, Elmahdi IE, et al. A PCR system for detection of species and genotypes of the *Echinococcus granulosus*-complex, with reference to the epidemiological situation in eastern Africa. *Int J Parasitol* 2004; **34**(5): 645-653.
- [4] Ammann RW, Eckert JC. Cestodes. Echinococcus. Gastroenterol Clin North Am 1996; 25(3): 655-689.
- [5] Siracusano A, Ortona E, Riganò R. Molecular and cellular tools in human cystic echinococcosis. *Curr Drug Targets Immune Endocr Metabol Disord* 2002; 2(3): 235-245.
- [6] Mezioug D, Touil-Boukoffa C. Cytokine profile in human hydatidosis: Possible role in the immunosurveillance of patients infected with *Echinococcus granulosus. Parasite* 2009; 16(1): 57-64.
- [7] Mezioug D, Touil-Boukoffa C. Interleukin-17A correlates with interleukin-6 production in human cystic echinococcosis: A possible involvement of IL-17A in immunoprotection against *Echinococcus* granulosus infection. Eur cytokine Netw 2012; 23(3): 112-119.
- [8] Adas G, Arikan S, Kemik O, Oner A, Sahip N, Karatepe O. Use of albendazole sulfoxide albendazole sulfone, and combined solutions as scolicidal agents on hydatid cysts (*in vitro* study). World J Gastroenterol

#### 2009; 15(1): 112-116.

- [9] Walker M, Rossignol JF, Torgerson P, Hemphill A. In vitro effects of nitazoxanide on Echinococcus granulosus protoscoleces and metacestodes. J Antimicrob Chemother 2004; 54(3): 609-616.
- [10]Gavara CGI, López-Andújar R, Belda Ibáñez T, Ramia Ángel JM, Moya Herraiz A, Orbis Castellanos F, et al. Review of the treatment of liver hydatid cysts. *World J Gastroenterol* 2015; 21(1): 124-131.
- [11]Harris JC, Plummer S, Turner MP, Lloyd D. The microaerophilic flagellate Giardia intestinalis: *Allium sativum* (garlic) is an effective antigiardial. *Microbiology* 2000; **146**(12): 3119-3127.
- [12]Moazeni M, Larki S, Saharkhiz MJ, Oryan A, Ansary Lari M, Mootabi Alavi A. In vivo study of the efficacy of the aromatic water of Zataria multiflora on hydatid cysts. Antimicrob Agents Chemother 2014; 58(10): 6003-6008.
- [13]AlGabbani Q, Mansour L, Elnakady YA, Al-Quraishy S, Alomar S, Al-Shaebi EM, et al. *In vivo* assessment of the antimalarial and spleen-protective activities of the Saudi propolis methanolic extract. *Parasitol Res* 2017; **116**(2): 539-547.
- [14]Sforcin JM. Biological properties and therapeutic applications of propolis. *Phytother Res* 2016; **30**(6): 894-905.
- [15]Dimov V, Ivanovska N, Manolova N, Bankova V, Nikolov N, Popov S. Immunomodulatory action of propolis, influence on anti-infectious protection and macrophage function. *Apidologie* 1991; **22**(2): 155-162.
- [16]Sforcin JM, Fernandes A Jr, Lopes CA, Bankova V, Funari SR. Seasonal effect on Brazilian propolis antibacterial activity. *J Ethnopharmacol* 2000; 73(1-2): 243-249.
- [17]Castro ML, Cury JA, Rosalen PL, Alencar SM, Ikegaki M, Duarte S, Koo H. Propolis from Southeastern and Northeastern of Brazil: The influence of seasonality in antibacterial activity and phenolic composition. *Quim Nova* 2007; **30**(7): 1512-1516.
- [18]Bankova V, Dyulgerov A, Popov S, Evstatieva L, Kuleva L, Pureb O, et al. Propolis produced in Bulgaria and Mongolia: Phenolic compounds and plant origin. *Apidologie* 1992; 23(1): 79-85.
- [19]Gómez-Caravaca AM, Gómez-Romero M, Arráez-Román D, Segura-Carretero A, Fernández-Gutiérrez A. Advances in the analysis of phenolic compounds in products derived from bees. J Pharmac Bio Anal 2006; 41(4): 1220-1234.
- [20]Kartal M, Yildiz S, Kaya S, Kurucu S, Topcu G. Antimicrobial activity of propolis samples from two different regions of Anatolia. J Ethnopharmacol 2003; 86(1): 69-73.
- [21]Bankova V, Christov R, Kujumgiev A, Marcucci MC, Popov S. Chemical composition and antibacterial activity of Brazilian propolis. *Z Naturforsch C* 1995; **50**(3-4): 167-172.
- [22]Borrelli F, Maffia P, Pinto L, Ianaro A, Russo A, Capasso F, et al. Phytochemical compounds involved in the anti-inflammatory effect of

propolis extract. Fitoterapia 2002; 73(Suppl 1): S53-S63.

- [23]Russo A, Longo R, Vanella A. Antioxidant activity of propolis: role of caffeic acid phenethyl ester and galangin. *Fitoterapia* 2002; **73**(Suppl 1): S21-S29.
- [24]Seo KW, Park M, Song YJ, Kim SJ, Yoon KR. The protective effects of propolis on hepatic injury and its mechanism. *Phytother Res* 2003; **17**(3): 250-253.
- [25]Teerasripreecha D, Phuwapraisirisan P, Puthong S, Kimura K, Okuyama M, Mori H, et al. *In vitro* antiproliferative/cytotoxic activity on cancer cell lines of a cardanol and a cardol enriched from Thai *Apis mellifera* propolis. *BMC Complement Altern Med* 2012; **30**: 12-27.
- [26]Freires IA, Queiroz VC, Furletti VF, Ikegaki M, de Alencar SM, Duarte MC, et al. Chemical composition and antifungal potential of Brazilian propolis against *Candida* spp. *J Mycol Med* 2016; 26(2): 122-132.
- [27]Falcão SI, Vale N, Cos P, Gomes P, Freire C, Maes L, et al. *In vitro* evaluation of Portuguese propolis and floral sources for antiprotozoal, antibacterial and antifungal activity. *Phytother Res* 2014; 28(3): 437-743.
- [28]Olayemi KI. Therapeutic potentials of Nigerian insect-propolis against malarial parasite, *Plasmodium bergei* (Haemosorida plasmodidae). *Am J Drug Discov Dev* 2014; 4(4): 241-247.
- [29]da Silva SS, Mizokami SS, Fanti JR, Miranda MM, Kawakami NY, Teixeira FH, et al. Propolis reduces *Leishmania amazonensis*-induced inflammation in the liver of BALB/c mice. *Parasitol Res* 2016; 115(4): 1557-1566.
- [30]Mohamed AH, El-Nabi SEH, Bayomi AE, Abdelaal AA. Effect of bee venom or propolis on molecular and parasitological aspects of *Schistosoma mansoni* infected mice. *J Parasit Dis* 2016; **40**(2): 390-400.
- [31]Baltas N, Yildiz, O, Kolayli, S. Inhibition properties of propolis extracts to some clinically important enzymes. *J Enzyme Inhib Med Chem* 2016; 31(Suppl 1): 52-55.
- [32]Zongo C, Savadogo A, Ouattara L, Bassole IHN, Ouattara CAT, Ouattara AS, et al. Polyphenols content, antioxidant and antimicrobial activities of *Ampelocissus grantii* (Baker) Planch (Vitaceae): A medicinal plant from Burkina Faso. Int J Pharmacol 2010; 6(6): 880-887.
- [33]Quettier-Deleu C, Gressier B, Vasseur J, Dine T, Brunet C, Luyckx M, et al. Phenolic compounds and antioxidant activities of buckwheat (*Fagopyrum esculentum* Moench) hulls and flour. *J Ethnopharmacol* 2000; 72(1-2): 35-42.
- [34]Wang H, Gao XD, Zhou GC, Cai L, Yao WB. In vitro and in vivo antioxidant activity of aqueous extract from Choerospondias axillaris fruit. Food Chem 2008; 106(3): 888-895.
- [35]Urrea-París MA, Moreno MJ, Casado N, Rodríguez-Caabeiro F. Relationship between the efficacy of praziquantel treatment and the cystic differentiation *in vivo* of *Echinococcus granulosus* metacestode. *Parasitol Res* 2002; 88(1): 26-31.

- [36]Rice-Evans CA, Miller NJ. Antioxidant activities of flavonoids as bioactive components of food. *Biochem Soc Trans* 1996; 24(3): 790-795.
- [37]Kohansal MH, Nourian A, Rahimi MT, Daryani A, Spotin A. Ahmadpour E. Natural products applied against hydatid cyst protoscolices: A review of past to present. *Acta Trop* 2017; **19**: 385-394.
- [38]Pontin K, da Silva Filho AA, Santos FF, Silva ML, Cunha WR, Nanayakkara NP, et al. *In vitro* and *in vivo* antileishmanial activities of a Brazilian green propolis extract. *Parasitol Res* 2008; **103**(3): 487-492.
- [39]Omar RM, Igoli J, Gray AI, Ebiloma GU, Clements C, Fearnley J, et al. Chemical characterisation of Nigerian red propolis and its biological activity against *Trypanosoma brucei*. *Phytochem Anal* 2016; 27(2): 107-115.
- [40]Mahmoud TY, Rizk SM, Maghraby AS, Shaheen AA. Propolis enhances the effectiveness of praziquantel in experimental schistosomiasis: Biochemical and histopathological study. *Parasitol Res* 2014; **113**(12): 4513-4523.
- [41]Afrouzan H, Zakeri S, Abouie Mehrizi A, Molasalehi S, Tahghighi A, Shokrgozar MA, et al. Anti-plasmodial assessment of four different Iranian propolis extracts. *Arch Iran Med* 2017; 20(5): 270-281.
- [42]Hajhashemi V, Ghannadi A, Pezeshkian SK. Antinocicieptive and antiinflammatory effects of *Satureja hortensis* L. extracts and essential oil. J *Ethnopharmacol* 2002; 82(2-3): 83-87.
- [43]Soltani EK, Cerezuela R, Charef N, Mezaache-Aichour S, Esteban MA, Zerroug MM. Algerian propolis extracts: Chemical composition, bactericidal activity and *in vitro* effects on gilthead seabream innate immune responses. *Fish Shellfish Immunol* 2017; 62: 57-67.
- [44]Wali AF, Avula B, Ali Z, Khan IA, Mushtaq A, Rehman MU, et al. Antioxidant, hepatoprotective potential and chemical profiling of propolis ethanolic extract from Kashmir Himalaya region using UHPLC-DAD-QToF-MS. *Biomed Res Int* 2015; 2015: 393462.
- [45]El-Aidy WK, Ebeid AA, Sallam Ael-R, Muhammad IE, Abbas AT, Kamal MA, et al. Evaluation of propolis, honey, and royal jelly in amelioration of peripheral blood leukocytes and lung inflammation in mouse conalbumin-induced asthma model. *Saudi J Biol Sci* 2015; 22(6): 780-788.
- [46]Arvouet-Grand A, Lejeune B, Bastide P, Pourrat A, Legret P. Subacute toxicity and cutaneous primary irritation index. *J Pharm Belgique* 1993; 48: 165-170.
- [47Mohammadzadeh S, Shariatpanahi M, Hamedi M, Ahmadkhaniha A, Samadi N, Ostad SN. Chemical composition, oral toxicity and antimicrobial activity of Iranian propolis. *Food Chem* 2007; **103**(4): 1097-1103.
- [48]Labsi M, Khelifi L, Mezioug D, Soufli I, Touil-Boukoffa C. Antihydatic and immunomodulatory effects of *Punica granatum* peel aqueous extract in a murine model of echinococcosis. *Asian Pac J Trop Med* 2016; 9(3):

211-220.

- [49]Vespa GNR, Cunha FQ, Silva JS. Nitric oxide is involved in control of *Trypanosoma cruzi* induced parasitemia and directly kills the parasite in vitro. Infect Immunol 1994; 62(11): 5177-5182.
- [50]James LS. Role of nitric oxide in parasitic infections. *Microbiol Rev* 1995;59(4): 533-547.
- [51]Antsey NM, Weinberg JB, Hassanali MY. Nitric oxide in Tanzanian children with malaria: Inverse relationship between malaria severity and nitric oxide production/nitric oxide synthase type 2 expression. *J Exp Med* 1996; **184**(2): 557-567.
- [52]Touil-Boukoffa C, Bauvois B, Sancéau J, Hamrioui B, Wietzerbin J. Production of nitric oxide (NO) in human hydatidosis: Relationship between nitrite production and interferon-γ levels. *Biochimie* 1998; 80(8-9): 739-744.
- [53]Aktan F. iNOS-mediated nitric oxide production and its regulation. *Life Sci* 2004; 75(6): 639-653.
- [54]Kleinert H, Pautz A, Linker K, Schwarz PM. Regulation of the expression of inducible nitric oxide synthase. *Eur J Pharmacol* 2004; **500**(1-3): 255-266.
- [55]Ertürküner SP, Yaprak Saraç E, Göçmez SS, Ekmekçi H, Öztürk ZB, Seçkin, et al. Anti-inflammatory and ultrastructural effects of Turkish propolis in a rat model of endotoxin-induced uveitis. *Folia Histochem Cytobiol* 2016; **54**(1): 49-57.
- [56]Wang K, Ping S, Huang S, Hu L, Xuan H, Zhang C, et al. Molecular mechanisms underlying the *in vitro* anti-inflammatory effects of flavonoid-rich ethanol extract from Chinese propolis. *Evid Based Complement Alternat Med* 2013; 2013: 127672.
- [57]Al Ghamdi AA, Badr G, Hozzein WN, Allam A, Al-Waili NS, Al-Wadaan MA, et al. Oral supplementation of diabetic mice with propolis restores the proliferation capacity and chemotaxis of B and T lymphocytes towards CCL<sub>21</sub> and CXCL<sub>12</sub> by modulating the lipid profile, the pro-inflammatory cytokine levels and oxidative stress. *BMC Immunol* 2015; 16: 54.
- [58]Banskota AH, Tezuka Y, Kadota S. Recent progress in pharmacological research of propolis. *Phytother Res* 2001; **15**(7): 561-571.

- [59]Boufadi YM, Soubhye J, Riazi A, Rousseau A, Vanhaeverbeek M, Nève J, et al. Characterization and antioxidant properties of six Algerian propolis extracts: Ethyl acetate extracts inhibit myeloperoxidase activity. *Int J Mol Sci* 2014; **15**(2): 2327-2345.
- [60]Ivanauskas L, Jakstas V, Radusiene J, Lukosius A, Baranauskas A. Evaluation of phenolic acids and phenylpropanoids in the crude drugs. *Medicina (Kaunas)* 2008; 44(1): 48-55.
- [61]Kumazawa S, Nakamura J, Murase M, Miyagawa M, Ahn MR, Fukumoto S. Plant origin of Okinawan propolis: Honeybee behavior observation and phytochemical analysis. *Naturwissenschaften* 2008; 95(8): 781-786.
- [62]Benhanifia M, Mohamed WM, Bellik Y, Benbarek H. Antimicrobial and antioxidant activities of different propolis samples from north-western Algeria. Int J Food Sci Technol 2013; 48(12): 2521-2527.
- [63]Blasa M, Candiracci M, Accorsi A, Piacentini MP. Raw millefiori honey ispacked full of antioxidants. *Food Chem* 2006; 97(2): 217-222.
- [64]Alencar SM, Oldoni TLC, Castro ML, Cabral ISR, Costa-Neto CM, Cury JA, et al. Chemical composition and biological activity of a new type of Brazillian propolis: Red propolis. *J Ethnopharmacol* 2007; **113**(2): 278-283.
- [65]Ahn MR, Kumazawa S, Usui Y, Nakamura J, Matsuka M, Zhu F, et al. Antioxidant activity and constituents of propolis collected in various areas of China. *Food* 2007; **101**(4): 1383-1392.
- [66]Laskar RA, Sk I, Roy N, Begum NA. Antioxidant activity of Indian propolis and its chemical constituents. *Food Chem* 2010; **122**(1): 233-237.
- [67]Mohammadzadeh S, Sharriatpanahi M, Manoochehr H, Amanzadeh Y, Ebrahimi SES, Ostad SN. Antioxydant power of Iranian propolis extract. *Food Chem* 2007; **103**(3): 729-733.
- [68]Moazeni M, Nazer A. In vitro effectiveness of garlic (Allium sativum) extract on scolices of hydatid cyst. World J Surg 2010; 34(11): 2677-2681.
- [69]Gholami SH, Rahimi-Esboei B, Ebrahimzadeh MA, Pourhajibagher M. In vitro effect of Sambucus ebulus on scolices of Hydatid cysts. Eur Rev Med Pharmacol Sci 2013; 17(13): 1760-1765.