Rare case of hirschprung disease

Manish Pandya^{1,*}, Mo. Anish Hingora²

¹HOD, ²Resident, Dept. of Obstetrics & Gynecology, Scientific Research Institute, Surendranagar, Gujarat

***Corresponding Author:** Email: drmanish.pandya@gmail.com

Abstract

Introduction: Hirschsprung disease is a developmental disorder characterized by absence of ganglia in the distal colon, resulting in a functional obstruction.

Case Report: Here we are presenting a case report of *Hirschsprung Disease* in a viable age of fetus and sharing our experience in diagnosis and treatment of this rare entity.

Conclusion: Hirschsprung disease is diagnosed in the newborn period, but this rare entity is detectable at early stage with routine ultrasound investigations.

Keywords: Fetus, GIT, Aganglionic mega colon, Congenital anomaly, Hirschprung disease, Neuroblast

Received: 10th June, 2017

Accepted: 20th July, 2017

Introduction

Hirschsprung disease is a developmental disorder characterized by absence of ganglia in the distal colon, resulting in a functional obstruction.

Most cases of Hirschsprung disease are diagnosed in the newborn period. Hirschsprung disease should be considered in any newborn that fails to pass meconium within 24-48 hours of birth. Although contrast enema is useful in establishing the diagnosis, full-thickness rectal biopsy remains the criterion standard. Once the diagnosis is confirmed, the definitive treatment is to remove aganglionic bowel and to restore continuity of the healthy bowel with the distal rectum, with or without an initial intestinal diversion.

Case Report

A 20 year old unbooked primi gravida presented with c/o of labour pains at 28 weeks of gestation with

no h/o leaking. On examination her vitals are stable other findings were within normal limits. Systemic examination reveals no abnormality in respiratory, cardiovascular and central nervous system. The per abdomen examination showed 28 weeks relaxed gravid uterus with singleton fetus in cephalic presentation in non-engaged position with fetal heart rate of 144/min. Per vaginal examination reveals 3 cm cervical dilatation and well effezed cervix, with vertex presentation, and adequate pelvis. Her investigations were within normal limits.

With routine ultrasound anomaly scan fetal movements were present and fetal heart activity was visualized. Placenta was anterior and liquor was adequate. Foetus was presented with *microcephaly*, *vermian hypoplasia, hyperechogenic bowel* and *large bowel obstruction*. Other organs and foetal biometry was normal. (Fig. 1)

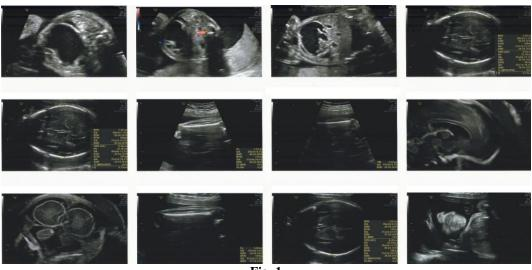

Fig. 1

Indian Journal of Obstetrics and Gynecology Research 2017;4(3):327-331

Patient delivered a preterm baby weighing 900 gms. Cord blood was taken and sent for chromosomal study. Neonatal death. Baby send for Autopsy.

Foetal Autopsy study revealed severe adhesions in abdomen, distended 3rd part of duodenum and early part of jejunum. Rest of the findings was normal. (Fig. 2)

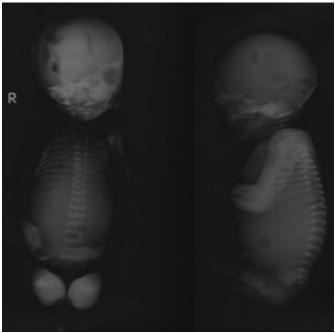

Fig. 2

On histopatho examination: Report shows Aganglionic Segment Large Gut and Duodenum-Jejunal Junction



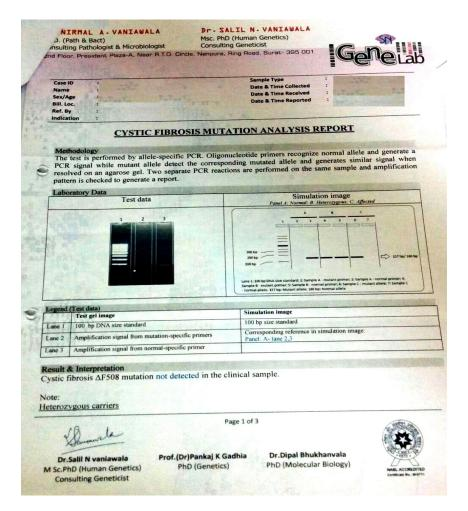

Chromosomal Study shows *No Abnormality* in chromosomes 13, 18, 21 and sex chromosomes.

Discussion

Hirschsprung disease also called congenital megacolon or congenital aganglionic megacolon, is a form of megacolon that occurs when part or all of intestine or the large antecedent parts of the gastrointestinal tract have no ganglion cells and therefore cannot function. In Hirschsprung's disease, the migration is not complete and part of the colon lacks these nerve bodies that regulate the activity of the colon. The affected segment of the colon cannot relax and pass stool through the colon, creating an obstruction.⁽¹⁾ The stomach and esophagus may be affected, too.

Most cases of Hirschsprung disease are diagnosed in the newborn period. Hirschsprung disease should be considered in any newborn that fails to pass meconium within 24-48 hours of birth. Although contrast enema is useful in establishing the diagnosis, full-thickness rectal biopsy remains the criterion standard. Once the diagnosis is confirmed, the definitive treatment is to remove aganglionic bowel and to restore continuity of the healthy bowel with the distal rectum, with or without an initial intestinal diversion. This condition occurs in 1 out of every 5,000 live births.⁽²⁾

This condition occurs more frequently in boys than in girls, with as many as four boys affected for every girl. About 10% of cases are familial Also, children with Down syndrome have a substantially higher risk of having Hirschsprung disease.

Some cases of Hirschsprung disease can be related to a genetic (inherited) cause. Hirschsprung disease is associated with chromosomal abnormalities or syndromes in approximately 9% of cases.⁽¹⁰⁾

There is an increased chance that a couple will have a child with Hirschsprung disease if one of the parents has the condition, and the chance is higher if it is the mother who has the condition.

If a family has a child with Hirschsprung disease, there is a 3 percent to 12 percent chance that another baby will also have it.

Enteric ganglion cells are derived from the neural crest during embryonic development. In normal development, neuroblasts are found in the esophagus by the fifth week of gestation, and they migrate to the small intestine by the seventh week and to the colon by the twelfth week.⁽³⁾ One possible etiology of Hirschsprung disease is the arrest of aboral neuroblast migration. Alternatively, although normal cell

migration may occur, neuroblasts may be subject to apoptosis, failure of proliferation, or improper differentiation within the affected distal intestinal segment. Fibronectin, laminin, neural cell adhesion molecule (NCAM), and neurotrophic factors present in the intestinal stroma are necessary for normal enteric ganglion development, whereas their absence or dysfunction may also have a role in the etiology of Hirschsprung disease.^(4,5,6)

Hirschsprung disease is associated with chromosomal abnormalities or syndromes in approximately 9% of cases.⁽⁷⁾

The most accepted theory of the cause of Hirschsprung is that there is a defect in the craniocaudal migration of neuroblasts originating from the neural crest that occurs during the first 12 weeks of gestation. Defects in the differentiation of neuroblasts into ganglion cells and accelerated ganglion cell destruction within the intestine may also contribute to the disorder.⁽⁴⁾

This lack of ganglion cells in the myenteric and submucosal plexus is well-documented in Hirschsprung's disease.⁽³⁾ With Hirschsprung's disease, the segment lacking neurons (aganglionic) becomes constricted, causing the normal, proximal section of bowel to become distended with feces. This narrowing of the distal colon and the failure of relaxation in the aganglionic segment are thought to be caused by the lack of neurons containing nitric oxide synthase.⁽³⁾

Prenatal ultrasound demonstrating bowel obstruction is rare, except in cases of total colonic involvement.⁽⁸⁾

Children with only a short segment of intestine that lacks normal nerve cells may not show symptoms for several months or even years. While individuals experience a range of symptoms, but most common are-Not having a bowel movement in the first 48 hours of life, Gradual marked swelling of the abdomen, Gradual onset of vomiting, Fever, Children who do not have present early symptoms may with Sepsis (overwhelming infection), Constipation that worsens over time Small, watery stool, Loss of appetite, Delayed growth.

Treatment of Hirschsprung's disease consists of surgical removal (resection) of the abnormal section of the colon, followed by reanastomosis. The first stage of treatment used to be a reversible colostomy. Enterocolitis, chronic obstruction, incontinence, constipation, and late mortality may occur late after surgery. Rectovesical fistulas have also been reported in the literature.⁽⁹⁾

Possible complications of surgery include anastomotic leak (5%), anastomotic stricture (5-10%), intestinal obstruction (5%), pelvic abscess (5%), and wound infection (10%). Long-term complications mostly affect patients with long-segment disease. They include chronic obstructive symptoms, incontinence, chronic constipation, enterocolitis, and late mortality. Although many patients encounter one or more of these problems postoperatively, long-term follow-up studies have shown that greater than 90% of children experience significant Improvement.⁽¹¹⁾ Patients with a syndromic association and those with long-segment disease have poorer outcomes.^(12,13,14)

Conclusion

The incidence is 1 out of every 5,000 live births. Though it is a very rare entity it is detectable at early stage with routine ultrasound investigations. With this case we want to encourage the surgeons and physicians for early clinic-radiological diagnosis. We also want to for chromosomal study by cordocentesis, not all but in patients, where one of the parents has the condition, and the chance is higher if it is the mother who has the condition.

References

- Parisi MA, Pagon RA, Bird TD, Dolan CR, Stephens K, Adam MP (2002). Pagon RA, Bird TC, Dolan CR, Stephens K, eds. "Hirschsprung Disease Overview". Gene Reviews. PMID 20301612.
- 2. Samuel Nurko MD, MPH- Director Center for Motility and Functional Gastrointestinal Disorders, Children's Hospital, Boston. "HIRSCHSPRUNG'S DISEASE" (PDF). Retrieved 21 December 2014.
- 3. Okamoto EU. Embryogenesis of intramural ganglia of the gut and its relation to Hirschsprung's disease. *J Pediatr Surg.* 1967. 2:437-43.
- 4. Langer JC, Betti PA, Blennerhassett MG. Smooth muscle from aganglionic bowel in Hirschsprung's disease impairs neuronal development in vitro. *Cell Tissue Res.* 1994 Apr. 276(1):181-6.
- 5. Tosney KW, Watanabe M, Landmesser L, et al. The distribution of NCAM in the chick hindlimb during axon outgrowth and synaptogenesis. *Dev Biol.* 1986 Apr. 114(2):437-52.
- 6. Gaillard D. Congenital aganglionic colon in mice. *Gastroenterology*. 1982 Oct. 83(4):947-8.
- Pini Prato A, Rossi V, Mosconi M, Holm C, Lantieri F, Griseri P. A prospective observational study of associated anomalies in Hirschsprung's disease. *Orphanet J Rare Dis.* 2013. 8:184.
- 8. Belin B, Corteville JE, Langer JC. How accurate is prenatal sonography for the diagnosis of imperforate anus and Hirschsprung disease? *Pediatr Surg Int.* 1995. 10:30-2.
- Menezes M, Corbally M, Puri P. Long-term results of bowel function after treatment for Hirschsprung's disease: a 29-year review. *Pediatr Surg Int.* 2006 Dec. 22(12):987-90.
- Pini Prato A, Rossi V, Mosconi M, Holm C, Lantieri F, Griseri P. A prospective observational study of associated anomalies in Hirschsprung's disease. *Orphanet J Rare Dis.* 2013. 8:184.
- 11. Yanchar NL, Soucy P. Long-term outcome after Hirschsprung's disease: patients' perspectives. *J Pediatr Surg.* 1999 Jul. 34(7):1152-60.
- De la Torre L, Ortega A. Transanal versus open endorectal pull-through for Hirschsprung's disease. J Pediatr Surg. 2000 Nov. 35(11):1630-2.
- 13. Caniano DA, Teitelbaum DH, Qualman SJ. Management of Hirschsprung's disease in children with trisomy 21. *Am*

J Surg. 1990 Apr. 159(4):402-4.14. Hackam DJ, Reblock K, Barksdale EM, Redlinger R, Lynch J, Gaines BA. The influence of Down's syndrome on the management and outcome of children with Hirschsprung's disease. J Pediatr Surg. 2003 Jun.