

Contents lists available at ScienceDirect

Asian Pacific Journal of Tropical Biomedicine

journal homepage:www.elsevier.com/locate/apjtb



Document heading

doi:

© 2012 by the Asian Pacific Journal of Tropical Biomedicine. All rights reserved.

A disseminated case of Buruli ulcer at Macenta in the forest region of Guinea in West Africa

Bafende Aombe Eric, Strahm Stefan, Loua Richard., Beavogui Galada Daniel, Kolie Valentin, Guilavogui Raphael, Keita Samba

Centre Medical de la Mission Philafricaine de Macenta

ARTICLE INFO

Article history: Received 2 October 2012 Received in revised from 5 October 2012 Accepted 7 December 2012 Available online 28 December 2012

Keywords: Buruli ulcer Disseminated case Guinea West Africa

ABSTRACT

The author report a confirmed case of Buruli ulcer at Macenta in the forest region of Guinea in West Africa. An 8 years old girl came to the general hospital of Macenta located in the forest region of Guinea at 800km south-west of Conakry. Her story reveals that she used to swim in the local river of Man region in Ivory Coast. There is no notion of trauma or insect bite .The disease started 2 years ago by a nodule of the skin in her right leg which had ulcerated; she received various traditional treatments.

1. Introduction

She arrived at the medical Centre of Mission Philafricaine of Macenta on May 8th 2011 with Infected ulcer of legs. Initial findings shows following results: Emmel test negative, ESR 70mm/h, negative results for acid-fast bacilli (AFB). The diagnosis of Buruli ulcer was confirmed 3 months later by the positive results for acid-fast bacilli (AFB) performed at the laboratory of the medical Centre (in Guinea), by positive results of the polymerase chain reaction (PCR) for M. ulcerans performed at the Mycobacterial unit of The Tropical medical Institute of Antwerp (in Belgium) and by characteristic histopathological lesion for BU performed at the Institut fure histologische und zytologische Diagnostik Aarau.(Switzerland). The bone involvement is shown by the Radiography (pictures 2) of bone.

Buruli ulcer(BU) is a severe disfiguring and disabling infectious disease caused by Mycobacteriun ulcerans. Children less than 15 years of age are more affected in many

Tel: 00 224 64 38 35 46

E-mail: eric.bafende@sam-ame.org

tropical and subtropical countries. In early or preulcerative lesions, M. ulcerans produces a lipid toxin, mycolactone, which is responsible for necrosis of the dermis, panniculus, and fascia, culminating in extensive ulcers[1] The involment of bone has been also described [2,3] Buruli ulcer disease was identified in 1897 by Sir Albert Cook, a British physician, at Mengo Hospital in Kampala, Uganda. A detailed description of the disease was written in 1948 by Professor Peter MacCallum and his colleagues, who were treating patients from the Bairnsdale district, near Melbourne, Australia^[4]. Since the disease foci have been reported from tropical areas in Asia and Latin America, but the largest numbers of patients with Buruli ulcer disease have been detected in central and West Africa ,especially in Benin, Côte d'Ivoire, and Ghana, where the number of detected cases has alarmingly increased in recent years [5]. The confirmation of diagnosis is made according to WHO criteria by 2positive test out of the 4 following test: Acid fast bacilli, Polymerase Chain reaction, Histopathology, Culture) [6] The confirmation of BU by WHO criteria is a challenge in the forest region of Guinea in West Africa where clinically suspected cases are reported [7]. The authors are reporting a confirmed case of Buruli ulcer with involvement of bone in the forest region of

^{*}Corresponding author: Dr Eric Bafende MD SPMI Directeur du Centre Médical Mission Philafricaine de Macenta BP 214 Conakry 1 République de Guinée Afrique de l'ouest

Guinea in West Africa.

2. Case report

Her story reveals that she used to swim in the local river in the Man region of Ivory Coast and the disease started 2 years ago by a nodule of the skin in her right leg which had ulcerated; she received various traditional treatment without success.

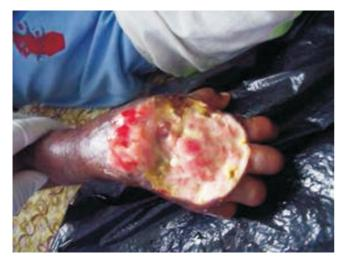

Figure 1. 6th July 2011. The lesion of her right arm (picture 1)

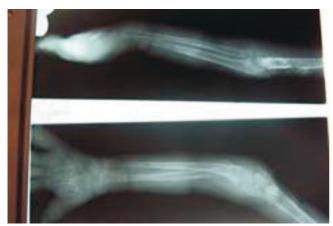

Figure 2. The involvement of bone in the elbow and her left knee as shown in the picture 2

Chronology of clinical features and treatment of the patient since her arrival at Macenta May 8th 2011 She arrived at the medical Centre of Mission Philafricaine of Macenta with an Infected ulcer of legs. Initial findings shows following results: Emmel test negative, ESR 70mm/h, negative results for acid–fast bacilli (AFB). Several surgical excision and dressing of the wound has been performed 1st July 2011: Her right leg has been amputated

August 26th 2011: positive results for acid-fast bacilli (AFB) (2+) at The Laboratory unit of the Medical centre of Mission

Philafricaine at Macenta (in Guinea)

August 24th 2011 Collection of specimen for Histopathology exam in Switzerland

September 19th 2011 Analyzye of specimen in Switzerland September 21st 2011 Histopathogy results in Switzerland September 22nd 2011: Positive results of the Histopathology (presence of Acid fast Bacilli in specimen) and

November 8th 2011: Positive PCR Results for IS2404 and positive results for acid–fast bacilli (AFB) (3+)

histopathology finding suggestive of Buruli Ulcer.

The management has consisted on several step of surgical excision, several steps of sequestrectomy and treatment with streptomycin and rifampicin for 4 months than 4 months of Rifampicin and Clarithromycin (4). She is still under care.

The authors are reporting the first documented cases of Buruli ulcer proven by 3 criteria out of 4 according to WHO diagnosis criteria. The lesion of the bone proven by radiological finding.

Conflict of interest statement

We declare that we have no conflict of interest.

References

- World Health Organisation, 2000. Buruli Ulcer Mycobacterium ulcerans Infection. Kingsley Asiedu, Robert Scherpbier, Mario Raviglione WHO/CDS/CPE/GBUI/2000.1
- [2] Portaels F, Zinsou C, Aguiar J, Debacker M, de Biurrun E, Guédénon A, Josse R, Lagarrigue V, Silva MT, Steunou C, Meyers WM, 2003. Les atteintes osseuses de l'ulcère de Buruli: à propos de 73 cas. Bull Seances Acad R Sci Outre Mer 49: 161–190.
- [3] Lagarrigue V, Portaels F, Meyers WM, Aguiar J. [Buruli ulcer: risk of bone involvement! Apropos of 33 cases observed in Benin.] Med Trop (Mars). 2000;60:262-6.
- [4] MacCallum P, Tolhurst JC, Buckle G, Sissons HA. A new mycobacterial infection in man. J Path Bacteriol 1948;60:93–122. [Links]Portaels F. Epidemiology of mycobacterial diseases. Clin Derm 1995; 13:207–22.
- [5] World Health Organization, 2004. Buruli ulcer disease. Mycobacterium ulcerans infection: an overview of reported cases globally. Wkly Epidemiol Rec 79: 194–200. World Health Organisation, 2001. Buruli Ulcer. Diagnosis of Mycobacterium ulcerans disease. Portaels F, Johnson P, Meyers WM. Eds Geneva WHO/CDS/CDE/BBUI 2001. 6.
- [6] World Health Organisation, 2001. Buruli Ulcer. Diagnosis of Mycobacterium ulcerans disease. Portaels F, Johnson P, Meyers WM. Eds Geneva WHO/CDS/CDE/BBUI 2001.
- [7] Bafende AE. Buruli ulcer in Forest Region of Guinea: myth or reality. oral communication at Annual meeting of WHO BU initiative in Geneva 15–17 march 2006.