Fabricaction of immediate interim complete dentures using modified Poly vinyl siloxane sectional impression technique: A Case Report

Vinay Pavan Kumar Kadavakolanu^{1,*}, Nitin H C², Jayakar Shetty³, Chiranjeevi Reddy⁴, Chandrasekharan Nair K⁵

¹PG Student, ²Senior lecturer, ³Professor & HOD, ⁴Associate Professor, ⁵Professor & Mentor, Dept. of Prosthodontics & Implantology, AECS Maaruti College of Dental Sciences & Research Centre, Bangalore

*Corresponding Author:

Email: sweetoothdr@gmail.com

Abstract

The immediate denture is a dental prosthesis constructed to replace the lost dentition, associated structures of the maxillae and mandible and inserted immediately following removal of the remaining teeth. The purpose of the present clinical report is to describe the use of a sectional impression tray technique that can prevent extraction of supporting teeth of patient's extensive fixed prosthesis, where the teeth were hopeless and fabricating an interim immediate complete denture was a treatment option to prevent patient's distress, anxiety and embarrassment. The present procedure was used to replicate the vertical dimension, phonetic and aesthetic of the existing fixed prostheses as part of an immediate denture and a final complete denture.

Key words: Immediate denture, Sectional tray, Sectional impression, Poly vinyl siloxane

Introduction

In 1860, Richardson described the use of immediate dentures.¹ An immediate complete denture is a dental prosthesis constructed to replace the lost structure and associated structure of the maxillae and/or mandible and inserted immediately following removal of remaining teeth.² In literature two types of immediate denture service is described conventional immediate dentures and interim immediate dentures. In the traditional type, the interim prosthesis is fabricated to immediately place after the extraction of natural teeth and can be used as the definitive or long-term prosthesis.^{1,3} The interim type is used for a short time after tooth extraction. After the achievement of healing period, the immediate denture may be relined or replaced with the newly fabricated final denture.⁴ The immediate denture treatment maintains patient's appearance, circumoral support; muscle tone, vertical dimension of occlusion; jaw relation and face height.^{1,5} The patient's psychological and social well-being is preserved. There is less postoperative pain as extraction sites are protected. It is easier to duplicate natural tooth shape and position. Speech and mastication are rarely compromised and nutrition can be maintained. 1,6 Immediate dentures are more challenging modality than complete dentures because the presence of teeth makes impressions and maxillomandibular positions more difficult to record.⁷ The anterior ridge undercut caused by presence of remaining teeth may interfere with the impression procedures.⁸ Presence of different numbers of remaining teeth in various locations can lead to incorrect recording of the centric relation position. 9-13 More chair time, additional appointments are required leading to increased cost. 11,14,15

Case Report

A 55 years old male patient reported to the Department of Prosthodontics and Crown & Bridge with the chief complaint of loose lower denture since 2 months. Also complained of poor esthetics, mobility and food lodgment in relation to the upper anterior fixed dental prosthesis. History of present illness revealed extractions of the mandibular teeth and maxillary posteriors 2 months back due to pain and mobility. Patient got mandibular transitional removable partial denture fabricated one and a half years back. There was no medical history relevant pertaining to case. The patient had wheatish complexion and normal gait. Intraoral examination revealed that teeth present were 13, 23, 35, 33, 43, 44 and 45. Fixed dental prosthesis in relation to 14, 13, 12, 11, 21, 22, 23, 24 fabricated 10 years ago (Fig. 1a,1b,1c) Generalized bone loss and gap between the prosthesis and the ridge resulted in frequent food lodgment and discomfort to the patient. The abutment teeth 13 and 23 showed gingival recession and bone loss resulting in grade 2 mobility of the prosthesis. Arch size of both maxillary and mandibular ridges was medium size and arch form of maxillary and mandibular ridges was square. Ridge form in maxillary ridge was U shaped and mandibular ridge was inverted U shaped. An orthopantograph of the patient revealed bone loss in maxillary anterior region upto the middle thirds of the roots. The diagnosis for maxillary was Kennedy's class I modification 1 and Kennedy's class I modification 2 partially edentulous mandibular arch. Fabrication of interim immediate maxillary and mandibular complete denture was planned. The patient was given various treatment options of full mouth extraction and rehabilitation with dental implants. The implant supported over dentures and also the conventional complete denture the other options of rehabilitations were given in the treatment plan. As patient was a small screen actor by profession, he expressed anxiety towards extraction of teeth and prolonged duration of edentulism for conventional technique of fabrication of complete denture. Hence it was planned to provide an interim immediate complete dentures using sectional tray.

Primary Impression

- 1. Upper and lower stock trays were modified and trimmed in the dentulous portions of the arch.(Fig. 2. 3)
- 2. The intra oral examination of fit and extent of the stock tray was done (Fig. 4, 5)
- 3. Embrasures of teeth with closed contact points, fixed partial denture pontics that do not make tissue contact and undercuts on remaining teeth was blocked with condensation silicone putty material (zeta plus systems, Zhermack, Germany)
- 4. A primary impression of the edentulous areas was taken using condensation silicone putty material (zeta plus systems, Zhermack, Germany) and was later relined with light body (Orange wash, zeta plus systems, Zhermack, Germany)
- 5. The maxillary primary impression along the customized stock tray was picked up with irreversible hydrocolloid material (Algitex, DPI products, Mumbai) and mandiubular primary impression was picked up with the putty relined with light body condensation silicone (Fig. 6, 7)
- 6. The primary impression was poured using type III dentalstone (Goldstone, Asian chemicals, Rajkot) (Fig. 8, 9)

Secondary impression

- A T-shaped wax spacers were designed over the maxillary primary cast (Fig. 10) using modeling wax (Hindustan modeling wax; Hindustan dental products, Hyderabad) and spacer wax was placed over the crest of the edentulous ridge of the mandibular primary cast (Fig. 11) separating media was applied dried and tissue part of the customized sectional tray was fabricated using autopolymerising acrylic resin (DPI Cold cure, DPI products, Mumbai)
- 2. For tooth part of the customized sectional tray fabrication a single thickness modeling wax was adapted over the teeth of the primary cast and tissue stops were placed (Fig. 12, 13)
- 3. Then the orthopedic plaster bandage (Fig.14) (Optyset, plaster of Paris bandage, Rupashree health care products, Bangalore) was manipulated (Fig. 15) and placed over the modeling wax and tissue stops were made (Fig. 16, 17) on drying separating media was applied and teeth part of the customized sectional tray was fabricated with autopolymersing resin.

- 4. Metal clasp like device was made using 0.8mm orthodontic stainless steel wire to aid in orientation of the customized sectional tray (Fig. 18a and Fig. 19.a)
- 5. The intra oral examination of fit and extent of the customized sectional tray was done.
- 6. To achieve the impression in selective pressure technique, tray adhesive was applied to the trays and border moulding was done putty polyvinyl siloxanes material (Aquasil soft putty, Dentsply Caulk, Milford, DE) the wax spacers was removed and was relined light body (Aquasil ultra XLV, Dentsply Caulk, Milford, DE) (Fig. 20, 21)
- 7. Beading and boxing of secondary impression was done and type III dental stone was used to pour the master cast (Fig. 22, 23)

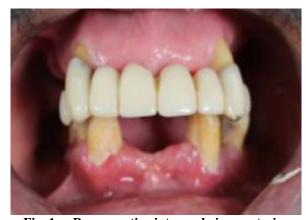

Fig. 1 a: Pre-operative intraoral view- anterior

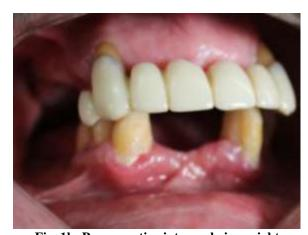

Fig. 1b: Pre-operative intraoral view- right

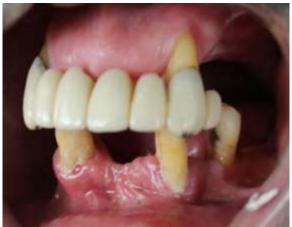

Fig. 1c: Pre-operative intraoral view-left



Fig. 2: Customization of maxillary stock tray

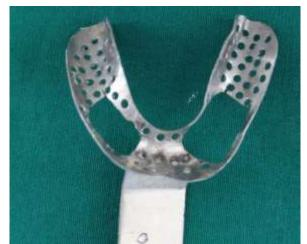

Fig. 3: Customization of Mandibular stock

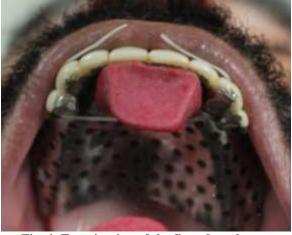

Fig. 4: Examination of the fit and stock tray extension- maxillary

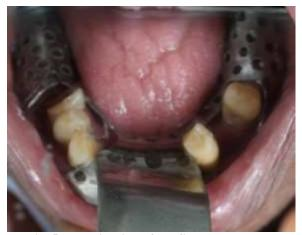

Fig. 5: Examination of the fit and stock tray extension- mandibular

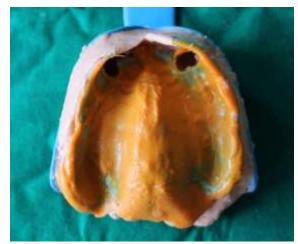

Fig. 6: Maxillary primary impression

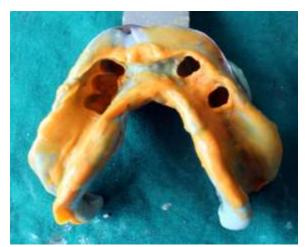

Fig. 7: Mandibular primary impression

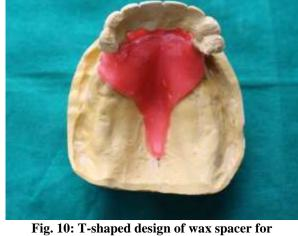

Fig. 10: T-shaped design of wax spacer for customized sectional tray- maxillary

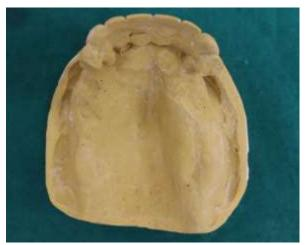

Fig. 8: Maxillary primary cast

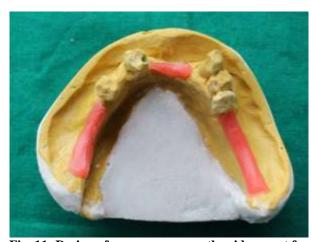

Fig. 11: Design of wax spacer over the ridge crest for customized sectional tray- mandibular

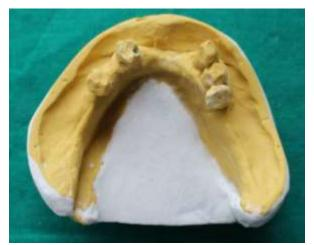

Fig. 9: Mandibular primary cast

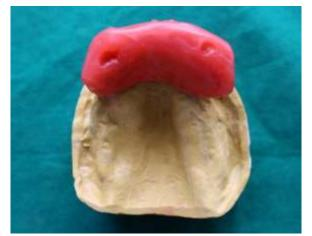

Fig. 12: Wax spacer with stopper- maxillary

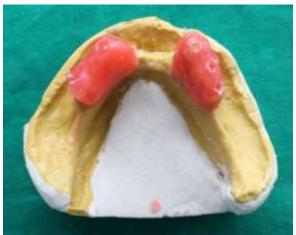

Fig. 13: Wax spacer with stopper- mandibular

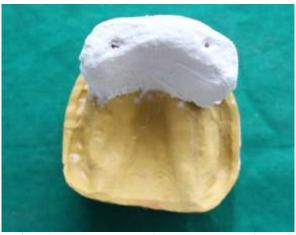

Fig. 16: Plaster spacer with stoppers- Maxillary



Fig. 14: Orthopedic plaster for sectional tray fabriction



Fig. 17: Plaster spacer with stoppers- mandibular



Fig. 15: Manipulation of orthopedic plaster for sectional tray fabriction

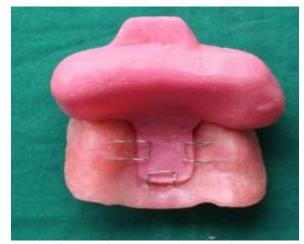

Fig. 18 a: Maxillary customized sectional tray

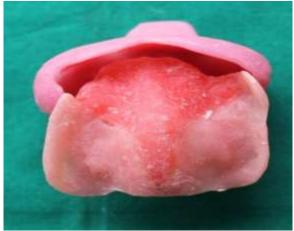

Fig. 18 b: Maxillary sectional tray- intaglio

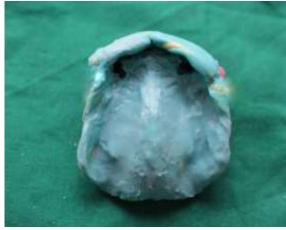

Fig. 20: Maxillary secondary impression

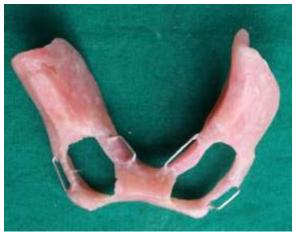

Fig. 19a: Mandibular customized sectional tray

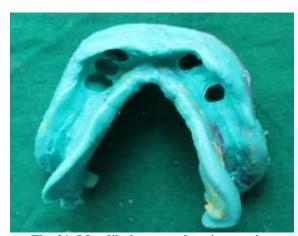

Fig. 21: Mandibular secondary impression

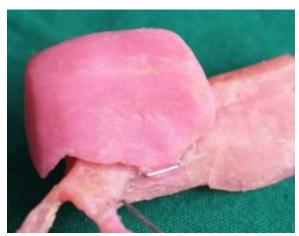

Fig. 19b: Mandibular customized sectional

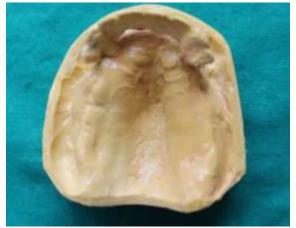

Fig. 22: Maxillary master cast

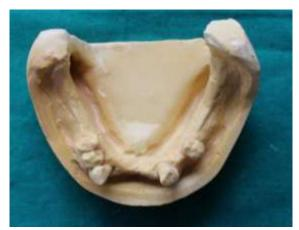

Fig. 23: Mandibular master cast

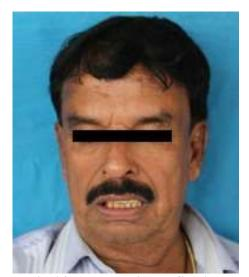

Fig. 24: Pre-operative profile view



Fig. 25: Post-operative profile view

Conclusion

The proposed technique of impression making prevented extraction of supporting teeth of patient's extensive fixed prosthesis (Fig. 24) and prolonged

duration of edentulism for conventional technique of fabrication of complete denture. The technique of fabricating an interim immediate complete denture using the customized sectional tray prevented patient's distress, anxiety and embarrassment. The method overcomes the lack of standardization of spacing by using the orthopedic plaster rather than the plaster pumice mixture for spacing. ¹⁶ The present procedure was helpful to replicate the vertical dimension, phonetic and aesthetic of the existing fixed prostheses as part of an immediate denture (Fig. 25) and a final complete denture.

Acknowlegement

The authors reported no conflicts of interest related to study.

References

- Zarb GA, Bolender CL. Prosthodontic treatment for edentulous patients, 12th ed,2009, St. Louis, Mosby,123-59.
- The Glossary of Prosthodontic Terms. J Prosthet Dent 2005;94:10-92.
- Gooya A, Ejlali M, Adli AR. Fabricating an interim immediate partial denture in one appointment (modified jiffy denture). A clinical report. J Prosthodont.2013;22:330-3.
- Rahn AO, Heartwell CM. Textbook of complete dentures, 5th ed, 2006, USA, Elsevier, 453-78.
- Seals RR, Kuebker WA, Stewart KI: Immediate complete dentures. Dent Clin North Am 1996;40:151-167.
- Swoope CA, Wisman LJ, Wands DH. Interim dentures. J Prosthet Dent 1984; 32:604-12.
- Wyatt CCL. Immediate dentures. In MacEntee MI, ed. The complete denture: a clinical pathway. Chicago, IL: Quintessence Publishing 1999;99-107.
- Campagna, S. J. An impression technique for immediate dentures. J Prosthet Dent1968;20:196-203.
- Gardner LK, Parr GR, Rahn AO. Modification of immediate denture sectional impression technique using vinyl polysiloxane. J Prosthet Dent 1990;64:182-4.
- Goldstein GR. An alternative immediate complete denture impression technique. J Prosthet Dent 1992;67:892-3.
- Demer WJ. Minimizing problems inplacement of immediate dentures. J Prosthet Dent 1972;27:275-84.
- 12. Bouma LO, Mansueto MA, Koeppen RG. A nontraditional technique for obtaining optimal esthetics for an immediate denture: a clinical report. J Prosthodont 2001;10:97-101.
- 13. Cardash HS, Kaufman C, Helft M. An interim denture technique. Quint Dent Tech 1983;7:89-91.
- S. Caputi et al. Immediate denture fabrication: a clinical report. Annali di Stomatologia 2013; IV (3-4):273-277.
- Rubina et al. Immediate Denture Service Designed to Preserve the Oral Structures – A Case Report. International dental journal of student's research 2013:1(4):17-21.
- Nair KC, Sadvi KV, Kadavakolanu VPK, Shetty J. A technique to obtain intact cast in extreme gingival recession – an album. Trends in prosthodontics and Dental Implantology 2014:5(1):22-24.