#### CASE REPORT

# Autotransplantation of a lower third molar germ without its follicle immediately after removal of unrestorable first molar

Ahmad Al Nashar<sup>1</sup>, Hekmat Yakoob<sup>2</sup>, Yazen T Dhafer<sup>3</sup>, Bashar Ahmad<sup>4</sup>

<sup>1</sup>PhD student <sup>2</sup>Assistant Professor <sup>3,4</sup>Undergraduate student Department of Oral and Maxillofacial Surgery, Faculty of Dentistry, Al-Andalus University for Medical Sciences, Syrian Arab Republic

#### **Corresponding Author**

Ahmad Al Nashar Tartous, Syria E-mail: <u>dr.ahmad.alnashar@hotmail.com</u> Phone: 00963988990016

Access this Article Online



### Abstract

Orthodontic autotransplantion can be defined as the placement of a tooth or tooth germ, with or without vitality, in a natural alveolus corresponding to another tooth, or in an artificially created alveolus for this end. Careful patient selection coupled with the selection of appropriate techniques are prerequisite for а good functional treatment and proper esthetic outcome. The purpose of this article was to report a case of a seventeen years old female patient who has undergone tooth autotransplantation, in which the patient was operated by replacing a non-restorable left mandibular first molar on the same side with that of lower third molar germ without its follicle from.

Key Words: Orthodontic autotransplantation, molar germ, esthetic dental surgery.

Teeth autotransplantation have been considered, since the mid of the 20<sup>th</sup> century, as viable rehabilitation alternatives. Since then, most studies of the transplanted teeth were more concerned with the effects and changes of periodontium, root development, and other factors influencing pulp and periodontal healing (1-5). Pulp necrosis is more common in teeth with complete root formation, in view of the fact that revascularization of the pulp is not to be expected in most cases (6-8). Accordingly, the American Association of Endodontists recommends that the pulp of teeth with closed apices be extirpated 7 to 14 days after transplantation; otherwise the necrotic pulp and subsequent infection may result in inflammatory resorption and decrease the survival time of the transplanted autografts (9). Although higher success rates are achieved with teeth that have immature roots, these teeth have less root growth formation after transplantation than other auto-grafted teeth that have more mature, although not completely formed. apices (10). Perhaps, this is partially attributed to some rate of destruction of the Hertwig's epithelial root sheath during the orthodontic transplantation procedure (11). We aimed here to report the significance of orthodontic autotransplantation with follow-up of the dental development for up to 9 months post surgically in a seventeen years old patient, highlighting the treatment valuable outcome and the resultant esthetic finish.

# **Case Report**

A seventeen-year-old female patient with excellent general and oral health was referred to the oral surgery department of the Al-Andalus University/Tartous/ Syria.

The patient was complaining about a discomfort and sometimes pain in the area of tooth number 36 Upper jaw. During clinical or lower examination. the lower left first molar presented with its clinical crown destroyed by extensive carious lesion and pulp necrosis which were radiographically confirmed. Also, a periapical lesion with large bone rarefaction was seen in the radiograph and an impacted tooth number 38 with radiographically formed bifurcation and roots developed at half of the total length (Figure 1). Considering the age of the patient and the absence of a contributory systemic disease or any complicating factors, extraction of tooth number

# Introduction

36 and an autotransplantation of tooth number 38 were thoroughly planned. Consent form was clearly explained and then signed by the patient's mother, in which, all surgical treatment's risks and complications were made clear, authorizing the patient's dental intervention and the possibility of autogenous tooth transplantation.

#### Surgical procedure

Initially, to reduce the risk of infection, the patient was led to gargle an intraoral antiseptic solution of 0.12% chlorhexidinedigluconate for one minute. Subsequently, local anesthesia was commenced with the injection into the inferior alveolar, lingual and buccal nerves sites with 2 tubes of Mepivacaine HCl. 2% containing Levonordefrin 1:20,000to enhance and localize the anesthesia .The tooth at the recipient site is then sectioned with a dental bur and carefully extracted with preserving alveolar bone intact. Thereafter, the soft tissue at the socket bottom was surgically removed by curettage and the recipient socket is prepared accordingly to match the measurements of donor tooth germ from the panoramic radiograph. Continuing with the dental procedure, the removal of the inter-radicular septum was achieved. The enveloped full-thickness mucosal flap was raised to visualize tooth number 48 upper or lower jaw. Next, after bone removal the tooth germ was then carefully removed without its dental follicle. Subsequently, the dental follicle of tooth number 38 was completely removed from its socket and from the attached covering mucoperiosteal tissue. Once tooth was stored removed, donor in its original socket until further adjustment socket is performed. of the recipient Finally, tooth number 38 was positioned properly in tooth number 36 socket. Gum wound closure was preformed with 3-0 size silk, aiming to stabilize the operated tissue and the transplanted tooth in a slight infra-occlusion pattern. Upon completion of the dental procedure, the patient was then prescribed with the followings: Oral antibiotics, combined amoxicillin and clavulanic acid 1000 mg every 12 hours continuously for 7 days. Analgesic and anti-inflammatory treatment with ibuprofen 1800 mg every day for 3 days and oral antiseptic solution of 0.12% chlorhexidinegluconate to be gargled with every 12 hours days. Moreover, for 10 the patient was carefully instructed on the importance of maintenance of oral hygiene and to promptly refer to the dental clinic should any complications come up.

#### Patient follow up

In the present study, the predictor variable was the Patient first follow-up was carried out and suture removal. 1 week following surgery

Dental radiographic examination was done in the subsequent  $3^{r\bar{d}}$ ,  $6^{th}$  and  $9^{th}$  months and additional sensitivity cold sensation test to was performed on the 9<sup>th</sup> month post-operatively.

Upon the 9<sup>th</sup> month follow up examination, it was found that the transplanted tooth was asymptomatic the radiographic assessment and confirmed a healthy periodontal ligament space that was surrounded by lamina dura. Additionally, it was observed that a new bone formation around the bifurcation area took place with normal periodontal pocket depth. Neither root resorption nor ankylosis was noted. Interestingly, the donor tooth showed completely formed apices, however, typical roots development did not occur and the tooth failed to erupt to the occlusal level. Furthermore, the examination revealed the presence of signs of positive regeneration and absence of pulpal infection and complication.

#### Discussion

This study presents a case of up to 9 months follow-up autogenous tooth germ transplantation without tooth follicular According

cyst involvement. to Tsukiboshi,

successful dental transplants must show normal pocket depth, physiological mobility, no clinical discomfort, and normal periodontal ligament (PDL) space and lamina dura (9). Thus, according to these criteria, the outcome of our case study can be concluded to be successful. Our examination findings of the present case showed complete apices formation of the donor roots emergence. tooth without typical Such finding come in tandem with previous studies' outcome, in which dental transplantation of teeth with immature roots offered high achievement rates (12), with teeth having less root growth posttransplantation than other auto-grafted ones, and with the auto-grafted teeth having more mature but not completely formed apices (10,13). Continued root development after transplantation can be expected if the donor tooth is immature and Hertwig's epithelial root sheath is preserved around the apices (15). It is well established that the concept of the dental follicle which forms the supporting tissues of the tooth. the cementum, the periodontal ligament and alveolar bone, plays a very important role in tooth eruption (15-17). Studies suggest that the coronal half of the follicle dental regulates bone resorption (osteoclastogenesis), while the basal half regulates bone formation (osteogenesis) (16-21), this perhaps explains, in our case, the failure of transplanted tooth to erupt to the occlusal level. The autotransplanted tooth should be held in the recipient site for periodontal healing. Some of the most controversial factors are type and time of splinting of the transplanted tooth, although there is coincidence in the fact that the aim is to obtain adequate primary stability during the healing period (20). This is impacted by the use of a rigid splinting which in turns promotes complete immobilization of the tooth and stimulates tooth resorption. According to the literature, non-rigid splinting seems not to negatively interfere in the periodontal ligament as it allows a certain mobility that is considered to be an important factor for periodontal fibers regeneration and hence, favors the transplantation prognosis (21). In our case, the transplanted tooth was fixated for 1 week with silk sutures through the gingivae, crossing the occlusal surface labio-lingually. The rationale behind this is that flexible splinting allows functional movements of teeth, which stimulates activity of PDL cells and enhances the functional arrangement (22). Tsukiboshi also reported that splinting is not essential but beneficial in most of the autotransplantation cases, and that the tooth is to be fixed for a period of time around 2 weeks - 2 months, depending on whether the orthodontic mobility is reduced or not (9,23).

# Conclusion

Based on the case presented here, it can be concluded that autogenous transplantation of nonfollicular tooth germ, can be viable, valid and predictable treatment option, despite the fact that typical roots may never develop. However, for optimal autogenous transplantation, the orthodontic treatment should be clinically well-indicated, planned and executed.

#### References

- 1. Lovius BBJ, Atheron JD, Wynne THM, Finch LD. Autogenous tooth transplantation: a clinical and histological investigation. Br J Orthod. 1974;1:27-33.
- Schwartz O, Bergman P, Klausen B. Autotransplantation of human teeth: lifetable analysis of prognostic factor. Int J Oral Surg.1985;14:245-58.
- Monsour FNT, Adkins KF. Aberration in pulpal histology and dentinogenesis in transplanted erupting teeth. J Oral Maxillofac Surg.1985;43:8-13.
- Andreasen JO, Kristerson L, Andreasen FM. Damage of the Hertwing's epithelial root sheath: effect upon root growth after auto-transplantaion of teeth in monkeys. Endod Dent Traumatol.1988;411:145-51.
- Bauss O, Zonios I, Rahman A. Root development of immature third molars transplanted to surgically created sockets. J Oral Maxillofac Surg. 2008;66:1200-11.
- 6. Öhman A. Healing and sensitivity to pain in young replanted human teeth: an experimental, clinical and histologic study. Odont T. 1965;73:166-227.

- Hasselgren G, Larsson Å, Rundquist L. Pulpal status after autogenous transplantation of fully developed maxillary canine. Oral Surg. 1977;44:106-12.
- 8. Skoglund A, Hasselgren G, Tronstad L. Oxidoreductase activity in the pulp of replanted and autotransplanted teeth in young dogs. Oral Surg Oral Med Oral Pathol. 1981;52:205-9.
- 9. Tsukiboshi M. Autogenous tooth transplantation: A reevaluation. Int J Periodontics Restorative Dent. 1993;13:120-49.
- 10. Thomas S, Turner SR, Sandy JR. Autotransplantation of teeth: is there a role? Br J Orthod. 1998; 25(4):275–82.
- Bauss O, Zonios I, Engelke W. Effect of additional surgical procedures on root development of transplanted immature third molars. Int J Oral Maxillofac Surg. 2008; 37:730-5.
- 12. Vriens JP, Freihofer HP. Autogenous transplantation of third molars in irradiated jaws a preliminary report. J CraniomaxillofacSurg. 1994; 22(5):297– 300.
- Ustad F, Ali FM. Autotransplantation of teeth: A review. Am J Med Dent Sci. 2013;1:25-30.
- Proye MP, Polson AM. Repair in different zones of the periodontium after tooth reimplantation. J Periodontol. 1982; 53:379-89.
- Ten Cate AR, Sharpe PT, Roy S, Nanci A. Development of the tooth and its supporting tissues. In: Nanci A, editor. Ten Cate's oral histology: development, structure, and function. 6th ed. St. Louis: Mosby. 2003. p. 105–9
- 16. Wise GE, Yao S, Henk WG. Bone formation as a potential motive force of tooth eruption in the rat molar. Clin Anat. 2007; 20(6):632–9.
- Cahill DR, Marks SC Jr. Tooth eruption: evidence for the central role of the dental follicle. J Oral Pathol. 1980; 9(4):189– 200.
- Ten Cate AR, Nanci A. Physiologic tooth movement: eruption and shedding. In: Nanci A, editor. Ten Cate's oral histology: development, structure, and function. 6th ed. St. Louis: Mosby. 2003. p. 278–80.
- 19. Marks SC Jr, Schroeder HE. Tooth eruption: theories and facts. Anat Rec 1996; 245(2):374–93.
- 20. Bauss O, Schilke R, Fenske C, Engelke W, Kiliaridis S. Autotrans¬plantation of immature third molars: influence of

# 52

different splinting methods and fixation periods. Dent Traumatol. 2002;18:322-8.

- Grandini AS, Barros VRM, Navarro NV. Avaliaçãoclínica de algunsmétodos de contençãoempregadosemreimplantes e transplantesdentaisautógenos. Rev Odontol USP. 1989;3(4):469-501.
- 22. Teixeira CS, Pasternak B Jr, Vansan LP, Sousa-Neto MD. Autogenous transplantation of teeth with complete root formation: two case reports. IntEndod J. 2006;39:977-985.
- 23. Tsukiboshi M. Autotransplantation of teeth: requirements for predictable success. Dent Traumatol. 2002;18:157-180

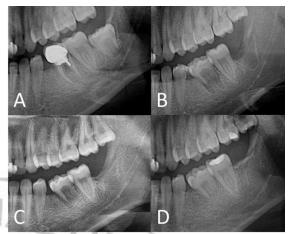

Figure 2 Panoramic radiographs of the patient jaw surgical site of (A) Prior to tooth extraction, (B) immediately after tooth implantation, (C) Three months post-operatively, (D) Nine months postoperatively.

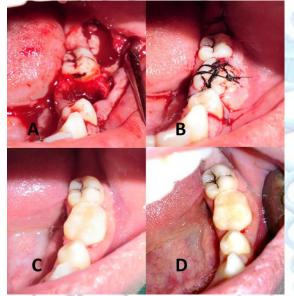

Figure 1 (A) Following the patient dental extraction, (B) splinting donor tooth, (C) One week post dental surgery, (D) Six months post dental surgery.

