International Journal of Celiac Disease, 2016, Vol. 4, No. 2, 74-76 Available online at http://pubs.sciepub.com/ijcd/4/2/8 © Science and Education Publishing DOI:10.12691/ijcd-4-2-8



Unusual Presentation of Celiac Disease in a Toddler from a Pediatric Surgery Unit

Laura Mihaela Trandafir¹, Oana Teslariu¹, Smaranda Diaconescu^{1,*}, Magda Iorga¹, Ingrith Miron², Ioan Sârbu³, Iulia Carmen Ciongradi³

¹Department of Pediatric, "Grigore T. Popa" University of Medicine and Pharmacy - Iasi, Romania ²Department of Pharmacology, "Grigore T. Popa" University of Medicine and Pharmacy - Iasi, Romania ³Department of Pediatric Surgery and Orthopedics, "Grigore T. Popa" University of Medicine and Pharmacy - Iasi, Romania *Corresponding author: turti23@yahoo.com

Abstract Celiac disease is an intestinal autoimmune disease induced by the ingestion of gluten proteins (wheat, rye, barley) in genetically susceptible individuals. Celiac disease can present with gastrointestinal or extraintestinal manifestations (malabsorbtion, diarrhea, constipation, liver, skin or bones disorders). We present the case of a 14-months-old girl admitted for altered general condition and symptoms of intestinal occlusion (severe abdominal pain, absence of feces, abdominal distension), with associated severe malnutrition. History revealed chronic diarrhea and a lactose intolerance diagnosed 3 months prior to admission. The biochemical and imaging investigations excluded any acute surgical pathology. The serological tests showed high values of anti-tissue transglutaminase antibodies. The intestinal biopsy confirmed celiac disease. In children with suspicion of intestinal obstruction associated with a history of diarrhea or constipation and failure to thrive, testing for celiac disease should be considered.

Keywords: celiac disease, children, anti-tissue transglutaminase antibodies, Pediatric Surgery Unit

Cite This Article: Laura Mihaela Trandafir, Oana Teslariu, Smaranda Diaconescu, Magda Iorga, Ingrith Miron, Ioan Sârbu, and Iulia Carmen Ciongradi, "Unusual Presentation of Celiac Disease in a Toddler from a Pediatric Surgery Unit." *International Journal of Celiac Disease*, vol. 4, no. 2 (2016): 74-76. doi: 10.12691/ijcd-4-2-8.

1. Introduction

Celiac disease (CD) is an intestinal autoimmune disease induced by the ingestion of gluten proteins (wheat, rye, barley) in genetically susceptible individuals [1]. CD may present with a large variety of symptoms, including typical gastrointestinal symptoms (diarrhea, steatorrhea, weight loss, bloating, flatulence, abdominal pain) and also non-gastrointestinal abnormalities (abnormal function tests, iron deficiency anemia, bone disease, skin disorders) [2,3]. Due to the wide symptomatology, an accurate diagnosis is sometimes difficult [4].

The diagnose of CD is based on serological antibodies upon gluten diet, such as anti-tissue transglutaminase antibodies, anti-gliadin peptide antibodies or antiendomysium antibodies, together with the endoscopic biopsy of the small bowel [5]. The classic form presents clinical symptoms of malabsorption, positive serology and a histological aspect with crypt hyperplasia and villous atrophy [6].

Treatment of CD consist in a strict life-long gluten-free diet, which usually offers a protective effect against complications of malabsorption and extraintestinal involvement [7]. Wheat, rye, and barley contain the gluten protein, which is toxic for the intestinal cell, and their consumption should be completely eliminated.

2. Case Report

We present a case of a 14-months-old girl, admitted to the Pediatric Surgery Unit of "St. Mary" Children's Emergency Hospital for acute abdominal pain and suspicion of an intestinal occlusive syndrome. The medical history of the patient revealed lactose intolerance, diagnosed 3 months earlier based on chronic diarrhea, and recurrent pulmonary infections. Family history was negative for chronic or autoimmune diseases. Physical examination at admission showed altered condition, malnutrition (W=8.5kg), poor subcutaneous tissue, with pallor of the skin. The respiratory and cardiac systems were normal, excepting a tachycardia with a heart rate of 120/min. The examination of the digestive system showed important abdominal distension with tympanic sounds on percussion and diffuse sensitivity at palpation. The appetite was significantly reduced and the intestinal transit was present only for gases, with no stool emission in the last 5 days. There was no history of fever, vomiting, hematochezia or melena.

Initial laboratory tests showed iron deficiency anemia, absence of inflammatory syndrome. Serum liver tests showed moderate-to-severe cytolysis. Hepatic viral serology (anti-HCV antibodies, HBsAg, anti-Epstein Barr virus, anti-Cytomegalic virus) was negative. Bilirubin, renal function tests and electrolytes were within normal

ranges. Stool examination was negative for intestinal infections (negative culture for Salmonella spp., Shigella spp., Yersinia enterocolitica) and parasitosis. Biochemical analysis of the stool suggested an intestinal malabsorption. Urine analysis was within the normal range.

Abdominal ultrasound showed normal structure of the liver, kidneys, spleen and pancreas, distended bowel loops with air content, normal peristaltis, no liquid in the peritoneum.

Thoracic-abdominal X-Ray showed the presence of multiple air-fluid levels in the colon and mesogastrium (Figure 1 A and B).

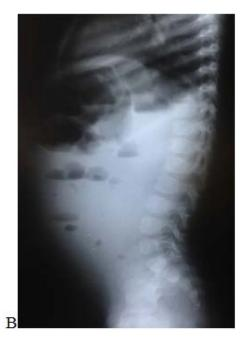

Figure 1. Thoracic-abdominal radiography with multiple air-fluid levels in the colon and mesogastrium. (A: anterior-posterior incidence, B: profile)

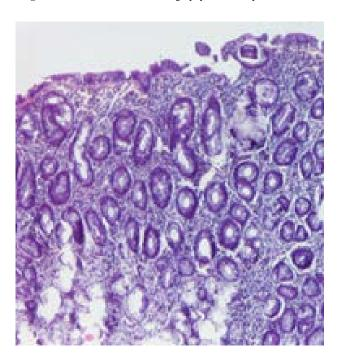

Figure 2. Histology of the duodenal mucosa-villous atrophy, crypt hyperplasia, intraepithelial lymphocytes infiltrate

The clinical course was favorable, and a surgical condition was ruled out as a cause of the digestive symptoms. Considering the intestinal malabsorption, the poor weight and the history of recurrent respiratory infections, the diagnosis was oriented towards cystic fibrosis or CD. An iontophoresis test was performed, and the normal values (27 mmol/L NaCl) ruled out the possibility of cystic fibrosis. Further serological tests were conducted highlighting IgA and IgG anti-tissue

transglutaminase antibodies (Table 1). The intestinal biopsy showing villous atrophy of the mucosa, crypt hyperplasia and intraepithelial lymphocytes infiltrate confirmed the CD diagnosis (Figure 2). The elevated liver enzymes were considered in the context of CD.

Table 1. Patient's laboratory data

	Patient's values	References range
HBG	9.8 g/dL	11.3-14.1 g/dL
MCV	60.8 fl	70-84 fL
МСН	19.3 pg	22-30 pg
Serum iron	26 μg/dL	63-150 μg/dL
CRP	0.24 mg/L	0-5 mg/L
ESR	3 mm/h	0-12 mm/h
Serum total proteins	57 g/L	46-68 g/L
Albumin	35,9 g/L	30-46.5 g/L
ASAT	124 U/L	5-35 U/L
ALAT	273 U/L	5-38 U/L
IgA anti-tissue transglutaminase antibodies	>320IU/dl	<20: negative 20-25: equivocal >25: positive
IgG anti-tissue transglutaminase antibodies	>160 IU/dl	

A gluten-free diet was started together with iron supplementation. Clinical and biological follow-up after 6 months of diet revealed an amendment of symptomatology, with improvement of general condition and ascending weight curve (W=11kg), associated with normal liver enzymes (ASAT 34 U/L, ALAT 38U/L). After other 6 months a second intestinal biopsy was performed, showing normal aspect of the intestinal mucosa.

3. Discussion

CD is a chronic mucosal inflammation and villous atrophy of small bowel, responsible for symptoms such as malabsorption, steatorrhea, weight loss, deficiency [8]. Although the disease affects mostly the small bowel, the symptomatology of CD is remarkably various, and the disease may involve many extraintestinal organs, including the liver. The hepatic damage in CD can manifest either as asymptomatic liver enzyme elevations or nonspecific reactive hepatitis, or even as chronic liver disease [9]. Hypertransaminasemia is a frequent diagnostic finding in a significant proportion of children with CD, younger patients being more likely to be affected [10,11]. Our patient had moderate to severe cytolysis that we ascertained as an extraintestinal symptom of the CD, since all hepatic serology was negative and no other sings of liver impairment were present.

Intestinal occlusive syndrome as a presenting symptom of pediatric CD has been rarely reported [12], although, transient intussusception was seen in 20% of patients with proven CD, especially after the increased use of barium studies as investigation toll of malabsorption syndromes [13]. Literature data show that intussusception was the initial manifestation of CD in 57% of the cases, being associated with abdominal pain [14]. There is also evidence that intestinal occlusion was more frequent among children with untreated CD than in the general pediatric population [12,15]. Our patient presented with impaired generally condition, important abdominal distention and absent intestinal transit, suggesting a surgical emergency. The diagnosis of CD should be considered even if there is only a suspicion of intestinal obstruction, especially when a history of failure to thrive is present.

The most effective treatment for CD is the gluten-free diet. Excluding from the diet all products containing wheat, barley and rye results in clinical remission within a few weeks. Normalization of the intestinal mucosa and negativity of anti-transglutaminase antibodies are obtained in several months or even years [16]. Also, abnormal liver tests return to normal in the majority of patients after 1 year of gluten-free diet [10,11]. Our patient presented a favorable evolution once the dietary recommendations were initiated, as well as a normalization of liver enzymes. Gluten-free diet is useful to obtain clinical assessment, but also to prevent long-term complications of CD.

4. Conclusion

Our case report is of interest because the particularity of rare onset of the CD, with acute abdominal pain suggesting a surgical emergency. Children with less common gastrointestinal signs like acute abdominal pain, constipation, iron deficiency anemia should be tested for CD.

References

- Gujral N, Freeman HJ, Thomson ABR. Celiac disease: Prevalence, diagnosis, pathogenesis and treatment. World J Gastroenterol 2012; 18(42): 6036-6059.
- [2] Rampertab SD, Pooran N, Brar P, Singh P, Green PH. Trends in the presentation of celiac disease. Am J Med. 2006; 119(4):355.e9-14.
- [3] Telega G, Bennet TR, Werlin S. Emerging new clinical patterns in the presentation of celiac disease. Arch Pediatr Adolesc Med. 2008 Feb; 162(2):164-168.
- [4] Iacob D, Fufezan O, Farcau D et al. Celiac disease in toddler with atypical onset. Case report. Med Ultrason 2016; 18(1): 169-119.
- [5] Van der Windt DA, Jellema P, Mulder CJ et al. Diagnostic testing for celiac disease among patients with abdominal symptoms: a systematic review. JAMA 2010; 303: 1738-1746.
- [6] Di Sabatino A, Corazza GR. Celiac disease. Lancet 2009; 373(9673):1480-1493.
- [7] Schuppan D, Zimmer KP. The diagnosis and treatment of celiac disease. Dtsch Arztebl Int 2013; 110(49): 835-846.
- [8] Basaran Y, Simsek I, Gunal A. Celiac disease with a mixed pattern: a case report. Cases Journal 2009; 2:9330.
- [9] Anania C, De Luca E, De Castro G. Liver involvement in pediatric celiac disease. World J Gastroenterol 2015; 21(19): 5813-5822.
- [10] Lee GJ, Boyle B, Ediger T, Hill I. Hypertransaminasemia in newly diagnosed pediatric celiac disease patients. JPGN 2016.
- [11] Farre C, Esteve M, Curcoy A et al. Hypertransaminasemia in pediatric celiac disease patients and its prevalence as a diagnostic clue. Am J Gastroenterol. 2002; 97(12):3176-3181.
- [12] Reilly NR, Aguilar KM, Green PH. Should intussusception in children prompt screening for celiac disease? J Pediatr Gastroenterol Nutr. 2013 Jan; 56(1):56-59.
- [13] Hizal G, Gürakan F, Balamtekın N, Uslu Kizilkan N. Celiac disease presenting with intestinal obstruction: report of two cases. Turk J Gastroenterol. 2012 Aug; 23(4):416-417.
- [14] Gonda TA, Khan SU, Cheng J, Lewis SK, Rubin M, Green PH. Association of intussusception and celiac disease in adults. Dig Dis Sci. 2010 Oct; 55(10):2899-2903.
- [15] Ludvigsson JF, Nordenskjöld A, Murray JA, Olén O. A large nationwide population-based case-control study of the association between intussusception and later celiac disease. BMC Gastroenterol. 2013 May 16; 13:89.
- [16] Garnier-Lengliné H, Cerf-Bensussan N, Ruemmele FM3. Celiac disease in children. Clin Res Hepatol Gastroenterol. 2015; 39(5):544-551.