ID Design 2012/DOOEL Skopje Open Access Macedonian Journal of Medical Sciences. 2015 Mar 15; 3(1):99-104. http://dx.doi.org/10.3889/oamjms.2015.016 Clinical Science



Achieving Higher Diagnostic Results in Stereotactic Brain Biopsy by Simple and Novel Technique

Salih Gulsen

Baskent University Medical Faculty Hospital - Neurosurgery, Maresal Fevzi Cakmak cad. 10. sok. No: 45, Ankara 06540, Turkey

Abstract

Citation: Gulsen S. Achieving Higher Diagnostic Results in Stereotactic Brain Biopsy by Simple and Novel Technique. OA Maced J Med Sci. 2015 Mar 15; 3(1):99-104. http://dx.doi.org/10.3889/oamjms.2015.016

Key words: Brain Tumour; Diffuse infilitrative; Eloquent Areas; Stereotactic Biopsy; Diagnostic rate.

Correspondence: Salih Gulsen, MD. Department of Neurosurgery, Faculty of Medicine, Baskent University Medical Faculty Department of Neurosurgery, Fevzi Cakmak Caddesi 10. Sokak no: 45, Cankaya, Bahcelievler, Ankara 06490. Turkey. Business Phone: 0090 312 212 68 68 /1362. FAX: 0090 3122237333. E.mail: sallingulsen07@gmail.com

Received: 09-Dec-2014; Revised: 12-Jan-2015; Accepted: 13-Jan-2015; Online first: 22-Jan-2015

Copyright: © 2015 Salih Gulsen. This is an open access article distributed under the terms of the Creative Commons Attribution License, which permits unrestricted use, distribution, and reproduction in any medium, provided the original author and source are credited.

Competing Interests: The authors have declared that no

BACKGROUND: Neurosurgeons have preferred to perform the stereotactic biopsy for pathologic diagnosis when the intracranial pathology located eloquent areas and deep sites of the brain.

AIM: To get a higher ratio of definite pathologic diagnosis during stereotactic biopsy and develop practical method.

MATERIAL AND METHODS: We determined at least two different target points and two different trajectories to take brain biopsy during stereotactic biopsy. It is a different way from the conventional stereotactic biopsy method in which one point has been selected to take a biopsy. We separated our patients into two groups, group 1 (N=10), and group 2 (N= 19). We chose one target to take a biopsy in group 1, and two different targets and two different trajectories in group 2. In group 2, one patient underwent craniotomy due to hemorrhage at the site of the biopsy during tissue biting. However, none of the patients in both groups suffered any neurological complication related biopsy procedure.

RESULTS: In group 1, two of 10 cases, and, in group 2, fourteen of 19 cases had positive biopsy harvesting. These results showed statistically significant difference between group 1 and group 2 (P<0.05).

CONCLUSIONS: Regarding these results, choosing more than one trajectories and taking at least six specimens from each target provides higher diagnostic rate in stereotaxic biopsy taking method.

Introduction

Stereotaxic biopsy taking method has been used to obtain a tissue diagnosis for intracranial lesions that are not possible to extract it from cerebrum, cerebellum or brainstem [1-5]. Moreover, this method is also applicable to patients who have not reserve to tolerate cranial surgery due to any systemic disease [6-8]. As well, in terms of technical provide stereotactic approach specificity and precise targeting of any lesion within cranium, and it shows an accuracy ranging from 1.2 to 2.8 mm [9-12]. Moreover, stereotactic needle biopsy has been used in daily neurosurgical practice because of the low complication ratio and high rate of diagnostic yield of this procedure [13-16]. Moreover, stereotactic brain biopsy gives positive results in 40-99 percent of cases [16-19].

Different authors use combined one or more techniques to increase the positive results in their series [18-20]. Also, in a study, authors took more samples in number from the lesion during stereotactic brain biopsy than previous ones [19]. These authors took samples from the different zones of the lesion along one single trajectory of the probe, and they have had increased ratio of positive results from taken specimens [17-19]. In our cases, we decided to follow a little different procedure which was to take more tissue specimens by biopsy forceps in number from two separate targets and two distinct trajectories of the lesions. Moreover, we hypothesized that using different trajectories and taking more tissue samples numerically by biopsy forceps would give better results regarding diagnostic yield of this procedure. In this study, we investigated whether the higher number of tissue samples by biting (Number of the taken specimen by biopsy forceps) would result in higher diagnostic rate. To provide this objective, we separated our patients into two groups regarding the number of the taken biopsy of each case. If the number of the taken biopsy was equal to ten or less than ten with one target and one trajectory line, these cases were included in group 1. Also, If the number of the taken biopsy was more than 10 with two targets and two trajectory lines, these cases were included to group 2. Additionally, group 1 consisted of 10 cases, and group 2 consisted of 19 cases. Lastly, we statistically compared our biopsy results and the number of taken samples from each patient in both groups.

Materials and Methods

We performed the biopsy procedure by an arc-based frame system (Fischer ZD, Germany). CT (Computerized Tomography) guided stereotactic biopsy was carried out on 29 patients at Baskent Medical Faculty University Department Neurosurgery between 2008 and 2014. We selected our patients regarding their lesion location and the invasiveness of the lesion. Namely, if any lesion showed diffusely infiltrating features and it was located any eloquent areas - Heschyl gyrus, motor cortex, etc.-, we preferred to take stereotactic biopsy from those patients. Specifically, we decided to increase the number of taken biopsy and the trajectory for taking biopsy from each patient because of our low diagnostic ratio results. Firstly, we made cranial magnetic resonance imaging (MRI), and if the cranial MRI signs are in accordance with our criteria mentioning above, we perform cranial CT without contrast enhancement then with contrast enhancement. In addition, we compare MRI and CT findings. Then we decided whether to perform CT quided stereotactic biopsy. For example, if we identify the lesion in cranial MRI but not with cranial CT, we do not perform stereotaxic biopsy. Besides, we did not perform stereotactic biopsy in patients with severe neurologic deficit such as hemiplegia, aphasia dysphasia and patients showing increased intracranial pressure symptoms and signs of midline shift their CT or cranial MRI. Lastly, we excluded the patients with any blood coagulation problem. We showed the characteristics of the patients in Table 1 and 2.

We firstly investigated abnormal density areas on cranial CT, and if we detected abnormal density areas correlating with contrast-enhanced areas of cranial MRI of the patient, we did not apply contrast-enhanced cranial CT. However, we did not observe any abnormal density areas at the cranial CT. Then we performed contrast-enhanced cranial CT, and we compared it with contrast-enhanced cranial MRI. Finally, if we found any correlation between the cranial

MRI and its corresponding CT, then we performed CT quided biopsy.

Table 1: Characteristics of the Group 1.

Cases	Gender	Age	Number of Taken Biopsy	Results	Pathologic Diagnosis	Hemorrhage
Case 1	Male	61	8	Negative	Insufficient Sampling	No Hemorrhage
Case 2	Male	9	4	Negative	Insufficient Sampling	Hemorrhage *
Case 3	Female	60	8	Positive	Malign Lymphoma	No Hemorrhage
Case 4	Female	56	10	Negative	Insufficient Sampling	Hemorrhage *
Case 5	Female	52	10	Negative	Insufficient Sampling	Hemorrhage *
Case 6	Male	29	6	Negative	Insufficient Sampling	No Hemorrhage
Case 7	Male	59	6	Negative	Insufficient Sampling	No Hemorrhage
Case 8	Male	58	10	Positive	Anaplastic Astrocytoma	No Hemorrhage
Case 9	Female	52	10	Negative	Insufficient Sampling	Hemorrhage*
Case 10	Female	56	10	Negative	Insufficient Sampling	No Hemorrhage

After determining eligibility of the patients for CT guided biopsy, we selected the target on the cranial CT for biopsy. We selected one target with one trajectory in group 1 and took the biopsies from 4 to 10 in number by biopsy forceps. Furthermore, in group 2, we selected two targets with two different trajectories on cranial CT with or without contrastenhanced CT. Moreover, we took the biopsies from each case from 11 to 39 in number by biopsy forceps in group 2. After biopsy taking, we send the specimens to the pathology department within saline physiologic solution. Of particular note, we never squeezed the specimen to prevent any damage to its texture. Pathologists at our institute decided on the pathologic diagnosis of the specimens.

Table 2: Characteristics of the Group 2.

		u. u	0.0	00 00	-		
Cases	Gender	Age	Number of	Taken Biopsy	Results	Pathologic Diagnosis	Hemorrhage
Case 1	Female	64	11		Negative	Insufficient Sampling	No Hemorrhage
Case 2	Female	49	15		Positive	Glioblastoma	Hemorrhage *
Case 3	Female	50	11		Positive	Glioblastoma	Hemorrhage *
Case 4	Female	53	12		Positive	Grade 2 Astrocytoma	Hemorrhage *
Case 5	Female	49	12		Positive	Malign Lymphoma	No Hemorrhage
Case 6	Female	57	14		Negative	Insufficient Sampling	No Hemorrhage
Case 7	Female	78	20		Negative	Insufficient Sampling	No Hemorrhage
Case 8	Female	60	15		Positive	Anaplastic Astrocytoma	No Hemorrhage
Case 9	Female	29	36		Positive	Grade 2 Astrocytoma	No Hemorrhage
Case 10	Male	76	17		Positive	Glioblastoma	No Hemorrhage
Case 11	Male	28	39		Positive	Malign Lymphoma	Hemorrhage *
Case 12	Male	50	18		Negative	Insufficient Sampling	No Hemorrhage
Case 13	Male	57	29		Positive	Glioblastoma	Hemorrhage *
Case 14	Female	35	37		Positive	Malign Lymphoma	Hemorrhage *
Case 15	Male	35	12		Negative	Insufficient Sampling	No Hemorrhage
Case 16	Female	71	13		Positive	Glioblastoma	No Hemorrhage
Case 17	Male	63	12		Positive	Glioblastoma	No Hemorrhage
Case 18	Male	53	14		Positive	Anaplastic Astrocytoma	No Hemorrhage
Case 19	Male	70	30		Positive	Vasculitis	Hemorrhage **

We presented the pathological diagnosis and surgery related complications in Table1 and 2. Also, preoperative and postoperative cranial CT and preoperative cranial MRI examples of different cases are shown in figures (Fig. 1 - Fig. 8). We evaluated histopathologic results with Chi-Square test using SPSS 11 (SPSS, Chicago, IL, USA) (Fig. 9). In addition, we used Student T-test to compare group 1 and group 2 regarding the number of taken biopsy (Fig.10). Value of p < 0.05 was set to be statistically significant.

Results

The age of the 29 cases (15 females, 14 males) ranged from 9 to 76 years. The average age of the patients, in group 1, 49.2 and theirs age standard deviation was 16.87. As well, in group 2, the mean

age of the patients was 54 and theirs age standard deviation was 14.80 (Table 1, 2).

Statistical Analysis

We evaluated histopathologic results with Chi-Square test using SPSS 11 (SPSS, Chicago, IL, USA). In addition, we used Independent- Samples T-test to compare group 1 and group 2 regarding the number of taken biopsy. Additionally, a value of p <0.05 was set to be statistically significant for both of the test (Fig. 9). Moreover, we found meaningful statistical difference between two groups regarding histopathologic results. Chi-Square test results showed that Pearson Chi-square value is 7.365 with one degree of freedom, and its asymptomatic significance is 0.006 (p<0.006). Also, we found meaningful statistical difference between two groups regarding taken by biopsy in number (P <0.001) (Fig. 10).

Histological Diagnosis

We obtained pathologic diagnosis in two of 10 cases in group 1, and one of them was anaplastic astrocytoma and the other one was malign lymphoma. Also, of the group 2, pathological diagnosis was obtained in fourteen of 19 cases. Moreover, six of them were glioblastoma, two of them were anaplastic astrocytoma, and two of them were low-grade astrocytoma, and three of them malign lymphoma and the last one was vasculitis. We showed the characteristics of in Table 1 and 2.

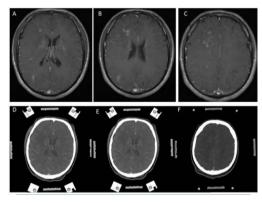

Figure 1 (Group 2, case 11): A, B, C - Contrast-enhanced (Gadolinium) T1 weighted cranial MRI in axial sections showing diffuse infiltrative multiple lesions around lateral ventricles and centrum semiovale. D, E, F - Contrast-enhanced (Metrizamide) cranial CT in axial sections showing weak contrast enhancement, and its contrast enhancing regions is corresponding with his MRI appearances. Note: This cranial CT was taken with a stereotactic frame before the operation.

Complications

We totally experienced bleeding while taking biopsy in eleven cases in both groups. Additionally, four of them in group 1 and 6 of them in group 2. We stopped the bleeding in 9 cases with pouring of the

physiologic saline solution and aspirating it through stylet. Also, postoperative control CT showed no hematoma, but little hemorrhage at the site of the biopsy causing no mass effect and any sign or symptom related to this hemorrhage, in two cases in group 2 (Fig 2, Fig. 5). In both groups of the patients suffering from bleeding during biopsy, we use stylet to send physiologic saline as an irrigating solution to the region of biopsy to cease the bleeding. However, in one case that was from group 2, we had to make craniotomy stop bleeding because of the hematoma at the site of the biopsy (Fig.6-8). However, none of the patients in both groups had suffered from morbidity and mortality related to the biopsy procedure.

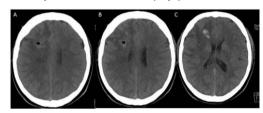

Figure 2 A, B, C: Cranial CT following the procedure showing little amount of hemorrhage that is not caused any symptoms and signs.

Discussion

The biting capacity of the biopsy forceps – for taking samples from the cerebrum- may change regarding different manufacturers of these devices even with the same size of biopsy forceps [15]. Moreover, biopsy forceps is made of titanium and very tiny devices in order to prevent any complication while biting of the subcortical cerebral tissue [1-5]. So it can be easily changed its calibration of its mouth during the sterilization procedure and inappropriate using of it [15].

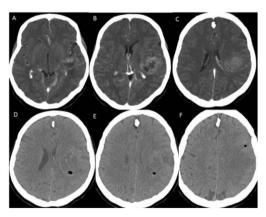

Figure 3 (Group 2, case 8): A, B, C - Contrast-enhanced (Metrizamide) cranial CT in axial sections showing weak contrast enhancement at the insular region. Note: This cranial CT was taken with a stereotactic frame before the operation. D, E, F - Cranial CT following the procedure showing no hemorrhage. Also, this cranial CT showing two different target points with two different trajectories marked oval shaped hypodens areas at the centrum semiovale and around the insula on the left hemisphere.

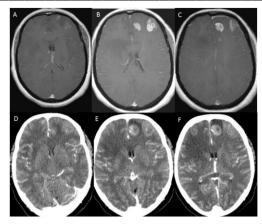

Figure 4 (Group 2, Case 2): A, B, C - Contrast-enhanced (Gadolinium) T1 weighted cranial MRI in axial sections showing multiple hyperintense lesions at the anterior part of the frontal lobe of the left hemisphere. D, E, F - Contrast-enhanced (Metrizamide) cranial CT in axial sections showing weak contrast enhancement at the anterior part of the frontal lobe, and its contrast enhancing region is corresponding with his MRI appearances. Note: This cranial CT was taken with a stereotactic frame before the operation.

Also, recently one of our biopsy forceps was broken in anyhow during the sterilization process. So changing of the calibration of the mouth during cleansing and sterilization may affect the biting capacity. Then this may cause insufficient volume of harvested tissue from the lesion within cerebrum [15]. Therefore, we developed a strategy to eliminate all of these drawbacks and to increase the positive rate of biopsy results. According to this strategy, we determined two different target points with two different trajectories to take a specimen, and we bited at least six times from each of the targets. Firstly, we thought that increased number of biting from the targets would cause more complication -hemorrhagebut it did not proceed what we would expect. In group 1, consisting of ten patients, four of ten patients suffered from intracranial hemorrhage.

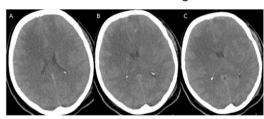

Figure 5 A, B, C: Cranial CT in axial sections following the biopsy procedure showing very little amount of bleeding.

Moreover, in group 2 (consisting of nineteen patients) six of them suffered from intracranial hemorrhage. Except one patient from group 2, we controlled the hemorrhage at the site of the biopsy by irrigating in both groups. However, we had to perform a craniotomy and evacuate the hematoma in one patient from group 2. This patient also showed good recovery and had no hemorrhage related signs and symptoms. In this case, we took 30 specimens to make a diagnosis. This patient would have been

undergone chemotherapy with the diagnosis of brain lymphoma regarding cranial MRI findings if we had not taken biopsy. Moreover, this case received the diagnosis of central nervous system (CNS) vasculitis instead of lymphoma (Fig. 6-8).

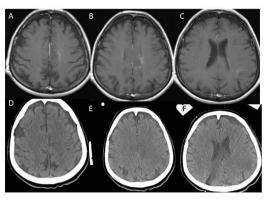

Figure 6 (Group 2, case 19): A, B, C - Contrast-enhanced (Gadolinium) T1 weighted cranial MRI in axial sections showing weak hyperintense lesions on the left parasagittal region of the centrum semiovale and around left lateral ventricular area. D, E, F-Cranial CT without contrast in axial sections showing hypodense areas on the left parasagittal region of the centrum semiovale and around left lateral ventricular region corresponding with hypodense areas of cranial MRI.

We think that intracranial hemorrhage of this patient would have been developed due to this patient's vasculitis rather than taking multiple biopsies from two different targets. We performed cranial MRI angiography and diffusion MRI in the early period of the bleeding and also seven months later. Both of them showed no injury to the major vasculature and infarct zone (Fig. 8). This finding also supports our notion that the hemorrhage ensued due to vasculitis. So our results showed better diagnostic results even increasing the risk of hemorrhage. However, we encountered increasing hemorrhage risk in group 2; none of the patients in group 2 has been suffered any hemorrhage related mortality and morbidity.

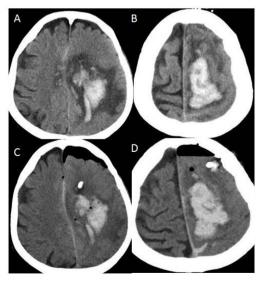

Figure 7 A, B: Cranial CT of the axial sections showing hematoma at the left centrum semiovale after biopsy procedure; C, D: After hematoma evacuation.

The effectivity of the stereotactic biopsy is still under debate because of the inconclusive results of different studies. Some authors have claimed high diagnostic yield about the stereotactic biopsy [15-20]. However, a pathologic diagnosis could not be picked up approximately in 15 % of cases in others' studies [12, 15-20].

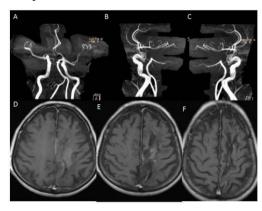

Figure 8: A, B, C - Cranial MR angiography showing no damage any arterial structures due to the biopsy procedure. D, E, F - Cranial MRI showing complete resorption of the hematoma 7 months later of the operation.

Some authors mentioned the risks nondiagnostic biopsy and listed those them as nonneoplastic lesions, deep lesions, small lesions and the lesions with very low contrast enhancement [12, 15-21]. Besides in a study showed that the patients diagnosed with any pathology, 43.7% of whom needed to second biopsy because of progression or unresponsiveness to the treatment [12, 16-21]. So, surgeons intraoperatively would manage diagnostic biopsy to prevent nondiagnostic or misdiagnostic results using some supplementary methods to increase the rate of positive pathologic diagnosis. For example, taking crush cytology and conventional histology of paraffin-embedded sections and frozen section, but the results of these methods also did not provide better results, according to previous studies [19-22].

			Results			
			negative	positive	Total	
Groups	Group 1	Count	8	2	10	
		Expected Count	4.5	5.5	10.0	
		% within Groups	80.0%	20.0%	100.0%	
	Group 2	Count	5	14	19	
		Expected Count	8.5	10.5	19.0	
		% within Groups	26.3%	73.7%	100.0%	
Total		Count	13	16	29	
		Expected Count	13.0	16.0	29.0	
		% within Groups	44.8%	55.2%	100.0%	

	Value	df	Asymp. Sig. (2-sided)	Exact Sig. (2- sided)	Exact Sig. (1- sided)
Pearson Chi-Square	7.635ª	1	.006		
Continuity Correction ^b	5.618	1	.018		
Likelihood Ratio	7.983	1	.005		
Fisher's Exact Test	1 1			.016	.008
Linear-by-Linear Association	7.371	1	.007		
N of Valid Cases	29				

Figure 9: Chi-Square test is showing statistically significant difference between group 1 and group 2 regarding histopathological results of the cases.

Increasing the number of taken biopsy by biting to achieve better diagnostic results has already been reported [19]. The authors numerically took biopsies ranged between 1 and 6 bits from one trajectory, and The diagnostic accuracy increased from 76.5% for single biopsies to 84% and 88.2% for 2 and 3 bits, respectively, and 100% for biopsies with 5 to 6 bits. Thus. These results confirm that stereotactic claimed that procedures involving multiple bits result with a high diagnostic yield [19]. Moreover, some authors advocate that taking a biopsy from the center of the lesion would increase to hold positive result while making stereotactic biopsy from the cerebrum [20-23]. On the contrary, few authors advocate that taking biopsy from the center of the lesion would lead to misdiagnosing [22-24].

		Group	s h		Mean	St	d. Deviati		td. Error Mean		
BitingNur	mber	Group	1	10	8.2000		2.201	01	.6960	2	
		Group	2	19	19.3158		9.661	22	2.2164	4	
					Independent	Samples	Test				
			Levene's Testiti Varian	re Equality of ces	Independent	Samples	Test	Hest for Equality	y of Means		
			Levene's Testiti Varias	or Equality of ces	Independent		Test			95% Confidence Differe	
			Levene's Text B Varian	or Equality of ces Sig	Independent	Samples	Test Sig. (2-tailed)	Hest for Equality Mean Difference	y of Means Std. Error Diffurence		
	Equal variance Issumed found		Levene's Tests Varian F 13.091	ces	Independent			Mean	Stat. Error	Differe	nce

Figure 10: Independent sample Student T test is showing statistically significant difference between group 1 and group 2 concerning the number of taken biopsy.

From another point of view, a few of neoplasms show central necrosis, including glioblastoma, malignant lymphoma, and metastases [22-28]. In these cases, taking biopsy from the central target would cause necrotic or nondiagnostic tissue samples [22-28]. On the contrary, taking biopsy from the peripheral part of the lesions would cause sampling of gliotic tissue or normal cerebral tissue [22-24].

Additionally, a few tumors show regionally homogeneous features, including metastatic carcinoma and melanoma, oligodendroglioma, ependymoma. primitive neuroectodermal tumor, meningioma, and malignant lymphoma [22-28]. In these tumors, neoplastic cells and reactive tissue intermingle due to regional homogenous feature of these tumors [22-28]. So, pathologic investigation of the biopsy taken from the local homogenous areas may result in gliosis or negative biopsy results [22-28]. In addition, failure of the recognition of the neoplastic cell type would cause a nondefinitive diagnosis of the taken biopsy [25-28].

Another facet of the nondefinitive diagnosis of the taken biopsy may be sampling limitations [23-25]. especially important for regionally heterogeneous neoplasms, including astrocytomas and germ cell neoplasms because the limited volume of the harvested tissue would hinder the exact diagnosis of the biopsy specimen [22-26]. As a result, higher grade astrocytoma is commonly underdiagnosed or misdiagnosed as lower- grade astrocytoma rather than higher grade astrocytoma

due to necrotic areas of the harvested biopsy tissue [26]. If the cranial MRI findings suggest higher grade astrocytoma, the biopsy result would show low-grade astocytoma. In these situations, the biopsy should be retaken from a different place to avoid misdiagnosis [24-26].

We offer to select two different target points and two different trajectories for taking biopsy because group 2 had higher diagnostic rate than that of group 1. Namely, fourteen of 19 patients had the pathologic diagnosis in group 2, but two of 10 patients in group 1 had the pathologic diagnosis. Moreover, we did not encounter any surgery related morbidity and mortality in both groups. However, in one case in group 2, the patient suffered from intracranial hemorrhage needed surgical evacuation. Also, this patient showed good recovery and no signs or symptoms related to this hemorrhage. These results showed that selection more than one point and taking at least six biopsies from each target would increase the positive pathologic harvesting.

In brief, targeting at least two different points with two different trajectories and taking at least six samples from each target would help to improve the positive results. Moreover taking more samples would not cause more complications than that of the procedure taken biopsy less than ten samples from one target side.

References

- 1. Apuzzo ML, Sabshin JK. Computed tomographic guidance stereotaxis in the management of intracranial mass lesions. Neurosurgery. 1983; 12: 277-85.
- 2. Ostertag CB, Mennel HD, Kiessling M Stereotactic biopsy of brain tumors. Surg Neurol. 1980; 14: 275–83.
- 3. Edner G. Stereotactic biopsy of intracranial space occupying lesions. Acta Neurochir (Wien). 1981;57: 213–34.
- 4.Grunert P, Ungersbock K, Bohl J, Kitz K, Hopf N. Results of 200 intracranial stereotactic biopsies. Neurosurgery. 1994; 17: 59-66.
- 5. Hall WA. The safety and efficacy of stereotactic biopsy for intracranial lesions. Cancer. 1998; 82: 1749-55.
- 6. Kim JE, Kim DG, Paek SH, Abd Jung HW. Stereotactic biopsy for intracranial lesions: reliability and its impact on the planning of treatment. Acta Neurochir (Wien). 2003; 145: 547-54.
- 7. Jackson RJ, Fuller GN, Abi-Said D, Lang FF, Gokaslan ZL, Shi WM, Wildrick DM, Sawaya R. Limitations of stereotactic biopsy in the initial management of gliomas. Neuro-oncol. 2001; 3: 193-200.
- 8. Scerrati M, Rossi G. The reliability of stereotactic biopsy. Acta Neurochir Suppl. 1984; 33: 201–5.
- 9. Smith JS, Quiñones-Hinojosa A, Barbaro NM, McDermott MW. Frame-based stereotactic biopsy remains an important diagnostic tool with distinct advantages over frameless stereotactic biopsy. J Neurooncol. 2005;73: 173-9.
- 10. Hall WA. The safety and efficacy of stereotactic biopsy for intracranial lesions. Cancer. 1998;82: 1749–55.
- 11.Grossman R, Sadetzki S, Spiegelmann R, Ram Z. Hemorrhagic complications and the incidence of asymptomatic bleeding

- associated with stereotactic brain biopsies. Acta Neurochir (Wien). 2005; 147:627–31.
- 12. Waters JD, Gonda DD, Reddy H, Kasper EM, Warnke PC, Chen CC. Diagnostic yield of stereotactic needle-biopsies of subcubic centimeter intracranial lesions. Surg Neurol Int. 2013; 17: 176-81
- 13. McGirt MJ, Woodworth GF, Coon AL, Frazier JM, Amundson E, Garonzik I, Olivi A, Weingart JD Independent predictors of morbidity after image-guided stereotactic brain biopsy: a risk assessment of 270 cases. J Neurosurg. 2005; 102:897–901.
- 14. Zacest A, Berk C, Burchiel KJ. Precision and accuracy of stereotactic targeting in patients undergoing repeat stereotactic surgery. Stereotact Funct Neurosurg. 2009; 87:168-73.
- 15. Kim SH, Chang WS, Kim JP, Minn YK, Choi J, Chang JW, Kim TS, Park YG, Chang JH. Peripheral compressing artifacts in brain tissue from stereotactic biopsy with side cutting biopsy needle: A pitfall for adequate glioma grading. Clin Neuropathol. 2011;30: 328-32.
- 16. Cappabianca, P, Spaziante, R, Caputi, F. Accuracy of the analysis of multiple small fragments of glial tumors obtained by stereotactic biopsy. Acta Cyto. 1991; 35: 505-11.
- 17. Woodworth G, McGirt MJ, Samdani A, Garonzik I, Olivi A, Weingart JD. Accuracy of frameless and frame-based image-guided stereotactic brain biopsy in the diagnosis of glioma: comparison of biopsy and open resection specimen. Neurol Res. 2005; 27: 358–62.
- 18. Ferreira MP, Ferreira NP, Pereira Filho Ade A, Pereira Filho Gde A, Franciscatto AC. Stereotactic computerized tomography guided brain biopsy: diagnostic yield based on a series of 170 patients. Surg Neurol. 2006; 65:27–32.
- 19. Jain D, Sharma MC, Sarkar C, Deb P, Gupta D, Mahapatra AK. Correlation of diagnostic yield of stereotactic brain biopsy with number of biopsy bits and site of the lesion. Brain Tumor Pathol. 2006: 23:71–5.
- 20. Dammers R, Schouten JW, Haitsma IK, Vincent AJ, Kros JM, Dirven CM. Towards improving the safety and diagnostic yield of stereotactic biopsy in a single centre. Acta Neurochir. 2010; 152:1915–21.
- 21. Collaco LM, Tani E, Lindblom I, Skoog L. Stereotactic biopsy and cytological diagnosis of solid and cystic intracranial lesions. Cytopathology. 2003; 14:131–5.
- 22. Zoeller GK, Benveniste RJ, Landy H, Morcos JJ, Jagid J. Outcomes and management strategies after nondiagnostic stereotactic biopsies of brain lesions. Stereotact Funct Neurosurg. 2009; 87:174-81.
- 23. Woodworth GF, McGirt MJ, Samdani A, Garonzik I, Olivi A, Weingart JD. Frameless image-guided stereotactic brain biopsy procedure: diagnostic yield, surgical morbidity, and comparison with the frame-based technique. J Neurosurg. 2006; 104:233–7.
- 24. Gaudin PB, Sherman ME, Brat DJ, Zahurak M, Erozan YS. Accuracy of grading gliomas on CT-guided stereotactic biopsies: a survival analysis. Diagn Cytopathol. 1997; 17:461- 6.
- 25. Soo TM, Bernstein M, Provias J, Tasker R, Lozano A, Guha A. Failed stereotactic biopsy in a series of 518 cases. Stereotact Funct Neurosurgery. 1995; 64:183-96.
- 26. Takahashi H, Sugai T, Uzuka T, Kano M, Honma J, Grinev I, Tanaka R. Complications and diagnostic yield of stereotactic biopsy for the patients with malignant brain tumors. No Shinkei Geka. 2004; 32: 135-40.