Periodontal Disease in Immunodeficient Patients: Clinical Guidelines for Diagnosis and Management

{96}

Morvarid Oveisi¹, Oriyah Barzilay², Ahmed A. Hanafi³

^{1,2,3}Group of Matrix Dynamics, Faculty of Dentistry, University of Toronto.
³Periodontology Department, Faculty of Oral and Dental Medicine, Cairo University

Corresponding Author: Morvarid Oveisi Email: Morvarid.oveisi@gmail.com

Access this Article Online



www.idjsr.com Use the QR Code scanner to access this article online in our database

Article Code: IDJSR SE 0171

Abstract

Primary immunodeficiency diseases are rare hereditary conditions that usually occur at a young age; however, secondary immunodeficiency is acquired due to disease, drug treatment and is increasing in frequency among the population. Although periodontal diseases related to these conditions are secondary to other life threatening manifestations, they are very common and easily detectable by the patient, patient guardians and periodontists. Periodontists have a major role in both helping to detect undiagnosed diseases, as well as improving the oral care of diagnosed patients, thus a thorough knowledge of these conditions, causes, local and systemic involvement, diagnostic tools and proper management is very important. This article summarizes selected primary and secondary immunodeficiency conditions such as neutropenia, leukocyte adhesion deficiency (LAD) and Chediak-Hegashi syndrome, and places schematic, diagnostic, and management steps that may help periodontists manage unexplained severe periodontal diseases related to immunodeficiency.

Introduction

Immunodeficiency diseases are defects in the immune system in which the host defense mechanism cannot function properly. Primary immunodeficiency is inherited and therefore is caused by a gene defect. However, secondary immunodeficiency conditions are acquired and usually happen due a defect of lymphocyte function as a result of the usage of drugs, irradiation or invasion of pathogens such as HIV virus and measles.[1]

There are many types of diseases caused by primary immunodeficiency, which is a result of a defect in Tcell or B-cell function, antibody deficiency, or loss of phagocyte function and/or number[2], which for the latter these can be included as any deficiency in the adhesion process of neutrophil [3], NADPH oxidase or chemotaxis.[4]

The epidemiology of the diseases differ based on race, gender, ethnic factors and geographic region[4]. It has been estimated that one in 1200 people are affected by primary Immunodeficiency. Due to cancer therapies, usage of immunosuppressant's and other biological therapies, the occurrence of secondary immunodeficiency is growing. Organ damage is preventable if there is minimal delay in the diagnosis of immunodeficiency[5].

Periodontal disease is an inflammatory state of the gingiva which affects the supporting structure of the teeth.[6, 7]. Periodontal disease is caused by plaque accumulation, and poor dental hygiene[8] leading to inflammation of surrounding tissue[4].It has been observed that individuals suffering from any types of immunodeficiency diseases may manifest some oral, dental and facial problems[4]which include periodontal diseases, oral lesions and developmental abnormalities. These can be a sign of immunity defect. Therefore, it is crucial for physicians and dentist to be able to recognize these systematic disorders by the oral manifestation, carry out an accurate diagnosis and perform the corresponding treatment[9].

Neutropenia

Neutropenia is defined by a low absolute neutrophil count (ANC) in the blood lasting more than 6 months, which can cause recurrent infections to a patient [10] with varying severity from stomatitis and gingivitis, to more severe pneumonia and sepsis. [11] Different forms of neutropenia such as cyclic neutropenia, chronic benign neutropenia and severe congenital neutropenia (Kostmann syndrome) can all cause periodontal disease.[10, 12]

Chronic benign neutropenia

Chronic neutropenia is defined by a non-cyclic low count of neutrophils in the blood without a known underlying systemic disease lasting less than 6 months. It is the most common form of neutropenia in infants and children and is usually not inherited. 80-98% of patients tested positive for the antineutrophil antibody [13]. Its manifestation is less severe than Kostmann syndrome, includes high incidence of otitis media, upper respiratory infections, lymphadenopathy and pneumonia but may develop into life threatening infections and sepsis.[10]

Oral Manifestations includes severe gingival inflammation, edematous and hyperplastic papilla,[14] may progress into periodontitis [15]leading to severe horizontal bone loss and teeth mobility [16]

Diagnosis is achieved by a persistent ANC 0.5×10^{9} /l with a normal total white blood cell count due to elevated numbers of lymphocytes and monocytes [17] and confirmed by anti-neutrophil antibody.

Kostmann Syndrome

Severe congenital neutropenia (Kostmann Syndrome) is a rare hereditary syndrome characterized by a very low ANC (less than 0.2×10^9 /l) [18] due to maturation arrest during myelopoiesis process [4]and increased apoptosis of myeloid progenitor cells in bone marrow.[19]

Initial symptoms can be summarized as recurrent bacterial infections of the skin, mucosa leading to cellulitis, perirectal abscess, stomatitis, meningitis, pneumonia, and sepsis [20]. Long term symptoms are periodontitis, splenomegaly and hepatomegaly, osteoporosis and myelodysplastic syndrome/acute myeloid leukaemia (MDS/AML) [19].

Oral findings are usually more severe than other forms of neutropenia, with recurrent painful ulceration, [21] diffuse gingival inflammation, alveolar bone loss, teeth mobility and loss of both dentition [22]

Persistent ANC less than $0.5 \times 10^{9}/1$ is a significant laboratory finding and diagnosis is confirmed with bone marrow aspiration showing an arrest of neutrophil hematopoiesis at the promyelocyte/myelocyte stage.[10]

Cyclic neutropenia

Cyclic Neutropenia is characterized by the repetitive occurrence of neutropenia at average of 21 day period and last for approximately 3-6 days[23].The mutation is passed along in an autosomal dominant manner. It has been observed that this disease is associated with the mutation in ELA2 gene mapped to chromosome 19p13.3 which encodes neutrophil elastase. Mutations in this gene lead to a shortened neutrophil life[24].

It is characterized by fever, mouth ulcers, lymphadenopathy, multiple abscess formation, exhaustion and susceptibility of infection which can be lethal [25-29]. Reduction in the number of polymorph nuclear leukocytes (PMNs) can be associated with rapid and destructive periodontal disease including aphthous-like lesions[10].

The initial oral characterization of patient includes repetitive ulceration showing little evidence of an inflammatory halo[30], severe gingival inflammation and recession[14, 25],which extended from the gingiva into the alveolar mucosa[25].Recurrent gingival bleeding along with fever was noted as a sign of this disease [25, 31],pocket depths exceeded the 6- to 8-mm range[25] with various levels of tooth mobility [31].

Diagnosis requires serial measurements of the ANC (<1,500) daily or at least three times per week for four to six weeks[32].

It has been demonstrated that Granulocyte Colony-Stimulating Factor(GCSF) can be an efficient treatment for neutropenia[33], as it can lead to a 10 fold increase in ANC and result in a higher life expectancy[34].

Dental management is necessary for these patients to control infections.

- Regular dental appointments to check for the accumulation of bacterial plaque.
- Use of chlorhexidine gluconate mouth wash and a light polishing and scaling in some part of the teeth [25, 31].
- Prophylactic antimicrobials.
- Invasive dentistry should be avoided in neutropenic episodes.
- Oral surgeries to be performed only under specific antibacterial (after microbiological testing) and corticosteroid coverage [21]

LAD

LAD is a rare, autosomal recessive, primary immunodeficiency syndrome; characterized by impaired phagocytic functions[35]. LAD is classified according to causative gene mutation into 3 types: LAD I, LAD II and LAD III [36-38].

{98}-

LAD I is caused by mutation in gene *ITGB2* which encodes for CD11/CD18 [39, 40] and ultimately decreases the expression of three integrins on leukocyte surfaces CD11a,CD11b and CD11c and preventing the adhesion of neutrophils to endothelial cells)[41]. Characterized delayed separation of umbilical cord, major bacterial infections with no pus formation [35] and impaired wound healing [40], the severity of clinical features are directly related to degree of CD18 deficiency and can be divided into severe (less than 1% CD18 expression) and moderate (2.5% to 10% CD18 expression) [42, 43]. Morbidity rate of severe LAD I is high before the age of 5 [44].

In LAD II, different gene mutations cause defects in the specific Golgi GDP-fucose transporter [45, 46] which reduce CD15s (Sialyl-Lewis X) on the leukocyte surface, thus affecting the rolling phase of neutrophil adhesion [35]. This is characterized by mental retardation and less severe infections in adolescence [41]. Less common LAD III, was only reported in 4 patients suffering from bacterial infections [38] and severe bleeding tendency[47], is believed to be caused by general defect in integrin activation [38].

Periodontal involvement starts as gingivitis at a young age, just after primary teeth eruption. Deep pocket formation and extensive bone loss [48, 49] progress until partial or total premature loss of both primary and permanent teeth [35]. Several case reports showed oral ulceration and delayed wound healing in more than 80% of patients.[35]

Primarily, blood test of patients with LAD shows leukocytosis (20,000 to 80,000 cells/ml)[40, 50].Rebuck skin window or Boyden Chamber shows decreased neutrophil migration and is confirmed using flow cytometry which shows CD18 deficiency in LAD I and sialy-Lewis x ligand deficiency in LAD II [51]. Additional histological analysis of gingival biopsy showed abundance of leukocytes in blood vessels and no leukocyte in tissue [52].

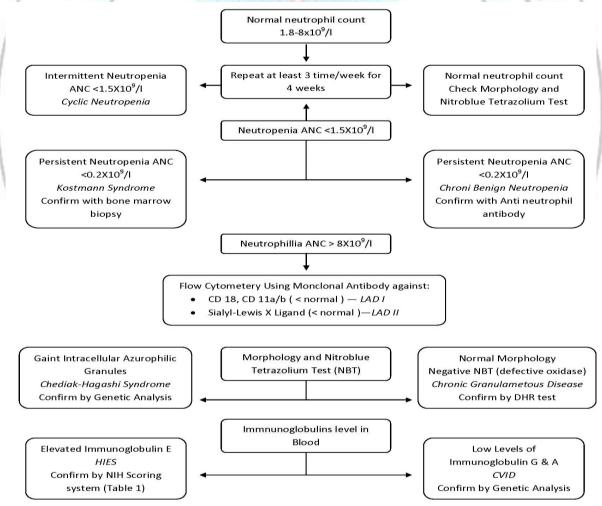

Figure 1: Schematic laboratory tests for diagnosis of listed diseases. LAD, Leukocyte adhesion Deficiency. DHR, Dihydrorhodamine. HIES, Hyper immunoglobulin E syndrome. CVID, Common Variable Immunodeficiency.

{99}-

Bone marrow transplant is the treatment of choice for young LAD patients [53, 54].However if not possible, several maneuvers to adjust host response can be achieved such as white blood cell transfusion, antibiotics, interferon and allogenic stem cell transplant [55]. Periodontal treatment usually ends with tooth loss [10] however maintaining the teeth is advocated with the goal of improving patients' physiologic and psychological health by

- Periodic oral prophylaxis [56]
- Prophylactic Antimicrobial
- Fluoride application and diet counseling
- Extraction should be avoided (due to delayed wound healing)

Chediak-Hegashi Syndrome

Chediakhigashi is a rare condition which is inherited in an autosomal manner. This disease is usually fatal and appears with the irregularly enormous lysosomal granules in the leukocytes [57, 58]. This disorder is characterized by numerous repetitive bacterial infections, oculocutaneous albinism, susceptibility to bruising, and mucosal bleeding as well as peripheral neuropathy. In addition, patients may show neurologic dysfunction and movement disorders[3]. Furthermore, the accelerated phase of CHS named Hemophagocyticlymphohistiocytosis (HLH) can be by cytopenia, fever. recognized bleeding. lymphadenopathy and hepatosplenomegaly [59-61]. This disorder is connected to the fusion of cytoplasmic granules which can take place in the myelopoieses and can lead to the death of myeloid precursors in the marrow and cause neutropenia. Also neutrophils can have a problem in phagocytosis, chemotaxis and killing bacteria[62].

Intraoral examination showed a full mouth plaque score of 85% [63], gingival bleeding and teeth mobility [3, 58], high frequency of periodontal pockets and bone loss at an early age [10, 64, 65], probing showed more than 30% of the sites 5-8mm deep with concomitant recession defects [66]

Blood testing and examination of giant granules within neutrophils, lymphocytes and natural killer cells using nitrobluetetrazolium dye [10] are essential for diagnosis. Bone marrow aspiration and examination of giant eosinophilic or azurophilic cytoplasmic inclusion bodies within the myeloid lineage cells show a positive reaction to peroxidase staining

People with Chediak-Higashi disorder can be recognized at a young age, and bone marrow transplantation can be a positive treatment which can lower the risk of periodontal disease.[3]

It has been noted that continuous periodontal treatments with regular follow up can help patients

avoid further infection and reduce gingival inflammation [67]. In addition, Kornmanet et al described the importance of periodontal therapy in preventing progressive periodontitis [68].

Long-term antibiotic treatment such as amoxicillin[69] is administered to patients with periodontal progressive disease along with metronidazole [70]to help reduce the periodontal probing depth and promote attachment in patients with the milder form of the disease. [67]. However, full mouth extraction is inevitable in patients with severe progressive periodontal disease refractory to treatment .[71]

Chronic granulomatous Disease

Chronic granulomatous disease(CGD) is a very rare immune deficiency syndrome perpetuated genetically. CGD can be characterized by the mutation of nicotinamide adenine dinucleotide phosphate (NADPH) oxidase component, leading to the failure of neutrophils and macrophages in killing invading pathogens by impairing the respiratory burst.

CYBB is a gene responsible for encoding the gp91phox subunit and is reported as the most common site of mutation. Liver abscesses, skin infections, pneumonia, osteomyelitis, as well as cervical or inguinal lymphadenitis can be seen in young patients[72, 73]. Furthermore, infection and sterile hyper inflammation is also present in CGD patient[74].

Management of CDG is based on control of infections. Broad spectrum antibacterial (as cotrimoxazole)[75], antifungal prophylaxis (asitraconazole)[76]. Interferon-y has been shown to improve oxidase activity in neutrophils and monocytes of some patients[77], and to reduce infection rates. Bone marrow transplantation is effective and a more predictable treatment [78].

Some case reports show oral difficulties including oral ulcers[79-84] such as multiple buccal mucosal ulcers in direct contact with dental plaque [81], severe gingivitis, periodontitis [79-81], enamel candidiasis hypoplasia [84], oral [85] granulomatous mucositis in the upper lip[86] and the soft palate [87], geographic tongue[84] and generalized prepubertal periodontitis,[88] loss of attachment and recession of gingival was noted[88] Variations of oral findings in CGD patients [72, 89, 90], and Neutrophil dysfunction[10, 91] are probably due to immunosuppressive therapy specially steroids [92].

Patients with CGD can be diagnosed through flowcytometery, dihydrorhodamine 123 (DHR) assay[93] and the nitrobluetetrazolium Test [94] Treatment:

- Regular dental care and frequent follow-up.
- Antibacterial mouth washes.
- Antibiotics such as clavulanic acid and amoxicillin is needed for any dental work and surgery related to bacteremia[95]
- Antimycotic prophylaxis[95]

Hyper Immunoglobulin E Syndrome

HEIS or Jobs syndrome is a rare multisystemic disease causing host immune defects as well as nonimmunological manifestations [96]. It presents itself in two forms, the more common autosomal dominant (AD-HEIS) and the less common autosomal recessive (AR-HEIS) [97], both characterized by high level of immunoglobulin E levels in blood, chronic eczema, recurrent skin and lung infections [98] and decreased bone density [99]. Although the etiology of disease is not clear, several studies concluded that immune defects may be due to defective neutrophil chemotaxis, humoral and cellular immune response impairment including T-cell cytokine signal disruption.

Recent gene analysis showed that most AD-HIES have a mutation in gene STAT3 which causes poor maturation and activation of T17 helper cells, however AR-HIES (different clinical picture with no dental abnormalities) may be attributed to different gene mutation, TYK2 gene (Tyrosine Kinase 2), or the DOCK8 gene (Dedicator of Cytokinesis 8)[100]. Oral findings of AD-HIES is very characteristic to retention of primary teeth or "Double-row" dentition which is found in most reported cases (due to persistence of Her twig epithelial root sheath on root surface, thus preventing root resorption causing

"HNI

delayed shedding), severe candidiasis and oral infections, poor oral hygiene and high plaque index, gingivitis but rare progression to periodontitis, except for 2 patients [79, 101] (. This data contradicts most immunodeficiency syndromes, which are more likely to cause severe periodontal destruction.)

There is no one laboratory test that confirms HIES, rather a scoring system (fig. 1)-based on all clinical and laboratory tests is used to confirm HIES, therefore diagnosis of HIES is usually difficult. Recently some reported laboratory tests were added to NIH-HIES score, that helps better detect HIES, as very low Th17 CD4 cell count, and the genetic analysis.[102] The presence of retained primary teeth and unerupted permanent teeth resembles other syndromes like Cleidocranial syndrome, Gardner's Syndrome, and Down syndrome. A differential diagnosis with these syndromes is noted and confirmed by clinical and laboratory tests. [103]

Treatment is based on prophylactic antimicrobials, intravenous immunoglobulin, and bone marrow transplant shows some success but not a full recovery [104], dental management is focused on

- Periodic follow up and oral hygiene assessment.
- Extraction of primary teeth at correct time of shedding to prevent permanent teeth impaction and enhance oral hygiene.
- Antifungal and antibacterial for oral infections
- Orthodontic correction if needed.

Prognosis of gingival healing after extraction is fairly good with no complications and in most patients periodontal health of permanent teeth can be maintained.

2012

{101}

 Table 1: Grimbacher et al[105] Scoring System for HIES

Clinical and Laboratory Findings	0	1	2001	3	4_ 0	5	6	7	8	10
Highest serum immunoglobulin E	<200	200-500			501-1000	A. C.			1001-2000	>2000
Skin abscesses	None	1	1-2		3-4	0	\sum		>4	
Pneumonia (episodes)	None	/	1	25	2		3		>3	
Parenchymal lung anomalie	Absent	3	"had all a	2 <u>a</u> 1	Land Contraction	21	Bronchiectasis	Č.	Pneumatocele	
Retained primary teeth	None	1	2	A A	3		10	1	>3	
Scoliosis	<10°				15-20°		2	1	>20°	
Fractures with minor trauma	None				1-2			11	>2	
Highest eosinophil count (cells/_L)	<700		0	700-800			>800	5 1		
Characteristic face	Absent		Mild	T		Present		-		
Midline anomaly	Absent		11	×	11	Present	16	5 /		
Eczema	Absent	Mild	Moderate	1	Sever		10	1		
Upper respiratory infections/year	1-2	3	4-6	8	>6		/ IT			
Candidiasis	None	Oral	Finger Nails	Y	Systemic		A	/		
Fatal infection	Absent		2	>	Present	/	P	0		
Hyperextensibility	Absent			/	Present		57			
Lymphoma	Absent		Present		Present		5/			
High palate	Absent		Present				/			

Common variable immunodeficiency (CVID) is a common heterogeneous primary immune deficiency. Patients with CVID have a deficiency in humoral immunity leading to a defective antibody response, causing repetitive infections of the gastrointestinal and upper respiratory tracts, and susceptibility to some cancers such as lymphoma and autoimmune diseases. Hypogammaglobulinemia has also seen in these patients.

Although normal B-cell numbers have been identified in lymphoid tissue and peripheral blood of patients, it has been noted that B-cells of these individuals have difficulty in differentiating into immunoglobulin-secreting plasma cells. Furthermore, it should be mentioned that the deficiency in monocyte and macrophage function has also been recognized. In addition, in some CVID patients, Tcell malfunction has been identified with decreased CD4 lymphocytes and T-cell receptors, loss of antigen-specific and quick death of T-cells.[4]

Individual suffering from CVID have been diagnosed by having a low level of IgG and IgA[106]. Mutations in a group of genes as*TNFRSF13B* gene[107] involved in B-cells result in having a defected immunity in CVID[108]

Clinical examinations show dental problems such as gingivitis and lichenoid lesions with Wickham striae,[109] necrotizing ulcerative periodontitis (NUP) [109, 110], severe periodontitis and gingival pain along with bleeding and tooth mobility was demonstrated in a case report.[110]

In order to treat CVID, the primary method used is to replace the antibody by an intravenous or subcutaneous means. This occurs in doses of 400-600mg of antibody per kilogram of the patient's weight per month.[111]

Dental management as reported in some case reports include

- Regular oral prophylaxis with crown polishing [109]
- Chlorhexidinedigluconate rinse is recommended twice a day.
- Antibiotic therapy[109, 110] such Amoxycillin and clavulanic acid[109]

Acquired immunodeficiency syndrome

Acquired immunodeficiency syndrome(AIDS) is a disease caused by a human immunodeficiency virus. In this condition HIV targets and attacks T helper cells(CD4) resulting in immune response suppression , the disability of the body's response to the invading pathogen, predisposes the patient to neurological problems, opportunistic infections ,malignancies and oral manifestation [112].

HIV advancement can be detect by monitoring the HIV viral load and T helper cells(CD4+) count, however, it should be noted that there are some common oral manifestations associated with HIV positive patients. Therefore, it can be a useful indicator for screening the immune condition of potential HIV positive individuals and can be easily recognized and detected by clinicians.[113-116]

It has been estimated that 70-90% of individual suffering from HIV manifest oral lesions during their phase of the disease [117-119]. Individuals with oral manifestations have less CD4+ than ones without, and it has been observed that there is a correlation between oral candidiasis and a decrease in the CD4+ count(less than 200 cells/mm3).[120]

Some of the important oral manifestation and Lesions present in HIV positive patients are

- Oral candidiasis (most common oral lesion)
 [113, 121-123] which are divided in to three groups;pseudomembranous candidiasis, erythematous candidiasis and angular cheilitis[114]
- Oral hairy leukoplakia [114].
- ulcerative disease such as herpes simplex virus, Aphthous ulcerations[114, 124], Neutropenic ulceration [124]
- linear gingival erythema[120, 124]
- oral warts-human papilloma virus[124]
- Necrotizing Ulcerative gingivitis and Periodontitis(NUG/NUP)[124, 125]

The follow up appointments are needed for dental care such as scaling and root planning. A 10% povidone-iodine lavage or 0 .12% chlorhexidine gluconate can be used for the elimination of dental plaque and necrotic soft tissue. Utilizing antibiotics such as clindamycin, metronidazole 500g and amoxicillin can be helpful for the treatment. It is crucial to establish proper nutrition in order to reduce potential issues in the oral cavity that can be produced by poor nutrition, as well as manage the patient's pain.[124]

Leukemia

Leukemia is a type of a cancer caused by an uncontrolled differentiation and proliferation of blood cell precursors resulting in the production of immature cells. Clinically, leukemia is classified into two types: chronic and acute, with the acute phase possibly being fatal. In addition, according to histogenicity, leukemia is divided in to lymphocytic or myelocytic depending on the origin of the cells[126-128].

Acute myeloid leukemia(AML) is more common in adults and acute lymphoid leukemia (ALL) is mostly seen in children[128-130]. Acute myeloblastic leukemia (AML) is characterized by symptoms of

4.

7.

pancytopenia including fatigue, weaknesses, infection, gingival bleeding, ecchymoses, menorrhagia, and epistaxis [131, 132]. The direct penetration of leukemic cells in lymph nodes, spleen, central nervous system and gingival has been reported [126, 129, 133-135].

Oral complication can be observed in all types of leukemia[136]. Individuals having leukemia are suffering from extreme enlargement of the gingiva with bleeding[127, 135-139], bulbous along enlargement in the interdental papillae [126, 127] a pale blue gum with glazed texture ,and loss of stippling is one the symptoms of leukemia[126, 127], generalized horizontal bone loss was reported[127] however in some cases bone loss is not recognized[126] Ulceration and petechiae was noted as a frequent sign[135]. In patient with acute monocytic leukemia and acute myelomonocytic leukemia, gingival infiltration of leukemic cells are commonly seen[140].

Diagnosis by complete blood count peripheral blood smear, shows the presence of blast cells and reveals the type and quantity of white blood cells[126], and flow cytometry of peripheral blood are used for leukemia diagnosis[126, 127], biopsy such as bone marrow aspiration also can be used to confirm diagnosis and type of leukemia[126, 127, 135]

Regular oral prophylaxis is needed. Antibacterials can be used in conjugation with scaling and sub gingival debridement to lower the risk of dental infection during the chemotherapy. Tooth extraction of hopeless teeth can eliminate the infection.[141]

Conclusion

Managing periodontal disease of immunodeficient patients is essential for improvement of their physical and psychological health, thus knowledge of these conditions, diagnostic methods and management options is crucial for every dentist. Diagnosis of these diseases is challenging, however some clues may guide the clinician towards a definitive diagnosis, so it is important that precise steps of history taking (medical, familial and dental), clinical examination (extra and intra oral) and laboratory investigations are followed to achieve a successful diagnosis.

References

- 1. Janeway, C.A., et al., Immunobiology: the immune system in health and disease. Vol. 2. 2001: Churchill Livingstone.
- Notarangelo, L., et al., Primary immunodeficiency diseases: an update. Journal of Allergy and Clinical Immunology, 2004. 114(3): p. 677-687.
- 3. Sollecito, T.P., et al., Systemic conditions associated with periodontitis in childhood and adolescence. A

review of diagnostic possibilities. Medicina oral, patologia oral y cirugia bucal, 2004. 10(2): p. 142-150. Szczawinska-Poplonyk, A., et al., Oral manifestations of primary immune deficiencies in children. Oral Surgery, Oral Medicine, Oral Pathology, Oral Radiology, and Endodontology, 2009. 108(3): p. e9-e20.

- Bright, P.D., et al., Laboratory clues to immunodeficiency; missed chances for early diagnosis? Journal of clinical pathology. 68(1): p. 1-5.
 Ellison, S.A., Oral bacteria and periodontal disease.
 - Journal of dental research, 1970. 49(2): p. 197-202.
 - Genco, R.J., R.T. Evans, and S.A. Ellison, Dental research in microbiology with emphasis on periodontal disease. The Journal of the American Dental Association, 1969. 78(5): p. 1016-1036.
- 8. Ram, V.S., et al., Bonebiomarkers in Periodontal Disease: A Review Article.
- Garcia, R.I., M.M. Henshaw, and E.A. Krall, Relationship between periodontal disease and systemic health. Periodontology 2000, 2001. 25(1): p. 21-36.
- Deas, D.E., S.A. Mackey, and H.T. McDonnell, Systemic disease and periodontitis: manifestations of neutrophil dysfunction. Periodontology 2000, 2003. 32(1): p. 82-104.
- 11. Bernini, J.C., Diagnosis and management of chronic neutropenia during childhood. Pediatric Clinics of North America, 1996. 43(3): p. 773-792.
- 12. Watanabeb, K., Prepubertal periodontitis: a review of diagnostic criteria, pathogenesis, and differential diagnosis. Journal of periodontal research, 1990. 25(1): p. 31-48.
- 13. Bux J1, M.-E.C., Autoimmune neutropenia. Semin Hematal., 1992 Jan. 29(1): p. 45-53.
- Deasy, M.J., et al., Familial benign chronic neutropenia associated with periodontal disease: a case report. Journal of periodontology, 1980. 51(4): p. 206-210.
- Zaromb, A., et al., Periodontitis as a manifestation of chronic benign neutropenia. Journal of periodontology, 2006. 77(11): p. 1921-1926.
- Reichart, P.A. and H. Dornow, Gingivo-periodontal manifestations in chronic benign neutropenia. Journal of clinical periodontology, 1978. 5(1): p. 74-80.
- Cutting, H.O. and J.E. Lang, Familial benign chronic neutropenia. Annals of internal medicine, 1964. 61(5_Part_1): p. 876-887.
- Aprikyan, A.A.G., et al., Cellular and molecular abnormalities in severe congenital neutropenia predisposing to leukemia. Experimental hematology, 2003. 31(5): p. 372-381.
- Carlsson, G.r., et al., Kostmann syndrome or infantile genetic agranulocytosis, part one: celebrating 50 years of clinical and basic research on severe congenital neutropenia. Acta Paediatrica, 2006. 95(12): p. 1526-1532.
- Hakki, S.S., et al., Periodontal status in two siblings with severe congenital neutropenia: diagnosis and mutational analysis of the cases. Journal of periodontology, 2005. 76(5): p. 837-844.
- 21. Tirali, R.E. and S.B.Ç. Zeynep Yalçınkaya-Erdemci, Oral findings and clinical implications of patients with congenital neutropenia: a literature review. The Turkish journal of pediatrics. 55: p. 241-245.
- Defraia, E. and A. Marinelli, Oral manifestations of congenital neutropenia or Kostmann syndrome. Journal of Clinical Pediatric Dentistry, 2002. 26(1): p. 99-102.

- Dale, D.C. and W. Hammond, Cyclic neutropenia: a clinical review. Blood reviews, 1988. 2(3): p. 178-185.
- Dale, D.C., et al., Mutations in the gene encoding neutrophil elastase in congenital and cyclic neutropenia. Blood, 2000. 96(7): p. 2317-2322.
- 25. Prichard, J.F., et al., Prepubertal periodontitis affecting the deciduous and permanent dentition in a patient with cyclic neutropenia: a case report and discussion. Journal of periodontology, 1984. 55(2): p. 114-122.
- Spencer, P. and J.E. Fleming, Cyclic neutropenia: a literature review and report of case. ASDC journal of dentistry for children, 1985. 52(2): p. 108.
- Andrews, R.G., et al., Chronic benign neutropenia of childhood with associated oral manifestations. Oral Surgery, Oral Medicine, Oral Pathology, 1965. 20(6): p. 719-725.
- Barrett, A.P., Neutropenic ulceration: a distinctive clinical entity. Journal of periodontology, 1987. 58(1): p. 51-55.
- Gates, G.F., Chronic neutropenia presenting with oral lesions. Oral Surgery, Oral Medicine, Oral Pathology, 1969. 27(4): p. 563-567.
- Scully, C., E. MacFadyen, and A. Campbell, Oral manifestation in cyclic neutropenia. British Journal of Oral Surgery, 1982. 20(2): p. 96-101.
- Yamahk, N., et al., Periodical gingival bleeding as a presenting symptom of periodontitis due to underlying cyclic neutropenia. Case report. Australian dental journal, 1993. 38(4): p. 272-276.
- Dale, D.C., ELANE-Related neutropenia. GeneReviews [Internet]. Seattle (WA): University of Washington, Seattle, 2002.
- Hammond Iv, W.P., et al., Treatment of cyclic neutropenia with granulocyte colony-stimulating factor. New England Journal of Medicine, 1989. 320(20): p. 1306-1311.
- Bux, J., et al., Influence of granulocyte antibodies on granulocyte function. Vox sanguinis, 1993. 64(4): p. 220-225.
- 35. Nagendran, J., et al., Leukocyte adhesion deficiency: a case report and review. Journal of Dentistry for Children. 79(2): p. 105-110.
- Etzioni, A., Adhesion molecules in host defense. Clinical and diagnostic laboratory immunology, 1994. 1(1): p. 1.
- Yakubenia, S. and M.K. Wild, Leukocyte adhesion deficiency II. FEBS Journal, 2006. 273(19): p. 4390-4398.
- Etzioni, A. and R. Alon, Leukocyte adhesion deficiency III: a group of integrin activation defects in hematopoietic lineage cells. Current opinion in allergy and clinical immunology, 2004. 4(6): p. 485-490.
- Schmidt, S., M. Moser, and M. Sperandio, The molecular basis of leukocyte recruitment and its deficiencies. Molecular immunology. 55(1): p. 49-58.
- Anderson, D.C. and T.A. Springer, Leukocyte adhesion deficiency: an inherited defect in the Mac-1, LFA-1, and p150, 95 glycoproteins. Annual review of medicine, 1987. 38(1): p. 175-194.
- Dababneh, R., et al., Periodontal manifestation of leukocyte adhesion deficiency type I. Journal of periodontology, 2008. 79(4): p. 764-768.
- 42. Fischer, A., et al., Leukocyte adhesion deficiency: molecular basis and functional consequences. Immunodefic Rev, 1988. 1(1): p. 39-54.
- Lakshman, R. and A. Finn, Neutrophil disorders and their management. Journal of clinical pathology, 2001. 54(1): p. 7-19.

- Movahedi, M., et al., Clinical and laboratory findings in Iranian patients with leukocyte adhesion deficiency (study of 15 cases). Journal of clinical immunology, 2007. 27(3): p. 302-307.
- 45. Lühn, K., et al., The gene defective in leukocyte adhesion deficiency II encodes a putative GDP-fucose transporter. Nature genetics, 2001. 28(1): p. 69-72.
- Lübke, T., et al., Complementation cloning identifies CDG-IIc, a new type of congenital disorders of glycosylation, as a GDP-fucose transporter deficiency. Nature genetics, 2001. 28(1): p. 73-76.
- McDowall, A., et al., A novel form of integrin dysfunction involving β1, β2, and β3 integrins. Journal of clinical investigation, 2003. 111(1): p. 51.
- Dennison, D.K. and T.E. Dyke, The acute inflammatory response and the role of phagocytic cells in periodontal health and disease. Periodontology 2000, 1997. 14(1): p. 54-78.
- Meyle, J., Leukocyte adhesion deficiency and prepubertal periodontitis. Periodontology 2000, 1994.
 6(1): p. 26-36.
- 50. Todd 3rd, R.F. and D.R. Freyer, The CD11/CD18 leukocyte glycoprotein deficiency. Hematology/oncology clinics of North America, 1988. 2(1): p. 13-31.
- 51. Meyle, J. and J.R. Gonzales, Influences of systemic diseases on periodontitis in children and adolescents. Periodontology 2000, 2001. 26(1): p. 92-112.
- 52. Bowen, T.J., et al., Severe recurrent bacterial infections associated with defective adherence and chemotaxis in two patients with neutrophils deficient in a cell-associated glycoprotein. The Journal of pediatrics, 1982. 101(6): p. 932-940.
- Haddadin, I., et al., Bone marrow transplantation for leukocyte adhesion deficiency-I: Case report. Saudi Journal of Kidney Diseases and Transplantation, 2006. 17(4): p. 564.
- 54. Hattori, H., et al., Successful human leukocyte antigen one antigen-mismatched related bone marrow transplantation in a 6-year-old boy with leukocyte adhesion deficiency syndrome. Pediatrics international, 2001. 43(3): p. 306-309.
- Engel, M.E., et al., Matched unrelated bone marrow transplantation with reduced-intensity conditioning for leukocyte adhesion deficiency. Bone marrow transplantation, 2006. 37(7): p. 717-718.
- 56. Majorana, A., et al., Leukocyte adhesion deficiency in a child with severe oral involvement. Oral Surgery, Oral Medicine, Oral Pathology, Oral Radiology, and Endodontology, 1999. 87(6): p. 691-694.
 - Wara-Aswapati, N., et al., Periodontitis in the child and adolescent. ASDC journal of dentistry for children, 1999. 66: p. 167-174.
- Delcourt-Debruyne, E.M.C., H.R.A. Boutigny, and H.F. Hildebrand, Features of severe periodontal disease in a teenager with Chediak-Higashi syndrome. Journal of periodontology, 2000. 71(5): p. 816-824.
- 59. Nargund, A.R., et al., Accelerated Phase of Chediak Higashi Syndrome Mimicking Lymphoma—A Case Report. Journal of pediatric hematology/oncology. 32(6): p. e223-e226.
- Gajendra, S., et al., Accelerated phase at initial presentation in chediak-higashi syndrome: is it really uncommon? Pediatric hematology and oncology. 31(4): p. 382-385.
- Imran, T., et al., Chediak-Higashi syndrome presenting in accelerated phase. J Coll Physicians Surg Pak. 22(8): p. 539-41.

57.

- Sánchez-Guiu, I., et al., Chediak–Higashi syndrome: description of two novel homozygous missense mutations causing divergent clinical phenotype. European journal of haematology. 92(1): p. 49-58.
- O'Leary, T.J., R.B. Drake, and J.E. Naylor, The plaque control record. Journal of periodontology, 1972. 43(1): p. 38-38.
- Hart, T.C. and J.C. Atkinson, Mendelian forms of periodontitis. Periodontology 2000, 2007. 45(1): p. 95-112.
- Hanna, S. and A. Etzioni, Leukocyte adhesion deficiencies. Annals of the New York Academy of Sciences. 1250(1): p. 50-55.
- HR, M., Tooth mobility: a review of clinical aspects and research findings. Journal of periodontology, 1967. 38(6): p. Suppl: 686.
- Bailleul-Forestier, I., et al., Generalized periodontitis associated with Chediak-Higashi syndrome. Journal of periodontology, 2008. 79(7): p. 1263-1270.
- Kornman, K.S., et al., The influence of supragingival plaque control on clinical and microbial outcomes following the use of antibiotics for the treatment of periodontitis. Journal of periodontology, 1994. 65(9): p. 848-854.
- 69. Winkel, E.G., et al., Clinical and microbiological effects of initial periodontal therapy in conjunction with amoxicillin and clavulanic acid in patients with adult periodontitis. Journal of clinical periodontology, 1999. 26(7): p. 461-468.
- 70. Socransky, S.S., et al., Ecological considerations in the treatment of Actinobacillus actinomycetemcomitans and Porphyromonas gingivalis periodontal infections. Periodontology 2000, 1999. 20(1): p. 341-362.
- 71. Shibutani, T., et al., Long-term follow-up of periodontitis in a patient with Chediak-Higashi syndrome. A case report. Journal of periodontology, 2000. 71(6): p. 1024-1028.
- 72. Winkelstein, J.A., et al., Chronic granulomatous disease: report on a national registry of 368 patients. Medicine, 2000. 79(3): p. 155-169.
- 73. Stasia, M.J. and X.J. Li. Genetics and immunopathology of chronic granulomatous disease. in Seminars in immunopathology. 2008: Springer.
- 74. Giannopoulou, C., K.-H. Krause, and M. F. The NADPH oxidase NOX2 plays a role in periodontal pathologies. in Seminars in immunopathology. 2008: Springer.
- Smith, J. and A. Finn, Antimicrobial prophylaxis. Archives of disease in childhood, 1999. 80(4): p. 388-392.
- Mouy, R., et al., Long-term itraconazole prophylaxis against Aspergillus infections in thirty-two patients with chronic granulomatous disease. The Journal of pediatrics, 1994. 125(6): p. 998-1003.
- Ezekowitz, R.A.B., et al., Partial correction of the phagocyte defect in patients with X-linked chronic granulomatous disease by subcutaneous interferon gamma. New England Journal of Medicine, 1988. 319(3): p. 146-151.
- Calvino, M.C., et al., Bone marrow transplantation in chronic granulomatous disease. European journal of pediatrics, 1996. 155(10): p. 877-879.
- Charon, J.A., S.E. Mergenhagen, and J.I. Gallin, Gingivitis and oral ulceration in patients with neutrophil dysfunction. Journal of Oral Pathology & Medicine, 1985. 14(2): p. 150-155.
- 80. Cohen, M.S., P.A. Leong, and D.M. Simpson, Phagocytic Cells in Periodontal Defense: Periodontal

Status of Patients with Chronic Granulomatous Disease of Childhood*. Journal of periodontology, 1985. 56(10): p. 611-617.

- Wolf, J.E. and L.K. Ebel, Chronic granulomatous disease: report of case and review of the literature. The Journal of the American Dental Association, 1978. 96(2): p. 292-295.
- Landing, B.H. and H.S. Shirkey, A syndrome of recurrent infection and infiltration of viscera by pigmented lipid histiocytes. Pediatrics, 1957. 20(3): p. 431-438.
- De Ravin, S.S., et al., Chronic granulomatous disease as a risk factor for autoimmune disease. Journal of Allergy and Clinical Immunology, 2008. 122(6): p. 1097-1103.
- Scully, C., Orofacial manifestations of chronic granulomatous disease of childhood. Oral Surgery, Oral Medicine, Oral Pathology, 1981. 51(2): p. 148-151.
- Movahedi, M., et al., Gastrointestinal manifestations of patients with chronic granulomatous disease. Iranian Journal of Allergy, Asthma and Immunology, 2004. 3(2): p. 83-88.
- Dusi, S., et al., Chronic granulomatous disease in an adult female with granulomatous cheilitis. Acta haematologica, 1990. 84(1): p. 49-56.
- Miller, R., C.M. Myer, and S. Gray, Otolaryngologic manifestations of chronic granulomatous disease. American journal of otolaryngology, 1988. 9(2): p. 79-82.
- Buduneli, N., et al., Prepubertal periodontitis associated with chronic granulomatous disease. Journal of clinical periodontology, 2001. 28(6): p. 589-593.
- Hasui, T.H.E., Chronic granulomatous disease in Japan: incidence and natural history. Pediatrics international, 1999. 41(5): p. 589-593.
- Ahlin, A., et al., Prevalence, genetics and clinical presentation of chronic granulomatous disease in Sweden. Acta Paediatrica, 1995. 84(12): p. 1386-1394.
- 91. Beertsen, W., et al., Impaired phagosomal maturation in neutrophils leads to periodontitis in lysosomalassociated membrane protein-2 knockout mice. The journal of immunology, 2008. 180(1): p. 475-482.
- Kinane, D.F. and P. Mark Bartold, Clinical relevance of the host responses of periodontitis. Periodontology 2000, 2007. 43(1): p. 278-293.
- 93. Jirapongsananuruk, O., et al., Diagnostic paradigm for evaluation of male patients with chronic granulomatous disease, based on the dihydrorhodamine 123 assay. Journal of Allergy and Clinical Immunology, 2003. 111(2): p. 374-379.
- Baehner, R.L. and D.G. Nathan, Quantitative nitroblue tetrazolium test in chronic granulomatous disease. New England Journal of Medicine, 1968. 278(18): p. 971-976.
- Heyworth, P.G., A.R. Cross, and J.T. Curnutte, Chronic granulomatous disease. Current opinion in immunology, 2003. 15(5): p. 578-584.
- Grimbacher, B., et al., Hyper-IgE syndrome with recurrent infections--an autosomal dominant multisystem disorder. New England Journal of Medicine, 1999. 340(9): p. 692-702.
- 97. Renner, E.D., et al., Autosomal recessive hyperimmunoglobulin E syndrome: a distinct disease entity. The Journal of pediatrics, 2004. 144(1): p. 93-99.

- Grimbacher, B., B.H. Belohradsky, and S.M. Holland, Immunoglobulin E in primary immunodeficiency diseases. Allergy, 2002. 57(11): p. 995-1007.
- 99. Borges, W.G., et al., The face of Job. The Journal of pediatrics, 1998. 133(2): p. 303-305.
- Engelhardt, K.R., et al., Large deletions and point mutations involving the dedicator of cytokinesis 8 (DOCK8) in the autosomal-recessive form of hyper-IgE syndrome. Journal of Allergy and Clinical Immunology, 2009. 124(6): p. 1289-1302. e4.
- Tsang, P., et al., Severe periodontitis in a 5-year-old girl with hyperimmunoglobulin E syndrome. Pediatric dentistry, 2005. 27(1): p. 68-73.
- Woellner, C., et al., Mutations in STAT3 and diagnostic guidelines for hyper-IgE syndrome. Journal of Allergy and Clinical Immunology. 125(2): p. 424-432. e8.
- 103. AC O'Connell, A.C., et al., Delayed eruption of permanent teeth in hyperimmunoglobulinemia E recurrent infection syndrome. Oral Surgery, Oral Medicine, Oral Pathology, Oral Radiology, and Endodontology, 2000. 89(2): p. 177-185.
- Grimbacher, B., S.M. Holland, and J.M. Puck, Hyper-IgE syndromes. Immunological reviews, 2005. 203(1): p. 244-250.
- 105. Grimbacher, B., et al., Genetic linkage of hyper-IgE syndrome to chromosome 4. The American Journal of Human Genetics, 1999. 65(3): p. 735-744.
- 106. Cunningham-Rundles, C., How I treat common variable immune deficiency. Blood.
- 107. Salzer, U., et al., Mutations in TNFRSF13B encoding TACI are associated with common variable immunodeficiency in humans. Nature genetics, 2005. 37(8): p. 820-828.
- Salzer, U., S. Unger, and K. Warnatz, Common variable immunodeficiency (CVID): exploring the multiple dimensions of a heterogeneous disease. Annals of the New York Academy of Sciences. 1250(1): p. 41-49.
- 109. Batista, E.L., et al., Necrotizing ulcerative periodontitis associated with severe congenital immunodeficiency in aprepubescent subject: clinical findings and response to intravenous immunoglobulin treatment. Journal of clinical periodontology, 1999. 26(8): p. 499-504.
- 110. Dalla Torre, D., et al., Necrotizing Periodontitis as a possible manifestation of common variable immunodeficiency. International journal of oral and maxillofacial surgery. 41(12): p. 1546-1549.
- Vukas, E., et al., Common variable immunodeficiency case report. Journal of Health Sciences. 3(2): p. 170-172.
- 112. Adurogbangba, M.I., et al., Oro-facial lesions and CD4 counts associated with HIV/AIDS in an adult population in Oyo State, Nigeria. Oral diseases, 2004. 10(6): p. 319-326.
- 113. Patton, L.L., Sensitivity, specificity, and positive predictive value of oral opportunistic infections in adults with HIV/AIDS as markers of immune suppression and viral burden. Oral Surgery, Oral Medicine, Oral Pathology, Oral Radiology, and Endodontology, 2000. 90(2): p. 182-188.
- Pakfetrat, A., et al., Oral Manifestations of Human Immunodeficiency Virus-Infected Patients. Iranian journal of otorhinolaryngology. 27(78): p. 43.
- 115. Glick, M., et al., Oral manifestations associated with HIV-related disease as markers for immune suppression and AIDS. Oral Surgery, Oral Medicine, Oral Pathology, 1994. 77(4): p. 344-349.

- Margiotta, V., et al., HIV infection: oral lesions, CD4+ cell count and viral load in an Italian study population. Journal of Oral Pathology & Medicine, 1999. 28(4): p. 173-177.
- Patton, L.L., et al., Oral manifestations of HIV in a southeast USA population. Oral diseases, 1998. 4(3): p. 164-169.
- 118. Patton, L.L., et al., Changing prevalence of oral manifestations of human immuno-deficiency virus in the era of protease inhibitor therapy. Oral Surgery, Oral Medicine, Oral Pathology, Oral Radiology, and Endodontology, 2000. 89(3): p. 299-304.
- 119. Arendorf, T.M., et al., Oral manifestations of HIV infection in 600 South African patients. Journal of Oral Pathology & Medicine, 1998. 27(4): p. 176-179.
- 120. Bodhade, A.S., S.M. Ganvir, and V.K. Hazarey, Oral manifestations of HIV infection and their correlation with CD4 count. Journal of oral science. 53(2): p. 203-211.
- Moniaci, D., et al., Epidemiology, clinical features and prognostic value of HIV-1 related oral lesions. Journal of Oral Pathology & Medicine, 1990. 19(10): p. 477-481.
- Nittayananta, W. and S. Chungpanich, Oral lesions in a group of Thai people with AIDS. Oral diseases, 1997. 3(S1): p. S41-S45.
- 123. Laskaris, G., M. Hadjivassiliou, and J. Stratigos, Oral signs and symptoms in 160 Greek HIV-infected patients. Journal of Oral Pathology & Medicine, 1992. 21(3): p. 120-123.
- Reznik, D.A., Oral manifestations of HIV disease. Topics in HIV medicine: a publication of the International AIDS Society, USA, 2004. 13(5): p. 143-148.
- Patton, L.L., Oral lesions associated with human immunodeficiency virus disease. Dental clinics of North America. 57(4): p. 673-698.
- 126. Demirer, S., et al., Gingival hyperplasia as an early diagnostic oral manifestation in acute monocytic leukemia: a case report. European journal of dentistry, 2007. 1(2): p. 111.
- Lim, H.-C. and C.-S. Kim, Oral signs of acute leukemia for early detection. Journal of periodontal & implant science. 44(6): p. 293-299.
- 128. Bennett, J.M., et al., Proposed revised criteria for the classification of acute myeloid leukemia: a report of the French-American-British Cooperative Group. Annals of internal medicine, 1985. 103(4): p. 620-625.
- 129. Williams, W.J., et al., Haematology. 1983, New York: McGraw-Hill.
- 130. Little, J.W., Dental management of the medically compromised patient. 1997: Mosby.
- Orbak, R. and Z. Orbak, Oral condition of patients with leukemia and lymphoma. The Journal of Nihon University School of Dentistry, 1997. 39(2): p. 67-70.
- Barrett, A.P., Gingival Lesions in Leukemia: A Classification*. Journal of periodontology, 1984. 55(10): p. 585-588.
- Fatahzadeh, M. and A.M. Krakow, Manifestation of acute monocytic leukemia in the oral cavity: a case report. Special Care in Dentistry, 2008. 28(5): p. 190-194.
- Reenesh, M., S. Munishwar, and S.K. Rath, Generalised leukaemic gingival enlargement: a case report. Journal of oral & maxillofacial research. 3(3).
- 135. Wu, J., J.E. Fantasia, and R. Kaplan, Oral manifestations of acute myelomonocytic leukemia: a case report and review of the classification of

leukemias. Journal of periodontology, 2002. 73(6): p. 664-668.

- Bergmann, O.J., H.P. Philipsen, and J. Ellegaard, Isolated gingival relapse in acute myeloid leukaemia. European journal of haematology, 1988. 40(5): p. 473-476.
- Anil, S., et al., Gingival enlargement as a diagnostic indicator in leukaemia. Case report. Australian dental journal, 1996. 41(4): p. 235-237.
- Hou, G.-L. and C.-C. Tsai, Primary gingival enlargement as a diagnostic indicator in acute myelomonocytic leukemia: a case report. Journal of periodontology, 1988. 59(12): p. 852-855.
- Long, R.G., L. Hlousek, and J.L. Doyle, Oral manifestations of systemic diseases. The Mount Sinai journal of medicine, New York, 1997. 65(5-6): p. 309-315.
- 140. Felix, D.E. and J. Lukens, Oral symptoms as a chief sign of acute monoblastic leukemia: report of case.

NATIONAL

Journal of the American Dental Association (1939), 1986. 113(6): p. 899-900.

141. Stoopler, E.T., D.T. Vogl, and E.A. Stadtmauer, Medical management update: multiple myeloma. Oral Surgery, Oral Medicine, Oral Pathology, Oral Radiology, and Endodontology, 2007. 103(5): p. 599-609.

2012