Acute Chest Syndrome - A Case Report Review of the literature

Chasou E MD, Vasiliagou S MD, MSc, Bekridelis A MD, Tasioudis P MD, Antypa E MD, PhD, Voloudakis N MD, Antoniadou E MD

ABSTRACT

Acute chest syndrome - A case report. Review of the literature.

Chasou E, Vasiliagou S, Bekridelis A, Tasioudis P, Antypa E, Voloudakis N, Antoniadou E. Acute Chest Syndrome (ACS) is a rare but often fatal complication in patients with microdrepanocytic anemia as in those with beta Sickle Cell Disease (SCD). This case report refers to a female patient with known micro-drepanocytic anemia who was admitted to our ICU due to ACS. Treatment included RBC transfusions with WBC reduction, administration of FFP and plasmapheresis within 48 hours from the ICU admission. At the 3rd ICU day, HbA₂ level was found elevated up to 77%. The following ICU days, the patient presented absence of the white series of the blood's cellular components. After twelve days in the ICU the patient died due to hemodynamic shock and herniation of the brain stem. Given that sickle cell crises are potential precursors of this deadly syndrome, everyday practice should prioritize the prevention of sickle cell crises developing into ACS.

INTRODUCTION

The conditions that favour the polymerism of the HbS are related to the frequency of obstructive incidents in Sickle Cell Disease (SCD). During sickle cell crises, necrotic piec

Intensive Care Unit,

"G. Gennimatas" General Hospital, Thessaloniki, Greece es of the marrow may be detached and cause fat embolisms in the base of the lungs resulting in the attachment of the sickle cells to the endothelium. That leads to new inflammation and new obstructions and finally to acute respiratory failure and the need of mechanical ventilation¹⁻⁵. This case report refers to a patient with sickle cell anemic crisis and Acute Chest Syndrome (ACS), complicated with se-

vere respiratory failure and a need for mechanical ventilation support.

CASE REPORT

A 31-year-old female, with an acute bone ache crisis (in right knee and both hips), admitted to our ICU due to acute respiratory failure. The patient was intubated few hours earlier (PaO₂/FiO₂=57, Respiratory Rate=40 breaths//min). According to the patient's medical history, she had micro-drepanocytic anemia, a splenectomy at the age of 4 and HCV(+) infection during the last two years. She usually ignored hematologist's advices and she also avoided visiting the attending doctor.

From the clinical examination and lung auscultation she was found to have basal crackles bilaterally. The chest X-Ray revealed diffuse pulmonary infiltrations (Figure 1) and the thoracic CT-scan showed diffuse infiltrations bilaterally, as well as a presence of an air bronchogram.

Figure 1. Patient's chest X-Ray

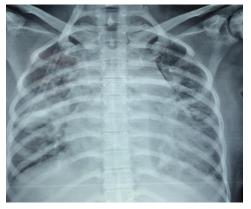

At ICU admission, the patient was hemodynamically stable, without the need of inotropic or vasopressor support. Her eye pupils were both of equal size (2mm) and responded normally to light. Patient management in the ICU stay included mechanical ventilation support (Pressure control mode, PEEP=10mmH₂O, Pressure level above PEEP=18 mmH₂O). The laboratory tests showed coagulation mechanism disorders (PT=18.7sec, aPTT=77.2sec, D-Dimers =34.98ng/ml), while blood tests revealed Hb=6.6g/dl, Hct=20.5% and PLT= =10000/µL. Other laboratory testing showed, CRP=25.6mg/dl, LDH=3808U/L, Bil=9.3mg/ /dl (D-Bil=7.95mg/dl).An echocardiogram revealed a right heart deficiency and pulmonary hypertension: dilatation of the right atrium, severe tricuspid insufficiency, as well as interventricular septum with a deviation toward the left ventricle during systole. Bronchial secretions, blood and urine samples were taken on admission and empirical treatment was initiated with Ceftriaxone and Moxifloxacine.

Treatment included RBC transfusions with WBC reduction, administration of FFP, PLT and plasmapheresis within 48 hours from the ICU admission. At the 3rd ICU day, HbA₂ level was found elevated up to 77%. At that time there was no indication of exchange transfusion anymore, according to hematologists' protocols. The same ICU day, despite an initial oxygenation improvement, patient developed a

fever (approximately 38.9°C) with haemodynamic instability. The next day, patient presented partial onset seizures and a oxygen desaturation (to a level of 62%), which were immediately dealt with an increase of FiO₂, an administration of midazolam 10mg IV and antiepileptic drug (phenytoin sodium). Following the aforementioned incident, mydriasis was observed in both eye pupils, with no response to light. A brain CT-scan took place (Figure 2) which indicated disappearance of the tanks bases (indicative of herniation), as well as cerebral edema and extensive subarachnoid hemorrhage.

Figure 2. Patient's brain CT-scan.

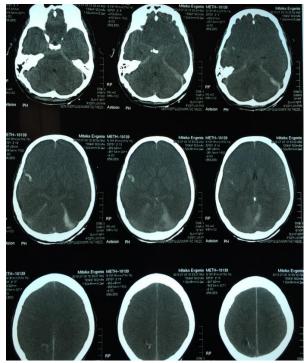

The following days the patient presented ab-

sence of the white series of the blood's cellular components. After twelve days in the ICU the patient died due to hemodynamic shock and herniation of the brain stem.

DISCUSSION

Nowadays, in the developed countries, patients with sickle cell anemia (SCD) survive to the 5th or 6th decade of their lives, mainly due to the improvement of the supportive care. The average age of death is 42 years old for men and 48 for women⁶. The increase in survival rate is accompanied by an increase in the frequency of complications that results in chronic failure of various organs. Lung failure is considered the most common complication. The pulmonary complications of the SCD are related either to a chronic condition (Sickle Cell Chronic Lung Disease-SCCLD) or to an acute condition (Acute Chest Syndrome-ACS). The acute condition, also known as Acute Chest Syndrome, is the most common cause of death and the second most common reason for hospitalization of the adult population suffering from SCD⁶.

According to the Co-operative Study of SCD (CSSCD) almost 50% of the SCD patients will suffer an ACS^{7,8}. Up to 78% of the ACS incidents suffer a vasoocclusive crisis, which usually occurs within the first 48h to 72h after hospital admission. In our patient this crisis occurred during the 4th day after the admission

40

in ICU. There is a higher mortality rate in adults (up to 77%), mainly due to the higher incidence of fat and bone marrow emboli ^{9,10}. While the treatment of ACS episodes is similar in adults and children suffering SCD, the higher rate of serious ACS incidents in adults should treated with rapid red blood cell transfusion therapy. Our patient was treated with RBC transfusions with WBC reduction, administration of FFP, PLT and plasmapheresis within 48 hours from the ICU admission.

In numerous case reports and series, fat emboli has been cited as a source of 44 to 77% of adult ACS episodes^{1,9}. Despite the difficulty in documenting fat emboli as the cause of instigating ACS, compelling data, which includes laboratory findings, post-mortem assessment, imaging studies of bone marrow biopsies, as well as bone marrow biopsy, support this etiology. Considering that the research for fat emboli requires bronchoscopy, the true frequency of fat emboli in patients with ACS remains unknown. Bone marrow aspiration which indicates bone marrow necrosis², support the causative role of fat emboli in ACS. In various studies which include bronchoalveolar lavage, the presence of fat in alveolar macrophages (using a cut-off point of>5% fatconsistent alveolar macrophages), in 60 % of the cases in ACS patients suffering SCD, are associated with fat emboli^{1,4,11}. In 92% of the ta was recorded in MRI or radioisotope bone imaging. Retinal lipemia (lipemia retinalis) and petechiae are not commonly observed in cases of fat emboli due to SCD. As these findings are noted, they would be coherent to the clinical syndrome of fat emboli. Possible causes of ACS also include the potential concurrence with Parvovirus B19 infection, which is also associated with necrosis of the bone marrow and fat emboli.

Vascular occlusion is either the cause triggered by some conditions (e.g. infection, asthma and hypoventilation) or the result (e.g. fat or marrow emboli)⁵. Once intrapulmonary vascular obstruction starts, hypoxia, inflammation and acidosis is also present. Oxygen desaturation was presented in our patient during the 4th day of ICU stay. Bone marrow ischemia and necrosis, which are characteristics of vascular occlusive incidents in ACS, induce discharge of bone marrow and fat into the venous circulation. That, via a mechanical obstruction of the blood vessels and an advancement of proinflammatory condition⁹, affects the functionality mainly of the lungs and the CNS. The presence of seizures in our patient supports the above statement. The inflammation associated with fat emboli is probably due to the presence of free fatty acids derived from the decomposition of neutral fat through the effect of secretory phospholipase A_2^9 . The free fatty acids have strong inflammatory properties and produce

above cases, bone marrow cases infarction da-©2015 Society of Anesthesiology and Intensive Medicine of Northern Greece ©2015 Εταιρεία Αναισθησιολογίας και Εντατικής Ιατρικής Βορείου Ελλάδος

greater tissue damage than neutral fats. Hypoxia and inflammation advance further vascular obstruction, creating a vicious cycle.

A common point between all current definitions is that ACS occurs in patients with SCD characterized by a new radiodensity on chest radiograph accompanied by fever and/or respiratory symptoms¹². The major disorders to be distinguished from ACS include pulmonary embolus, acute coronary syndrome, and pneumonia. The broncho pulmonary filtration and the fever in an adult with SCD may be classified as either an ACS or as pneumonia^{7,12}, so empiric antibiotic therapy for community acquired pneumonia, including coverage for atypical bacteria, should considered for ACS treatment. In our patient empirical treatment was initiated with Ceftriaxone and Moxifloxacine.

Although ACS can be manifested severely from the onset, some patients may develop it gradually within 48 to 72 hours. In these cases, with gradual evolution, initial signs may include chest pain with or without hypoxia and lungs infiltration. Therefore, there should be great wariness for the presence and development of ACS during an episode of pain and that should be immediately treated.

The supportive management of an episode of ACS, as in our patient, requires a number of active interventions, including adequate pain control and fluid management, use of bron-©2015 Society of Anesthesiology and Intensive Medicine of Northern Greece chodilators when wheezing is present, incentive spirometry to prevent the development of pulmonary atelectasis and use of supplemental oxygen. Although, there are no randomized studies to determine the best anti-ACS therapy in adults with SCD, the basic treatment involves blood transfusion. The need for transfusion and transfusion medium (simple versus exchange transfusion) depends on the severity of the ACS incident. Mild incidents do not require transfusion, while moderate ones require a simple transfusion or an exchange transfusion; severe incidents require an exchange transfusion¹³. Exchange transfusion is made with erythrocytapheresis which allows rapid transfusion of large amounts of blood (e.g., 6-8 units of thickened red blood cells for a typical adult). That effectively reduces the rate of hemoglobin S. Hyper viscosity may occur when hemoglobin levels are elevated > 11 g/dl¹⁴. Moderate incidents that either involve more than one lung lobe or signs of clinical deterioration, require exchange transfusion. The performance of plasmapheresis depends on the capabilities and resources that every hospital has. In hospitals where exchange transfusion is not available, the patient has to be transferred to a hospital that has the ability for such treatment. The cases of moderate to severe ACS incidents are better to be treated in the ICU with supportive treatment, mechanical ventilation and specialized treatment techniques. In

mild forms of ACS the most frequent practice is simple blood transfusion in order to increase hemoglobin up to 10 mg/dL. If started promptly, data indicates that many episodes of moderate to severe ACS are avoidable¹⁵. In regards to therapy target, when plasmapheresis is performed, the final percentage of hemoglobin S and hemoglobin A2 should be 30 % and 10 g/dL, respectively¹³. Red blood cell units used for transfusion should be negative for strain of sickled cells (Sickledex negative), and phenotypic simulated for C, E and Kell antigens¹⁴. Such extensive simulation reduces the alloimmunization rate in patients with SCD from 3 to 0.5% per unit¹⁶. Regardless of the severity of ACS, if the hemoglobin is <5 g/dL, simple transfusion should commence to increase hemoglobin to 10 g/dL.

The use of glucocorticoids is not the usual practice for the management of ACS in adults with SCD. Although hospitalization was reduced in children who received dexamethasone, a high rate of painful episodes recurred after stopping the treatment. The rebound phenomenon of vascular occlusion after steroid treatment has been confirmed in various studies^{17,18}. For prevention of ACS recurrence as well as overall reduction in mortality, hydroxyurea is recommended to all adults with a history of ACS unless otherwise contraindicated (i.e renal failure). It has been cited that hydroxyurea significantly reduces the frequen-©2015 Society of Anesthesiology and Intensive Medicine of Northern Greece ©2015 Εταιρεία Αναισθησιολογίας και Εντατικής Ιατρικής Βορείου Ελλάδος

cy of vascular-occlusive crises and episodes of $ACS^{19,20}$. In patients who have two or more episodes of moderate to very severe ACS episodes, in a 24-month period, despite maximal hydroxyurea therapy, a chronic transfusion program to maintain a hemoglobin S percentage <50 % is suggested.

CONCLUSION

ACS is a leading cause of death in adults suffering from SCD. Everyday practice should prioritize the prevention of sickle cell crises developing into ACS.

REFERENCES

- Platt OS, Brambilla DJ, Rosse WF, et al. Mortality in Sickle Cell Disease. Life expectancy and risk factors for early death. N EnglJMed 1994;330:1639-44.
- Castro O, Brambilla D, Thorington B, et al. The acute chest syndrome in Sickle Cell Disease: Incidence and Risk Factors. The Cooperative Study of Sickle Cell Disease. Blood 1994;84:643-9.
- Maitre B, Habibi A, Roudot-Thoravat F, et al. Acute chest syndrome in adults with sickle cell disease. Chest 2000;117:1386-92.

- Dang NC, Johnson C ,Earles AN, et al. Causes and outcomes of the acute chest syndrome in sickle cell disease: a review. Am J Hematol 2005; 79:61-7.
- VichinskEP, Naumay LD, Earles AN, et al. Causes and outcomes of the acute chest syndrome in sickle cell disease. National Acute Chest Syndrome Study Group. N Engl J Med 2000;342: 1855-65.
- Godeau B, Schaeffer A, Bachir D, et al. Bronchalveolar lavage in adult sickle cell patients with acute chest syndrome value for diagnostic assessment of fat embolism. Am J RespirCrit Care Med 1996;153:,1691-6.
- Ataga KI, Orringer EP. Bone marrow necrosis in sickle cell disease: a description of three cases and a review of the literature. Am J Med Sci 2000;320:342-7.
- Hutchinson RM, Merrick MV, White JM. Fat embolism insickle cell disease. J ClinPathol 1973;26:620-2.
- Vichinsky E. Williams R. Das M. et al. Pulmonary fat embolism a distinct cause of severe acute chest syndrome in sickle cell anemia Blood 1994;83:3107-12.

- Lechapt E, Habibi A, Bahir D, et al. Induced sputum versus broncoalveolar lavage during acute chest syndrom in sickle cell disease. Am J RespirCrit Care Med 2003;168:1373-7.
- Gladwin MT, Vichinsky E. Pulmonary complications of sickle cell disease. N Engl J Med 2008;359:2254-65.
- Davies SC, Luce PJ, Win AA, et al. Acute chest syndrome in sickle-cell disease Lancet 1984;1:36-8.
- Melton CW, Haynes JJr. Sickle acute lung injury: role of prevention and early aggressive intervention strategies on outcome. Clin Chest Med 2006;27:487-502.
- Verduzco LA. Nathan DG. Sickle cell disease and stroke. Blood 2009;114:5117-25.
- 15. Reagan MM, DeBaun MR, Frel-Jones MJ. Multi-modal intervention for the inpatient management of sickle cell pain significantly decreases the rale of acute chest syndrome. Pediatr Blood Cancer 2011;56:262-6.
- Vichinsky EP, Luban NL, Wright E, et al. Prospective RBC phenotype matchingin a stroke-prevention trial in sickle

cell anemia: a multicenter transfusion trial. Transfusion 2001;41:1086-92.

- 17. Bemini JC, Rogers ZR, Sandler ES, et al. Beneficial effect of intraof intravenous dexamethasone in children with mild to moderately severe acute chest syndrome complicating sickle cell disease. Blood 1998;92:3082-9.
- Strouse JJ, Takernoto CM, Keefer JR, et al. Corticosteroids and increased risk of readmission after acute chest syndrome in children with sickle cell disease. Pediatr Blood Cancer 2008;50:1006-12.

- Streinborg MH, McCarthy WF, Castro O, et al. The risks and benefits of longterm use of hydroxyurea in sickle cell anemia A 17,5 follow up Am J Hematol 2010;85:403-8.
- 20. Voskaridou E, Christoulas D, Bilalis A, et al. The effect of prolonged administration of hydroxyurea on morbidity and mortality in adult patients with sickle cell syndromes result of a 17years, singer-center trial (LaSHS). Blood 2010;115:2354-63.

Key words: Acute Chest Syndrome, sickle cell crisis

Author Disclosures: Authors Chasou E, Vasiliagou S, Bekridelis A, Tasioudis P, Antypa E, Voloudakis N, Antoniadou E have no conflicts of interest or financial ties to disclose.

Corresponding author:

Chasou Eleftheria G.Gennimatas General Hospital Ethnikis Aminis 41, 54635, Thessaloniki, Greece, e-mail:elfi.an@yahoo.gr