"THE STUDY OF HEPATIC ARTERY VARIATION IN HEPATODUODENAL LIGAMENT IN CO-RELATION WITH SURGICAL ANATOMY OF LIVER TRANSPLANTATION"

Kalyankar A G1, Shingare P H2, Divan CV3

¹Assocaite Professor, ³Professor & Head, Department of Anatomy, Government Medical College, Aurangabad. ²Director, Medical Education & Research, St. George Hospital Compound, 4th Floor, Govt. Dental College Bldg., Mumbai 400008.

*Corresponding Author:

E-mail: drarchana76@yahoo.com

ABSTRACT:

Background: Variation of hepatic artery in the hepatoduodenal ligament is very frequent, hence it is important to identify its branches before any surgery is attempted in this area, because injury to these structures may result in troublesome hemorrhage, even the inadevarant ligation to the right or common hepatic arteries results into hepatic infarction, necrosis or so called liver death. Hence the study of variations in hepatic pedicle is of interest to both surgeons and anatomist.

Aims and Objectives: The present study was undertaken to evaluate the presentation of branching patterns of hepatic artery in the hepatic pedicle. Aim was to study variation of proper hepatic artery and to co-relate its importance in liver transplantation.

Material and Methods: A total of 100 cadavers were dissected as per the routine method with routine instruments. The hepatoduodenal ligament was dissected and hepatic artery was followed towards the porta hepatis. The branching patterns of proper hepatic artery was noted. After collecting the data, statistical analysis was done.

Observations: Results showed the normal branching patterns of proper hepatic artery in 86% cadavers and remaining 14% cadavers had variations which were of 3 types.

Discussion and Conclusion: The study shows significant frequency of variations in the anatomy of proper hepatic artery. Hence a detailed study of this structure is warranted before and during hepatic transplant and other procedures in this to avoid post-operative complications such as biliary ischemia, stricture or hemorrhage.

Key words: Hepatoduodenal ligament, Proper hepatic artery, Liver transplant.

INTRODUCTION

Transplantation means implanting, in one part of a body, a tissue or an organ taken from another part or from another individual. In western mythology, women in his Iliad described the monstrous chimera created by Gods who had heads of lion, goat and serpent. The term chimera is still used to describe an individual who possesses hybrid character such as circulating cells of both donor and recipient after bone marrow transplant [17]. History in does have examples of Indian Mythology transplantation such as Lord Ganesha with head of an elephant, Lord Narsimha with head of Lion and hands of tiger. IST transplant reported was of kidney by Ullman E. in 1902[21]. Ist successful liver transplant was performed on pediatric patient in 1967 by Starzl [19]. Liver transplantation has now become a routine procedure in many countries. Hence study of variation in proper hepatic artery is of interest to both the Surgeons and the Anatomist.

LEGAL ASPECT AND SURGICAL ANATOMY OF LIVER TRANSPLANTATION

In 1968 the Uniform Anatomical Gift Act (UAGA) was established in USA. This act allows that at the time of death, organs (liver, kidney etc.) may be offered for donation by donor. It is important

for everyone to communicate his/her wishes regarding organ donation to the family.

The Bombay Anatomy Act 1949 was first published in Bombay Government Gazette on 22nd April, 1949. The Transplantation of Human Organ Act was published in Gazette of Maharashtra Government on 23rd Feb., 1995.There are defined ethical guidelines as per I.C.M.R. 2000 for live donor transplant, cadaver donor transplant and recipient transplant [9].

The surgical anatomy of liver transplantation was studied under following aspects....

- 1. Hepatic segmentation and surgical anatomy of hepatoduodenal ligament- The hepatoduodenal ligament is a part of lesser omentum extending from hilum of liver to first 2cm of duodenum. The contents of hepatoduodenal ligament are proper hepatic artery, portal vein and common bile duct. The relations of these structures in the ligament are proper hepatic artery on right side, common bile duct on the left side while portal vein lies behind the proper hepatic artery and common bile duct [22].
- 2. Surgery in donor In this segment hepatectomy in cadaver donor was studied in respect to anatomical aspects of mobilization of various

- structures as well as preparation of liver for transplant [14].
- 3. Surgery in recipient It includes recipient hepatectomy and cadaver donor liver transplantation [12].
- Surgical aspects of split liver transplant and pediatric transplant - It includes many categories such as reduced sized liver transplantation, living donor liver transplantation and split liver transplantation procedures [15].
- 5. Anatomical aspects of complications-This head includes anatomy of postoperative complications occurred in transplantation procedures [4, 8].

AIMS AND OBJECTIVES

Looking to the large number of patients waiting, liver transplantation is now an established surgical treatment all over the world.

Following are the aims.

- To study hepatoduodenal ligament for its morphology, proper hepatic artery and its variation.
- b) To discuss the problems related to surgical anatomy faced by surgeons during liver transplantation.
- To discuss the surgical anatomy of proper hepatic artery in light of recent knowledge of liver transplantation.

MATERIALS AND METHODS

A total of 100 cadavers were dissected which included 58 male and 42 female cadavers, the age ranged between 20-80 years. Dissecting instruments used were forceps, scalpel, B.P. handle with knife blade, scissors, needles etc.

Dissection of hepatoduodenal and gastrohepatic ligament was done to study the contents with their inter relationship after opening the anterior abdominal wall. This included dissection of right and left gastric vessels, extrahepatic biliary apparatus, celiac trunk with its branches and the dissection of portal vein with its tributaries. Finally the dissection of inferior vena cava was carried out and porta hepatis was exposed [16].The branching patterns of proper hepatic artery was noted.

For statistical analysis a master chart was prepared containing date of dissection, cadaver number, sex of cadaver and the patterns of vessels seen in the dissection.

OBSERVATIONS

Observations of the present work were described under branching patterns of proper hepatic artery (Pattern A, B, C, D).

The various types of branching patterns of proper hepatic artery seen in the present work arePattern A (86%) - Proper hepatic artery divided into two branches at hilum as right hepatic artery and left hepatic artery. The cystic artery was arising from right hepatic artery.

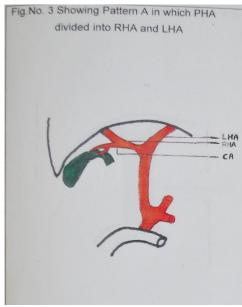

(LHA-Left Hepatic Artery, RHA-Right Hepatic Artery, CA-Cystic Artery, MHA-Middle Hepatic Artery)

Pattern B (9%) - Proper hepatic artery divided into 3 branches at hilum as right hepatic artery, left hepatic artery and middle hepatic artery. The cystic artery was arising from right hepatic artery.

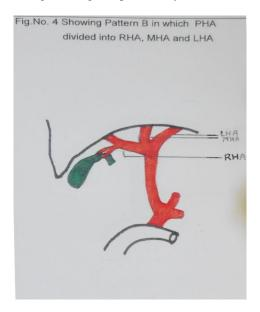



Fig. 1 Showing Normal Pattern of Proper Hepatic Artery, Portal Vein, Common Bile Duct

(LHA-Left Hepatic Artery, RHA-Right Hepatic Artery, CA-Cystic Artery, MHA-Middle Hepatic Artery)

Pattern C (4%) - Proper hepatic artery divided into 3 branches at hilum as right hepatic artery, left hepatic artery and cystic artery. The cystic artery was arising from proper hepatic artery.

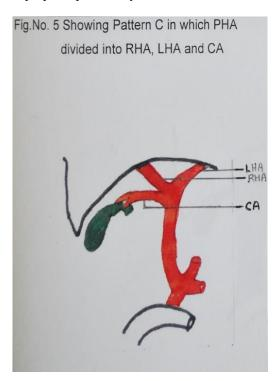



Fig. 2 Shows Pattern C, in which Proper Hepatic Artery divided into Right Hepatic Artery, Left Hepatic Artery & Cystic Artery.

(LHA-Left Hepatic Artery, RHA-Right Hepatic Artery, CA-Cystic Artery, MHA-Middle Hepatic Artery)

Pattern D (1%) - Proper hepatic artery divided into two branches at hilum as Right hepatic artery and left hepatic artery. The cystic artery was arising from left hepatic artery.

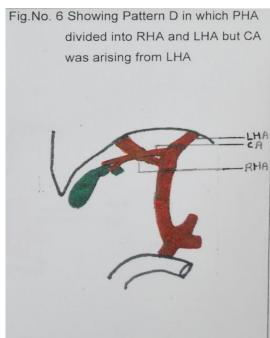

(LHA-Left Hepatic Artery, RHA-Right Hepatic Artery, CA-Cystic Artery, MHA-Middle Hepatic Artery)

DISCUSSION

The present study when compared with some previous similar studies shows various types of branching patterns of proper hepatic artery. Flint ER (1923) studied abnormalities of right hepatic artery, cystic artery and gastroduodenal artery and of the bile duct in 200 cadaveric dissection [6]. Browne EZ (1940) studied variation in origin and the course of the hepatic artery in 280 cases [3]. Yamaguchi T, et al (1993) described the surgical procedure to reconstruct the hepatic veins to obtain an optimal graft volume for the recipient in partial liver transplantation [23].

Daseler EH(1947)noted absence of common hepatic artery in 12.2 of cases[4]. In the study done by Daseler et al (1947), they found pattern A in 83.2%, pattern C in 9.1% while pattern D in 0.9% of cadavers [4]. Browne (1940) and Thompson IM (1993) also noted pattern C and pattern D of proper proper hepatic artery in less than 2% cadavers [3, 20]. While looking at relatively less number of studies done related to combined variations of all three structures in hepatoduodenal ligament, the present work is conducted, with special consideration to various aspects of liver transplantation surgery. Some surgeons recommend routine arteriography of the graft before splitting. Although an arteriogram may alert to the possibilities of aberrant vasculature, it does not provide information about the relation of abnormal vessels to the other portal structures. The incidence of hepatic artery thrombosis varies in centers where grafts are routinely assessed by presplit angiography. Rela M et al (1998) therefore favor careful dissection over angiography as a means of defining the arterial anatomy[24].

CONCLUSION

The pioneer of liver transplantation probably never envisioned the current scenario in which demand for donor livers far exceeds the supply. For procedures involving exploration of biliary tree, surgeons must have knowledge of location, course and the potential variation of artery supplying the region. They may be encountered during variety of biliary procedures but are probably most significant during laparoscopic cholecystectomy [1, 7].

In split liver transplantation, living donor liver transplantation method is used and is performed in pediatric patient. Here in the donor, if accessory segmental right proper hepatic artery is present, the liver may not be suitable for splitting. Injury to any segmental artery in the transplanted liver may cause ischemic cholangiopathy or infarction of the supplied segments. Major problem of pediatric liver transplantation is a shortage of pediatric donor, main reason being lack of appropriately sized donors [2, 18].

During hepatic transplant, care should be taken while clearing the cystic and bile duct especially to preserve their blood supply. The replaced, aberrant and multiple hepatic arteries should be looked for and if present proper care should be taken to avoid post-operative ischemia and hemorrhage. Post-operative findings based on M.R.I. and C.T. scan should be confirmed on the operation table as sometimes some structures remains undetected. Precise pathogenesis of post-operative bile duct strictures is not yet fully understood. The presence of isolated sectoral duct may lead to post-operative leakage. The anastomosis between donor and recipient ducts must be constructed with blood supply of each duct keeping in mind [5, 10, 11].

The Anatomy department should promote cadaver organ transplant programme by creating awareness among the general public and concerned medical fraternity. The communities should be educated about the latest treatment modalities of cadaver organ transplant and share the success stories with them. The chapter of surgical anatomy of transplantation should be first added in detail in the syllabus of postgraduate studies and in brief in the syllabus of undergraduate studies.

ACKNOWLEDGEMENT

I would like to acknowledge and extend my heartfelt gratitude to the following persons who have made the completion of this Manuscript possible:

Our Director, DR.P H SHINGARE, for his vital encouragement and support.

DR. C V DIWAN our Professor and Head, Department of Anatomy. For her understanding and assistance.

All faculty members and Staff of Department of Surgery, GMCH Aurangabad. Most especially to my family and friends. And to God, who made all things possible.

Conflict of Interest: The authors declare no conflict of interest concerning the materials or methods used in this study.

BIBLIOGRAPHY:

- Adkins RB, Chapman WC, Reddy VS (2000) Embryology, Anatomy and Surgical Applications of the extrahepatic biliary system. Surgical Anatomy and Embryology 80(1): 363-78.
- Andrews WS, Waneck E, Fyock B, Gray S, Benser M (1989) Pediatric liver Transplantation: A 3-year experience. Journal of Pediatric Surgery 24(1): 77-82
- 3. Browne EZ (1940) Variation in origin and course of proper hepatic artery and its branches. Surgery 8:424-45.
- Daseler EH, Anson BJ, Hambley WC, Reimann AF (1947) The Cystic artery and constituents of The Hepatic Pedicle. Surgery Gynecology Obstetrics 47-63

- 5. Eisendrath EN (1920) Operative injury of the common and hepatic bile ducts. Surgery Gynecology Obstetrics 31:1.
- Flint ER (1923) Abnormalities of the right hepatic, cystic and gastroduodenal arteries and the bile ducts. British Journal of Surgery 10:509-19.
- Hicken NF, Coray QB, and Franz B (1949) Anatomical variation of the extrahepatic biliary system as seen by cholangiographic studies. Surgery Gynecology Obstetrics 88:577.
- 8. Huang TL, Cheng YF, and Chen CL, Lee TY (1996)
 Variants of bile ducts: clinical application in the
 potential donor of living related hepatic
 transplantation. Transplantation proceedings 28(3):
 1669-70
- ICMR: Ethical guidelines for Biomedical Research on human subjects. Instatement of specific principles for Research in transplantation including fetal tissue transplantation. Indian Council of Medical Research, New Delhi (2000) 67-85.
- Johnston EV, Anson BJ (1952) Variations in the formation and vascular relationship in bile ducts. Surgery Gynecology Obstetrics 94:669.
- Millis JM, Alonso EM, Piper JB (1995) Liver transplantation at the university of Chicago. Clinical Transplant 187-97.
- Neuhaus P, Blumhardt G, Bechstein WO, et al (1994)
 Technique and results of biliary reconstruction using side to side choledochocholedochostomy in 300 orthotopic liver transplants. Annals of Surgery 219(4): 426-34.
- Northover JMA, Terblanche JA (1979) A new look at the arterial supply of the bile duct in man and its surgical implications. British Journal of Surgery 66:379-84.
- Nyhus LM, Baker RJ, Fischer JE (1992) Mastery of surgery in liver transplantation, 3rd Edn ,vol 1.Little Brown and Company, Boston 1168-83.
- 15. Otte JB, Goyet J, Alberti, D, Balladur P, Hemptinne B (1990) The concept and technique of the split liver in clinical transplantation Surgery 107(6):605-12.
- Romanes GJ (2002) Cunningham's Manual of Practical Anatomy. In abdominal cavity.15thEdn, VolTwo.Oxford Medical Publications, New York 113-72.
- Sabiston DC, Lyerly HK (1997) Text book of surgery. In transplantation. Edn15th; Vol1 .W. B. Sounders Company, Philadelphia 382-472.
- Siraj Saadaldin, Jean Yvesmabrut et al (2006) Anatomic variation of the hepatic artery: study of 932 cases in liver transplantation. Surg. Radiol Anat 28:486-473.
- Starlz TE, Porter KA, Putnam CW,et al.(1976) Orthotopic liver transplantation in ninety-three patients. Surgery Gynecology and Obstetrics 142:487-505.
- Thompson IM (1933) On the arteries ducts in the hepatic pedicle: A study in statistical human Anatomy. University California Publications, Anatomy 1:55-160
- 21. Ullman E (1902) Experimentelle Nieren transplantation. Wien KlinWochernschr.15, 281. Quoted by Sabiston, D.C. et al. Ref No. 49.
- Williams PL (1995) Gray's Anatomy, 38th Edn, Churchill Livingstone, Edinburg, 1592-93.
- 23. Yamaguchi T, Yamaoka Y, Mori K, et al.(1993)
 Hepatic vein reconstruction of the graft in partial liver transplantation from living donor: Surgical procedures

- relating to their anatomic variations. Surgery 114:976-83.
- Rela M, McCall J L, Karani J, Heat N D. Accessory right hepatic artery arising from the left. Transplantation 1998;66:792-94.