Yugesh K, et al. (January 2015). Differences in the microscopic appearance of thymus of male and female pig. *Jour of Med Sc & Tech*; 4(1); Page No: 26 – 29.

# Journal of Medical Science & Technology

#### **Original Article**

**Open Access** 

Differences in the microscopic appearance of thymus of male and female pig

# Yugesh K<sup>1</sup>, Swayam Jothi S<sup>2</sup>, Ranganathan K<sup>3</sup>, Chavalin V Bharath<sup>4</sup>, Kafeel hussain<sup>5</sup>, Appa Roa $N_{1}^{6}$ Societies $N_{1}^{7}$ Homosoft Kommune<sup>8</sup>

# V<sup>6</sup>, Sujatha N<sup>7</sup>, Hemanth Kommuru<sup>8</sup>

- 1. Lecturer, Dept of Anatomy, Ragas Dental College & Hospital (RDC&H), Chennai, India
- 2. Professor and Head, Dept of Anatomy, SSSSMC&RI, Ammapettai, Kancheepuram, India
- 3. Professor and Head, Dept of Oral and Maxillofacial Pathology, RDC&H, ECR, Chennai, India
- 4. Assistant professor, Dept of Anatomy, Santhiram Medical College, Kurnool, Andhra Pradesh, India
- 5. Assistant Professor, Dept of Anatomy, SSSSMC&RI, Ammapettai, Kancheepuram, India
- 6. Professor, Dept of Meat Science & Technology, Madras Veterinary College, Vepery, Chennai, India
- 7. Tutor, Dept of Anatomy, SSSSMC&RI, Ammapettai, Kancheepuram, Tamilnadu, India
- 8. Tutor, Dept of Anatomy, SSSSMC&RI, Ammapettai, Kancheepuram, Tamilnadu, India.

#### Abstract

As a preliminary work the macroscopic and macroscopic study of thymus of male and female pig was carried out. Two male and two female pigs weighing  $80\pm10$  kgs were used. The thymus of these animals was procured in the slaughter house where it is sacrificed for edible purpose. Thymus was a large bilobed structure situated in the superior mediastinum. Tissue from the thymus was processed and stained with H&E. Lobules were observed. Cortex and medulla could be differentiated. The difference between the histological appearance of male and female thymus is observed. In the female the lobules are highly vascular and Hassall's corpuscles are either absent or only one is seen. In the male 2-3 Hassall's corpuscles are seen in the lobules. There by showing some sex difference.

#### **Keywords:**

\*Corresponding Author: Dr Yugesh K, Lecturer, Department of Anatomy, Ragas Dental College and Hospital, Chennai, Tamilnadu, India. E-mail: yugesh\_km@rediffmail.com

Received: September 12, 2014 Accepted: October 20, 2014. Published: January 20, 2015. This is an openaccess article distributed under the terms of the Creative Commons Attribution License, which permits unrestricted use, distribution, and reproduction in any medium, provided the original author and source are credited.

## Introduction

By the end of the 19<sup>th</sup> century and in the first part of this century thymus morphology had been largely studied not only in the man [Hammer J.A. 1905 et al] but also in all classes of vertebrates [Hammer J.A. 1921] and still the histopathological components have been under debate [Salkind J

(1915); Marine D (1933); Bargmann.W (1943)]. Embryologically thymus gland is derived from the ventral wing of 3<sup>rd</sup> pharyngeal pouch endoderm and from surrounding mesenchyme [Gail Pearse (2006)]. During its embryogenesis thymus along with the inferior parathyroid showing the same pharyngeal pouch and origin migrate caudally. Thymus is primary central lymphoid organ and key regulator of cell mediated immunity of the body, which is found to grow first and considerably immediately after birth in response to post natal antigen stimulation and the demand for large number of mature T cells. Genetic factors also influence the age of onset rate and magnitude of thymus dependent immunological function. Thymus is a bilobed lymphoid mass which comprises of cortex and medulla. At the 8<sup>th</sup> week of gestation two lobes unite in the mid line and basophilic stem cells and thymocytes come to lie between the epithelial reticular cells [Ajitha R K et al (2006)].

Yugesh K, et al. (January 2015). Differences in the microscopic appearance of thymus of male and female pig. *Jour of Med Sc & Tech*; 4(1); Page No: 26 – 29.

The thymus is the principal site of T cell development and therefore is of central importance within the immune system: congenital athymia results in profound immunodeficiency, while perturbed thymic function can lead to autoimmunity. Although highly active in early life, the thymus undergoes premature involution, such that de novo T cell development diminishes significantly with age and sex. This has implications for immune function in the aging population, and in clinical procedures such as bone marrow and solid organ transplantation. The success of such strategies is likely to depend on a detailed knowledge. The present study aim is to observe whether any difference in the thymus gland of male and female pigs using Micro-Anatomical technique stained by Haematoxylin and Eosin.

#### Materials and methods

The present study included 4 pigs (2 males and 2 females) hybrid pigs (combination of Low Weight Axial and Desi) of age (SD 8±1 months) weighing about (S D 90±10 Kilograms) sacrificed at the Slaughter house. The slaughtered pigs were free from infectious disease since these meats were used for edible purpose. Pigs were slaughtered under the guidance of veterinary physician using captive blot stunning method. After preliminary cleaning works an incision is put on the ventral aspect of the trunk which exposes thoracic, abdominal and pelvic cavities. Thymus gland was located near ventral aspect of base of the heart. Once the gland is identified it is removed and transferred to 10% formalin. Later the specimens were processed. Blocks were prepared and section thickness of 6µm thickness was cut using rotatory microtome. Each section was stained with Haematoxylin & Eosin stain (H&E), and studied under low power and high power. Parameters like gross appearance, histological findings like capsule, sub-capsular level, cortex, Cortico-medullary junction (CMJ), and medullary areas were studied in detail.

### Observation

In the thymus of the male pig the lobules presented secondary lobulations (Fig:1) and that of the female showed simple lobules (Fig:2).

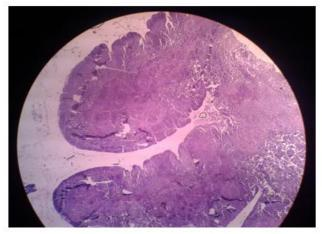

Fig: 1-The thymus of the male pig showed the secondary lobulations

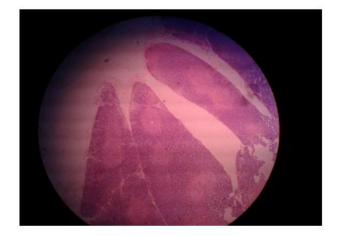

# Fig: 2-The thymus of female showed simple lobules

Interlobular septae were thin and less vascular in male pig (Fig: 3) that of female pig showed thick and highly vascularization(Fig: 4). Medulla occupies a larger area of the lobule in male pig (Fig: 5), in female pig medulla was seen as a small isolated island in the lobule (Fig: 6). The medulla of the lobules contained 2-4 Hassall's corpuscles in male pig (Fig: 7) that of female pig showed hardly one Hassall's corpuscle and was highly vascular. (Fig: 8).



Yugesh K, et al. (January 2015). Differences in the microscopic appearance of thymus of male and female pig. *Jour of Med Sc & Tech*; 4(1); Page No: 26 - 29.

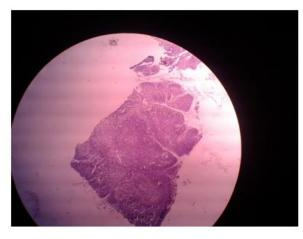

Fig: 3-Interlobular septae were thin

& lesser vascular in male pig

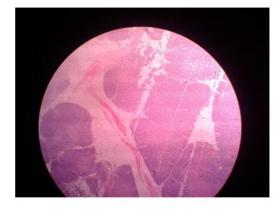

Fig: 4-Interlobular septae were thick & highly vascular in female pig

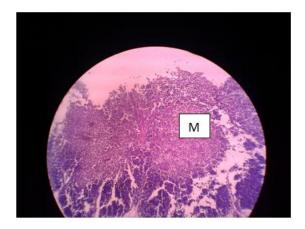

Fig: 5- Medulla occupies a larger area the lobule in male pig

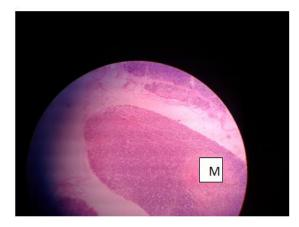

Fig: 6-Medulla forms small lobe of isolated island in the lobule in the female pig

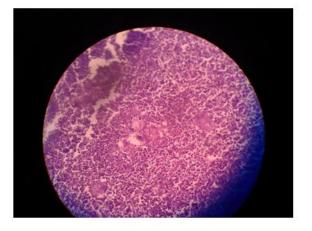

Fig: 7-The medulla of the lobules contained Hassall's Corpuscles in the male pig

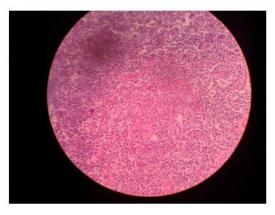

Fig: 8-Medulla was highly vascular and 2-4 hardly showed one Hassall's corpuscle in female pig



Yugesh K, et al. (January 2015). Differences in the microscopic appearance of thymus of male and female pig. *Jour of Med Sc & Tech*; 4(1); Page No: 26 – 29.

## Discussion

Recent advances show vascularized thymic lobe transplantation in Swine permitting the transplanted thymus to function immediately after revascularization (Tyan ML 1977) & (Mackall CL 1997). Thymus of female pig is highly vascular. Vascularity is seen in the interlobular septae as well as in the medulla of the lobule. Perhaps, more suitable for transplant. It is also been shown that aged involuted thymus can be rejuvenated when transplanted as vascularized thymic lobes into juvenile Swine recipients.

Surgical castration and chemical castration using Luteinizing Hormone-Releasing Hormone (LHRH) have been shown to have a profound rejuvenating affect on the thymus in rodent models and more recently humans [Oner H et al (2002); Azad N et al (1998); Aspinall R et al (2000); Kappler JW et al (1987); Sutherland JS et al (2005)]. There is definite evidence of histological appearance of thymus in male and female pigs.

# Conclusion

The presence of less number of Hassall's corpuscles and high vascularity perhaps shows the delay in the ageing process and the protective immune mechanism in female pigs.

# References

- Ajitha R K., Th. Naranbabu Singh., Ibochouba Singh Y., Chandramani Singh L. An insite into the structure of the thymus in human fetus – a histological approach. J. Anat. Soc. India. 2006;55 (1); 45.
- 2. Aspinall R, Andrew D. Thymic atrophy in the mouse is a soluble problem of the thymic environment. Vaccine 2000;18:1629–37
- 3. Azad N, LaPaglia N, Agrawal L, et al. The role of gonadectomy and testosterone replacement on thymic luteinizing hormone-releasing hormone production. J Endocrinol 1998;158:229–35.
- 4. Bargmann.W. Der thymus. In Handbuch der mikroskopischen anatomie des menschen. Mollengrof. W (ed). VI/4. Springer, Berlin, 1943, pp 1-172
- 5. Gail Pearse., Normal structure function and histology of thymus. Toxicologic Pathology 2006;34;504-514.

- Hammer J.A., Zur histogeneses und involution der thymusdruse. Anat. Anz. 1905;27;23-32,41-89.
- 7. Hammer J.A., The new views as to the morphology of the thymus gland and their bearing on the problem of the function of the thymus. Endocrinology. 1921;5; 543-54
- Kappler JW, Roehm N, Marrack P. T cell tolerance by clonal elimination in the thymus. Cell 1987;49:273–80.
- Mackall CL, Gress RE. Thymic aging and T-cell regeneration. Immunol Rev 1997;160: 91–102. Marine D. The thyroid, parathyroid and thymus. In: special cytology. Cowdry EV (ed). Paul Bhoeber, New York, 1933, pp 797-868
- Oner H, Ozan E. Effects of gonadal hormones on thymus gland after bilateral ovariectomy and orchidectomy in rats. Arch Androl 2002;48:115– 26.
- Salkind J., Contributions histologiques a la biologie compare du thymus. Arch. Zool. Expt.gen. 1915;55;81-322
- 12. Sutherland JS, Goldberg GL, Hammett MV, et al. Activation of thymic regeneration in mice and humans following androgen blockade. J Immunol 2005;175:2741–53
- 13. Tyan ML. Age-related decrease in mouse T cell progenitors. J Immunol 1977;118: 846–51.

