INTRA ORAL CLASS III CHECK MODELS

Davender Kumar¹, Sumit Yadav², Monika Khangwal³, Ravinder Solanki⁴ Yashanshi Khanna⁵

- 1. Assistant Professor, Department Of Orthodontics, Post Graduate Institute Of Dental Sciences, University Of Health Sciences, Rohtak , Haryana
- 2. Consultant Orthodontist, Rohtak, Haryana
- 3. Post Graduate, Department Of Endodontics, King George Medical University, Lucknow
- 4. Assistant Professor, Department Of Facio-Maxillary Surgery, Post Graduate Institute Of Dental Sciences, University Of Health Sciences, Rohtak (Haryana)
- 5. BDS, Sudha Rustogi Dental College, Faridabad

INTRODUCTION:

The treatment of Class III malocclusions consists mainly of repositioning the mandible posteriorly, advancing maxilla or both. ^[1] Since maxillary and mandibular surgical procedures are equally predictable and stable, a differential diagnosis and a corresponding treatment plan are most important. ^[2,3] Stability is dependent upon appropriate assessment of the patient in three planes of spacethe anteroposterior, the vertical, and the transverse.

To check the accomplishment of Presurgical objectives, a check model is often needed. We have devised a fairly simple technique of checking the Maxillomandibular relation intraorally, which is difficult in Class III and open bite cases.

TECHNIQUE:

- After initial leveling and alignment and depending on whether the case is either mandibular setback or maxillary advancement, take the impression of arch to be moved during surgery.
- 2. Trim the model, so that excess base is reduced (Figure 1).

- 3. The model can be easily inserted in patient's mouth to assess the interdigitation and transverse relation (Figure 2 & 3).
- 4. Thus, observing and assessing the presurgical objectives is simplified.

This technique reduces the chairside time as it eliminates the need of taking multiple impressions for assessment of maxillomandibular relation.

REFERENCES:

- Carlotti AE, George R. Differential diagnosis and treatment planning of surgical orthodontic Class III malocclusion. Am J Orthod Dentofacial Orthop 1981;79:424-436.
- Obwegeser H. The indications for surgical correction of mandibular deformity by the sagittal splitting technique. Br J Oral Surg 1964;1:157-166.
- 3. Epker BN, Fish LC, Paulus DJ. The surgical-orthodontic correction of maxillary deficiency. J Oral Surg 1978;46:171-205

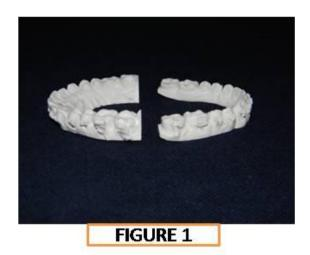

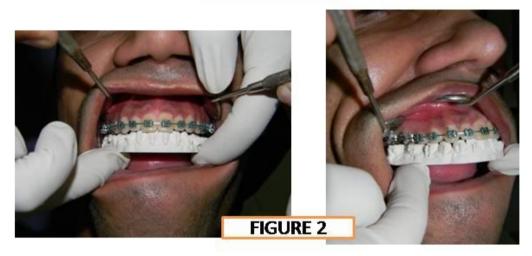

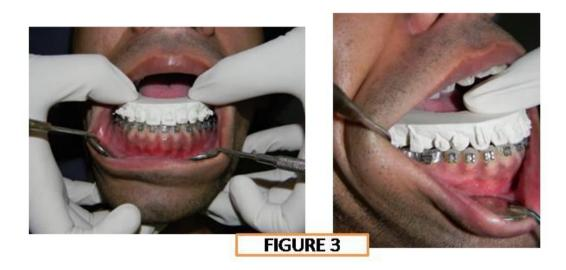

Figure 1: Trimmed model of maxilla and mandible. Figure 2: Indicates the maxillary relation of check model. Figure 3: Shows mandibular relation of check model.