

# Asian Pacific Journal of Reproduction

Journal homepage: www.apjr.net

doi: 10.4103/2305-0500.250424

©2019 by the Asian Pacific Journal of Reproduction. All rights reserved.

# Total segmental aplasia of uterus body in bitch

Leonardo Martins Leal<sup>1⊠</sup>, Fábio Rodrigo Castro Bastos<sup>1</sup>, Tais Harumi de Castro Sasahara<sup>2</sup>, Paola Castro Moraes<sup>3</sup>, Márcia Rita Fernandes Machado<sup>3</sup>

<sup>1</sup>Centro Universitário Ingá – UNINGÁ, Maringá, PR, Brazil

#### ARTICLE INFO

# Article history: Received 23 October 2018 Revision 20 November 2018 Accepted 18 December 2018 Available online 25 January 2019

Keywords: Segmental aplasia Surgery Ovariohysterectomy Reproduction

## ABSTRACT

Congenital anomalies of the female tubular genital tract are rare and known as segmental aplasia, resulting from incomplete development of paramesonephric ducts during embryonic stage, which originate from the cranial portion of vagina, cervix, uterus and oviducts. In the literature consulted, several reports of uterine horn aplasia are described in bitches, however there is only one report described in the world literature on total aplasia of the body of the uterus. This study aimed to describe the case of a two years old bitch, no breed defined, with 12 kg of weight, with segmental aplasia of uterus body diagnosed during ovariohysterectomy. During surgery it was noted that the bitch had the ovaries and uterine horns in their anatomical position, however an aplasia was noted in the body of the uterus. It was also found that the uterine horns had liquid inside, suggesting hydrometra. It was concluded in this case that although segmental aplasia of the body of the uterus is rare and difficult to diagnose by maintaining normal cyclicity of the female, it should be considered in dogs that do not have bloody vaginal discharge in proestrus and can not become pregnant after natural coverage or artificial insemination.

# 1. Introduction

Congenital anomalies of the female tubular genital tract are known as segmental aplasia and they result from incomplete development of paramesonephric ducts during embryonic stage, which originates from the cranial portion of the vagina, cervix, uterus and oviducts[1].

Uterine horn aplasia is rare and may be followed by ipsilateral renal agenesis, possibly due to the relationship of the embryonic origin of these structures. During embryonic development, paramesonephric ducts, which are the origin of uterine horns, migrate caudally along the wall of the mesonephric ducts forming the kidneys[2].

The presence of the ovaries does not interfere with normal cyclicity after puberty and for this, it hampers the suspicion of the defect[3]. In unilateral cases, few clinical signs develop even in older animals[4], however, this type of malformation always causes a significant reduction in fertility because it affects the number of offspring, although pregnancy in the contralateral horn is possible[5].

Total segmental aplasia of uterus body is even rarer and to date there has been only one report of this condition in the world literature[6]. Almeida *et al*[7] reported a second case aplasia of uterus body; however, it was not a complete aplasia.

Given the scarce studies in the veterinary literature consulted and the rarity of the disease reported, it is important to demonstrate the need for knowledge of its occurrence. So, the objective is to describe the case of a bitch with segmental aplasia of uterine body diagnosed during elective ovariohysterectomy (OH).

First and corresponding author: Leonardo Martins Leal, PhD, Rua Virgílio Joséde Oliveira, 66B, 87020–517, Maringá–PR, Brazil. Tel: +55 17 981556100

E-mail: leonardo.vet@hotmail.com

## 2. Case history

A two years old bitch with no breed defined, and with a body weight of 12 kg was brought to neutering campaign to be submitted to an OH, and a twelve-hour fasting of water and food was performed before surgery. The owner related that the bitch never had blood presence prior to estrus, noticed by swelling of the vulva, and that it was nulliparous.

Upon physical examination, all parameters usually assessed in veterinary medicine were within normal limits. No preoperative laboratory exam was performed. The bitch was submitted to general anesthesia with tiletamine/zolazepam.

The bitch was positioned dorsally, submitted to trichotomy and previous antisepsis with povidone iodine 2% solution across all abdominal area. A retroumbilical incision was performed using a specific hook for OH, the right uterine horn was pulled out of the abdominal cavity, which was enlarged and had fluid inside, thereafter, the ovaries and left uterine horn was identified. After ovarian pedicle ligation with chrome catgut number 2 and release of the broad uterus ligament, the ligation of the uterine body near the cervix was performed. In this moment, it was observed that

This is an open access article distributed under the terms of the Creative Commons Attribution-Non Commercial-Share Alike 4.0 License, which allows others to remix, tweak and buid upon the work non-commercially, as long as the author is credited and the new creations are licensed under the identical terms.

For reprints contact: reprints@medknow.com

©2019 Asian Pacific Journal of Reproduction Produced by Wolters Kluwer-Medknow How to cite this article: Leal LM, Bastos FRC, de Castro Sasahara TH, Moraes PC, Machado MRF. Total segmental aplasia of uterus body in bitch. *Asian Pac J Reprod* 2019; 8(1): 43-44.

<sup>&</sup>lt;sup>2</sup>Universidade de São Paulo – USP, São Paulo, SP, Brazil

<sup>&</sup>lt;sup>3</sup>Universidade Estadual Paulista- Unesp, Jaboticabal, SP, Brazil

the bitch had total aplasia of uterus body (Figure 1), so the uterine vessels were ligated separately with chrome catgut number 2 and sectioned. The suture of the muscular part was made with nylon number 2-0 in a simple continuous pattern, the subcutaneous tissue was approximated with nylon number 3-0 in zigzag and finally the skin was sutured with nylon number 3-0 in "U" type.

After the surgery, the uterus was inspected and it was observed a clear liquid without pus, suggesting hydrometra.

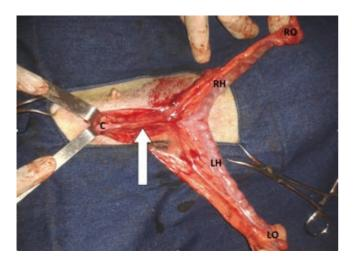

**Figure 1.** Structures of the two years old bitch submitted to OH. Segmental aplasia of uterus body was observed (arrow). RO: right ovary; RH: right uterine horn; LO: left ovary; LH: left uterine horn; C: cervix.

# 3. Discussion

Uterus congenital anomalies are rare in bitches. According to McIntyre *et al*[3], segmental aplasia was responsible for 20% of uterus congenital anomalies in bitches. Frequently observed in uterine horns, especially unilaterally, the incidence of uterine horn aplasia is 1:5 000 to 1:10 000 in necropsied bitches[2]. However, in the case in question, the region of aplasia was observed in the uterus body and in the world literature consulted, there is only one report of this affection[6].

In aplasia of uterine horn, if the ovary and one of the horns are preserved, normal estrous cycles are noted with bleeding in proestrus and pregnancy can be possible<sup>[4]</sup>. In this report, the absence of a segment in the body of the uterus cranially to the cervix justified the nulliparous condition of the bitch due to the inability of the ejaculate penetration and subsequent fertilization. The absence of the blood in the proestrus observed by the owner can also justified; once the blood discharge, product of erythrocyte diapedesis and rupture of subepithelial capillaries<sup>[8]</sup> could not be overflowed from the uterus.

Although the normal cyclicity hampers the suspicion of uterine segmental defect[3], hydrometra and pyometra could be associated[6,9]. In this case, it was observed that the presence of a mild hydrometra and no infection in uterine horns were related. Although the cause of pyometra may have hematogenous origin, the main way of uterus contamination is through the vagina upwardly[5] as aplasia was observed in the uterus body region, and the vagina/uterine horns communication did not exist.

Accidentally ovarian or uterine congenital anomalies are detected during the practice of OH or during exploratory laparotomy[10]. Unicorn uterus complicates the OH routine, because the absence of one uterine horn implies modification of surgical anatomy[2] especially in hook technique, which initially identifies the uterine horns to subsequently find the body of the uterus and ovaries. In this case, because aplasia was located in the body of the uterus, the surgical technique was not hampered, and the OH with the hook technique was conducted as a routine.

Although histological analyses are important in identifying structures in microscopic form[6,7], in the present report they were not made, because the case came from a neutering campaign, in which products for fixation and conservation of the material were not available, and thus, only the macroscopic evaluation was performed.

It can be concluded in this report that although total segmental aplasia of uterus body is rare and difficult to diagnose by maintaining female normal cyclicity, it should be considered in dogs that do not have bloody vaginal discharge in proestrus and can not become pregnant after natural or artificial insemination.

## **Conflict of interest statement**

The authors declare that there is no conflict of interest.

## References

- [1] Chang J, Jung JH, Yoon J, Choi M, Park J, Seo K, et al. Segmental aplasia of the uterine horn with ipsilateral renal agenesis in a cat. *J Vet Med Sci* 2008; **70**: 641-643.
- [2] Slater D. Manual de cirurgia de pequenos animais. 3rd ed. Barueri, SP, Brazil: Manole: 2007.
- [3] McIntyre RL, Levy JK, Roberts JF, Reep RL. Developmental uterine anomalies in cats and dogs undergoing elective ovariohysterectomy. J Am Vet Med Assoc 2010; 237: 542-546.
- [4] Colaço B, Pires MA, Payan-Carreira R. Congenital aplasia of the uterinevaginal segment in dogs. In: Perez-Marin CC, editor. A bird's-eye view of veterinary medicine. Croatia: InTech Europe; 2012, p. 165-178.
- [5] Santos R L, Nascimento EF, Edwards JF. Sistema reprodutivo feminino. In: Santos RL, Alessi AC, editors. *Patologia Veterinária*. São Paulo, Brasil: Roca; 2011, p. 503-550.
- [6] Oh KS, Son CH, Kim BS, Hwang S, Kim Y, Park S, et al. Segmental aplasia of uterine body in an adult mixed breed dog. *J Vet Diagn Invest* 2005; 17: 490-492.
- [7] Almeida MVD, Rezende EP, Lamounier AR, Rachid MA, Nascimento EF, Santos RL, et al. Aplasia segmentar de corpo uterino em cadela sem raça definida - relato de caso. Arq Bras Med Vet 2010; 62: 797-800.
- [8] Ettinger SJ, Feldman EC, Cote E. Textbook of veterinary internal medicine. 8rd ed. Philadelphia, United States: Saunders; 2016.
- [9] Sladakovic I, Guzman DSM, Petritz OA, Mohr FC, McGraw SN. Unilateral cervical and segmental uterine horn aplasia with endometrial hyperplasia, mucometra, and endometritis in a domestic rabbit (Oryctolagus cuniculus). J Exot Pet Med 2015; 24: 98-104.
- [10]Silva D, Batista F, Oliveira D, Schneider T, Lemos R, Guérios S. Agenesia unilateral de rim, corno uterino e ovário em cadela-relato de caso. J Brasil Ciênc Anim 2010; 3: 227-231.