Pre-operative Diagnosis of Alive Twin Tubal Pregnancy

Sujin Kanokpongsakdi, M.D., Vitaya Titapant, M.D.

Department of Obstetrics and Gynecology, Faculty of Medicine Siriraj Hospital, Mahidol University, Bangkok 10700, Thailand.

ABSTRACT

A case of twin tubal pregnancy was reported. The patient presented with lower abdominal pain with some vaginal bleeding and was diagnosed with transvaginal sonography at approximately eight weeks of gestation. An uneventful salpingectomy was subsequently performed.

Keywords: Ectopic pregnancy, twins, transvaginal sonography

Siriraj Med J 2010;62:71-72

E-journal:http://www.sirirajmedj.com

ctopic pregnancy is the leading cause of maternal morbidity and mortality. In general, the incidence of ectopic pregnancy is 1-2% of all pregnancies and this can be observed in 5-10% of live fetuses at the time of ultrasonographic examination. Twin gestations occur in approximately 1:80 of spontaneous pregnancies and 30% of these are monozygotic. Therefore, alive twin tubal ectopic pregnancies are extremely rare with an incidence of 1:125,000 pregnancies.

Even though more than 100 cases of twin tubal pregnancy have been reported, there are only a few cases with documented fetal heart motions in both embryos or fetuses. This is another case, preoperatively diagnosed by transvaginal sonography, as the unilateral alive twin tubal pregnancy.

CASE REPORT

A healthy 30-year-old woman, primigravida, was admitted to the hospital with a complaint of acute abdominal pain. The patient had a history of right ovarian cystectomy due to a right ovarian cyst in the last year. On admission, she had missed her periods for two months despite a previous history of regular menstruation. Neither contraception nor any medication had been taken before. She noted that there had been some

vaginal bleeding for three days. Meanwhile, the lower abdominal pain had gradually increased. Physical examination revealed stable vital signs and tenderness on palpation in the left lower quadrant of the abdomen without any evidence of peritonitis. On gynecological examination, the uterus was normal in size. Next to the left side of the uterus, there was a tender mass, 3 cm. in diameter. No profuse bleeding through the closing cervical os was observed during the examination.

Subsequently, a pelvic ultrasonography was performed transvaginally using a Voluson 730 Expert ultrasound equipment (GE Medical Systems) with a 5-9 MHz convex array transducer. As shown in Fig 1, the uterine cavity was empty. When rocking the vaginal probe to the left, an adnexal mass comprising two gestational sacs with an alive embryo inside each sac was discovered (Fig 2). The gestational age corresponding to the crown-rump length of both was approximately eight weeks. A moderate amount of free fluid was also seen in the cul-de-sac.

At that time, her hematocrit was about 38%. Exploratory laparotomy was performed. Hemoperitoneum of 300 ml was present. The left fallopian tube was hemorrhagic edematous at the ampullar part, 5 cm. in diameter. Some blood-stained fluid spillage was seen from the fimbrial end. The uterus and the right tube were grossly normal. Then the left tube was resected and submitted for pathologic examination. The postoperative period was unremarkable. The pathological report revealed two embryos in two gestational sacs residing in the fallopian tube.

Correspondence to: Sujin Kanokpongsakdi E-mail: sivtt@mahidol.ac.th

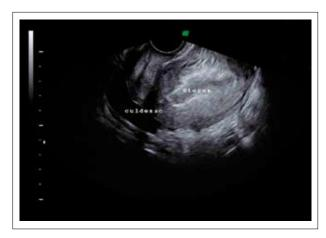

Fig 1. The empty uterus and free fluid in cul-de-sac.

DISCUSSION

The actual incidence of unilateral twin ectopic pregnancy may be much higher than previously reported. This can be explained by the hypotheses that either twinning is associated with some early wastage of one embryo, or the diagnosis from the pathological specimens or from hemorrhagic masses with sonography is sometimes difficult.¹⁰

Some women with ectopic pregnancy have one or more risk factors, including previous tubal surgery, previous ectopic pregnancy, concurrent tubal pathology, in utero DES exposure, previous genital infection, infertility and assisted reproductive technologies, intrauterine device in situ, and other lifestyle and environmental factors. Furthermore, a large cell mass resulting from the early twinning of a fertilized zygote may be slowly transported along the damaged tube leading to tubal implantation. In this case, there was no identifiable risk factor, as pelvic or abdominal surgery not involving the fallopian tube usually does not increase the risk. 12

A classic triad of symptoms associated with ectopic pregnancy is delayed menses, irregular bleeding and lower abdominal pain. Only 45% of cases present with these symptoms.¹³ The most specific sign for diagnosing ectopic pregnancy from sonography is the demonstration of an adnexal gestational sac with a fetal pole and cardiac activity. In this case, the patient had such clinical features and transvaginal sonography demonstrated the alive twin embryos within the left adnexal mass.

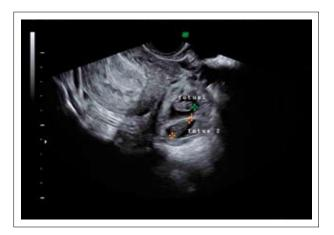

Fig 2. The left adnexal mass containing two gestational sacs with an alive embryo inside each sac.

Like other cases previously reported, surgical treatment was suitable for this case. The presence of cardiac activity in an ectopic pregnancy is associated with a reduced chance of success following medical therapy and should be considered a contraindication to medical therapy. There is no clear evidence whether salpingotomy should be preferred to salpingectomy in the presence of a healthy contralateral tube. The management in the case was therefore left salpingectomy.

Up to now there have been only a few cases of unilateral alive twin tubal pregnancies. Early diagnosis, using the clinical features with the assistance of transvaginal sonography, will improve the maternal morbidity and mortality from the disease and complications.

ACKNOWLEDGEMENTS

The authors would like to thank the patient and her family to allow us to present her case.

REFERENCES

- Ash KM, Lyons EA, Levi CS, Lindsay DJ. Endovaginal sonographic diagnosis of ectopic twin gestation. J Ultrasound Med. 1991 Sep;10(9): 497-500
- Coleman BG, Arger PH. Ultrasound in early pregnancy complication. Clin Obstet Gynecol. 1988 Mar;31(1):3-18.
- Benirschke K. Multiple gestation. Incidence, etiology and inheritance. In: Creasy RK, Resnik R. Maternal-Fetal Medicine. 3rd ed. WB Saunders, Philadelphia; 1994. p. 575-88.
- Storch MP, Petrie RH. Unilateral tubal twin gestation. Am J Obstet Gynecol 1976;125:1148.
- Shwayder JM, Mahoney V, Bersinger DE. Unilateral twin ectopic pregnancy managed by operative laparoscopy. A case report. J Reprod Med. 1993 Apr;38(4):314-6.
- Gualandi M, Steemers N, De Keyser JL. First reported case of preoperative ultrasonic diagnosis and laparoscopic treatment of unilateral, twin tubal pregnancy. Rev Fr Gynecol Obstet. 1994 Mar;89(3):134-6.
- Parker J, Hewson AD, Calder-Mason T, Lai J. Transvaginal ultrasound diagnosis of a live twin tubal ectopic pregnancy. Australas Radiol. 1999 Feb;43(1):95-7.
- Hanchate V, Garg A, Sheth R, Rao J, Jadhav PJ, Karayil D. Transvaginal sonographic diagnosis of live monochorionic twin ectopic pregnancy. J Clin Ultrasound. 2002 Jan;30(1):52-6.
- Göker EN, Tavmergen E, Ozçakir HT, Levi R, Adakan S. Unilateral ectopic twin pregnancy following an IVF cycle. J Obstet Gynaecol Res. 2001 Aug;27(4):213-5.
- Ascarelli MH. Unilateral twin ectopic gestation. J Reprod Med. 1989 Oct;34(10):850-2.
- Ankum WM, Mol BWJ, Van der Veen F, Bossuyt PM. Risk factors for ectopic pregnancy: a meta-analysis. Fertil Steril. 1996 Jun;65(6):1093-9.
- Ni H, Daling J, Chu J, Stergachis A, Voigt L, Weiss N. Previous abdominal surgery and tubal pregnancy. Obstet Gynecol. 1990 Jun;75(6): 919-22.
- Levine D. Ectopic pregnancy. In: Callen PW, editor. Ultrasonography in Obstetrics and Gynecology. 4th ed. W.B. Saunders, Philadelphia: 2000. 912 p.
- Yao M, Tulandi T. Current status of surgical and nonsurgical management of ectopic pregnancy. Fertil Steril. 1997 Mar;67(3):421-33.
- Silva P, Schaper A, Rooney B. Reproductive outcome after 143 laparoscopic procedures for ectopic pregnancy. Obstet Gynecol. 1993 May; 81(5 (Pt 1)):710-5.
- Mol B, Matthijsse H, Tinga D, Huynh T, Hajenius P, Ankum WM, et al. Fertility after conservative and radical surgery for tubal pregnancy. Hum Reprod. 1998 Jul;13(7):1804-9.