International Journal of Research and Review

E-ISSN: 2349-9788; P-ISSN: 2454-2237

Original Research Article

Effect of Dexamethasone on Postoperative Analgesia When Added to Ropivacaine in "3-In-1" Femoral Nerve Block: A Randomized Control

Dr. Snehil Gupta¹, Dr. U. D Sharma², Dr. Bhupendra Singh³, Dr. Babita⁴, Dr. Neelam Meena⁵, Dr. Satveer Singh Gurjar¹

¹3rd Year Resident, ²Senior Professor, ³Assistant Professor, ⁵Associate Professor, Dept of Anaesthesiology, Dr. S. N Medical College, Jodhpur. ⁴Assistant Divisional Medical Officer, Divisional Railway Hospital Jodhpur.

Corresponding Author: Dr. Bhupendra Singh

ABSTRACT

Background: Shaft of femur fractures are commonly encountered in orthopaedic practice and "3-in-1"Femoral nerve block provide good postoperative analgesia. Adding dexamethasone as an adjuvant to local anaesthetics prolong the duration of analgesia.

Aim: To study the effect of dexamethasone with ropivacaine as postoperative analgesic using 3-in-1 femoral nerve block for fracture shaft femur surgery.

Materials & Methods: 80 patients were randomly allocated in two group R and group RD (each=40),received combined ultrasound-stimulation guided "3-in-1" Femoral nerve block using either 40 ml 0.5% Ropivacaine (group R) or 40 ml 0.5% Ropivacaine with 8 mg Dexamethasone (group RD) at the end of the surgery. Both the groups were assessed for duration of sensory block, motor block and analgesia, total opioid consumption and complications.

Results: Study revealed that the duration of motor block in group R was significantly less than group RD (397.5 \pm 101.39 mins v/s 768 \pm 229.86 mins). Also, Patients in Group R had earlier return of sensation than patients in Group RD. The mean time for duration of analgesia of group R is $527.32 \pm$ 157.59 mins and group RD is 1159.5 \pm 301.81 mins. Total opioid consumption showed significant difference between both the groups. (Group R 172.5±81.61 mg v/s group RD 57.5 ±63.59 mg of Tramadol: p<0.001).

Conclusion: Dexamethasone with 0.5% Ropivacaine in 3-in-1 femoral nerve block have significant prolongation of duration of postoperative analgesia with side-effects sparing profile, hence it is recommended in cases in which long duration of analgesia is required.

Keywords: "3-in-1" Femoral nerve block, Ropivacaine, Dexamethasone, fracture shaft of femur.

INTRODUCTION

Pain (WHO **Definition**): Pain is and unpleasant sensory emotional experience associated with actual potential tissue damage, or described in terms of such damage. [1]

Uncontrolled results pain in endocrine, metabolic and inflammatory responses which have adverse effects on

various organ functions. ^[2] Fractures of shaft of femur are commonly encountered in orthopaedic practice. Postoperative pain relief can be achieved by a variety of techniques, such as IV patient-controlled analgesia (PCA), [3] epidural analgesia with narcotics and/or local anaesthetics, [4,5] and lumbar plexus blockade. [6,7] It has been demonstrated that techniques regional

provide better pain relief and allow more complete and faster postoperative rehabilitation than IV PCA with morphine.

[8] However; it is associated with various side effects.

The "3-in-1" femoral nerve block through a single injection of a sufficient volume of local anaesthetic just below the inguinal ligament blocks the lumbar plexus. [9] This type of block is easy to perform and is commonly used for knee [7,10-14] and fractured femur shaft surgery. [15,16]

Local anaesthetic peripheral nerve block provide good operative conditions but have shorter duration of postoperative analgesia. Increasing the volume (dose) of local anaesthetics may prolong the duration of analgesia [17] but may also increase the risk of systemic toxicity. [18] Addition of adjuvants to the local anaesthetic drug increases the potency, duration and quality of anaesthesia and postoperative analgesia in peripheral nerve block.

Steroids have powerful inflammatory as well as analgesic property. The block prolonging effect may be due to its local action on nerve fibers and not a systemic one. Dexamethasone is a very potent and highly selective glucocorticoid. Various studies have been done using dexamethasone resulting in variable effects on onset but prolonged duration of analgesia. [20, 21-22] and motor block. [19, 20,21] Although femoral "3 in 1" nerve block found to provide good postoperative analgesia in fracture shaft femur, the results of studies investigating the efficacy of "3-innerve block are incomplete inconclusive. [23,24]

MATERIALS AND METHODS

After institutional approval and informed consent, 80 patients of ASA grade I and II and age of 18-60 years were recruited. A randomized double blind study was conducted by dividing the patients into two groups:-

- GROUP R: Patient received Ropivacaine (0.5%) (38ml) + 2ml normal saline (total volume 40ml).
- GROUP RD: Patient received Ropivacaine (0.5%) (38ml) + 2 mg (8mg) Dexamethasone (total volume 40ml).

Patients were excluded if they were age <18 or >60 years, known hypersensitive to local anaesthetics, Opioid addicts, any systemic disease, diabetics, bleeding disorders, anatomical abnormality and any infection at the regional site, pregnant women, peripheral neuropathy or neurological deficits and Block failure cases.

During preoperative visits, patient's detailed history, general physical examination and systemic examination was carried out. On arriving in the operation room patients were premedicated with 0.03mg/kg midazolam. inj. Spinal anaesthesia was performed using 15 mg heavy 0.5% bupivacaine at L3-4 or L4-5 interspace with 25 gauge spinal needle (B.Braun; Melsungen, Germany).

After completion of the surgical procedure, patients underwent combined ultrasound (U/S) nerve stimulation guided single shot "3-in-1" FNB for postoperative analgesia. The skin was prepared with 10% iodine and with all sterile preparation done, and the U/S probe (M-turbo 11-mm broadband linear array, 6–14MHz; Sonosite, Bothell, Washington, USA) was sheathed. The U/S probe placed on the femoral crease and aimed posteriorly to identify the femoral artery and nerve. A 23-G, 50-mmlong needle (Locoplex-Vygon, Ecouen, France) connected to a nerve stimulator (Plexygon-Vygon, Ecouen, France) was inserted 1 cm lateral to the probe and advanced under ultrasonographic guidance by the in plane technique toward the femoral nerve. When the needle tip come close to the femoral nerve, the nerve stimulator was switched on and the needle adjusted to elicit quadriceps twitches with a current 0.4 mA. Drug dilutions with labelled syringes were prepared immediately before

the surgery by another anaesthetist who was not involved in observation and they were delivered in similar unidentifiable syringes. 40 mL of either 0.5% Ropivacaine with 8 mg of dexamethasone (Group R n = 40), or 40ml of 0.5% Ropivacaine with 2ml normal saline (Group RD n = 40) were injected with increments and gentle aspirations. After resolution of spinal anaesthesia (defined as a sensory level of less than L4), the adequacy of the femoral sensory nerve block was tested by the pinprick sensation test at the anterior aspect of the thigh and muscle strength according to ability to raise the leg. Insufficient analgesia to the pinpricks or no change in motor strength in the 30 min observation period will be accepted as failed block and excluded from further analysis.

Injection technique of 3-in-1 femoral nerve block.

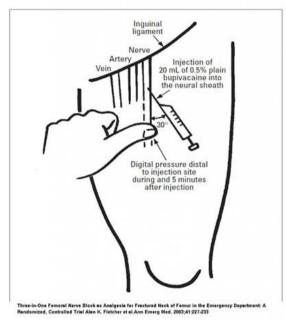

Figure No. 1

The duration of block and recovery of normal sensation in all the areas of nerve distribution was tested by pinprick test. The duration of motor block was tested by modified bromage scale. Pain was assessed with the standard visual analogue scale (VAS) (0 =no pain to 10 = worst imaginable pain) determined every hour after the surgery for first 6 hours then 2 hourly for next 6 hours and every 4 hours for last 12 hours. As rescue analgesia, Inj. Diclofenac

1mg/kg I.V. as infusion in 100 ml normal saline was given on VAS score >4 and then repeated 12 hrly, Inj. Tramadol 50 mg I.V as supplement analgesia whenever VAS score \geq 4 persists for more than 30 min after inj. Diclofenac and incremental dose of 50 mg Tramadol repeated if pain persists after 5 min. Total opioid consumption and number of patients who received supplemental doses were also recorded. Side effects like nausea, vomiting, itching, urinary retention, sedation or dry mouth were observed for and Inj. ondansetron 0.1 mg/kg was standardized to be given for nausea and vomiting.

Statistical method: Descriptive data presented as mean + SD. Continuous data analyzed by paired / unpaired 't' tests, Fischer exact test and Chi-square test to assess the statistical difference between groups. Statistical analysis was performed with "Graph pad prism version 5.03". Arithemic mean median (range), standard deviation, standard error of mean.

RESULTS

Analysis of the patient's characteristics (age, sex, ratio, weight and ASA grade) demonstrated no significant difference between the two groups (p value was > 0.05). Patients in Group R had earlier return of sensation than patients in Group RD in areas supplied by all the three sensory nerves. It also showed that return of obturator nerve supply is relatively earlier than lateral cutaneous and femoral nerve in both the groups. Duration of motor block in group R was significantly less than group RD (397.5 \pm 101.39 minutes v/s 768 \pm 229.86 minutes). The mean time of the duration of analgesia time to rescue analgesia of group R is 527.32 ± 157.59 mins and of group RD is 1159.5 ± 301.81 mins. The analgesia lasted significantly longer in group RD as compared to group R (p<0.0001).

Total opioid consumption showed statistically significant difference between both the groups. (Group R 172.5 \pm 81.61 mg v/s group RD 57.5 \pm 63.59 mg of Tramadol:

p<0.001). VAS score were significantly higher in group R and was statistically significant from 4 hours to 12 hours. As VAS score reached 4, rescue analgesic dose was given. Hence, VAS scores became comparable at 16, 20 and 24 hrs between both the groups. Incidence of nausea and vomiting was more frequent in group R. Although not statistically significant but higher incidence of sedation was faced by patients of group R. All the side effects were related to opioid consumption.

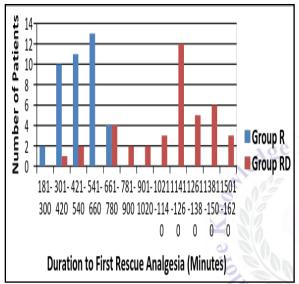

Figure No. 2: Distribution of Patients on Basis of Duration to First Rescue Analgesia Following Surgery

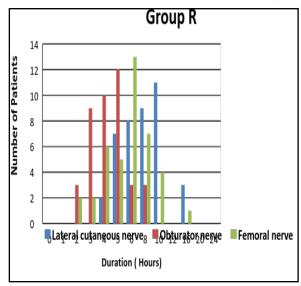

Figure No. 3: Comparison between the recoveries of sensory block in the areas supplied by three nerves in group R

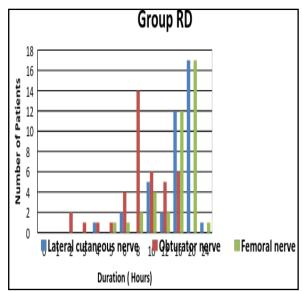

Figure No. 4: Comparison between the recovery of sensory block in the areas supplied by three nerves in group RD

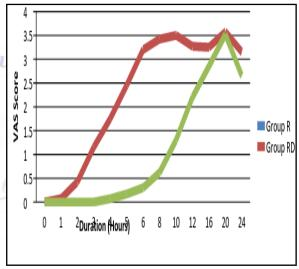

Figure No. 5: Visual Analogue Score

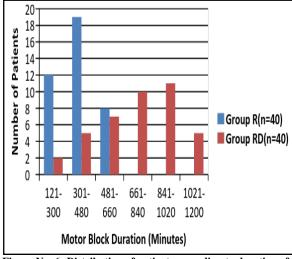

Figure No. 6: Distribution of patients according to duration of motor block

Table 1: Comparison of the both the study groups

Parameters	Group R (n=40)	Group RD (n=40)	P value
Mean Age (in Years)	41.2±14.41	34.77±15.63	0.597(NS)
Mean weight (in Kg)	61.82 ± 9.20	58.05 ± 8.27	0.0574
ASA Grade I	21	28	0.108
Grade II	19	12	
Duration of Surgery (in minutes)	78.25 ± 25.50	89.87 ± 23.68	0.079
Duration to first rescue analgesia (in minutes)	527.32 ± 157.59	1159.5 ± 301.81	< 0.0001
Amount of supplement analgesia(mg)	172.5±81.61	57.5±63.59	-<0.0001
Duration of motor block (in hours)	397.5 ± 101.39	768 ± 229.86	< 0.0001

DISCUSSION

Present study results demonstrate that the addition of dexamethasone to ropivacaine using single shot "3-in-1" Femoral nerve block significantly prolongs the analgesic effect of plain ropivacaine postoperatively. This led to reduced postoperative opioid consumption with fewer side effects.

These results are in keeping with the trend of previous studies using dexamethasone in femoral nerve block [25] and brachial plexus block [22,26-28] however, accurate comparisons are challenging because of the variety of local anaesthetic mixtures and adjuvants used, different studied, and different methods of evaluating block duration. The block prolongation we observed was approximately two fold with ropivacaine by adding dexamethasone.

Bridenbaugh has stated in a review of regional anaesthesia that "peripheral nerve block is the anaesthesia of choice for operations on the lower leg and foot." [29] Moore emphasized that "open operations on or above the knee cannot be carried out only under the combination of sciatic and femoral nerve blocks unless the lateral cutaneous and obturator nerves are also blocked." [30] He also concluded, the possibility of adverse side effects, in attempting to provide block anaesthesia of all four nerves using conventional techniques, there may be requirement of as many as 10 to 15 insertions of the needle and as much as 65 to 95 ml of local anaesthetic agent, [30] increasing the chance of complications.

Winnie et al, [31] who is one of the pioneers in "3-in-1" femoral nerve block, performed the block by eliciting paresthesia of femoral nerve. Studies in adults and

children have shown that US-guided FNBs are easy to learn, provide faster and longer pain relief, technically superior, decrease the opioid requirement and volume of local anesthetic for pain management compared to Nerve stimulator guidance [32-36] and should be considered in all patients with femoral fractures. [32,33,35]

Roxane Fournier et al [37] (1997) studied the effectiveness of "3-in-1"FNB after prosthetic hip surgery and found that duration of analgesia was prolonged in study group (298±39 min v/s 61±44 min, p<0.05) as compared to sham block. Brian D. Sites et al [38] (2004) concluded that FNB provide superior side effect-sparing analgesia when compared with intrathecal morphine in patients undergoing TKR. Hence they proved the analgesic sparing efficacy of triple nerve block in femur, knee and hip surgeries.

The 3-in-1 femoral nerve block depends on the advancement of a high volume of local anesthetic to the proximal lumbar plexus within the nerve sheath and the simultaneous blockage of the obturator nerve and lateral cutaneous nerve together with the femoral nerve. Wang et al (2002) have obtained a similarly effective postoperative analgesia with 40 ml of 0.25 % bupivacaine. The quality of the nerve block has been linked to the volume of the local anesthetic used in many articles. Higher volumes of local anesthetics may therefore lead to better obturator nerve blockade values. Lang and Yip (1993) [40] reported the rate of obturator nerve retention as 4 % whereas in Singelyn et al [41] (1996) studied this percentage as high as 40%-55%. Although bupivacaine was used in both studies, the quantity was 30 ml for Lang and Yip's (1993) study and 40 ml for Singelyn et al's study (1996).

did not experience We unsuccessful block in the present study with 40 ml ropivacaine at a 0.5 % concentration. The high rate of block success was due to several reasons. First of all, the block was localized correctly by using an ultrasound guided peripheral nerve stimulator. Secondly, the volume and dose of the local anesthetic was relatively high and we applied pressure distal to the injection area. We thus ensured adequate proximal spread of the local anesthetic in the femoral sheath.

Glidasio S. DeOliveira et al [42] conducted a Meta analysis including nine randomized control trials with 760 subjects and concluded that perineural dexamethasone improves postoperative pain outcomes when given as an adjuvant to brachial plexes block with no reports of persistent nerve injury.

Our study reveals that mean time from the performance of the block to the complete recovery of the motor function up to "Modified Bromage scale 1" in group R is 397.5 ± 101.39 minutes and for group RD is 768 ± 229.86 minutes. It was observed that none of the patient was able to move hip joint up to 24 hours postoperatively even after complete motor recovery in other This was probably psychological fear of patient after surgery. Hence we considered "Modified Bromage Scale 1" (i.e. Patient is unable to move hip but is able to move the knee and ankle joint) as complete motor recovery.

The analgesia lasted significantly longer(R is 527.32 ± 157.59 minutes and of group RD is 1159.5 ± 301.81 minutes) in group RD as compared to group R (p<0.0001)i.e. highly statistically significant. consistent This is observation of Mohamed Sayed–Elahl [25] who noticed significant prolongation of analgesia and motor block (group RD 1782 \pm 288 min v/s group R 1356 \pm 222 min: P<0.001) when dexamethasone was added to a 20 ml of 0.05% Ropivacaine in single

shot femoral nerve block for postoperative analgesia in ACL reconstruction surgery.

VAS score were significantly higher in group R at the end of all the hours.VAS score were statistically significant at 4, 5, 6,8,10 and 12 hrs between both the groups. As VAS score reached 4, analgesic dose was given. Hence, VAS scores became comparable at 16, 20 and 24 hrs between both the groups.

None of our study patient complained of neurotoxicity or any other complaints attributable to dexamethasone, reports of corticosteroid-mediated neurotoxicity seem to be related to the polyethylene glycol and preservative benzyl alcohol in steroid preparations as well as the presence of insoluble steroid particulate matter in the injectate, [43,44] neither of which applies to dexamethasone formulation of (dexamethasone sodium phosphate) we used. Although corticosteroids have been used successfully for postoperative pain relief in oral, general, and orthopaedic other studies have not corroborated these reports. [46] Adding a steroid to local anesthetic solution may not be indicated for all patients. For example, diabetic patients may experience hyperglycemia patients with and continuing infectious process may be detrimentally affected by the antiinflammatory effects of steroids but concerns about steroid induced hyperglycemia have been borne out in high dose I.V. regimens. [47]

In the follow up satisfaction survey, 35 % of the patients of group R rated their experience as "unsatisfactory" as compared to only 10 % in group RD. All the patients who were unsatisfied had severe nausea or vomiting at least once. Percentage of outstanding report was almost 47.5% in group RD in comparison to none in group R. Hence, the finding was statistically significant.

CONCLUSION

Thus to conclude dexamethasone have been found to have favourable side-effects sparing profile on "3-in-1" femoral nerve block when added with 0.5% ropivacaine .Significant prolongation of duration of post operative analgesia is noted hence recommended in cases in which long duration of pain is expected.

REFERENCES

- 1. Kehlet H. Surgical stress: The role of pain and analgesia. Br J Anaesth 1989; 63: 189-95.
- 2. Priebe H-J. The aged cardiovascular risk patient. Br J Anaesth 2000; 85: 763-78.
- 3. Ferrante FM, Orav EJ, Rocco AG, Gallo J. A statistical model for pain in patient-controlled analgesia and conventional intramuscular opioid regimens. Anesth Analg 1988; 67:457-61.
- 4. Baker MW, Tullos HS, Bryan WJ, Oxspring H. The use of epidural morphine in patients undergoing total knee arthroplasty. J Arthroplasty 1989; 4:157-61.
- 5. Ilahi OA, Davidson JP, Tullos HS. Continuous epidural analgesia using fentanyl and bupivacaine after total knee arthroplasty. ClinOrthop 1994; 299:44-52.
- 6. Schultz I', Anker-Msller E, Dahl JB. Postoperative pain treatment after open knee surgery: continuous lumbar plexus block with bupivacaine versus epidural morphine. Reg Anesth 1991; 16:34-7.
- 7. Edwards ND, Wright EM. Continuous low-dose 3-in-1 nerve blockade for postoperative pain relief after total knee replacement. Anesth Analg 1992; 75:265-7.
- 8. Francois J.Singelyn, Patrick E. Vanderelst, and Jean-Marie Gouverneur: Extension of Femoral nerve sheath block after total hip Arthroplasty: continuous verses patient controlled technique: Anesth Analg 2001; 92:455-9.
- 9. Winnie AP, Ramamurthy S, Durrani Z. The inguinal paravascular technique of lumbar plexus anesthesia: the"3-in-1 block." Anesth Analg 1973; 52: 989-96.

- Tierney E, Lewis G, Hurtig JB, Johnson D. Femoral nerve block with bupivacaine 0.25 per cent for postoperative analgesia after open knee surgery. Can J Anaesth 1987; 5: 455-8.
- 11. Ringrose NH, Cross MJ. Femoral nerve block in knee joint surgery. The American Journal of Sports Medicine 1984; 12: 398--402.
- Davidasflo Rondelet B, Besson Io DebouitJM, Banssillon V. Le bloc du nerfcruralcomme techniqued'analg6sie postop~ratoire en chirurgie du genou. Ann FrAnesth R&nim 1986; 5: 483-5.
- 13. Schultz P, Anker-McUer E, DahlJB, Christensen EF, Spangsberg N, FaunO P. Postoperative pain treatmentafter open knee surgery: continuous lumbar plexusblock with bupivacaine versus epidural morphine. Reg Anesth 1991; 16: 34-7.
- 14. Patel NJ, Flashburg MH, Paskin S, Grossman R. A regional anesthetic technique compared to generalanesthesia for outpatient knee arthroscopy. Anesth Analg 1986; 65: 185-7.
- 15. Tondare AS, Nadkarni AV. Femoral nerve block for fractured shaft of femur. Can Anaesth Soc J 1982; 29: 270-1.
- 16. Virenque Ch, Gaston JP. Bloc du nerfcrural pour fracture de la diaphysefemorale. Cahiers d'Anesthesiologie 1983; 31: 365-6.
- 17. Schoenmakers KP, Wegener JT, Stienstra R. Effect of local anesthetic volume (15 v/s 40 mL) on the duration of ultrasound-guided single shot axillary brachial plexus block: a prospective randomized, observer-blinded trial. RegAnesth Pain Med 2012; 37:242-7.
- 18. Scott DB. Acute toxicity of ropivacaine compared with that of bupivacaine. AnesthAnalg 1989; 69: 563-9.
- 19. Bazin JE, Massoni C, Bruelle P. The addition of opioids to local anaesthetics in brachial plexus block: the comparative effects of morphine, buprenorphine and sufentanil. Anaesthesia 1997; 52:858–62.
- 20. Shrestha BR, Maharjan SK, Shrestha S, Gautam B. Comparative study between tramadol and dexamethasone as an admixture to bupivacaine in

- supraclavicular brachial plexus block. J Nepal Med Assoc 2007; 46(168):158-64
- 21. Castillo J, Curley J, Hotz J. Glucocorticoids prolong rat sciatic nerve blockade in vivo from bupivacaine microspheres. Anesthesiology 1996; 85:1157-66.
- 22. Shrestha BR, Maharjan SK, Tabedar S. Supraclavicular brachial plexus block with and without dexamethasone A comparative study. Kathmandu University Medical Journal 2003; 1:158-60.
- 23. Singelyn FJj Gouverneur JM. Continuous "3-in-1" block (CB) as postoperative pain treatment after hip, femoral shaft or knee surgery: a large scale studies of efficacy any side effects. Anesthesiology 1994; 81: A1054.
- 24. Singelyn F, Vandewalle F, Gouverneur J-M. Effect of pre v/s postoperative continuous "3-in-1" block (CB) on postoperative pain after elective total hip replacement (THR). Anesthesiology 1993; 79: A900.
- 25. Mohamed Sayed-Elahl. Does dexamethasone improve the efficacy of ropivacaine single-shot femoral nerve block for postoperative analgesia in anterior cruciate ligament reconstruction surgery: A randomized controlled study. Ain-Shams Journal of Anesthesiology 2012, 5:284-287.
- 26. Trivedi V, Shah J. A clinical comparative study of Inj. butorphanol v/s inj. buprenorphine in brachial plexus block via supraclavicular approach for post operative analgesia. Ind J pain 2007; 21:28-34.
- 27. Vieira, Peter A; Pulai, Istvan; Tsao, George C; Manikantan, Poornachandran, et al., Dexamethasone with bupivacaine increases duration of analgesia in ultrasound-guided interscalene brachial plexus blockade. European Journal of Anaesthesiology: March 2010 Volume 27 Issue 3 p 285-288 doi: 10.1097/ EJA. 0b013e 3283350c38 Regional Anaesthesia.
- 28. Gormley WP, Murray JM, Fee JPH, Bower S. Effect of the addition of alfentanilto lignocaine during axillary brachial plexus anaesthesia. Br J Anaesth 1996; 76:802-5.

- 29. Bridenbaugh LD: Lower extremity nerve blocks. IntAnesthClin 1:745-753, 1963
- 30. Moore DC: Regional Block. Ninth edition. Springfield, Illinois, Charles C Thomas, Publisher,1971.
- 31. A.P.Winnie, S.Ramamurthy, Z. Durrani, (Chicago, Illinois). The inguinal paravascular technic of lumbar plexus anesthesia: the "3 -in 1 block" Anesthesia and Analgesia. Current researches, vol52, No. 6, Nov-Dec.1973.
- 32. Antonis MS, Chandwani D, McQuillen K. Ultrasound-guided placement of femoral 3-in-1 anesthetic nerve block for hip fractures. Academic Emergency Medicine. 2006; 13:S122-3.
- 33. Marhofer P, Schrogendorfer K, Koinig H, Kapral S, Weinstable C, Mayer N. Ultrasoundographic guidance improves sensory block and onset time of three-in-one blocks. Anesthesia and Analgesia. 1997; 85:854-7.
- 34. Casati A, Baciarello M, Di Cianni S, et al. Effects of ultrasound guidance on the minimum effective anaesthetic volume required to block the femoral nerve. Br J Anaesth. 2007; 98:823-7.
- 35. Oberndorfer U, Marhofer P, Bosenberg A, et al. Itrasonographic guidance for sciatic and femoral nerve blocks in children. Br J Anaesth. 2007; 98:797-801.
- 36. Marhofer P, Schrogendorfer K, Wallner T, Koinig H, Mayer N, Kapral S. Ultrasonographic guidance reduces the amount of local anesthetic for 3-in-1 blocks. RegAnesth Pain Med. 1998; 23:584-8.
- 37. Roxane Fournier, Elisabeth Van Gessel, Giovanni Gaggero, Silvere Boccovi, Alain Forster, Zdravko Gamulin (1998). Postoperative analgesia with "3-in-1"femoral nerve block after prosthetic hip surgery. Can J Anaesth 1998 / 45:1 / pp 34-8.
- 38. Brian D. Sites, Michael Beach, John D. Gallagher, Robert A. Jarrett, Michael B. Sparks, and C. Johan F. Lundberg. A Single Injection Ultrasound-Assisted Femoral Nerve Block Provides Side Effect-Sparing Analgesia When Compared with Intrathecal Morphine in Patients Undergoing Total Knee

- Arthroplasty. Anesth Analg 2004; 99:1539-43.
- 39. Wang H, Boctor B, Verner J: The effect of single-injection femoral nerve block on rehabilitation and length of hospital stay after total knee replacement. Reg Anesth Pain Med 2002;27(2):139-144
- 40. Lang S A, Yip R W: The femoral 3- in-1 block revisited. J. Clin Anesth 1993; 5: 292-6.
- 41. Singelyn FJ, Goossens F, Van Roy C, Gourverneur JM: During continuous 3-in-1 block (CB), a high position of the catheter increases the success rate of the technique. Int Monitor 1996; 8: 105.
- 42. Gildasio S. De Oliveira Jr., Lucas J. Castro Alves, Autoun Nader, Mark C. Kendall, RohitRahangdale, and Robert J. McCarthy: Perineural Dexamethasone to Improve Postoperative Analgesia with Peripheral Nerve Blocks: A Meta-Analysis of Randomized Controlled Trials. Hindawi Publishing Corporation, Pain Research and Treatment. Volume 2014, Article ID 179029, 9 pages.
- 43. Benzon HT, Gissen AJ, Strichartz GR, Avram MJ, Covino BG. The effect of

- polyethylene glycol on mammalian nerve impulses. Anesth Analg 1987; 66:553-9.
- 44. Benzon HT, Chew TL, McCarthy RJ, Benzon HA, Walega DR. Comparison of the particle sizes of different steroids and the effect of dilution: A review of the relative neurotoxicities of the steroids. Anesthesiology 2007; 106:331-8
- 45. Baxendale BR, Vater M, Lavery KM. Dexamethasone reduces pain and swelling following extraction of third molar teeth. Anaesthesia 1993; 48:961-4
- 46. Liu K, Hsu CC, Chia YY. Effect of dexamethasone on postoperative pain and emesis. Br J Anaesth 1998; 80:85-638
- 47. Pasternak JJ, McGregor DG, Lanier WL. Effect of single-dose dexamethasone on blood glucose concentration in patients undergoing craniotomy. J Neurosurg Anesthesiol 2004; 16:122-5

How to cite this article: Gupta S, Sharma UD, Singh B et al. Effect of dexamethasone on postoperative analgesia when added to ropivacaine in "3-in-1" femoral nerve block: a randomized control trial. International Journal of Research and Review. 2016; 3(12):65-73.
