# ISOLATION OF CRYPTOCOCCUS LAURENTII IN BAL FLUID IN AN ASTHMATIC PATIENT -A CASE REPORT

## Sodani Sadhna<sup>1</sup>, Hawaldar Ranjana<sup>2,\*</sup>

<sup>1</sup>Asst. Professor, Microbiology, MGM Medical College, Indore <sup>2</sup>Dept. of Microbiology, Sampurna Sodani Diagnostic Clinic, Indore (M.P).

### \*Corresponding Author:

E-mail:drranjana@sampurnadiagnostics.com

## ABSTRACT:

Isolation of Cryptococcus laurentii in BAL fluid in an asthmatic patient.

**Background:** Cryptococcus laurentii is one of the several non neoformans Cryptococci that has rarely been associated with human infection. However in recent years, there has been an increase in incidence of opportunistic infections with Cryptococcus laurentii Cryptococci are a saprophytic fungi present in soil contaminated with bird droppings mainly pigeons, roosting sites and decaying vegetables. Cryptococcus species is now recognized as a potential pathogen which can cause superficial as well as systemic disease, the most common presentation being meningitis, but can cause lung disease, pneumonia or respiratory failure. Here we report a case of55 year old male patient who presented with fever, cough, chest pain and expectoration for 3 days. There was no history of hypertension, Diabetes mellitus or CAD. The patient gave a history of asthma on corticosteroid treatment for last 5 years. BAL fluid received in the lab in sterile container was cultured on Blood and MacConkey agar plates. On the basis of colony morphology, gram staining, Yeast panel was selected for identification and sensitivity of the microorganism on Vitec II, Fully automated microbiology analyser (Biomerieux) The growth of gram positive budding yeast cells was identified as Cryptococcus laurentii by Vitec II Susceptible to Amphotericin B.

**Conclusion:** In the present case report the patient was an asthmatic patient on prolonged corticosteroid therapy but was otherwise immunocompetent as his HIV status was negative. Recent report on the outbreak of Cryptococcus infections should be considered as an alarming signal. Generally, immuno compromised patients are at risk of Cryptococcal infection, but infection in immunocompetent patients cannot be ruled out. The infection is easy to miss, so a high degree of clinical suspicion, improved culture methods and identification techniques like Vitec II can contribute to the diagnosis of unusual fungal infections. Previous report have suggested that HIV negative patients (30-70)% suffer from pulmonary cryptococcosis more frequently as compared to AIDS (2%) patients who suffer from disseminated Cryptococcal disease.

Key Words: Cryptococcus laurentii, BAL fluid, Non neoformans Cryptococci,

#### INTRODUCTION

Cryptococcus laurentii is one of the several non neoformans Cryptococci that has rarely been associated with human infection. However in recent years, there has been an increase in incidence of opportunistic infections with Cryptococcus laurentii.<sup>1</sup>

Cryptococcus species was first isolated and described in 1894 by Sanfelice F in Italy from peach juice and named it Saccharomyces, an yeast like fungus.<sup>2</sup> It was first isolated from a clinical specimen by Busse from Germany.<sup>3</sup>

Cryptococci are a saprophytic fungi present in soil contaminated with bird droppings mainly pigeons, roosting sites and decaying vegetables.

Cryptococcus sps. is now recognized as a potential pathogen which can cause superficial as well as systemic disease, the most presentation being common meningitis, but can cause lung disease, failure.4,5 pneumonia or respiratory Cryptococcus is an encapsulated yeast so it can evade the defense mechanism of intact immune system and lead to dissemination mostly from lungs and CNS to blood, skin, eyes, skeletal system and urinary tract.<sup>6</sup> A growing population of immunosuppressed patients has led to an increase incidence of invasive fungal infections bv non neoformans Cryptococci. Cryptococcus laurentii and Cryptococcus albidus together account for 80% of reported cases. 7 Impaired cell mediated immunity, presence of invasive devices are some of the common risk factors ,others being steroid exposure, exposure to pigeons , pregnancy SLE,

Cushings syndrome, liver cirrhosis etc.7Banerjee et al described a case of Cryptococcus laurentii fungaemia and KV Ramana et al described a case of Cryptococcosis secondary to Bronchial asthma presenting as type 1 respiratory failure. The natural habitat of Cryptococcus laurentii is unknown. Potential sources for fungusinclude dissemination from а pulmonary source. Thus inhalation may be possible source of a acquiring infection. C. *laurentii* is psychrophillic and grows poorly above 30°C temperatures. While optimal growth temperatures of 15°C have been reported for this species, it is cryotolerant and can be successfully cultured at near freezing conditions.

Pulmonary Cryptococcosis may present as pleural effusion, solitary or multiple masses, glass ground interstitial opacities, dense consolidation and nodular and reticulo nodular cavities. Differential diagnosis of Cryptococcosis should include pneumonia.<sup>8,9</sup>

Here we report a case of Cryptococcus laurentii infection of lungs isolated from BAL fluid in a patient of asthma on long term steroid treatment.

## CASE REPORT

A 55 year old male patient presented with fever, cough, chest pain and expectoration for 3 days. There was no history of hypertension, Diabetes mellitus

or CAD. The patient was asthmatic on corticosteroid treatment for last 5 years. On examination, blood pressure was 130/90 mm Hg, chest - rhonci +, P/A soft, Hb-13.4gm/ ,Total count was 20,500/cumm , polymorphs 92% , lymphocytes 05% monocytes 02% and eosinophils – 01% . parasite Malarial was not detected, Creatinine – 1.14 mg % and SGPT- 25 U/LX-ray Chest showed infiltrative pneumonitis in left mid and upper zone. Bronchoscopy was performed which showed generalized inflammation and thick pus was aspirated. BAL fluid was sent to Sampurna Sodani diagnostic clinic, Microbiology department for routine examination and culture. Meanwhile inj. Tazomac, Inj. Deriphyllineand inj. Parasafe was started and nebulization was done with Duoline.

A provisional diagnosis of left lower lobe consolidation was made. The BAL fluid was inoculated on MacConkey and Blood agar plates and a direct Gram smear was made. The growth after 24 hours showed Gram positive spherical budding veast cells as shown in figure I. Yeast panel was selected for identification and sensitivity in Vitec II fully automated Microbiology system. The system identified the growth as Cryptococcus laurentii sensitive to Amphotericin B, Fluconazole and Flu cytosine. HIV test was later done to rule out immunodeficiency on Architect 1000 and result the was negative.

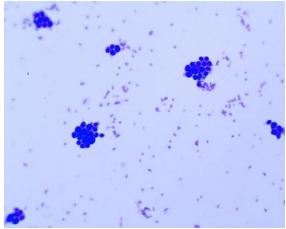

figure I Grams stain showing yeast cells

## **MATERIALS AND METHODS**

BAL fluid received in the lab in sterile container was cultured on Blood and MacConkey agar plates. A direct Gram's smear was made which showed pus cells and few Gram positive budding yeast cells. On the basis of colony morphology, gram staining, Yeast panel was selected for identification and sensitivity of the microorganism on Vitec II, Fully automated mictrobiology analyser (Biomerieux) following criteria used for was identification:

- 1. Colony morphology: cream colored, with a smooth mucoid texture
- 2. Grams staining: Gram positive budding yeast cells with distinct capsules.
- 3. India Ink Preparation: Positive narrow but distinct capsules surrounding the yeast cells are present as shown in figure II
- 4. Biochemical reaction:- performed on Vitec II, Fully automated microbiology analyser (Biomerieux)
- 5. Antimicrobial sensitivity tests:performed on Vitec II, Fully automated mictrobiology analyser (Biomerieux)

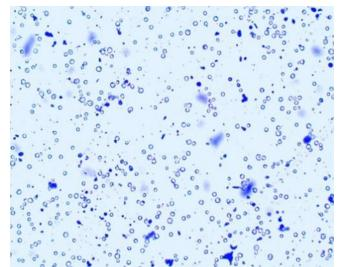

Figure II – India Ink preparation showing capsules Surrounding the yeast cells

# RESULTS

The growth of gram positive budding yeast cells was identified asCryptococcus laurentiiby Vitec II suceptible to AmphotericinB, Fluconazoleand Flucytosine.

# DISCUSSION

Cryptococcus disease is also known as Busse Buschke's disease, European Blastomycosis or Torulosis. Previously the disease was latent but it has been steadily increasing in incidence.<sup>10</sup>

Cryptococcus is a ubiquitous fungus present as normal flora of man and animals, plants and other habitats where Cryptococci can be isolated. In the present case, patient was a long term asthmatic and was treated with corticosteroids for a long time .He was employed in a building might have been exposed and to Cryptococcus by inhalation and was carrying the organism asymptomatically. Because of bronchial asthma and chronic airway obstruction and due to prolonged steroid therapy, the immunity might have been compromised causing overt infection although the patient was otherwise immuno competent as his HIV status was negative. Pulmonary Cryptococcosis was suspected because of history of asthma, corticosteroid therapy and contact with pigeon.

Previous studies have shown 29% incidence of pulmonary Cryptococcosis in HIV negative patients .Pulmonary Cryptococcosis either asymptomatic on with symptoms can resolve even without treatment in immunocompetent patients. However, treatment was given to our patient as studies have indicated a 12.5% chance of dissemination in untreated pulmonary cases. Fluconazole therapy is recommended as it is less toxic. Confirmation of Cryptococcal infection is traditionally done by isolation of Cryptococcus laurentii in sputum or other respiratory secretionslike BAL fluid and identification by Gram's stain, India ink staining for capsule and latex agglutination tests. There is no validated standard Cryptococcus treatment for laurentii. Studies correlating in vitro antifungal susceptibility test results and treatment do not exist. Amphotericin B and Fluconazole are considered to be good antifungal drugs neoformans against non Cryptococii. However, in vivo susceptibility hasbeen observed with oral Fluconazole and patients tolerated well. have it However Amphotericin B was given to our patient and he responded well to the treatment.

#### CONCLUSION

In the present case report the patient was a chronic asthmatic patient on prolonged corticosteroid therapy but was otherwise immunocompetent as evident from his HIV negative status. The rising incidence of Cryptococcus infections should be considered as an alarming signal. Generally, immuno compromised patients are at risk of Cryptococcal infection, but infection in immunocompetent patients cannot be ruled out. The infection is easy to miss, so a high degree of clinical suspicion, improved culture methods and identification techniques like Vitec II can contribute to the diagnosis of unusual fungal infections.

#### **CONFLICT OF INTEREST:** none

#### **REFERENCES:**

- 1. Sanfelicef()Contribution to The Morphology and Biology that Deiblastomyceti Develop in fruit Juice.Ann.1894;Ig4:463-495
- 2. Busse OUber parasitare Zelleinschlusse und ihre zuchtung Zentralbi Bacteroi 1894;16:175-180
- KaufmannCA,Pappas PG,sOBELjd,Dismukes WE(2011)Essentials of clinical mycology Immunology 2<sup>nd</sup> edition 554
- 4. ShiizuH,Miyashita N,Obase Y,Sugui T,Ohue Y et.al)An asymptomatic case of pulmonary Cryptococcosis with endobronchial polypoid lesions and bilateral infiltrative shadow J Infect Chemother 2008;14:315-318
- Matsui Y, Akagawa S, Hebisawa A, sUZUKIj, Shimadfa M, et al. A case of primary pulmonary Cryptococcosis presenting with acute respiratory failure Nihon Kokyuki Gakkai Zasshi 2006;46 :1039-1044
- 6. Kwon Chung KJ, BoeckoutTBell JW, Mara Diaz)Proposal to conserve the name of Cryptococcus gatti against C.pondurianus and C. bacillisporus (Basidiomycota Hymenomyceter, Tremeilomycetidae)Taxon 2002;51:804-806
- 7. Khawcharoenporn T, Apisarnthanark A, MundyLM. Non neoformans Cryptococcal infections: Asystemic review.Infection 2007 :35:518
- 8. Yang CJ,Hwang JJ,Wang TH,Cheng MS,Kang Wyet al,)clinical and radiographic presentations of pulmonary Cryptococcosis in immunocompetent patients .Scand JInfectDis 2006;38:788-793
- 9. Zinck SE,Leung AN,Frost M,Berry GJ,MULLER nl()Pulmonarycryptococcosis:CT and pathological findings.J Comput Assist Tomogr 2002;26:330-334
- 10. Nayak,JBrahmabhatt,MN Savalia,M CV Pal,BB Bhanderi()Cryptococcosis: a garded mycosis threat.Journal of Veterinary Sciences2010;3:101-112.

**How to cite this article:** Sadhna S, Hawaldar R, Isolation of Cryptococcus Laurentii in Bal Fluid in an Asthmatic Patient - A Case Report. Indian J Microbiol Res 2015;2(1):72-75.