Determination of Sex from Morphometry of Hyoid Bone

K.D.V. Santhi Priya^{1,*}, D. Ranzeetha²

1,2Assistant Professor, Dept. of Anatomy, Katuri Medical College & Hospital, Andhra Pradesh

***Corresponding Author:** Email: drsanthi10@gmail.com

ABSTRACT

Assessment of human sex from skeletal remains plays a key role in anthropological and medico-legal studies. The present study was conducted to know the relationship of sex to size of hyoid bone. The study was done on 100 hyoid bones in different age groups obtained from medico-legal autopsies in Guntur Medical College, Guntur. All the studied parameters were greater in males than in females. The multi variant discriminate analysis of the studied 16 parameters is helpful to find out the sex of the person with much accuracy.

Key words: Hyoid bone, Cornu, Sex determination, Anthropometry

Access this article online				
Quick Response Code:	Website:			
11 43-76 11	www.innovativepublication.com			
	DOI: 10.5958/2394-2126.2015.00011.0			

INTRODUCTION

Identification of individual has greater significance in criminal investigations. Finding out age and sex from human skeletal remains is a routine procedure in the forensic medicine departments in India and plays a key role in solving the medico-legal disputes. Determination of sex from analysis of human skeletal remains has been an age old problem, especially if it is from an isolated bone. Even with human pelvis alone and skull alone sex can be determined with 95% and 92% accuracy¹ only. The metric analysis of the hyoid bone is a helpful technique in the sex determination of a skeleton.²

Hyoid bone is a 'U' shaped bone suspended from the tips of the stylohyoid ligaments³. It is a part of viscerocranium placed between the tongue root and thyroid cartilage to which it is connected by thyrohyoid membrane. It is placed at the level of the fourth cervical vertebra and articulates with surrounding structures via muscles (suprahyoid and infrahyoid muscle groups) and ligaments (stylohyoid ligaments). It presents a median unpaired body, a long large cornu on each side, and a small nodule, not always bony, the small cornu, situated above the junction of body and great cornu (Figure-1).⁴

AIM

To establish a method of sex discrimination that could provide an accurate means of distinguishing between males and females and does so requiring the fewest osteometric measurements, helping the Forensic expert to come to a conclusion from the hyoid bone.

MATERIALS AND METHODS

The present study was conducted in the Department of Anatomy, Guntur Medical College, Guntur, on100 hyoid bones collected from autopsied bodies as per the autopsy technique of Otto Saphir.⁵ Out of 100 hyoid bones, 66 males and 34 females in age group of 15-75yrs were studied. The sample was divided into different age groups (Table 1). The damaged hyoid bones, mainly of hanging and strangulation cases, were excluded from the study.

Before starting the autopsy, age and sex of the cadaver was recorded.

METHODS

The following anthropometric measurements were taken on each hyoid bone

- 1. Length of the greater cornu-right.
- 2. Length of the greater cornu– left.
- 3. Transverse distance between tubercles of greater cornua– External (outer measurement).
- 4. Transverse distance between tubercles of greater cornua- Middle (central measurement).
- 5. Transverse distance between tubercles of greater cornua- Internal (inner measurement).
- 6. Distance between internal surfaces of the greater cornua at their middle.
- 7. Length of the lesser cornu– right.
- 8. Length of the lesser cornu– left.
- 9. Minimum transverse distance between bases of lesser cornua.
- 10. Side to Side dimension (width) of the body in the middle.
- 11. Antero-posterior dimension of body in the middle.
- 12. Distance between the upper and lower margins of the body (height).

- 13. Vertical distance between middle of the anterior surface of the body and transverse line drawn between the tubercles of greater cornua in the midline.
- 14. Maximum depth of concavity on the posterior surface of the body in the middle.
- 15. Weight before defating.
- 16. Weight after defating.

All the parameters were recorded by Vernier Calipers, measuring scale (1-14 in mm) and electronic weighing machine (15th and 16th in grams).

RESULTS AND DISCUSSION

By analyzing my study, all the above sixteen parameters of hyoid bone were more in males than females which are either highly significant (p < 0.001) or significant (p < 0.001 and p < 0.005). (Table 2)

The above parameters increase in their dimensions with age in males but in females there is a variation of size only in the lengths of greater and lesser cornua up to 25 years of age.

Till 1988, most of the research on hyoid bone was done by the western authors. In 1988 Ranjith C and Pillai S⁶ and in 1996 Harjeet and Jit I⁷ worked on the weight and morphometrics of hyoid bone respectively.

In the present study, it is observed that the male hyoid bone values are more $(11.85 \pm 1.53 \text{ mm})$ when compared to female $(10.04 \pm 1.01 \text{ mm})$ regarding the distance between the upper and lower margins of body in the middle (height). The P value is statistically significant in both sexes. The present study is correlating with other studies.^{7,9&10} The male hyoids are larger than female hyoids in all parameters, the present study is similar with Harjeet and Jit I⁷, the difference being statistically significant (P value < 0.001).

The previous authors studied on the transverse distance between tubercles of greater cornua – External^{7,10} and the transverse distance between tubercles of greater cornua – Middle^{7,8, 9 & 11} results were greater in males than in females. The present study result is the mean length of the greater cornu (right) in males which is 32.58 ± 2.34 mm and in females 28.43 ± 2.34 mm; the mean length of the greater cornu (left) in males is 32.37 ± 2.13 mm and in females is 28.42 ± 2.32 mm, shows that thisparameter in females is less than the males. This value is highly significant (p value < 0.001). The mean length of lesser cornu in males and females on right side is 6.04 \pm 1.27mm and 4.81 \pm 0.73mm whereas on left side it is 5.96 \pm 1.36mm and 4.81 \pm 0.62mm respectively. The result is more in males than in females and is highly significant (p < 0.001). The transverse distance between tubercles of greater cornua in males 46.32 ± 3.1 mm was more that of females 38.01 + 5.28mm. The observed value is highly significant (p < 0.001). The present study is

correlating with Harjeet and Jit I^7 and Igor Leksan etal. 8

According to Ranjith and Pillai S⁶ the mean weight of the hyoid bone in male was 1.474 + 2.89.g and that of the female hyoid bone was 0.960 + 2.33g. In the present study, the mean weight after defatting in male hyoids is 1.069 + 0.272g and in female hyoids it is 0.759 ± 0.152 grams, the present value is statistically significant (p value < 0.001). The present study is in accordance with previous reports (2) & (7). The mean weight after defatting is greater in males than in females.

Table 1: Age Wise Sample Distribution

Age	Male	Female	Total			
0-10	0	0	0			
11-20	4	5	9			
21-30	6	6	12			
31-40	8	10	18			
41-50	25	11	36			
51-60	17	2	19			
61-70	6	0	6			
71-80	0	0	0			

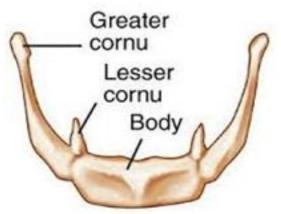

Fig. 1



Figure 2: Measurement of length of greater cornu

S. no	Parameters	Males N-66		Females N-34		Level of significance
		Mean ±SD	Range	Mean ± SD	Range	Level of significance
1	Length of greater cornua right	32.58 <u>+</u> 2.34	29 - 38	28.43 <u>+</u> 2.34	24-32.5	P<0.05
2	Length of greater cornua left	32.37 <u>+</u> 2.128	29-38	28.42 <u>+</u> 2.32	24-32.5	P<0.001
3	Transverse distance between tubercle of greater cornua (external)	46.32 <u>+</u> 8.31	37-70	38.01 <u>+</u> 5.28	30-47	P<0.001
4	Transverse distance between tubercles of greater cornua (Middle)	42.74 <u>+</u> 8.24	28-66	35.00 <u>+</u> 5.80	25-44.5	P<0.001
5	Transverse distance between tubercles of greater cornua (Internal)			32.27 <u>+</u> 6.0	21.5-41.5	P<0.001
6	Distance between internal surface of greater cornua at their middle	33.29 <u>+</u> 4.66	21.5-43	28.02 <u>+</u> 2.80	24-32	P<0.001
7	Length of lesser cornua – right	6.04 <u>+</u> 1.27	4.5-10	4.81 <u>+</u> 0.73	3.5-6	P<0.001
8.	Length of lesser cornua - left	5.96 <u>+</u> 1.36	4.5-10	4.81 <u>+</u> 0.62	4-6	P<0.001
9.	Minimum transverse distance between bases of lesser cornua	21.71 <u>+</u> 3.18	11.5-25	18.24 <u>+</u> 2.9	10.5-22	P<0.001
10.	Width of the body in the middle	23.24 <u>+</u> 3.07	13.5-28	20.0 <u>+</u> 1.47	18-23	P<0.001
11.	Antero-posterior dimension of body in the middle	erior dimension of body in the 6.14 ± 1.90 4-9		5.60 <u>+</u> 0.97	4-8	P<0.001
12.	Distance between the upper and lower margin of body in the middle (height)	11.85 <u>+</u> 1.53	9-17	10.04 <u>+</u> 1.01 9-10.5		P<0.001
13.	Vertical distance between middle of anterior surface of the body and transverse line drawn between tubercles of greater cornua in midline	36.51 <u>+</u> 2.72	33-44	31.92 <u>+</u> 2.76	26-36	P<0.001
14.	Maximum depth of concavity on the posterior surface of the body in the middle	1.99 <u>+</u> 0.648	1-3	1.69 <u>+</u> 0.55	1-2.5	P<0.01
15.	Weight before defating (gms)	1.483 <u>+</u> 0.393	1.05-2.527	0.963 <u>+</u> 0.180	0.580-1.254	P<0.001
16.	Weight after defating (gms)	1.069 <u>+</u> 0.272	0.699-1.790	0.759 <u>+</u> 0.152	0.480-1.006	P<0.001

Table 2: Statistical analysis of the studied parameters of hyoid bone in the adult males and females (15 - 75 years) 1-14 parameters in mm; 15 and 16 in gms.

	Male		Fem	*	Level of Significance	
Parameter	Harjeet and Jit I	Present Author	Harjeet and Jit I	Present Author	Harjeet and Jit I	Present Author
1	33.59 <u>+</u> 2.76	32.58 <u>+</u> 2.34	29.79 <u>+</u> 2.75	28.43 <u>+</u> 2.34	P< 0.001	P<0.005
2	33.90 <u>+</u> 2.84	32.37 <u>+</u> 2.12	29.66 <u>+</u> 2.38	28.42 <u>+</u> 2.32	P<0.001	P<0.001
3	44.59 <u>+</u> 6.31	46.32 <u>+</u> 8.31	38.65 <u>+</u> 4.85	38.01 <u>+</u> 5.28	P<0.001	P<0.001
4	41.65 <u>+</u> 6.32	42.74 <u>+</u> 8.24	35.56 <u>+</u> 5.03	35.0 <u>+</u> 5.80	P<0.001	P<0.001
5	37.24 <u>+</u> 5.85	39.03 ± 8.17	31.82 ± 4.76	32.27 ± 6.00	P<0.001	P<0.001
6	33.42 ± 3.38	33.29 ± 4.66	27.65 ± 3.08	28.02 ± 2.80	P<0.001	P<0.001
7	7.25 ± 2.05	6.04 ± 1.27	6.32 ± 1.53	4.81 ± 0.73	P<0.001	P<0.001
8.	7.05 ± 1.70	5.96 ± 1.36	6.42 ± 1.50	4.81 ± 0.62	P<0.001	P<0.001
9.	24.45 ± 2.35	21.71 ± 3.18	20.48 ± 2.42	18.24 ± 2.9	P<0.001	P<0.001
10.	24.03 ± 2.36	23.24 ± 3.07	20.29 ± 1.55	20.0 ± 1.47	P<0.001	P<0.001
11.	6.58 ± 1.88	6.14 ± 1.90	5.10 ± 0.95	5.60 ± 0.97	P<0.001	P<0.001
12.	11.04 ± 1.10	11.85 ± 1.53	9.47 ± 1.08	10.04 ± 1.01	P<0.001	P<0.001
13.	38.66 ± 3.29	36.51 ± 2.72	34.05 ± 2.82	31.92 ± 2.76	P<0.001	P<0.001
14.	2.40 ± 0.70	1.99 ± 0.648	2.23 ± 0.67	1.69 ± 0.555	P<0.001	P<0.001
15.	1.84 ± 0.36	1.483 ± 0.393	1.19 ± 0.30	0.963 ± 0.180	P<0.001	P<0.001
16.	1.20 ± 0.31	1.069 ± 0.272	0.80 ± 0.23	0.759 ± 0.152	P<0.001	P<0.001

Table 3: Comparison of present study with Harjeet and Jit I study

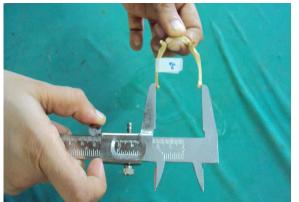

Figure 3: Transverse distance between tubercles of greater cornua



Figure 4: Measurement of length of lesser cornu

CONCLUSION

All the readings of above parameters were greater in males than in females and some of them showed increase with advancement of age. In most of the parameters, there was a clear cut demarcation between the value of male and female bone. The present study indicates that the sex can be determined with maximum accuracy by taking the discriminant analysis of the different parameters of hyoid bone but the accuracy is not satisfactory if only one parameter is taken.

ACKNOWLEDGEMENT

Work attributed to Guntur medical college, Guntur, Andhra Pradesh.

CONFLICT OF INTEREST

The authors have no conflict of interest, neither financial nor any other.

SOURCE OF FUNDING: Self.

REFERENCES

- Mehmet Yasar Işcan, Maryna Steyn, MB. CHB. Textbook of The Human Skeleton in Forensic Medicine, 3rd edition; 2013, P:143.
- E.M. Reesink, A. A. H. Van Immerseel, R. Brand, T.J. D. Bruintjes., International Journal Osteoarchaeology. 1999, 9(5): 357-360.
- 3. Susan Stand ring et al. Gray's Anatomy-The Anatomical Basis of Clinical Practice, 40th edition, 2008, P: 436.
- 4. J. Ernest Frazer. The Anatomy of The Human Skeleton, 2nd edition, 1920, P:271-272.
- Otto Saphir. The Text book of Autopsy Diagnosis and Technic, 4th edition, 1958 P:133.
- 6. Ranjith and Pillai S. A Post mortem study of 100 hyoid bones using weight as parameter. Journal of Indian Academy of Forensic Medicine. 1988, 10: 31-33.
- Harjeet and Jit I., Shape, Size and Sexual dimorphism of the hyoid bone in Northwest Indians. Journal of Anatomical Society of India. 1996 Vol.45 (1): 4-22.
- Igor Leksan, Mladen Marcikic, Vasilije Nikolic, Radivoje Radic and Robert Selthofer., Morphological classification and sexual dimorphism of hyoid bone – (scientific paper) coll. Antropol. 2005, 29 (1): 237 – 242.
- 9. Miller KWP, Walker PL, O' Halloran RL., Age and Sex related variation in hyoid bone morphology: Journal Forensic, 1998, 43 (6): 1138-1143.
- Sarah C Kindschuh., Thesis at The University Of Central Florida, Orlando, Florida. Determining sex and Ancestry of the hyoid from the Robert J. Terry Anatomical collection. 2007.
- Seham A. Gad El. Hak; Sahar A. El. Dakroory; Adel A. El. Hawary and Amr M. Alghazally., Sexual Dimorphism of the hyoid bone. A primary study – Journal of Forensic Med. Clin. Toxicol. 2007, Vol. XV, No.1.