EPIDERMOLYSIS BULLOSA ACQUISITA (EBA): A CASE REPORT

Ahmad EL-Nassry¹, Abrar EL-Gedaily²

- 1. Ph.D ,Professor, King Fahad Hospital,Dental Center,Pediatric Dentist consultant, Jeddah,Saudi Arabia
- 2. BDD, Ibn Sina College, Pediatric dentistry Resident, Jeddah, Saudi Arabia

ABSTRACT:

Epidermolysis bullosa acquisita (EBA) is a chronic autoimmune bullous disease characterized by the presence of IgG tissue and type VII collagen antibodies. It is rare in humans and animals with an incidence ranging from 0.2 to 0.5 new cases per million and per year. In this case 2 years male patient came to the dental pediatric department complaining of itchy pain related to his oral mucosa and toothache.

Key words: Epidermolysis Bullosa Aquisita(EBA), childhood, immunofluorescence.



INTRODUCTION:

Epidermolysis bullosa is a general term that combines several types. It can be divided into three main hereditary types basised on the mechanical defect in the basement membrane of the skin.

The symptoms of each type are determines according to the location of the defect. Junctional EB is characterized by lack of adhesion of the skin through the basement membrane. It composes approximately 5% of all EB typs.

The outlook of junctional EB is usually rather bleak; half of the children die within the first two years as the result of malnutrition and anaemia, which are

caused by serious blistering in the pharynx and the oesophagus. Characteristic clinical features are damage to and marking of the skin tissue on the face.(fig.1)

Figure1

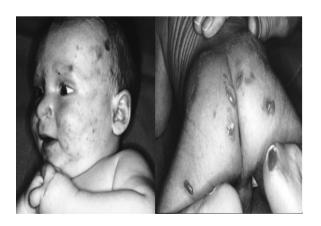

Dystrophic Epidermolysis bullosa is characterized by a lack of adhesion of the skin under the basement membrane. It composes Approximately 25% of all EB sufferers. It derives its name from the tendency of the blisters to heal with scarring.

This process can lead to contraction of the joints, fusion of the fingers and toes, contraction of the mouth membranes and narrowing of the oesophagus. There is a wide variation in the severity of dystrophic EB. In general, dystrophic EB is not life--- threatening in childhood.(fig.2)

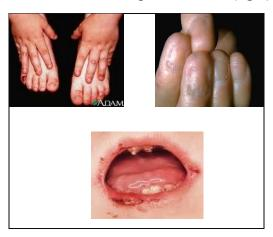

Figure 2

Epidermolysis bullosa simplex is characterised by lack of adhesion of the skin right above the basement membrane. It composes Approximately 70% from EB simplex. The most common form of EB simplex has blistering confined to hands and feet. In another form of EB simplex blistering can occur all over the body. Blistering may appear during the neonatal period but it can also

manifest itself in later childhood (or even in adult life). (fig.3)

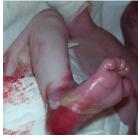

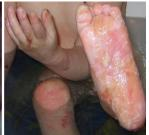

Figure 3

And one acquired rare type called Epidermolysis bullosa acquisita.

CASE DETAIL:

A 2 - years--- old male patient came to the pediatric Dentistry Department complaining from severe pain associated to multiable cairase and oral ulcers . Medical history showed that the patient diagnosed with Epidermolysis bullosa acquisita) (EBA) which is defined as a chronic autoimmune bullous disease of the skin and mucus membren characterized by the presence of IgG tissue and type VII collagen antibodies located below the lamina densa of the basement membrane, which shares greater than 80% homology in amino acid with the human NC1 sequence domainleading to the formation of bullae in the dermoepidermal junction and blistering. [1, 3]

The skin and mucus membrane have three clinical variant in case of (EBA),A noninflammatory or mildly inflammatory Variant affecting trauma--prone extensor skin surfaces, Clinically

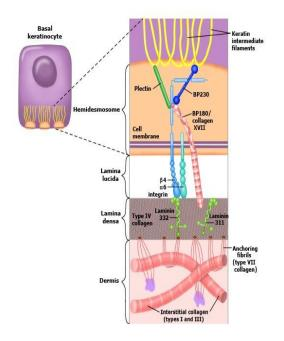

this feature resembles porphyria cutanea in elderly patients, and it resembles the dominantly inherited form of epidermolysis bullosa dystrophica in children. And the generalized inflammatory form, which usually heals with minimal scaring formation, this form of epidermolysis bullosa acquisita clinically, resembles bullous pemphigoid or linear IgA bullous dermatosis.

Clinically this case presented with tense vesicles, bullae, and erosions primarily on the extensor surfaces of hands, knuckles, elbows, knees, and ankles. The blisters may be hemorrhagic. Blisters on mucus membranes rupture easily. (fig.4)

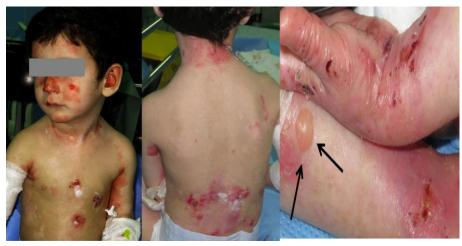

Figure 4:

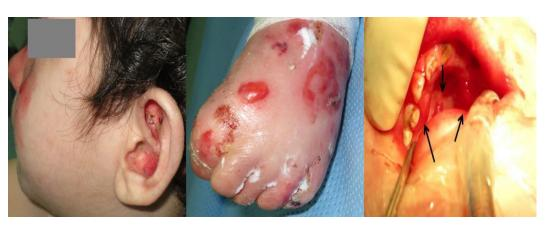

Figure 5

buccal, Mucous membranes of conjunctival, gingival, palatal, nasopharyngeal, rectal, genital, esophageal was involved with nails dystrophy and loss. [2,3,4] . Intraoral Examination shows redness, mucosal peeling, scars, and several eroding ulcers on the tongue, lip, palate compounded with the additional complication of candidiasis, which explain the burning and itchy feeling that patient complains of it. [8] (fig.5)

DISCUSSION:

EBA is a rare condition in humans and animals and it has been reported in dogs only, the incidence of EBA in human ranging from 0.2 to 0.5 new cases per million and per year, some studs shows that EBA doesn't affects certain race or gender but others shows that females are more susceptible than males and it also shows African and Korean are more affected **EBA** others. by than Significantly, both agreed that most cases are in middle age, but generally the rang of onset is very wide from childhood to the adult life. [4, 7]

A good communication between dentist and patient physician to get the proper diagnosis and treatment in the proper is very important which is time depending in the severity of the case.Some literatures shows that Systemic corticosteroids are the gold standard in treatment but there is no proof that they are the best treatment, [8] others claimed, that the Direct immunofluorescence is the gold currant standard to establish a diagnosis for EAB or by using of Serological tests (Indirect IF microscopy) of the patient's serum which is act as a screening test for circulating antibodies. [3] But there is another opinion said that colchicine is the first line of treatment due to its effectiveness and low side effect profile. [4] Physicians could also consider cyclosporine, extracorporeal using photochemotherapy, intravenous immunoglobulin and intravenous of infusion anti---CD20 antibodies (rituximab). [5, 8]

Patients who are treated with systemic corticosteroid for longer than 1 month, a combined supplement of calcium and vitamin D should be instituted to prevent osteoporosis. Infection due to open erosions and wounds, Malignancies secondary to chronic inflammation and immunosuppressive treatments, Bone marrow suppression, Growth retardation, adrenal insufficiency and osteoporosis all are possible complications secondary to medication. [6, 8]

Patients with epidermolysis bullosa acquisita (EBA) should receive supportive care to reduce the risk of skin trauma which is includes proper wound care and strategies for avoiding trauma (They can wear protective pads to cover their extensor skin surfaces), not using harsh soaps, reducing vigorous rubbing of their skin on wash cloths and towels, and to avoid over washing, especially with hot

water. Sunscreen should be used because prolonged sun exposure may aggravate or promote new lesions. Skin protection prevent infection, patient should be educated about identifying superimposed skin infections and when it is appropriate to seek medical care to improve quality of the patient's life. [4, 8]

Carful manipulation and Co---operation between dentist and parents or caregiver is very important in this case to prevent more trauma and ulcers, achieve more dental care and to maintain a good oral hygiene. Tooth brushing with head and soft bristle is possible with most EB cases but Cotton buds, disposable mini brushes or gauze can be used to clean the teeth if a patient not able to brush because of soreness, [9, ^{10,11,12,13,14]}rinsing with water after meals or with chlorhexidine 0.12% mouthwash, [9,10,12,15,16,17,18] Topical fluoride applications of high---dose varnish are recommended every 3 months at each dental visit, daily fluoride supplement for children who live in a non fluoridation community is very important. [9,10,15,16]

Proper diet should be obtained to minimize oral damage i.e. soft food, low acidity foods. [6, 8]

Limited mouth opening is the most challenging case could face the dentist. Some exercises by mouth opening stretching, resin plugs or mouth trainer before the dental treatment by half an hour would be useful; some cases recorded a progression from 19 to 23 after 10 minutes of exercises. [19,20, 21, 22]

CONCLUSION:

The prognosis for (EBA) is highly dependent on the degree of the disease that is present but if the patient treated and cared properly, should expect to live a normal life span. Patients with scarring secondary to epidermolysis bullosa acquisita may develop dysfunction. But significant morbidity may complicate some. [6,8]

REFERENCES:

1.Xu L, Chen M, Peng J, O'Toole EA, Woodley DT, Chan LS. Molecular cloning and characterization of a cDNA encoding canine type VII collagen non-collagenous (NC1) domain, the target antigen of autoimmune disease epidermolysis bullosa acquisita (EBA). *Biochim Biophys Acta*. Oct 22 1998;1408(1):25-34

2.Hashimoto T, Ishiko A, Shimizu H, et al. A case of linear IgA bullous dermatosis with IgA anti-type VII collagen autoantibodies. *Br J Dermatol*. Feb 1996;134(2):336-9

3.Schmidt E, Zillikens D. The diagnosis and treatment of autoimmune blistering skin diseases. Dtsch Arztebl Int. 2011 Jun;108(23):399-405, I-III. doi: 10.3238/arztebl.2011.0405. Epub 2011 Jun 10. Review.

- 4.Chen M, Kim GH, Prakash L, Woodley DT. Epidermolysis bullosa acquisita: autoimmunity to anchoring fibril collagen. Autoimmunity. 2012 Feb;45(1)
- 5.Schoeffler A, Sagot V, Marzin A, Brogniart P, Kanitakis J, Navailles B, Labeille B. [Bullous paraneoplastic acrokeratosis]. Ann Dermatol Venereol. 2006 Jun-Jul;133(6-7):557-60. French. 6.Boeira VL, Souza ES, Rocha Bde O, Oliveira PD, Oliveira Mde F, Rêgo VR, Follador I. Inherited epidermolysis bullosa: clinical and therapeutic aspects. An Bras Dermatol. 2013 Apr;88(2).
- 7. Ralf J. Ludwig, "Clinical Presentation, Pathogenesis, Diagnosis, and Treatment of Epidermolysis Bullosa Acquisita," ISRN Dermatology, vol. 2013, Article ID 812029, 25 pages, 2013. doi:10.1155/2013/812029
- 8.Ivanoff CS, Hottel TL. Epidermolysis bullosa acquisita: a rare challenge in dental management. Compend Contin Educ Dent. 2012 Apr;33(4):238-40, 242, 244passim; quiz 248, 260.
- 9.Wright, J. T. Oral Manifestations of Epidermolysis Bullosain Epidermolysis Bullosa. Clinical, Epidemiologic, and Laboratory Advances and the Findings of the National Epidermolysis Bullosa Registry. 236-256. The Johns Hopkins University Press, Baltimore (1999).
- 10.Azrak, B., Kaevel, K., Hofmann, L., Gleissner, C., &Willershausen, B. Dystrophic epidermolysis bullosa:

- oral!ndings and problems. Spec.Care Dentist. 26, 111-115 (2006).
- 11. Wright, J. T., Fine, J. D., & Johnson, L. Hereditary epidermolysisbullosa: oral manifestations and dental management. Pediatr.Dent. 15, 242-248 (1993).
- 12.Olsen, C. B. & Bourke, L. F. Recessive dystrophicepidermolysis bullosa. Two case reports with 20-year followup.Aust.Dent.J. 42, 1-7 (1997).
- 13.Lozada-Nur, F., Kopick, M., Mendez, M., McGuirre, J., &Ortega, E. Guidelines for patients with oral epidermolysisbullosa (EB): dental and oral care. 1997. Ref Type: Pamphlet
- 14. Siqueira, M. A. et al. Dental treatment in a patient withpidermolysis bullosa. Spec. Care Dentist. 28, 92-95 (2008).
- 15. Nowak, A. J. Oropharyngeal lesions and their management inepidermolysis bullosa. Arch. Dermatol. 124, 742-745 (1988).
- 16. Wright, J. T., Fine, J. D., & Johnson, L. Dental caries risk inhereditary epidermolysis bullosa. Pediatr.Dent. 16, 427-432(1994).
- 17.Silva, L. C., Cruz, R. A., Abou-Id, L. R., Brini, L. N., & Moreira, L. S. Clinical evaluation of patients with epidermolysis bullosa:review of the literature and case reports. Spec.Care Dentist.24, 22-27 (2004).

- 18. Harris, J. C., Bryan, R. A., Lucas, V. S., & Roberts, G. J.Dental disease and caries related micro"ora in children with dystrophic epidermolysis bullosa. Pediatr.Dent. 23, 438-443(2001).
- 19. Serrano, C., Silvestre, F. J., Bagan, J. V., Penarrocha, M., &Alió, J. J. Epidermólisis ampollosa hereditaria: a propósito delmanejo odontológico de tres casos clínicos. Medicina Oral 6,48-56 (2001).
- 20.Penarrocha-Diago, M., Serrano, C., Sanchis, J. M., Silvestre, F. J., & Bagan, J. V. Placement of endosseous implants in patients with oral epidermolysis bullosa. Oral Surg.Oral Med.Oral Pathol.Oral Radiol.Endod. 90, 587-590 (2000).
- 21.Oliveira, M. A., Ortega, K. L., Martins, F. M., Maluf, P. S.,& Magalhaes, M. G. Recessive dystrophic epidermolysis bullosa--oral rehabilitation using stereolithography and immediate endosseous implants. Spec.Care Dentist. 30, 23-26 (2010).
- 22.Lanschützer, C. et al. Life with Epidermolysis Bullosa (EB):Etiology, Diagnosis, Multidisciplinary Care and Therapy Springler,(2008)